



AGNES HUNT DBI RRC

BORN December 31st 1867

DIED July 24th 1948

Despite a life long physical handicap Agnes Hunt became a trained nurse and founded at Baschurch what was to become under the influence of Robert Jones and herself the first orthopaedic hospital. Later they founded the first training college for the disabled in this country.

From her remarkable vision, energy and love for suffering humanity was born our present service for orthopaedic patients and with it the principles of nursing care which are the heritage of orthopaedic nurses today.

ORTHOPAEDIC NURSING

BY

MARY POWELL

Nurse-Master Orthopaedic Nursing Certificate
Master and Field Orthopaedic Certificate (Wingfield House)
Orthopaedic Hospital Oxford

FOREWORD BY

SIR REGINALD WATSON JONES

BSc MCh Orth FRCS
FRCSEd(Hon) FRACS(Hon)
FRCS(Hon)

*Extra Orthopaedic Surgeon to Her Majesty the Queen
Director of Orthopaedic and Accident Service The London
Hospital Senior Surgeon to the Robert Jones and
Agnes Hunt Orthopaedic Hospital*

E & S LIVINGSTONE, LTD
EDINBURGH AND LONDON

1959

This book is protected under the Berne Convention. It may not be reproduced by any means in whole or in part without permission. Application with regard to reproduction should be addressed to the Publishers

©

E & S LIVINGSTONE LTD, 1959

<i>First Edition</i>	1951
<i>Reprinted</i>	1954
<i>Second Edition</i>	1956
<i>Third Edition</i>	1959

PRINTED IN GREAT BRITAIN

DEDICATED
TO THE MEMORY OF
DAML AGNLS HUNI
AND TO THE STUDENT NURSES OF THE
HOSPITAL WHICH BEARS HER NAME

PREFACE TO SECOND EDITION

DURING the years in which this book was written and published many changes have taken place in orthopaedic treatment—notably the conquest of tuberculosis by means of antibiotics. But the discovery of a new weapon does not mean that we throw away the rest of our armoury—patients suffering from this disease still require general and local rest, fresh air and good food. Some of them are resistant to treatment by antibiotics and we still rely on other methods. Furthermore the *principles* of treatment and nursing care described in the chapters dealing with this condition are applicable to other conditions, for example a child suffering from Perthes' disease or from pyogenic arthritis of the hip may require prolonged fixation on a frame and this necessitates painstaking day to day nursing care to prevent deformities and other complications. The orthopaedic nursing student should read *the whole book* not isolated chapters, so that the underlying principles which apply to the treatment of every orthopaedic condition may be absorbed.

As before I am indebted to many people: to Sir Reginald Watson Jones for allowing me to include Figs 258, 259 and 260, from "Fractures and Joint Injuries" to Dr Margaret Agerholm for Figs 200, 201, 202, 203, 204, 205, 206, 207, 208, 209, 210, 211, 212, 213, 214, 215 to Mr A. M. Hendry for Figs 263 and 269 to Mr Brian Thomas for Fig 264 to Mr G. W. Mivard and the Cape Engineering Company for Figs 199, 203 and 205 to the staff of the Clinical Photography Department, Nuffield Orthopaedic Centre to my secretary Margaret Gantlett and to Marianne aus dem Siepen for the line drawings. Livingstones and Mr Charles Macmillan have afforded me every possible assistance and as before Mr James Wishart has given me comments and criticisms.

Finally I would like to thank all those members of the Wingfield staff who have given me help and advice, notably Professor Lockett, Mr J. C. Scott, Mr R. G. Taylor, Mr E. W. Somerville, Sister Stone and the ward Sisters, without whose help there would be no second edition.

MARY POWELL

Nuffield Orthopaedic Centre
(Wingfield Morris Orthopaedic Hospital)
1966

PREFACE TO FIRST EDITION

THIS book is written primarily for nurses and physiotherapists working in orthopaedic hospitals while training for the Orthopaedic Nursing Certificate. It is also hoped that it will prove useful to those engaged in orthopaedics in the wards and departments of general hospitals and to those working in sanatoria where bone and joint tuberculosis may accompany a pulmonary lesion.

It is based on the teachings of our great founder, Dame Agnes Hunt, the pioneer of orthopaedic nursing and herself the victim of a crippling disease. Her nurses were trained by allocating to each one her own group of patients, praise or blame being meted out where it was due. Appreciating the value of fresh air and sunshine, freely movable beds were used so that patients could be wheeled out of their wards not only for treatment but for recreation. No 'visiting hours' other than those governed by the patient's treatment were countenanced. Her flat refusal to have a polished floor in any part of the hospital was typical; she thought that tidy wards and tidy beds are unimportant compared with the comfort and happiness of the patient. Her example and exhortations were to "bring up" children, to encourage them to laugh and play, to treat them in fact as our own. Rules and regulations were cut to a minimum, but in spite of this the mature type of discipline which springs from *esprit de corps* was exercised over patients and staff. The teaching of less tangible things—that the proper treatment of the orthopaedic patient lies not only in the cure of his body, but in the creation of an atmosphere of hope, of happiness, of security and homeliness—was not forgotten. These teachings are followed to this day at Oswestry, and this book will permanently record, however inadequately, the admirable lessons which have been handed down mainly by word of mouth, thus bringing to a wider circle the benefit of her wise counsel.

For valuable assistance I am indebted to many people. Firstly to Sister Carrie Johnson, who has been a tower of strength and who has led the staff at Aston in loyalty and support. My thanks are also due to Mr. John C. Menzies for his help in preparing the manuscript, to Miss Bell for forbearance and support, to Mr. Marrow, Mr. Jagger and Miss Cookson for preparing the photographs, to Miss Buckley and Miss Morris for typing the manuscript, and to Mrs. Harris Temple for help

ing to prepare the index I am immeasurably grateful to my friends and colleagues Miss Mona Williams and Sister Arthur, whose work embodies the highest traditions of orthopaedics, Miss Williams has contributed the chapter on "After care" and Sister Arthur has given me over many years the benefit of her advice and the example of her own superlative plaster technique I would like to thank Mr Rhaiadr Jones for his assistance with the chapter on splints most of those described were made in the Deirwen Cripples Workshops

I am deeply grateful to Sir Reginald Watson Jones for writing the Foreword and allowing me to use illustrations from his book 'Fractures and Joint Injuries' My thanks are also due to Mr Fritharson for photographs from "Illustrations of Surgical Treatment" to Mr Naylor for illustrations from "Fractures and Orthopaedic Surgery for Nurses and Masseuses," and to Mr Alexander Miller for lending photographs I would like to thank Livingstones for their care and efficiency in producing the book and Mr Charles Macmillan for his personal interest throughout Finally my warmest thanks go to Mr James Wishart without whose help this book would never have been completed

MARY POWELL

Aston Hall
1931

CONTENTS

CHAPTER	PAGE
I AN INTRODUCTION TO ORTHOPAEDIC NURSING	1
II GENERAL PRINCIPLES OF ORTHOPAEDIC TREATMENT	9
III PHYSIOTHERAPY IN RELATION TO ORTHOPAEDICS	17
IV PLASTER OF PARIS TECHNIQUE	23
V SPLINTS AND APPLIANCES	52
VI CONGENITAL DEFORMITIES	86
VII DEFORMITIES OF THE SPINE	106
VIII DEFORMITIES OF THE HAND AND FOOT	111
IX TUBERCULOSIS OF BONES AND JOINTS	132
X TUBERCULOSIS OF THE SPINE	141
XI TUBERCULOSIS OF THE HIP JOINT	190
XII TUBERCULOSIS OF THE KNEE JOINT	220
XIII TUBERCULOSIS OF OTHER BONES AND JOINTS	232
XIV ACUTE HAEMATOGENOUS OSTIOMYELITIS	242
XV PYOGENIC ARTHRITIS	246
XVI OSTEO ARTHRITIS	249
XVII RHEUMATOID ARTHRITIS	259
XVIII SPONDYLITIS ANKYLOPOETICA	264
XIX LUMBAGO AND SCIATICA	267
XX FRICTIONAL LESIONS	271
XXI RICKETS	281
XXII ACUTE ANTERIOR POLIOMYELITIS	286

ing to prepare the index. I am immeasurably grateful to my friends and colleagues Miss Mona Williams and Sister Arthur, whose work embodies the highest traditions of orthopaedics, Miss Williams has contributed the chapter on "After care" and Sister Arthur has given me over many years the benefit of her advice and the example of her own superlative plaster technique. I would like to thank Mr Rhysdr Jones for his assistance with the chapter on splints, most of those described were made in the Derwen Cripples Workshops.

I am deeply grateful to Sir Reginald Watson Jones for writing the Foreword and allowing me to use illustrations from his book "Fractures and Joint Injuries." My thanks are also due to Mr Farquharson for photographs from "Illustrations of Surgical Treatment," to Mr Naylor for illustrations from "Fractures and Orthopaedic Surgery for Nurses and Masseuses" and to Mr Alexander Miller for lending photographs. I would like to thank Livingstones for their care and efficiency in producing the book, and Mr Charles Macmillan for his personal interest throughout. Finally my warmest thanks go to Mr James Wishart without whose help this book would never have been completed.

MARY POWELL

Aston Hall
1901

CHAPTER I

AN INTRODUCTION TO ORTHOPAEDIC NURSING

Some notes on posture the normal curves of the body muscle action, the movements of joints and deformity

THE word 'orthopaedic' is derived from two Greek words meaning 'the rearing of straight children'. Though still used in connection with preventive medicine in children, it now covers a much wider field. Professor Walter Mercer defines orthopaedic surgery as 'concerning the study of the form and function of the human frame. Its attack is directed against those affections that deform the architecture or arrest the balanced mechanism of man's body and injuries of bones, muscles, nerves and soft structures which result in loss of form or function are thus its legitimate objective'.

The orthopaedic nurse is a member of a team, whose efforts are directed towards the restoration or improvement of the function of the body, in disease, injury, or deformity of any part of the loco motor system. This team is led by the surgeon, whose orders govern every stage of the treatment. For this to be complete, the orthopaedic nurse must be viewed, not only as a problem of physical disability, but as a social and economic whole. The nurse must understand the importance of the work of other members of the team, the physiotherapist, the almoner, the radiographer, the occupational therapist, the school teacher, the after care sister, and the splint maker.

Orthopaedic nursing is one of the most exacting branches of the profession open to the student, because its true essence is contained in day to day untiring care of patients whose treatment is often protracted and attended by little drama. But it is this factor which makes it most eminently satisfying, the surgeon relies on the nurse to see that treatment such as a splint, plaster, or any other appliance ordered by him is fulfilling its function not only on the day on which he sees the patient, but *all day and every day*.

CHAPTER	PAGE
XXIII SPASTIC PARALYSIS	320
XXIV INJURIES OF BONES AND JOINTS	329
XXV INJURIES OF THE UPPER LIMB	343
XXVI INJURIES OF THE LOWER LIMB	370
XXVII INJURIES OF THE SPINE, RIBS AND PELVIS	399
XXVIII BIRTH FRACTURES AND COMPOUND FRACTURES	413
XXIX PERIPHERAL NERVE LESIONS	418
XXX ORTHOPAEDIC TREATMENT TECHNIQUE	430
XXXI AFTER CARE	444
APPENDIX	454
INDEX	459

erent individuals as evidenced by one's ability to recognise people by a characteristic attitude or walk.

Posture The student must acquire a knowledge of normal posture by observation of the living subject. It is said to be present when the head is held erect, the chin in, the spine straight and presenting its normal curves, the shoulders level, the pelvis level, the chest arched, and the belly flat, the hips and knees in extension, and the feet in the plantar grade position.

Posture is greatly influenced by the "build" of the individual, difference in bodily structure producing many variations within the normal pattern. It is also influenced by what is known as *muscle tone*. This is a state of tension in muscle which is maintained by reflex action. Afferent impulses pass to the central nervous system from end organs in muscles, tendons and joints and from the vestibular apparatus and the eyes, these are answered by afferent impulses which maintain a partial contraction of the muscles. Only a few muscle fibres are innervated at one time, so that fatigue is avoided. The degree of reflex tension depends upon the state of the central nervous system, and is also related to the attitude adopted by the subject.

Posture and the nurse The orthopaedic nurse must be acutely aware of her own posture and that of her colleagues and her patients. In her patients, a knowledge of what their posture should be both in bed and afoot, enables her to carry out the surgeon's orders. From observation of her colleagues she will learn the infinite variations in posture which are present in normal individuals. In herself the maintenance of correct posture prevents fatigue strains of the feet and back and helps to preserve a high standard of general health and mental alertness. In many hospital Preliminary Training Schools student nurses are given postural exercises and education in walking. They are also taught the correct method of lifting and turning heavy patients and of helping them in and out of bed. Nursing procedures such as bed making are also taught with emphasis on co-ordinated team work so as to reduce strain to a minimum. The nurse with an upright graceful carriage, who performs her tasks in a smooth effortless manner is a joy to watch and an example to all around her.

In carrying out nursing duties, fatigue and strain (particu

For instance if the surgeon orders continuous traction to a limb, the nurse will see that it is in fact maintained continuously, no matter what the circumstances. In addition to a sound knowledge of the principles of orthopaedic treatment, the nurse must develop an "orthopaedic eye"—an acute awareness of correct body posture and mechanics—so that nothing that interferes with the patient's treatment will escape her notice.

A patient with an acute abdominal condition may be in hospital for a few weeks, *a patient with an orthopaedic condition may be in hospital for many months or even years*. Almost any one can rise to the occasion when nursing an acute surgical case, but it requires the highest qualities of patience and skill to maintain the health and morale of a patient during many months of treatment in hospital. To the uninitiated and especially to the nurse who is accustomed to the "alarums and excursions" of a general hospital, orthopaedic nursing may seem a little tedious. But once she achieves an understanding of the principles of treatment, and of the enormous contribution she can make to the patient's recovery, her work can never seem dull or unimportant.

Nursing of whatever kind is the art of tending the sick, it is essentially practical and cannot be learned from books alone. This book is written in the hope that it will assist the orthopaedic nurse to a deeper knowledge of the needs of her patients, so that she can develop her art to the highest degree.

Some notes on posture, the normal curves of the body, muscle action, the movements of joints, and deformity

Since orthopaedic work is concerned with the form and function of the body, a knowledge of the normal position, structure and function of bones, joints and muscles must be acquired by the student. The following notes may be found helpful.

The surface contours of the body vary enormously in different subjects despite the fundamental similarity of structure and are greatly influenced by the muscular development and the amount of subcutaneous fat. There are also great differences of habit in what is known as *posture* meaning the attitude or carriage of the body. The *stance* and *gait* also vary in diff

erent individuals as evidenced by one's ability to recognise people by a characteristic attitude or walk.

Posture The student must acquire a knowledge of normal posture by observation of the living subject. It is said to be present when the head is held erect, the chin in, the spine straight and presenting its normal curves, the shoulders level, the pelvis level, the chest arched, and the belly flat, the hips and knees in extension, and the feet in the plantar grade position.

Posture is greatly influenced by the "build" of the individual, differences in bodily structure producing many variations within the normal pattern. It is also influenced by what is known as *muscle tone*. This is a state of tension in muscle which is maintained by reflex action. Afferent impulses pass to the central nervous system from end organs in muscles, tendons and joints and from the vestibular apparatus and the eyes; these are answered by afferent impulses which maintain a partial contraction of the muscles. Only a few muscle fibres are innervated at one time so that fatigue is avoided. The degree of reflex tension depends upon the state of the central nervous system and is also related to the attitude adopted by the subject.

Posture and the nurse The orthopaedic nurse must be acutely aware of her own posture and that of her colleagues and her patients. In her patients, a knowledge of what their posture should be both in bed and afoot, enables her to carry out the surgeon's orders. From observation of her colleagues she will learn the infinite variations in posture which are present in normal individuals. In herself, the maintenance of correct posture prevents fatigue, strains of the feet and back and helps to preserve a high standard of general health and mental alertness. In many hospital Preliminary Training Schools student nurses are given postural exercises and education in walking. They are also taught the correct method of lifting and turning heavy patients and of helping them in and out of bed. Nursing procedures such as bed making are also taught with emphasis on co-ordinated team work so as to reduce strain to a minimum. The nurse with an upright graceful carriage who performs her tasks in a smooth effortless manner is a joy to watch and an example to all around her.

In carrying out nursing duties, fatigue and strain (particu

larly of the lower back) can be avoided by observing the following rules —

1 Never stand when it is possible to sit—e.g. when feeding a helpless patient. If the standing position is imperative, raise one foot on a stool, or place one foot in advance of the other and shift the body weight from one foot to the other at frequent intervals.

2 When lifting a heavy patient flex the hips and knees so that the strain is taken on the muscles of the legs, abdomen and hips rather than on those of the back. *Never* lift a weight whether it be an object off the floor or a baby from his cot with the knees straight.

3 Concentrate on learning the correct method of lifting, bed making and ‘turning,’ as taught in the class room. Do not make heroic attempts to perform these tasks alone, bed making for example requires two nurses working in unison, single handed efforts can only lead to discomfort for the patient and fatigue and over strain for the nurse.

The normal curves of the body *The spine* presents four antero posterior curves viz —the dorsal and pelvic curves, concave forwards and the cervical and lumbar curves, concave backwards. The dorsal and pelvic curves are developed first, the cervical curve appears as the growing baby raises his head and the lumbar curve as walking commences. The lumbar curve is always more marked in females than in males due to the greater forward tilt of the pelvis.

The pelvis is normally held so that the anterior superior iliac spines are level and in the same vertical plane as the symphysis pubis. The female pelvis is wider and its forward inclination more marked than in the male.

The lower limbs The femur inclines slightly inwards and presents a mild forward bowing. The inward inclination is accentuated in females owing to the greater width of the pelvis. The tibia inclines very slightly forward and outwards. In the normal subject both knees and both malleoli touch in the standing position and the feet should point straight forwards.

The upper limbs The height at which the shoulders are carried varies in different individuals but normally both shoulders are held at the same level. At the elbow, the forearm bones make an angle of 10 to 15° with the humerus when the

joint is held in extension. This results in an arc convex inwards which is called the 'carrying angle'. It is greater in females than in males to allow the arm to swing clear of the wider pelvis.

Muscle action Movement is produced by a strong contraction of muscles due to a rapid and synchronous discharge of impulses from the nervous system. The extent of muscular contraction required to produce a movement depends on the forces which must be overcome, such as the force of gravity, or there may be other obstructing forces within the body, such as insufficient relaxation of opposing muscles. Each muscle or group of muscles performing a given function is balanced by its "opponent" or "antagonist", having the opposite function, for example flexion of the elbow is carried out mainly by brachialis anticus and brachio radialis whilst the opponent or antagonist is the extensor of the elbow i.e. the triceps muscle. Thus every normal movement involves *group-action* of a number of muscles, with lengthening of some muscles and shortening of others. For instance, in the example given above, on bending the elbow there is contraction and shortening of the flexors of that joint, and relaxation and lengthening of the extensors.

The antigravity muscles are those which are concerned with maintaining the upright position, i.e. the erector spinae, the glutei and the quadriceps.

Paralysis of muscles which is due to a lesion of the lower motor neurone resulting in loss of tonicity is spoken of as "flaccid paralysis". Lesions of the upper motor neurone produce an increase in muscle tone which is spoken of as "spastic paralysis".

Joints The bones of the skeleton are connected to one another at different parts of their surfaces and such connections are termed joints or articulations. These are beautifully constructed mechanisms, clothed and lubricated by synovial membrane and fluid surrounded by capsules and bound together by ligaments. It is important for the nurse to remember that muscles and tendons acting upon and surrounding a joint also act as supporting structures. The degree of movement of which each joint is capable and the means by which it is normally limited should also be studied.

Limitation of joint movement is due to —(1) the shape of

the constituent bones, (2) the restraint of the ligaments, (3) the resistance of muscles (4) contact of the part moved with other structures

The movement of joints is described as follows —

Flexion or bending, *extension* or straightening

Abduction or drawing away from the mid line of the body

Adduction or drawing towards the mid line of the body

Internal and external rotation, or rolling towards or away from the mid line of the body

Circumduction is a combination of all these movements

Individual joints will now be considered

The vertebral column is a flexible rod capable of a wide range of movement — flexion, extension side bending and rotation

The shoulder joint is a ball and socket joint and its movements are greatly aided by the movements of the scapula on the chest wall, as seen by the comparatively wide range of movement which can be developed when the joint is fixed, e.g. by arthrodesis. The glenoid cavity is shallow and does not enclose the humeral head firmly so that the joint is easily dislocated, especially if its muscular supports are lost, as for example in poliomyelitis. Movements permitted are flexion, extension, abduction, adduction and circumduction

The elbow joint is a hinge joint permitting flexion and extension

Supination, turning the forearm palm upwards and *pronation* turning the forearm palm downwards, occur at the superior and inferior radio ulnar joints. For this movement to be pure, it must be performed with the arm held to the side and the elbow flexed to the right angle, otherwise rotation occurs at the shoulder joint

The wrist-joint allows of flexion or *palmar flexion* (i.e. in the direction of the palm) and extension or *dorsi flexion*, abduction or *radial deviation*, adduction or *ulnar deviation*

The first carpo-metacarpal joint of the thumb is capable of very free movement owing to the shape of the articulating surfaces. Movements permitted are abduction, adduction, flexion, extension and circumduction

Opposition describes the rotary movement of the thumb in approximating to the little finger

The hip joint is a ball and socket joint similar in construction to the shoulder joint except that the femoral head fits firmly into the acetabulum so that its stability is much greater. Movements consist of flexion, extension, abduction adduction, rotation and circumduction.

The knee joint is generally described as a hinge joint, though some degree of rotation can occur when the joint is flexed. Otherwise movements are flexion and extension. The stability of this joint is greatly dependent on the surrounding musculature, notably the quadriceps.

The ankle joint is formed between astragalus below and the mortice of the tibia and fibula above. Movements are flexion or *dorsiflexion*, i.e. bending towards the body, and extension or *plantar flexion* i.e. bending towards the ground.

The joints of the foot produce *inversion*, or turning up the inner border of the foot, and *eversion* or turning up the outer border of the foot.

Abduction or *adduction* of the foot also occurs at these joints.

The joints of the body are interdependent in that deformity or limitation of movement of one joint often imposes unnatural mechanical strains on others. For example dysfunction of the hip joint may produce disability of the lumbar spine.

DEFORMITY

A deformity is a malformation of the body or limb. It may be —(1) *Congenital*, that is, present at birth and due to a developmental error or damage to the foetus during pregnancy. (2) *Acquired*, that is due to disease or injury.

A **postural deformity** is due to habitual bad position and is capable of being voluntarily corrected by the patient.

A **structural deformity** is due to architectural changes in the part involved, and cannot be voluntarily corrected by the patient.

Postural deformities may become structural as in course of time soft tissues adapt themselves to position and become contracted and skeletal changes eventually follow.

Compensation for deformity The body weight must always be kept over the centre of gravity. In order to achieve this, a shift of one part of the body will be accompanied by a shift of

another part in the opposite direction, for example, if one leg is shorter than the other the pelvis on that side will be tilted downwards to allow the foot to reach the ground. A corresponding curve of the lumbar spine will follow, and this may be compensated for by a dorsal curve in the opposite direction. Thus it will be seen that each part of the body is mechanically dependent upon the rest.

CHAPTER II

GENERAL PRINCIPLES OF ORTHOPAEDIC TREATMENT

The use of traction Principles of traction Types of traction
Methods of applying traction The optimum position for joint
Management of orthopaedic cases Preparation of patients for
examination

DURING training the nurse may encounter methods of treatment other than those described in this book, but the underlying principles remain the same

Rest In many conditions this requires to be "enforced, uninterrupted and prolonged" (Hugh Owen Thomas) In addition to *general rest* for the whole body, *local rest* is provided by splintage

Treatment of the patient as a whole This includes occupational and diversional therapy and education as well as attention to the general physical and mental health Some notes in this connection will be found in the Appendix at the end of this book Each case receives individual consideration

Physiotherapy This plays an important part in orthopaedic work and in many conditions is an integral part of the treatment (Chap III)

Traction Traction is used for the following purposes —
(a) To gain or maintain bony alignment as in a dislocation or fracture, (b) to secure immobilisation of an inflamed joint, (c) to correct deformity

Principles of traction "Two strong men will suffice by making extension and counter-extension" (Hippocrates 350 B.C.) For every action there is an equal and opposite reaction' (Newton's third law of motion)

Traction on a limb requires a fixed point from which to work or an equal counter traction in the opposite direction

Types of traction (a) *Fixed traction* is traction between two fixed points For example, in the Thomas' bed splint, traction is exerted by extension tapes tied to the end of the splint while counter traction is supplied by the pressure of the ring against the ischial tuberosity (Fig 1) Another example of fixed traction is that supplied by the Jones' abduction frame,

in which the pull of skin extensions tied to extension bows is countered by the pressure of a groin strap (Fig 2)

(b) *Balanced traction* is traction exerted against a weight. For example, extension tapes are tied to a cord which carries a weight running over a pulley fixed to the elevated foot end



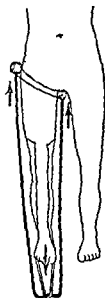

Fig 1

Fixed traction is supplied by the pull of extension tapes tied to the end of a Thomas' bed splint countered by pressure of the ring against the ischial tuberosity (Watson Jones)

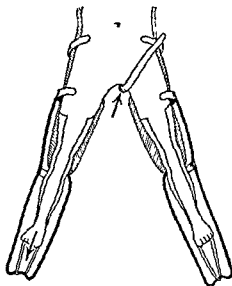

Fig 2

In the abduction frame the pull of skin extension tied to the bows of the frame is countered by the pressure of a groin strap (Watson Jones)

of the bed counter traction is provided by the patient's body weight (Fig 3) *Russell traction* is a special example of balanced traction in which a canvas sling is placed beneath the knee and attached to a weighted cord running over four pulleys, as shown in Fig 244. A modification of this type of traction is shown in Fig 178 (Chapter XVI)

(c) *Combined fixed and balanced traction* A Thomas bed splint is applied in the usual way and extension tapes tied (fixed traction). The splint is then fastened to the raised foot end of the bed, or traction is applied to it by a weight and pulley (balanced traction). In cases in which this type of traction is used the splint may be suspended from an overhead

beam. This makes for easier nursing as the patient's body and splinted limb move about the bed as one unit.

(d) *Sliding bed traction* (Dunn-Hendry bed) The mattress is placed on a wooden surface which slides on roller bearings over the bed itself. The foot of the bed is elevated, and extension tapes are tied to its fixed part. (Fig. 4)

Fig. 3
Balanced traction (See
text) (Watson Jones)

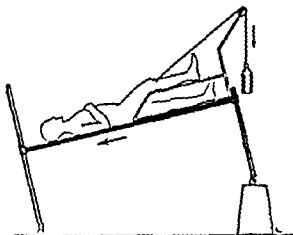

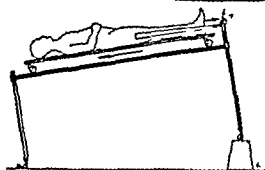

Fig. 4
Sliding bed traction (See
text) (Watson Jones)

Methods of applying traction (a) *Skin traction* In this, the traction force is applied to the skin from whence it is transmitted to the muscles and then to the bone. Skin extensions are made from strapping (either elastoplast extension strapping, Leslie's Holland strapping, Taylor's perforated zinc oxide strapping, or Unna's paste (a mixture of zinc oxide, glycerine, gelatine and water). Collodion covered by ribbon gauze may also be used.

(b) *Skeletal traction* In this, traction is applied directly to a bone. A metal pin is driven through the bone and attached to a stirrup to which the traction is exerted by means of weights. The pin may be a Kirschner wire, a Steinmann pin, or ice tong calipers. (See Figs. 248 and 254.)

in which the pull of skin extensions tied to extension bows is countered by the pressure of a groin strap (Fig 2)

(b) *Balanced traction* is traction exerted against a weight. For example, extension tapes are tied to a cord which carries a weight running over a pulley fixed to the elevated foot end



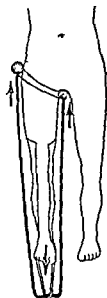

Fig 1

Fixed traction is supplied by the pull of extension tapes tied to the end of a Thomas' bed splint, countered by pressure of the ring against the ischial tuberosity (Watson Jones)

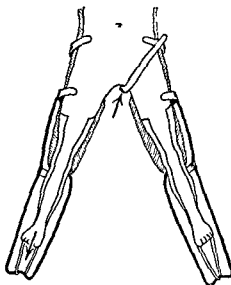

Fig 2

In the abduction frame the pull of skin extension tied to the bows of the frame is countered by the pressure of a groin strap (Watson Jones)

of the bed counter traction is provided by the patient's body weight (Fig 3) *Russell traction* is a special example of balanced traction in which a canvas sling is placed beneath the knee and attached to a weighted cord running over four pulleys, as shown in Fig 244. A modification of this type of traction is shown in Fig 178 (Chapter XVI)

(c) *Combined fixed and balanced traction* A Thomas' bed splint is applied in the usual way and extension tapes tied (fixed traction). The splint is then fastened to the raised foot end of the bed or traction is applied to it by a weight and pulley (balanced traction). In cases in which this type of traction is used the splint may be suspended from an overhead

enjoy them. The atmosphere of an orthopaedic ward should be busy, pleasant and cheerful without being rowdy. Patients are encouraged to take a lively interest in their surroundings and an intelligent (but not morbid) interest in their conditions.

(2) **The nurse-patient relationship** Most orthopaedic cases are in hospital for many months and this in itself calls for special qualities in the nurse, her approach is in the nature of things more personal and friendly than is customary in a general ward. On the other hand, the nurse must not allow herself to become involved in emotional situations which may reflect unfavourably on herself, on her patient and on his fellow-sufferers in the ward. The nurse may often be in a position to receive a patient's confidences, and she should report any cause for anxiety, such as home or monetary difficulties, to the proper quarter.

(3) **Orthopaedic wards** In many hospitals, these are either open on one side or provided with verandahs. In tuberculous patients, open air treatment is essential even in conditions in which it is not essential, the improvement in the health and vigour of the patient is most noticeable.

There are two orthopaedic conditions which should *not* be nursed in an open air ward namely, cases of poliomyelitis or spastic paralysis. These cases should be nursed in a warm room.

Flooring The floor of an orthopaedic ward must not be highly polished, if it cannot be scrubbed, it must be treated with "non-slip" material.

(4) **Beds** Perambulator-wheeled beds are ideal, as they facilitate moving the patient from place to place (Fig. 5). In addition they give him an illusion of freedom and mobility. Bedclothes must be suitable for the time of year and should be suitably arranged to accommodate splintage. Though a ward full of beautifully made beds is a delight to the eye, the patient's comfort must not be sacrificed to tidiness.

Fracture boards are often required, and should be kept always at hand.

(5) **Team work** This is more important in this type of nursing than in any other branch, as many orthopaedic nursing procedures cannot be undertaken by one nurse alone. In large orthopaedic wards bedpan "rounds" should be shared by the

(c) *Pulp traction* A suture is placed through the pulp of a finger or toe and fastened to an extension piece incorporated in a plaster cast

The optimum position for joints The optimum position for a joint is considered to be that in which it is most useful to the patient should it become ankylosed, that is stiff. An inflamed or injured joint is therefore splinted in this position, and deliberately placed in it after the operation of arthrodesis.

Thus the shoulder is placed in about 70° of abduction, 30° of forward flexion and enough external rotation to allow the hand to reach the mouth when the elbow is flexed. The elbow is placed in a little more than right angled flexion, and the forearm in mid rotation depending upon the patient's occupation and wishes. The wrist is held in about 30° of dorsiflexion and in the neutral position as regards radial and ulnar deviation. The fingers and thumb are considered to be in the optimum position when they are in the position adopted in grasping a tumbler. The hip is usually placed in extension unless the lumbar spine or opposite hip is also stiff, when some degree of flexion may be of benefit to the patient. About 15° or 20° of abduction and external rotation is considered useful. The knee is placed in a position just short of full extension and the ankle joint is held so that the foot is at a right angle to the leg. The joints of the foot are placed in the neutral position as regards inversion eversion abduction adduction.

Whenever possible the normal physiological curves of the body are preserved as for example in the spine and in the palmar and plantar arches.

Operative procedures No attempt will be made to describe operations and the student is referred to surgical text books.

MANAGEMENT OF ORTHOPAEDIC CASES

(1) **Discipline.** Although the rules, which make for efficient management and the well being of all, must be carried out discipline cannot be so strictly enforced as in a general ward. Long stay patients must be permitted more latitude as to visitors personal possessions wireless sets and other amenities of life than those in general wards though these things must never be permitted to distress those not in a condition to

can do it in the shortest time, that is, by the most senior nurse on the ward. This should be avoided whenever possible, and each nurse is encouraged to carry out treatment on her own patients. Daily and thorough washing of patients wearing splints and plasters is essential, as to many of these, total immersion in a bath may not be allowed for many months.

(7) Tuberculous patients A special note is necessary with regard to these patients. Most of them have an enormous fund of courage and fortitude which helps them to bear cheerfully the rigours of prolonged treatment in hospital, but occasionally they require special consideration and encouragement. The nurse must adopt a hopeful attitude, whilst avoiding any optimism. These patients must thoroughly understand the necessity for efficient general treatment as well as local fixation so that their co-operation is assured. Occupational and diversional therapy is very valuable, and amusements such as concerts and film shows must be provided. Tuberculous patients are sexually alert, and may require encouragement in exercising self discipline and self control.

(8) Preparation of patients for examination When preparing patients for examination by the surgeon, the following points should be observed —

- 1 The part of the body to be examined must be completely exposed. In the case of the limbs, *both* limbs are exposed so that they can be compared.

- 2 Any splint or appliance worn by the patient is presented for inspection.

- 3 Case notes and X rays are placed near at hand, but not where they can be read by the patient.

The following notes may be found helpful in preparing patients for examination of particular regions of the body —

The spine The patient is completely unclothed except for a garment which covers the genital region and which may be called a "splash," "tidy," "waders," or "bathers." The design of this garment varies in different hospitals but a simple one consists of a short strip of cotton material which is placed between the legs and fastened over the pelvis by means of tapes, as shown in Figs 85 and 87. A dressing gown is then put on and the patient made comfortable on a couch and covered with blankets. He is usually examined first in the lying position.

nursing staff. Such an important nursing procedure should not be delegated to one solitary junior nurse.

(6) **Daily nursing care** The practice (advocated many years ago by the late Dame Agnes Hunt at Oswestry) of holding one nurse personally responsible for a given number of patients, has always been found most satisfactory, particularly amongst long stay cases. In recent years many nursing training schools have adopted "case assignment." Nothing so stimulates a



Fig. 5

A group of children at school in an open air hospital. Note the wheeled beds.

nurse's interest, or so fosters a sense of pride in her work, as to feel that the patient's welfare is her direct concern. The nurse just commencing training can be given easily managed cases to start with and graduate to more difficult ones as her skill and sense of responsibility increases. Whenever possible, she should be present when her patient is seen by the surgeon when he attends the operating theatre, plaster or X-ray room. Every effort should be made to instruct the nurse with regard to nursing procedures, even though it entails the expenditure of valuable time. Shortage of nursing staff often means that any out-of-the-ordinary procedure is carried out by the person who

can do it in the shortest time that is, by the most senior nurse on the ward. This should be avoided whenever possible, and each nurse is encouraged to carry out treatment *on her own patients*. Daily and thorough washing of patients wearing splints and plasters is essential as to many of these total immersion in a bath may not be allowed for many months.

(7) Tuberculous patients A special note is necessary with regard to these patients. Most of them have an enormous fund of courage and fortitude which helps them to bear cheerfully the rigours of prolonged treatment in hospital, but occasionally they require special consideration and encouragement. The nurse must adopt a hopeful attitude, whilst avoiding any optimism. These patients must thoroughly understand the necessity for efficient general treatment as well as local fixation so that their co-operation is assured. Occupational and diversional therapy is very valuable and amusements such as concerts and film shows must be provided. Tuberculous patients are sexually alert, and may require encouragement in exercising self-discipline and self control.

(8) Preparation of patients for examination When preparing patients for examination by the surgeon, the following points should be observed —

- 1 The part of the body to be examined must be completely exposed. In the case of the limbs, *both* limbs are exposed so that they can be compared.

- 2 Any splint or appliance worn by the patient is presented for inspection.

- 3 Case notes and X rays are placed near at hand, but not where they can be read by the patient.

The following notes may be found helpful in preparing patients for examination of particular regions of the body —

The spine The patient is completely unclothed, except for a garment which covers the genital region and which may be called a "splash," "tidy," "waders," or "bathers." The design of this garment varies in different hospitals but a simple one consists of a short strip of cotton material which is placed between the legs and fastened over the pelvis by means of tapes, as shown in Figs 85 and 87. A dressing gown is then put on and the patient made comfortable on a couch and covered with blankets. He is usually examined first in the lying position.

and in suitable cases may be asked to stand and walk. The following articles should be held in readiness —

A tray for neurological examination, containing a tendon hammer, a pin, a wisp of cotton wool, and test tubes for hot and cold water. A tray set for rectal or vaginal examination may also be required. A tape-measure, skin pencil, plumb line and raising blocks should also be held in readiness.

The hip The patient is unclothed except for a dressing gown and modesty garment, and is examined lying. Suitable cases are asked to stand and walk. A tape measure, skin pencil, raising blocks and an angle measure may be required.

The knee As both knees must be exposed, male patients are asked to remove their trousers. Both shoes and stockings are removed, the patient is examined lying and may be asked to stand and walk. An angle measure may be required.

The feet Both shoes and stockings are removed, and the patient may be examined sitting, standing and walking. The shoes are presented for the surgeon's inspection, they should not be new ones, and the patient may be asked to bring those which he habitually wears.

The shoulder The patient is examined sitting. In male patients the shirt and undervest are removed. In females, the blouse or dress is removed, and the undergarments pinned around the trunk below the axillae. A dressing gown or blanket is then placed around the shoulders. An angle measure may be required.

The elbow The sleeves are rolled up well above both elbows. A dress or shirt with tight sleeves should be removed. An angle measure is often required.

The wrist and hand The sleeves are rolled up to the elbow. Wrist watches or other articles of jewellery should be removed. An angle measure may be required.

In cases of injury to the wrist, hand or fingers in which swelling of the extremities is expected (as for example in a Colles' fracture) any rings worn by the patient should be removed forthwith if necessary by means of a ring cutter. Failure to remove a ring may result in gangrene of a finger.

PHYSIOTHERAPY IN RELATION TO ORTHOPAEDICS

The purpose of this chapter is to discuss the relation of physiotherapy to orthopaedics. It is not intended to deal with the details of the various methods of physiotherapy, but to show how they are applied in the treatment of orthopaedic conditions. The methods of physiotherapy are discussed in Chapter IV. The methods of orthopaedics are discussed in Chapter V. The methods of physiotherapy are discussed in Chapter IV. The methods of orthopaedics are discussed in Chapter V.

It has already been stated that physiotherapy is in many cases an integral part of the treatment of orthopaedic conditions. To the nurse such terms as "re-education in walking" or "flow foot exercises" may be merely catch words and the following short notes on the work of the physiotherapist may be found helpful.

It is essential that the physiotherapist engaged in orthopaedic work is herself a trained orthopaedic nurse. This training is the only means by which she can acquire not only a true understanding of the patient's needs but a correct attitude of mind. This attitude of mind enables her to approach the patient in such a way that he is encouraged to work out his own salvation in the improvement or restoration of function. "He must cure himself that is the essential doctrine of physiotherapy" (I. J. Cotton).

The physiotherapist who is also an orthopaedic nurse has other important spheres of activity notably in Plaster rooms and in After-care Clinics. In the latter, her qualifications are essential because many patients who attend these clinics are ordered exercises. It is no more the prerogative of the general trained nurse to give exercises than it is the prerogative of the physiotherapist to nurse an acute abdominal condition neither has the basic knowledge necessary for the work of the other.

Exercises Broadly speaking exercises are ordered for the following purposes: (a) *To retain movements* in joints and normal tone in the muscles controlling them, so that stiffness is prevented as for example in patients who are confined to bed for long periods. (b) *To restore movements* which have been lost owing to disuse, injury or disease of joints. (c) *To redevelop muscles* after disuse, disease or injury, so that joint

and in suitable cases may be asked to stand and walk. The following articles should be held in readiness —

A tray for neurological examination, containing a tendon hammer, a pin, a wisp of cotton wool, and test tubes for hot and cold water. A tray set for rectal or vaginal examination may also be required. A tape-measure, skin pencil, plumb line, and raising blocks should also be held in readiness.

The hip The patient is unclothed except for a dressing gown and modesty garment, and is examined lying. Suitable cases are asked to stand and walk. A tape measure skin pencil, raising blocks and an angle measure may be required.

The knee As both knees must be exposed, male patients are asked to remove their trousers. Both shoes and stockings are removed the patient is examined lying and may be asked to stand and walk. An angle measure may be required.

The feet Both shoes and stockings are removed, and the patient may be examined sitting standing and walking. The shoes are presented for the surgeon's inspection they should not be new ones, and the patient may be asked to bring those which he habitually wears.

The shoulder The patient is examined sitting. In male patients, the shirt and undervest are removed. In females, the blouse or dress is removed and the undergarments pinned around the trunk below the axillae. A dressing gown or blanket is then placed around the shoulders. An angle measure may be required.

The elbow The sleeves are rolled up well above both elbows. A dress or shirt with tight sleeves should be removed. An angle measure is often required.

The wrist and hand The sleeves are rolled up to the elbow. Wrist watches or other articles of jewellery should be removed. An angle measure may be required.

In cases of injury to the wrist hand or fingers in which swelling of the extremities is expected (as for example in a Colles fracture) any rings worn by the patient should be removed forthwith if necessary by means of a ring cutter. Failure to remove a ring may result in gangrene of a finger.

Cases which require careful re-education of muscles or groups of muscles are treated individually, though they may graduate to classes during later treatment for exercises of a general nature

Home exercises These should be simple and fool proof. It is better for the patient to perform three exercises correctly than a dozen incorrectly. The patient is also instructed in such active use as is fitted to his condition, for example, a patient with a wrist immobilised in plaster for a Colles fracture should carry out any light work which does not involve wetting the plaster.

Postural exercises These are exercises which are given to restore the poise and balance of the whole body. Special emphasis is placed on re-education of the erector spinae, the abdominal and gluteal muscles and the quadriceps. Though postural exercises are used in particular for correction of postural defects they are often in fact part and parcel of the physiotherapeutic treatment of many varied conditions, because a patient must be treated as a whole and not merely as a knee or "a hip."

Exercises of this nature are given in a "table", that is, they are arranged in an orderly manner so that different groups of muscles are exercised in turn. Simple, easily performed movements are given at first, and gradually progressed as muscle power and co-ordination improves. Breathing exercises are very important and re-education in correct heel and toe walking is an essential part of the treatment.

The use of apparatus Many appliances have been devised as aids to physiotherapy. The ones in general use include walking machines, stationary bicycles and rowing machines, and various elaborate arrangements of slings and pulleys. Though this equipment is desirable, it is by no means essential. The only essential equipment for successful treatment is the knowledge and enthusiasm of the physiotherapist and the co-operation of the patient.

Other forms of physiotherapeutic treatment *Massage* is not often ordered in orthopaedic practice, though it is useful in improving circulation and is enjoyed by the patient.

Electrotherapy Faradism is used to produce muscle contraction by stimulation of the nerve endings. Galvanism also

movement is controlled (d) *To restore muscle balance, as in poliomyelitis or spastic paralysis*

Types of exercise Exercises are classified according to whether the movements performed are active, assisted, resisted or passive movements

An active movement is one performed by the patient himself

An assisted movement is an active movement performed by the patient but assisted by the physiotherapist or by some mechanical device

A resisted movement is one performed against resistance, which may be supplied by the force of gravity the physiotherapist, or by a mechanical device such as a weight attached to the limb

A passive movement is performed not by the patient himself but by the physiotherapist. Passive movements are given only in those cases in which it is necessary to *retain movements* in joints as in poliomyelitis or some other nerve lesion. In such conditions, the joints are normal, but cannot be actively moved because the muscles are paralysed. Movement must therefore be retained so that when recovery of the muscles takes place, their function is not hindered by stiffness of the joints. In giving these movements, the physiotherapist holds the limb and carries the joint through its full range of movement without overstretching it in any one direction

Passive stretching to joints which are stiff from disuse, disease, or injury is absolutely forbidden. Passive stretching will produce a reaction in the joint manifested by pain and swelling and the formation of further adhesions, so that instead of movement being recovered, stiffness will actually increase and become permanent. The only person qualified to manipulate a stiff joint is the surgeon. A manipulation is followed at once by active exercises *not by passive stretching*. Further reference to the dangers of passive stretching will be found in Chaps XXIV and XXV

Exercise classes When possible, exercises are given in classes. The patient feels that there are others in the same boat as himself. The competitive spirit is encouraging and boredom is avoided. Exercises are often performed to music and games are used as well as formal exercises, especially in children

on the crutches, leaning a little forward with the crutches about a foot in front of him. It is best to commence by standing for increasing periods each day before actual walking commences encouraging the patient to look round the room meantime. Next, he should lift first one leg then the other from the floor several times without actually taking a step forward. (2) When the patient is confident of his balance instruct him to place the right crutch forward then the left foot the left crutch follows and finally the right foot. One crutch is always kept forward to prevent the patient from falling. The crutches and the feet must be placed forward in short steps of equal length.

Tripod walking is employed in patients with extensive paralysis of the legs and trunk. The crutches are placed well forward and out to the sides, and the patient leans forward between them, so that the crutches form two arms of a tripod and the body a third. (Figs 130 and 219.) When balance is assured first the right and then the left crutch is placed a short distance forward and the legs are drawn towards them as one unit.

Walking with sticks is ordered in patients who are not so disabled as to require crutches but who need support. In general the patient requires two sticks when he first becomes ambulant. They are used in the same manner as crutches placing the right stick forward, the left foot following then the left stick and the right foot. One stick may then be discarded indoors, then outdoors until the patient can dispense with this support altogether.

Walking in a caliper If the caliper is "long", that is, weight relieving the patient is tempted to clean the ground by swinging the caliper out sideways this must not be allowed. The patient is first taught to stand in the caliper do not allow him to progress by clutching at the wall or the furniture, start off with the feet side by side and about six or eight inches apart, so that the bodyweight is evenly distributed over a wide base. Instruct the patient to *lift* the caliper forward, not swing it to take a short step, and to bring the sound leg forward beside it. As confidence increases, the sound leg passes the splinted one in a short but even and normal step.

Method of negotiating steps To go upstairs, the sound foot is placed on the step above and the splinted foot is then

produces muscle contraction by stimulation of the muscle fibres themselves. Other forms of electrotherapy such as diathermy may be ordered, but a description of such treatment is outside the scope of this book.

Radiant heat is frequently ordered for the relief of pain and the improvement of local circulation.

Heliotherapy Artificial sunlight is ordered in the absence of natural sunlight in cases of rickets or of general debility. Local artificial sunlight may be ordered in the treatment of wounds.

Hydrotherapy (exercises in water) is valuable for such conditions as poliomyelitis (Chap XXII).

Re-education in walking is ordered when this function has been interfered with by disease, injury or deformity of any part of the body. In all cases it is essential that the patient is taught to *stand* unassisted before actual walking is attempted, especially if he has been bedridden for a long period. When balance is assured, the following instructions are given: (1) The body weight must be taken equally on both legs. (2) Steps must be short and of equal length. (3) The toes must point straight forward. (4) The heel strikes the ground first, at the moment weight is taken on the foot which is in front, the *knee is pressed back* by the action of the quadriceps, and the patient rises on the toes of the foot which is behind. (5) The knee on that side is then flexed to 'follow through' the step but *it must be straight at the moment at which it takes the bodyweight*. The patient must practise this 'heel and toe' exercise in 'slow motion' until it becomes his habitual manner of walking. Extension of the knee must be insisted upon at every step, especially after knee injuries.

The use of crutches Crutches must be of such length, and the hand rests so placed, as to allow the weight to be taken on the hands and not in the axillae. Axillary crutches should be comfortably padded and a careful watch is kept for crutch palsy. If it occurs the crutches are temporarily discarded. In children, the crutches must not become outgrown.

Elbow crutches are sometimes used especially in cases in which they are required permanently.

Walking on crutches A patient who is able to move each leg separately is given the following instructions: (1) He stands

CHAPTER IV

PLASTER OF PARIS TECHNIQUE

Preparation of plaster bandages Plaster slab Requirements for application of plaster Method of soaking a plaster bandage Application of a plaster cast Nursing care immediately after application of plaster Daily nursing care of patients wearing plaster Indications of a plaster sore Treatment of plaster sores Application and care of special plasters Plaster jackets Hip spicas Nursing care of patients in plaster jackets and spicas Instructions to outpatients wearing plaster Removal of plaster Plaster beds Turning cases Plaster shells Splint casts Record casts

PLASTER of paris consists of calcium sulphate, which is obtained as gypsum and rendered anhydrous by calcination, when mixed with water it swells and sets rapidly, to form a hard cement

Plaster bandages are made by rubbing prepared plaster in to strips of crinoline A proprietary brand such as "Gypsona" may be used, especially for small light casts for the hand or fingers Home made bandages are cheaper and more durable, and are used for weight bearing casts

Preparation of plaster bandages Requirements —

(1) *Crinoline* is supplied in packets, but time and labour is saved by the use of "Plaserin", which is sold in rolls 4 yds X 2 ins, 5 ins, 6 ins, or 7 ins If this is not used, the crinoline is torn (not cut) into strips of the required length and width Each bandage must be torn separately, about $\frac{3}{4}$ ins wider than the width required Remove seven threads from each side, otherwise these will become detached when the bandage is used and form strands which may cause pressure sores and/or interference with circulation

(2) *Fine Italian dental plaster* This must be stored in a dry place and will not keep for longer than about three months Stale plaster will not work or set properly, and crumbles in use

Method Place a mound of plaster on a smooth topped table the plaster must be free from lumps Unroll a short strip of the crinoline bandage, cover it with plaster and smooth it in until all the meshes are filled The bandage is lightly rolled as it becomes impregnated with plaster (Fig 6) If

lifted on to the same step. To go downstairs, the splinted foot is placed on the step below, then the sound one. The same instructions apply in any case in which splintage fixes the knee and/or the hip.

Sitting in splintage which fixes the hip. A high, hard upright chair is generally preferred to an arm chair. The patient stands with his back to the chair, a little in front and to the side of the affected hip, he flexes the sound knee and lowers the buttock of the unaffected side on to the seat. Patients in splintage which fixes the hip and/or the knee can go to the cinema if they occupy the end seat of a row, so that the splinted limb projects into the centre aisle.

Permanent stiffness of the hip does not prevent the patient from leading a normal life. In one instance, arthrodesis of the hip has not prevented a young woman from training as a nurse, another patient with permanent stiffness of *both* hips is able to climb trees. In young subjects, the lumbar spine develops such a wide range of movement that stiffness of the hip passes almost unnoticed.

Stiffness of the knee is not more disabling, but it is more noticeable as the limb sticks out, for example, when travelling in public vehicles. This however does not prevent the patient from following normal pursuits.

fully, or the plaster will be shaken out of the meshes of the crinoline

Plaster slabs are made in two ways —

(1) *Dry slabs* are prepared beforehand. Instead of rolling the crinoline when the plaster is smoothed in, fold it backwards

Fig. 8

Trolley set for application of plaster

and forwards on itself until it forms a slab of not less than six layers (Fig. 7). Slabs are generally prepared in sizes 18 ins \times 4 ins, 24 ins \times 5 ins and 28 ins \times 7 ins. The completed slab is folded "ends to middle" and stored in the same manner as a bandage.

(2) *Wet slabs* are made as required and applied at once. A plaster bandage is soaked, then folded over and over on itself on a glass or enamelled surface, and applied to the limb.

Requirements for application of plaster

(1) *Bandages and slabs* of the correct size

(2) *Deep bowls or buckets of water* in which to soak the bandages. The water should be comfortably warm to the hand. Cold water will retard setting, especially if alum or borax is

it is rolled too tightly, it will not soak, if rolled too loosely, the middle falls out when the bandage is used. Only experience



Fig 6
Preparing plaster bandages (*Watson Jones*)



Fig 7
Preparing dry plaster slabs (*Watson Jones*)

can teach the amount of plaster necessary. too much plaster in a bandage makes a frail cast. too little a bulky and expensive one. The bandages are then laid flat in biscuit tins marked with the different sizes. Always handle the bandages and tins care-

(6) Any special apparatus such as an orthopaedic table, hip prop, or head suspension apparatus should be placed in readiness.

To soak a plaster bandage Drop the bandage into the water and leave undisturbed until the bubbles cease to rise. Do not attempt to hurry it by squeezing it in the water. Grasp the bandage at each end and squeeze gently towards the middle, do not shake it or wring it, free the end and hand it to the operator. As the bandage is lifted from the bucket, a fresh one replaces it, lifted with a *dry hand* or small lumps will collect on the bandage. Do not splash the bandages which are put out ready for use, a splashed bandage will contain hard lumps which will cause pressure sores.

Application of a plaster cast

In suitable cases vesting or padding is applied beforehand otherwise it is applied when the patient has been placed in position. *The surgeon will hold the limb in the correct position throughout the procedure, while the nurse applies the plaster.* It is most essential that the correct position is maintained continuously. A plaster cast will not benefit a patient unless it is correctly applied in a correct position. Never attempt to correct position by pulling on a plaster bandage or by changing the position of the limb when the plaster is partly applied. Such attempts will be met only by disaster. Creases or ridges will form at the point where the bandage is pulled or where movement takes place, and pressure sores and/or interference with circulation are certain to occur. Routine changes of plaster are frequently delegated to the nursing staff, when a responsible person will hold the limb while the cast is applied.

To apply a plaster bandage The bandage is *rolled* round the limb, and contact between it and the part to which it is being applied must always be maintained. *Do not pull the bandage away from the limb, or the edge may form a tight strand.* The edge of a bandage should never coincide with the line of a joint. When changing direction so as to follow the contour of the limb, take a tuck at the upper or lower edge of the bandage. Always cover two thirds of the previous turn, and smooth the plaster continuously with the free hand. A cast

added Hot water, and the addition of salt, hastens setting In general these additions are unnecessary The water should be changed frequently, or the bandages will be slow in soaking and the centres will tend to fall out When emptying buckets, drain off the water and empty the sediment into a dust bin, otherwise it will set in the drains Most plaster rooms are fitted with a specially built sink to prevent this

(3) *Padding* under plasters is used in recent injuries or after operations, in anticipation of reactionary swelling Unpadded plasters provide better immobilisation and are used when swelling is not expected They are applied directly to the skin or over stockinette which is supplied in rolls of various sizes



Fig 9

Instruments used in the plaster room—shears, openers, Bohler's scissors saw, plaster knives

Bony prominences may be protected by splint wool*, grey felt, white adhesive felt or double faced wool rolls—(“Orthoband” wool bandages) Grey felt or stockinette may require to be stitched so a needle and cotton should be provided

(4) *Protective boots and gowns* are worn by the operators gloves may be required for the surgeon Cotton covers are used to protect bedclothes and pillows covered with waterproof material are placed beneath wet plasters

(5) *Plaster knives* are required for trimming A plaster knife should have a large handle which is easily grasped, so that it is not liable to slip It must be very sharp Lanoleum or cobblers knives are satisfactory it is dangerous to use discarded scalpels

* The plint wool referred to is heet wadding This is used in preference to cotton wool because it is non absorbent and does not become lumpy

A.B The smooth side of the wadding is placed next to the skin.

(2) **Drying** The appearance of a plaster sore is always blamed on the plaster room staff. Though it may indeed be the result of a badly applied plaster, it may also be due to mismanagement during the drying period. A fracture board is placed beneath the mattress to prevent sagging of the plaster. The patient is received on to pillows arranged so that while the plaster is supported in its entirety, bony prominences such as the heels, the sacrum or the iliac spines are not receiving direct pressure (Fig 10). *In no circumstances must these prominences rest on a hard surface.* When possible, patients in jackets and spicas should commence the drying period lying on the face. Drying of plasters is best done in the open air otherwise in a warm room, a room with a coal fire is ideal. A wet plaster must not be covered, it dries by the evaporation of moisture, and covering the plaster delays the process. Areas not enclosed in plaster can be covered with a shawl or a strip of blanket. A newly applied plaster feels very hot and later becomes intensely cold. A dry plaster is the same temperature as the patient's body, and is resonant on percussion. Hot water bottles may be arranged round a cast: they must be covered, and *must not touch the cast, or a severe burn may result, especially in an unconscious patient.* It is doubtful whether they are of any real use, other than for keeping the patient warm, because they dry the plaster only in patches and predispose it to cracking. A plaster cast should be dried as it is applied: that is, as one homogeneous mass. *Heat cradles* are not used unless rapid drying is a dire necessity, because casts dried in this manner are very brittle. Great care must be taken to prevent burns and overheating. The patient must not be left unattended whilst under the heat cradle.

(3) **Turning** Patients in large casts such as jackets and spicas should be turned four or six hourly to ensure even drying. Two nurses are required to turn a patient in a spica and more may be needed. Lift the patient to the side of the leg which is enclosed in plaster, and roll him over on the free one. If turned on to the enclosed leg, the spica will crack. A double spica must be turned in the air. Sitting cases—for example, shoulder spicas—can sit in a warm room. All plasters should be allowed a minimum of forty eight hours to dry and large casts may require a longer period. Walking in a newly

which is perfectly smooth is not likely to cause pressure sores, and the smoothing will cause each layer of plaster to adhere to the previous one. Air spaces weaken a plaster, and indeed, a complete cast should not be a series of layers but one homogeneous mass.

Slabs These are applied wet and sloppy. In limb casts it is usual to commence application with a smoothly moulded slab; otherwise they are applied at strategic points where added strength is required, for example, behind and in front of the hip joint in a hip spica. Cover the slab at once with a bandage, otherwise it will not merge with the rest of the cast.

Moulding The plaster is very carefully moulded over bony prominences, using the thenar and hypothenar eminences of the hand rather than the fingers. Speed is essential when applying plasters but the comfort of the patient is the first consideration. It is wicked to apply a plaster roughly, and then polish the outside. *The patient feels the inside.* Aim for neatness and smoothness first, and speed will come with practice. Only experience can teach the number of bandages required for a particular cast; it should be as light as possible; a heavy plaster is not necessarily an efficient one.

Trimming The edges of the cast are trimmed with a sharp knife. Edges should be smooth and rounded. Sharply angled edges—for example at the groin in a hip spica—make the plaster more liable to crack. If stockinette is used, it can be turned over the edges and secured either with a strip of Gypsona or with flour paste. Alternatively it can be secured with adhesive strapping when the plaster is dry.

Nursing care immediately after application of plaster

(1) **Handling** A wet plaster must be handled with the greatest care. *The cast must be supported in its entirety*, for instance never lift a hip spica by the leg only, or it will be certain to crack at the hip or the knee. Do not dig the fingers into a wet plaster; use the thenar and hypothenar eminences of a relaxed hand. Do not attempt to move the patient until the plaster has set. Plasters set more slowly in a hot, humid atmosphere or if applied over a great deal of padding. Before the patient returns to the ward, excess plaster is cleaned from the skin with warm water using no soap.

Examine the plaster for cracks or limpness, report these at once. A cracked or limp plaster is not functioning as a splint. A metal back splint may be bandaged on to a cracked plaster as a temporary measure. The cast is then either renewed or repaired with a plaster slab and bandage. Ambulant patients must be kept in bed pending repair or renewal of broken plasters.

Plaster sores. These occur from the following causes —

(1) *Pressure* due to carelessness in moulding, handling or drying, or to insufficient protection of bony prominences. Sores at the edge of a plaster may be due to roughness or tightness.

(2) *Friction*, as when a loose plaster rubs against a bony prominence.

(3) *Foreign bodies* inside the plaster, such as crumbs, beads or coins.

(4) *Delay in repairing cracks*, so that the rough edges chafe the skin.

Indications of a plaster sore include the following —

(1) Itching, beneath the plaster.

(2) A burning pain, this is characteristic and must on no account be ignored. If pressure continues the tissues become anaesthetic and the pain disappears because a deep sore has developed. It should be remembered that a loose plaster is as likely to cause sores as one which is too tight.

(3) Rise of temperature.

(4) Disturbed sleep, the night nurse must report restlessness or night cries.

(5) Fretfulness, especially in children.

(6) An area of local heat on the plaster.

(7) Swelling of the fingers or toes once reactionary swelling has subsided.

(8) An offensive smell.

(9) The appearance of a discharge.

Treatment of plaster sores. Cut a window in the plaster by sawing out a small square over the suspected area. Lift the cut out section away and gently remove the padding until the skin is exposed. Sloughing wounds require a moist dressing until the sloughs separate, then a dry dressing which is changed once weekly. The window is then packed with felt or wool, and the piece of plaster which has been removed is re-

applied leg plaster is not permitted for at least forty eight hours, and in large casts it is better to defer weight bearing for three days

(4) **Inspection of the extremities is essential, especially after operations or recent injuries** Note the temperature and colour of the fingers or toes whether there is pallor, cyanosis,



Fig 10

Double hip spica supported on pillows

swelling, or loss of movement *Report any of these findings at once* The fingers or toes must be *warm and rosy*, and must flush quickly with blood on release of digital pressure If there is any doubt as to the circulation it may be necessary to split the plaster, this must be done *from top to bottom* down one or both sides *the plaster and any padding beneath it is divided down to the skin* Alternatively, the cast is bivalved and the top half removed Some surgeons insist that casts applied post operatively are split before the patient leaves the theatre

Daily nursing care of patients wearing plaster

Examine the patient himself, note the general appearance question him as to his comfort *Never ignore a complaint* even if the patient seems unduly fussy Be certain that full movement of joints not immobilised is being preserved if ambulant note the gait be on guard against deformity of other parts

which is placed so that it projects over the extremity. The plank is then pulled out at the bottom and secured. In heavy patients it may be necessary to use a cast of aluminum in the axilla. This is better than a supporting strut which prevents the patient from removing clothing. The internal capsule of the humerus is protected by a felt rim. Where possible drainage is commenced with the patient in the sitting position. (Fig. 171)

Fig. 1.

Left arm—above elbow plaster supported by a collar and cuff. Right leg—above knee plaster. Left leg—below knee plaster. Note that in this photograph the feet appear to be held in equinus. This is a great mistake. Unless otherwise ordered the foot is always held at a right angle to the leg.

Knee guarding plasters extend from the groin to just above the malleoli. It may be necessary to apply elastoplast beneath the plaster from the toes to mid calf in order to prevent swelling of the foot, otherwise a rim of felt is placed beneath the lower edge of the plaster to prevent it from slipping down the leg. The plaster may be applied skin tight or over steel netting and the head of the fibula may require protection. Unless otherwise ordered, the knee is held a few degrees short of full extension.

Above knee plasters extend from the groin to the web of the toes. The plaster is carefully moulded round the knee, the

applied and secured with adhesive tape or a plaster bandage. This is to prevent swelling through the window. A sore due to the edge of a plaster should not be treated by cutting the offending edge horizontally. This will only produce another sore higher up. Split the edge longitudinally and insert a piece of adhesive felt, sticky side towards the plaster. Bind firmly with adhesive tape, this will relieve the pressure.

Dermatitis occasionally occurs during plaster fixation in patients whose skins are delicate. Treatment consists of talcum powder blown through a window in the plaster.



Fig 11
Wrist plaster

Blisters may appear over an unprotected area after an injury. Treatment consists of aspiration of the blisters and the application of talcum powder.

Notes on the application and care of special plasters

Wrist plasters extend from the head of the radius to the knuckles, if they are carried only half way up the hand, the fingers will swell. Unless otherwise ordered, the plaster extends only to the transverse creases in the palm so as to allow full flexion of the metacarpophalangeal joints and approximation of the thumb and little finger. (Fig 11)

Elbow plasters extend from just below the axilla to the knuckles and unless otherwise ordered, are supported in a sling or collar and cuff. (Fig 12)

Shoulder spicas Unless the patient is under anaesthesia a shoulder spica can be applied as he sits on a stool. Otherwise it is applied on a shoulder prop. (Fig 13) alternatively the patient lies on a thin narrow plank of smooth polished wood

which is placed so that it passes over the end of the limb. The plaster is then pulled out at the foot and secured. In heavy patients it may be necessary to use a support of aluminum in the axilla. This is better than a supporting strut which prevents the patient from wearing clothing. The internal epicondyle of the humerus is protected by a felt rim. When the plaster is removed, it is increased with the patient in the sitting position (Fig. 17).

Fig. 17.

Left arm—above elbow plaster supported by a collar at elbow. Right leg—above knee plaster. Left leg—below knee plaster. Note that in this photograph the feet appear to be held in equinus. This is a great mistake. Unless otherwise ordered the foot is always held at a right angle to the leg.

Knee guarding plasters extend from the groin to just above the malleoli. It may be necessary to apply elastoplast beneath the plaster from the toes to mid calf in order to prevent swelling of the foot. Otherwise a ring of felt is placed beneath the lower edge of the plaster to prevent it from slipping down the leg. The plaster may be applied skin tight or over stockinette and the head of the fibula may require protection. Unless otherwise ordered the knee is held a few degrees short of full extension.

Above-knee plasters extend from the groin to the web of the toes. The plaster is carefully moulded round the knee, the

applied and secured with adhesive tape or a plaster bandage. This is to prevent swelling through the window. A sore due to the edge of a plaster should not be treated by cutting the offending edge horizontally. This will only produce another sore higher up. Split the edge longitudinally and insert a piece of adhesive felt, sticky side towards the plaster. Bind firmly with adhesive tape, this will relieve the pressure.

Dermatitis occasionally occurs during plaster fixation in patients whose skins are delicate. Treatment consists of talcum powder blown through a window in the plaster.



Fig 11
Wrist plaster

Blisters may appear over an unprotected area after an injury. Treatment consists of aspiration of the blisters and the application of talcum powder.

Notes on the application and care of special plasters

Wrist plasters extend from the head of the radius to the knuckles. If they are carried only half way up the hand, the fingers will swell. Unless otherwise ordered, the plaster extends only to the transverse creases in the palm, so as to allow full flexion of the metacarpophalangeal joints and approximation of the thumb and little finger (Fig 11).

Above elbow plasters extend from just below the axilla to the knuckles and unless otherwise ordered are supported in a sling or collar and cuff (Fig 12).

Shoulder spicas Unless the patient is under anaesthesia a shoulder spica can be applied as he sits on a stool. Otherwise it is applied on a shoulder prop (Fig 13). Alternatively the patient lies on a thin narrow plank of smooth polished wood.

Suspended by head traction (Fig 14)

Lying on a hip prop or orthopaedic table

Suspended between two tables, or suspended by the heels
(hyper extension jacket for fracture of the spine)



Fig. 14

Application of a plaster jacket in head suspension. The patient is suspended so that only the toes touch the floor

Drying is preferably commenced either sitting or in the prone position

A double layer of vesting may be placed beneath a plaster jacket, the upper one only being adherent to the jacket, the vest nearest the skin can then be rubbed up and down the body as a "scratcher". Alternatively, a strip of bandage is placed down the plaster next to the skin and is used for the

malleoli, and the arches of the foot, and must not prevent full flexion of the metatarso phalangeal joints

Below knee plasters are trimmed sufficiently at the top to allow full flexion of the knee. The head of the fibula and the malleoli may require protection. For walking plasters the sole is reinforced and a boot is worn. This may be any large old boot or one which is specially made. A walling iron may be ordered but this sometimes produces an unnatural gait. A

Fig. 1.

A shoulder prop. The pelvis rests on the box when the shoulder spica is completed the box is removed and the patient moved downwards so that the prop slides from beneath the upper end of the spica.

wooden rocker is used in some hospitals. It should be mentioned that wearing a plaster where the sole is reinforced or a rocker or iron applied produces inequality in the length of the limbs and it is usually necessary to apply a raising to the shoe on the sound side. It is important that the patient is taught to walk correctly. If such a plaster digs into the base of the toes, it usually means that the sole has softened and requires reinforcement. Cutting the plaster away on the dorsum of the foot will produce swelling of the foot and toes.

Plaster slippers are shaped as the name suggests. In some conditions the toes are covered completely except for the tips.

Plaster jackets may be applied with the patient in one of the following positions —

Standing between two upright supports Sitting

Suspended by head traction (Fig 13)

Lying on a hip prop or orthopaedic table

Suspended between two tables, or suspended by the heels
(hyper extension jacket for fracture of the spine)



Fig 14

Application of a plaster jacket in head suspension. The patient is suspended so that only the toes touch the floor

Drying is preferably commenced either sitting or in the prone position

A double layer of vesting may be placed beneath a plaster jacket, the upper one only being adherent to the jacket, the vest nearest the skin can then be rubbed up and down the body as a 'scratcher'. Alternatively, a strip of bandage is placed down the plaster next to the skin and is used for the

malleoli, and the arches of the foot, and must not prevent full flexion of the metatarso phalangeal joints

Below knee plasters are trimmed sufficiently at the top to allow full flexion of the knee. The head of the fibula and the malleoli may require protection. For walking plasters, the sole is reinforced and a boot is worn. This may be any large old boot or one which is specially made. A walking iron may be ordered, but this sometimes produces an unnatural gait. A

Fig. 13

A shoulder prop. The pelvis rests on the box, when the shoulder spica is completed the box is removed and the patient moved downwards so that the prop slides from beneath the upper end of the spica.

wooden rocker is used in some hospitals. It should be mentioned that wearing a plaster where the sole is reinforced or a rocker or iron applied produces inequality in the length of the limbs and it is usually necessary to apply a raising to the shoe on the sound side. It is important that the patient is taught to walk correctly. If such a plaster digs into the base of the toes, it usually means that the sole has softened and requires reinforcement. Cutting the plaster away on the dorsum of the foot will produce swelling of the foot and toes.

Plaster slippers are shaped as the name suggests. In some conditions the toes are covered completely except for the tips.

Plaster jackets may be applied with the patient in one of the following positions —

Standing between two upright supports Sitting

Suspended by head traction (Fig 14)

Lying on a hip prop or orthopaedic table

Suspended between two tables, or suspended by the heels
(hyper extension jacket for fracture of the spine)



Fig. 14

Application of a plaster jacket in head suspension. The patient is suspended so that only the toes touch the floor

Drying is preferably commenced either sitting or in the prone position

A double layer of vesting may be placed beneath a plaster jacket, the upper one only being adherent to the jacket, the vest nearest the skin can then be rubbed up and down the body as a "scratcher". Alternatively, a strip of bandage is placed down the plaster next to the skin and is used for the

same purpose. In general this is unnecessary and does more harm than good. In female patients the breasts are either enclosed completely in the plaster or left out altogether, in most cases the patient is more comfortable if they are enclosed.

Abdominal window. A window or 'blow hole' may be cut over the abdomen in jackets and spicas. This is not a

Fig 15

A hip prop. The pelvis is supported by the prop and the shoulders rest on the box as shown in Fig 16.

routine procedure but is necessary in emphysematous patients or to relieve abdominal distention. Except in an emergency, a window is not cut until the plaster is dry.

Hip spicas are applied on an orthopaedic table, or on a hip prop screwed to an ordinary table (Fig 15). The shoulders are then supported on a box of suitable height. The spica extends from the nipple line to either above or below the knee on the affected side. The foot may or may not be included. Double spicas enclose the sound leg to just above the knee and both legs may be joined by a strut. The position of the limb will be decided by the surgeon. Unless otherwise ordered, the hip is held in extension and neutral rotation. The degree of

abduction depends upon the condition. In the absence of specific orders the limb is placed in the neutral position. The knee is held in 5° or 10° flexion, and the foot, if included is held at a right angle and in neutral rotation. The anterior superior iliac spine, the inner border of the patella, and the inner border of the great toe must be in the same straight line. The spica is trimmed at the groin sufficiently to allow for nursing.



Fig. 16

Application of a plaster hip spica. The hip prop and the box which supports the shoulders is shown in Fig. 15.

It is trimmed round the buttocks at the level of the tip of the coccyx and in a single spica enough is cut away in front to allow right angled flexion of the sound hip.

Nursing care of patients in plaster jackets and spicas

Patients in large heavy body casts require special care.

(1) **Preparation** If the patient has never been immobilised before he will be more comfortable if an enema or aperient is given so that the bowels are evacuated before the plaster is applied. This is advisable even in routine changes of large plasters, because an adequate bowel movement before the plaster is applied ensures that in most cases the patient need not be lifted on to a bedpan during the most important part of the drying period, i.e. the first twelve hours.

(2) **Position in bed** When the plaster is first applied, the patient is received on to pillows as already described. In children, the pillows are removed in forty eight hours when the plaster is dry, but adults generally prefer to retain them. They are arranged so that one or two support the lumbar spine, one is placed beneath the shoulders, one beneath the knees and as many beneath the head as the patient finds comfortable. In the case of a hip spica, one or two pillows between the legs, one

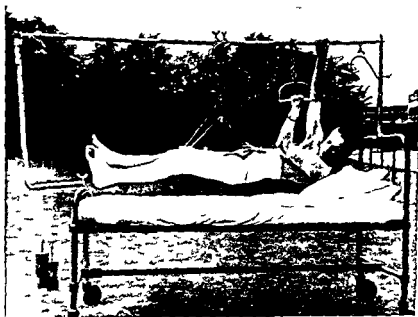

Fig 17

Heavy patients in large plasters may lift themselves for nursing purposes if they are suspended by an arrangement of cords, weights and pulleys as shown in this illustration. Note also the ideal surroundings in which the patient is being nursed.

under the lumbar spine and two or three under the shoulders and head will enable the patient to lie on the side of the leg which is enclosed in plaster. *This manœuvre is never attempted until the plaster is thoroughly dry.* Children and such adults as can tolerate the position should spend part of the day lying on the face. Helpless patients in heavy plasters must be turned from front to back or from side to side four hourly throughout the day and at night are fixed up in the position they find most comfortable.

In very heavy patients wearing plaster spicas suspension

by means of weights and pulleys attached to an overhead beam may be ordered (Fig. 17). This enables the patient to raise himself for nursing purposes and helps to prevent the complications of prolonged recumbency.

(3) **Exercises** Movement in bed is encouraged once the plaster is thoroughly dry, exercises are given for joints not immobilised and breathing exercises may be ordered in patients who show a tendency to develop chest complications.

(4) **The daily toilet** is carried out in much the same manner as that described for a patient on a frame (Chap. X) except that the patient can be turned on to the side of the immobilised leg (in the case of a spica) for washing and attention to the buttocks. The edges of the plaster are kept clean, smooth and dry and talcum powder is dusted along all plaster edges and between all skin folds. A pulley over the head of the bed enables the patient to lift himself for bedpans to be given. *Female patients must be taught to use a urinal.*

(5) **Complications** If the patient is confined to bed be on guard against the following complications —

(a) Bronchitis especially in the very young, the aged, the corpulent and the alcoholic.

(b) Renal calculi from prolonged recumbency.

(c) **Abdominal conditions** such as acute dilatation of the stomach or paralytic ileus. Abdominal distention, pain, vomiting and constipation is a matter for concern and must be reported at once.

Instructions to out patients wearing plaster

The patient is not allowed to leave the hospital or clinic unless it is certain that the circulation in the extremities is unimpeded. He is given the following instructions —

(1) The date of his next attendance at the hospital or clinic.

(2) If there is swelling of the extremities, the patient may be instructed to remain recumbent with the limb elevated. Swelling of the extremities is not a contra-indication to exercises. On the contrary, their performance is then imperative. Even if there is no swelling, the patient is instructed not to allow the limb to hang down whilst sitting about the house. If the fingers or toes become cold and blue the patient should report to the hospital immediately.

(3) The fingers and toes are actively exercised at regular intervals but never passively stretched, other joints not immobilised are also exercised. Patients in newly applied plasters generally attend the hospital or clinic daily for exercises until it is certain that full movement of all joints not immobilised is being preserved, and active use of the limb is encouraged.

(4) The patient should report to the hospital or clinic at once if the plaster cracks but he should not interfere with the plaster himself.

(5) He is told to report anything which may indicate a plaster sore.

(6) The plaster must be kept dry.

Removal of plaster

Requirements —Plaster shears, saws, openers and mackintoshes or cotton covers to protect the clothing.

Procedure A plaster cast is *bivalved* that is it is deliberately cut in half not merely hauled off the body or limb. The patient lies comfortably on a table or couch of convenient height. Approach the patient quietly especially if he is a child. Avoid noise, fuss and flourishing of implements. Explain to the patient what is about to be done and reassure him. Place a mackintosh or cotton cover beneath the plaster. Mark in pencil the line you wish to follow. Insert the cutter blade beneath the plaster keeping it flat on the limb. Do not dig the point into the patient. With the cutters at a right angle to the plaster cut or nibble a millimetre at a time. Be deliberate it is better to remove a plaster slowly than to cut the patient. *Exercise special care when passing over joints, in young children in cases where there is loss of skin sensation and in patients under anaesthesia.* In foot plasters, cut behind the internal malleolus and in front of the external malleolus. This exerts the minimum of pressure on bony points. Large heavy casts may require to be sawn rather than cut with the shears. An electric cast-cutter is used in some hospitals and is particularly suitable for bivalving large heavy casts. A great disadvantage of its use is the noise of the motor which often terrifies the patient. When both sides of the plaster have been cut secure it with strips of bandage tied round it at intervals. Then encase the

whole cast in a firm bandage. A bivalved plaster may be retained as a splint. The surgeon may remove only the top half of the cast for inspection or the limb may be lifted out altogether, after pressing out the sides of the cast with the openers. *Never remove a plaster altogether without permission from the surgeon.*

Care of the skin on removal of plaster

When plaster is worn for any length of time, the top layer of the skin cannot flake off normally and so collects beneath it. This dead skin should not be forcibly removed; it is better to wash the limb frequently with soap and water in the normal way, or soaking the limb in a warm bath may be allowed. Scrubbing the skin with ether or other strong cleansing agents should be avoided. If it is imperative that dead skin should be removed immediately, (*e.g.* for an operation) then the area should first be soaked in warm olive oil then washed with soap and water and finally cleansed with ether.

Plaster beds, turning cases, plaster shells, splint and record casts

Plaster beds A plaster bed extends from the seventh cervical vertebra to the tip of the coccyx. From this level two leg pieces extend to just above the malleoli or, in some cases, to just above the knees. A headpiece may be ordered (Fig 110). The patient lies prone with his arms to his sides and his scapulae level. Be sure the head is central, the spine straight, the hips in extension, neutral rotation and sufficient abduction to allow for nursing purposes. The knees are slightly flexed and the feet hang over the end of the table. If the feet require to be supported, separate plaster shells are made when the patient is lying on his back. Footpieces should not be incorporated in a plaster bed, not only is it practically impossible to make them in a correct position but the patient lever himself up the plaster bed by pressing against them. Moreover, foot exercises cannot be carried out. Plaster beds are made by one of two methods.

Method 1 Requirements—Three nurses two large

buckets of sloppy plaster cream and several sheets of crinoline cut out to fit the patient's body and legs. Protect the hair. Smear the patient's back and legs with petroleum jelly or olive oil. At the moment the plaster cream is prepared, Nurse 1



Fig 18

The patient is placed in a correct position and the back and legs smeared with vaseline



Fig 19

The sheets of crinoline are soaked in plaster cream and spread over the patient's back and legs.

soaks the sheets of crinoline in the cream, and hands them to Nurses 2 and 3 who are standing at the head and foot of the table. They lay the sheets on the patient's back spreading them out and moulding them carefully to the contours of the body adding further sheets until the bed is of sufficient thickness (Figs 19 and 20)



Fig. 20

The sheets are closely moulded to conform with the contour of the patient's body



Fig. 21

The bed remains on the patient's body until it has set

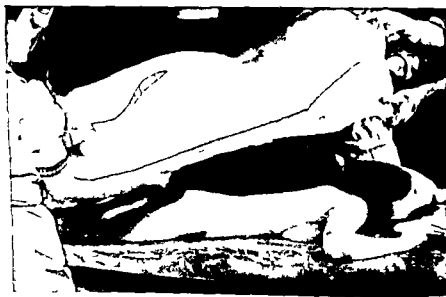

Fig. 22

The bed is outlined with indelible pencil and lifted off "en masse"

Method 2 Requirements —Two nurses, buckets of water, plaster bandages, and slabs. Smear the patient's back and legs with petroleum jelly or olive oil, or, lay a piece of crinoline over the body, splitting it up between the legs. The nurses stand on

Fig 23

Shows the bed trimmed for nursing purposes



Fig 24

In an emergency a plaster bed can be supported on a straight frame from which the saddle has been removed

either side of the patient. Plaster bandages are soaked and rolled smoothly to and fro between the two nurses over the patient's back and legs. Plaster slabs are laid over the hip and knee joints for added strength. This method is simpler as it requires only two operators and in an emergency can be accomplished single handed.

Finishing the bed Whichever method is chosen, the bed remains on the patient's body until it has set (Fig 21). A plaster bar unites the legs. The bed is marked and cut off opposite the tip of the coccyx for nursing purposes, and lifted off en masse (Figs 21 and 22). It is then trimmed, dried and lined, either with felt, gauze tissue, or with three layers of splint wool and covered with stockinette secured with friction paste. It is most essential that there are no wrinkles in the padding; a smoothly made bed should in fact require no padding at all. When finished it is mounted on wheels.



Fig. 23

Taking a cast for a block leather hip spica (See text)

blocks made by the hospital carpenter (Fig 110). In an emergency, it may be supported on a straight frame from which the saddle has been removed (Fig 24).

To make a turning case for use with a straight frame Remove the clothing and the leg bandages. bend out the bars of the frame over a block. Protect the pubic hair with a thin piece of wool. Cover the trunk and legs with a sheet of crinoline, and proceed as for making a plaster bed. When completed

wash the patient, replace the bars, bandages and clothing, and leave the patient comfortable

A turning case for use with a plaster bed is made in the same way

Plaster shells are used to support the limbs and to prevent deformity. They are not suitable for *correction* of deformity, a complete plaster is always necessary. Plaster shells are best made directly on to the skin or over stockinette only. Wool padding is not used. Start with a well moulded slab and enclose the limb with bandages as if making a complete cast. Mould



Fig. 26

The transverse lines are approximated and the cut edges bound together by a circular bandage

the plaster very carefully over bony prominences. When set mark the edges of the shell and cut out with a sharp knife. When the shell is dry line it with splint wool covered with stockinette or with stockinette only and turn the edges over neatly. The shell is either bandaged on to the limb or canvas bands and buckles are incorporated in it.

Plaster casts Plaster casts are made of the body or part of the body for the following purposes —(1) so that a splint may be moulded to the exact contours of the body or limb or, (2) for record purposes.

To make a cast for a splint *Requirements* —Vesting or oil to protect the skin plaster bandages buckets of water a sharp knife an indelible pencil

Method The method of obtaining a cast for a block leather

spica will be taken as an example. After the spica is necessary. The patient is placed in a supine position. Proper padding is introduced into the axilla and the second skin. Proceed to the application of the plaster. Be certain that the first layer of the bandage is of uniform thickness.



Fig. 27
The negative cast

any creases, ridges, or lumps will be reproduced in the splint with disastrous results. The spica extends from the nipple line to above or below the knee. When sufficient plaster has been applied (about three layers of bandage should be sufficient), mark the sides in transverse lines with an indelible pencil. The lines are approximated when the cast is cut to secure accurate apposition of the cut edges. When nearly set, cut the cast down each side with a sharp knife (Fig 25). Remove

smoothed over with a sharp knife, thoroughly dried, marked with the patient's name and sent to the splint maker (Fig. 29)

To make a record cast. *Requirements*—A lead bath or



Fig. 29

The positive cast. This illustration also shows a block leather hip splint in process of construction. The leather is soaked and stretched tightly over the surface of the cast. Completed block leather hip splints are shown in Fig. 16.



Fig. 30

After oiling the limb, a piece of waxed thread is placed along the finger tips and up the sides of the forearm

tray covered by a mackintosh or piece of brown paper, olive oil for greasing, waxed thread, a bucket of water, plaster of paris, and two chisels

Method Oil the part from which the cast is to be taken

it, and while an assistant holds the edges together, enclose the cast with a circular plaster bandage, as shown in Fig 26. This is the negative cast (Fig 27).

To make the positive cast *Requirements*—One or two operators, a piece of metal or wood, buckets of water, an en-



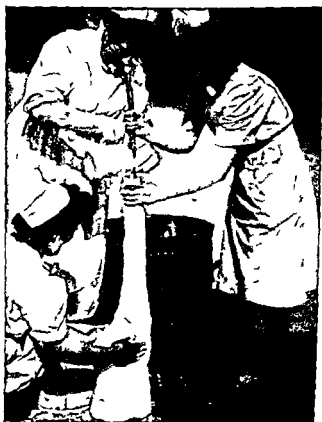

Fig 28
Filling the negative cast (See text)

amel jug, vaseline or olive oil, and either dry white plaster or the cheaper pink boiled variety.

Method Place the cast on a mackintosh with the leg piece upwards and grease the inside. Insert the strip of metal or wood. This is to facilitate handling of the cast. Prepare a sufficient quantity of sloppy plaster cream, pour it rapidly down the leg piece, until the whole cast is filled (Fig 28). When firmly set, cut away the negative cast. The positive cast is then



Fig 31

Plaster cream is poured on and around the limb until it is completely surrounded



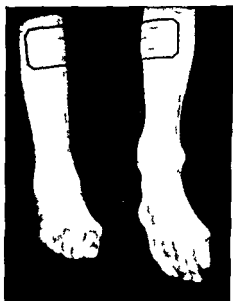

Fig 32

Record casts A case of paralytic equino varus deformity of the right foot before and after treatment

and lay it on the tray—the limb must not touch the bottom of the tray. Lay a piece of waxed thread round the limb. In the case of a hand the thread passes down the middle of the ulnar side of the forearm along the outer side of the fifth finger across the finger tips and up the radial side of the hand and forearm as shown in (Fig. 30).

Prepare a bucket full of sloppy plaster cream and pour it on and around the limb until it is completely surrounded. (Fig. 31) Let it set but not harden. Pull the waxed thread to separate the cast into two halves, insert two chisels under the crack and lift the top half off gently. Remove the limb from the lower half, and bind the two halves together with a plaster bandage. This is the negative cast. Allow it to dry for several hours, then grease the inside with olive oil and fill it with plaster cream adding a hook at the top. When this has set gently chisel away the outer or negative section of the cast. Take care not to chip the cast. When the negative has been removed, dry the positive cast for about a week, polish it with french chalk, mark it with the patient's name and hang it up. The nurse may be asked to make "before and after treatment" record casts of deformed hands or feet.



Fig 31

Plaster cream is poured on and around the limb until it is completely surrounded

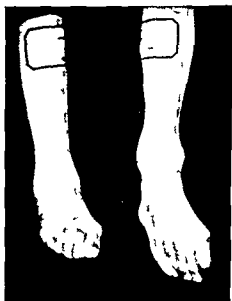

Fig 32

Record casts A case of paralytic equino varus deformity of the right foot before and after treatment

Prevention of splint sores These are regarded as a blot on the nurse's escutcheon and occur from the following causes —

(1) *An ill fitting splint* One which is too small will cause sores from pressure one which is too large will cause sores from friction

(2) *Neglect of the skin or of the splint itself*

Care of the skin Three essential points must be observed

(a) The circulation in areas subjected to pressure must be maintained

(b) The skin must be kept scrupulously *clean*

(c) It must be kept *dry*

When the splint is first applied the areas of skin beneath it which are subjected to pressure must be treated every four hours by rubbing with soap and water. Once the skin has hardened and become accustomed to pressure treatment is carried out once or twice daily. The skin must be kept dry. Dampness is a contributory cause of pressure sores.

Large quantities of dusting powder should not be used and spirit should never be used in conjunction with leather splints as it hardens and cracks them. Grease is not used except in the case of young children or incontinent patients.

Care of the splint This is inspected daily for signs of wear and tear. Any necessary repairs are executed promptly. Avoid careless handling which may damage the splint. *Cleanliness of the splint is as important as cleanliness of the skin*. Leather splints should be cleaned and rubbed daily with saddle soap to keep them soft and smooth.

Treatment of a splint sore If this calamity should occur, first consider the *cause* of the sore. Make every effort to remove it whether it be a fault in fitting, or cleanliness. The commonest cause is undoubtedly pressure, and this must be removed at all costs the aim being to relieve local pressure by distributing it over a larger area. It is therefore quite useless to place pieces of gauze or wool or other material over a sore or an impending one. Rather, place protective material on either side or all around the area. Once the skin has broken, the sore must be treated with sterile dressings, and the surrounding areas only treated with soap and water in the usual way.

CHAPTER V

SPLINTS AND APPLIANCES

The uses of splints and appliances Application of splints
Prevention of splint sores Treatment of splint sores Des-
cription measurements and uses of Thomas' straight frame
and addle Jones abduction frame and addle Thomas'
hip splint Jones posterior spinal support Thomas' collar
Torticollis collar St Vincent's skeleton splint Thomas'
bed splint Walking caliper Bucket top caliper Jointed caliper
Thomas' patten ended caliper Knee cage Knock knee iron,
Mermaid splint Braun's splint Double below knee iron
Fixed iron Contrary stops posterior stops anterior stops Inside
iron Outside iron T strap Metal gutter splints (back splints)
Club foot shoe Crab splint Dennis Browne's club foot splint
Dennis Browne boots Thomas' arm splint Thomas' platform
abduction arm splint Axillary wedge Elbow cage Cock up
splints Moulded block leather splints Shoe alterations Type of
shoe suitable for alteration Insoles

SPLINTS and appliances are usually made of metal or leather or a combination of both. They may also be made of celluloid or canvas supported by leather or metal, and plaster of paris is widely used (Chap IV). More recently, splints of plastic material such as polythene have been devised. The splints described in this book are capable of many variations but the principles underlying their application and care remain the same. They are used for the following purposes —

(a) To provide immobilisation (b) To provide fixed points from which traction may be exerted (c) To prevent or correct deformity (d) To relieve weight

The principles of their application and care will now be described in broad outline. The management of particular splints will be described in subsequent chapters dealing with the conditions for which they are used.

Application of splints Measurements must be accurate, and in many cases a plaster cast of the part is required, especially if deformity is present. The measurements given in this book are not arbitrary and will vary with different splint makers. Co-operation between the nurse and the splint maker is essential, and it is the duty of the nurse to see that splintage carries out the function for which it is ordered. A splint must be a *perfect* fit. makeshift uncomfortable and inadequate splintage should not be accepted.

Guards are made in the form of tubes of leather and cover the nipple and pelvic bars. A piece of bandage threaded through two smaller guards is used to provide shoulder ties as shown in Fig. 111.

The *saddle* is made of high quality leather and is firmly and evenly stuffed with lamb's wool. The patient's comfort de-



Fig. 33



Fig. 34

Fig. 33 shows Thomas straight frame with straight headpiece. Note the bend at the junction of the upper and lower longitudinal bars: this is to accommodate the ischial tuberosity.

Fig. 34 is straight frame with sunken headpiece.

pends very largely on the tension at which the saddle is stuffed. The portion supporting the trunk extends from the seventh cervical vertebra to the tip of the coccyx, the portions which support the legs extend from the tip of the coccyx to just below the knee joints (Fig. 35). It is attached to the frame by tapes threaded through the leather at the back of the saddle (Fig. 36).

Importance of training the patient Whenever possible the patient should be taught the management of his splintage before being discharged from the hospital. He should understand the purpose for which it is worn, so that his co-operation is assured.

Thomas' straight frame

This splint was originally designed by Hugh Owen Thomas as a means of transporting patients suffering from tuberculosis of the spine. It is now used in that condition to provide "rest—enforced, uninterrupted and prolonged" (H. O. Thomas), and with proper management is a most comfortable and cleanly splint. A description of such management will be found in Chap. X. The straight frame may also be used for any other inflammatory lesion of the spine, e.g. osteomyelitis, or for correction of spinal deformity from any cause, notably adolescent kyphosis (Chap. XX) and ankylosing spondylitis (Chap. XVIII). It can also be used as a means of support and protection in other conditions—for example, a child had a large tumour removed from her buttock and was nursed on a straight frame as a means of keeping the dressing dry.

The frame consists of two longitudinal metal bars which extend from the nipple line to the gluteal fold. The lowest 1 in. or 1½ ins. of the bars is bent backwards to accommodate the ischial tuberosity; this is known as the 'ischial' or 'gluteal' bend (Fig. 33). From this point two further longitudinal bars are joined at an angle of about 15° and support the legs to just above the ankle. The lower longitudinal bars are joined by a cross bar and are united to the knock knee bars by crutches in which the ankles rest. The nipple and the pelvic bars are made of malleable metal which can be moulded to fit the patient's body, and are riveted on as shown in Fig. 34. The knock knee bars are also made of malleable metal and can be bent to lie in the long axis of the legs. The legs are then bandaged to the knock knee bars (Fig. 111).

The *headpiece* is screwed on to the longitudinal bars and may be *straight* or *sunken*. It consists of a metal framework encircling the head and covered with leather which presents either a flat surface (straight headpiece) (Fig. 33) or one hollowed out to resemble an acorn cup (sunken headpiece) (Fig. 34).

Guards are made in the form of tubes of leather and cover the nipple and pelvic bars. A piece of bandage threaded through two smaller guards is used to provide shoulder ties, as shown in Fig 111.

The *saddle* is made of high quality leather and is firmly and evenly stuffed with lambswool. The patient's comfort de-

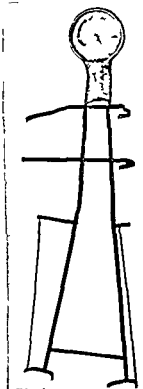

Fig 33

Fig 34

Fig. 33 shows Thomas' straight frame with straight headpiece. Note the bend at the junction of the upper and lower longitudinal bars, this is to accommodate the ischial tuberosity.

Fig 34 is straight frame with sunken headpiece.

pends very largely on the tension at which the saddle is stuffed. The portion supporting the trunk extends from the seventh cervical vertebra to the tip of the coccyx, the portions which support the legs extend from the tip of the coccyx to just below the knee joints (Fig 35). It is attached to the frame by tapes threaded through the leather at the back of the saddle (Fig 36).

Importance of training the patient Whenever possible, the patient should be taught the management of his splintage before being discharged from the hospital. He should understand the purpose for which it is worn, so that his co-operation is assured.

Thomas' straight frame

This splint was originally designed by Hugh Owen Thomas as a means of transporting patients suffering from tuberculosis of the spine. It is now used in that condition to provide "rest—enforced, uninterrupted and prolonged" (H. O. Thomas), and with proper management is a most comfortable and clean splint. A description of such management will be found in Chap. X. The straight frame may also be used for any other inflammatory lesion of the spine, e.g. osteomyelitis, or for correction of spinal deformity from any cause notably adolescent kyphosis (Chap. XX) and ankylosing spondylitis (Chap. XVIII). It can also be used as a means of support and protection in other conditions—for example, a child had a large tumour removed from her buttock and was nursed on a straight frame as a means of keeping the dressing dry.

The frame consists of two longitudinal metal bars which extend from the nipple line to the gluteal fold. The lowest 1 in. or 1½ ins. of the bars is bent backwards to accommodate the ischial tuberosity; this is known as the 'ischial' or 'gluteal' bend (Fig. 33). From this point two further longitudinal bars are joined at an angle of about 15° and support the legs to just above the ankle. The lower longitudinal bars are joined by a cross bar and are united to the knock-knee bars by crutches in which the ankles rest. The nipple and the pelvic bars are made of malleable metal which can be moulded to fit the patient's body, and are riveted on as shown in Fig. 34. The knock-knee bars are also made of malleable metal and can be bent to lie in the long axis of the legs. The legs are then bandaged to the knock-knee bars (Fig. 111).

The *headpiece* is screwed on to the longitudinal bars and may be *straight* or *sunken*. It consists of a metal framework encircling the head and covered with leather which presents either a flat surface (straight headpiece) (Fig. 33) or one hollowed out to resemble an acorn cup (sunken headpiece) (Fig. 34).

top of the head to the nipple line, (b) the circumference of the head. State whether a straight or sunken headpiece is required

(b) *The saddle* The patient lies prone with his arms to his sides. Measure —

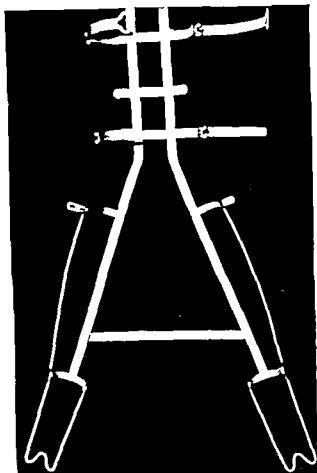

Fig 37

The 'Wingfield' frame—this is similar in construction to the one already described, except that the pelvic bars are placed at a lower level and all four bars are hinged.

- 1 From the seventh cervical vertebra to the tip of the coccyx.
- 2 From the tip of the coccyx to the head of the tibia
- 3 The width across the back between the tips of the scapulae. This usually corresponds to one third of the chest measurement

Measurements for straight frame and saddle. (a) *The frame* The patient lies on his back with his arms to his sides. *Mark the skin at the points from which measurements are taken.* Measure —

1 Nipple line to gluteal fold (Place a tape measure in the gluteal fold and mark its lower border)



Fig 35

Fig 36

Thomas straight frame without headpiece, showing saddle and guards and also showing attachment of the saddle

2 From gluteal fold to $1\frac{1}{2}$ ins above the external malleolus

3 Round the chest at the nipple line, with the chest fully expanded, plus 12 ins according to the size of the patient to allow for the thickness of the saddle

4 *Headpiece* Place a flat object such as a block or book against the top of the patient's head Measure —(a) from the

Single abduction frame The use of this type of frame is not advocated, for the following reasons —

(1) It allows of abduction of *one leg only*, and in the vast

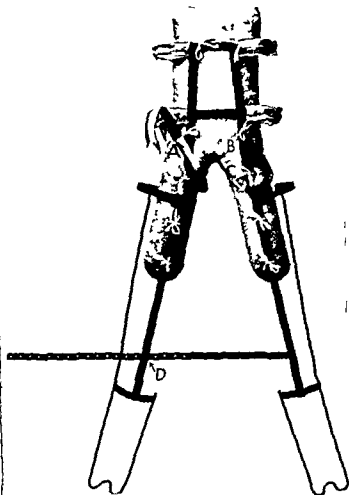

Fig 39

Jones double abduction frame The screws are removed from the joints marked C and D, the degree of abduction is then adjusted at the joints marked A and B

majority of cases, *both legs must be abducted equally*, or deformity will result

(2) It is not economical, in that it can be used only for the side on which the leg can be abducted whereas the double abduction frame can be used for either side

NB An anterior plaster shell is used as a "turning case" in conjunction with a straight frame. For method of making and description of use see Chaps IV and X

Other types of frame are shown in Figs 37 and 38. Though they vary slightly in design from the one described in detail, the principles of structure, application and nursing care in use remain the same.



Fig 38

The 'Birmingham' frame has no "gluteal bend" and is mounted on permanent metal supports.

Note that both these frames are fitted with extension bows (not seen in the straight frame shown in Figs 35 and 36).

Jones' abduction frame

This splint is used in any condition in which traction and counter traction to the hip joint is required and has many advantages. It is an excellent method of maintaining traction whilst allowing the patient to be moved from place to place, and it permits of free inspection of the part. In common with the straight frame, it is most comfortable and clean under proper management. A detailed description of its use in the treatment of tuberculosis of the hip joint will be found in Chap XI. It may also be used for other inflammatory lesions of the hip for epiphyseal lesions i.e. Perthes disease or adolescent coxa vara (Chap XX) or for fracture of the femur (Chap XXVI). Occasionally it is used in cases of spastic paralysis to maintain abduction at the hip joints (Chap XXIII).

There are three types of abduction frames: (a) single abduction frame, (b) double abduction frame, (c) double abduction frame with C shaped cross bar.

is used for gradual reduction of a congenital dislocation of the hip (Chap VI) and permits of abduction of both hips to 180°. It is similar in construction to the double abduction frame, except that the C shaped cross bar is pierced with holes along its entire length and is movable at both ends, as shown in Fig 40. Another type is shown in Fig 41.

Two saddles are required. One is made as for an ordinary double abduction frame, and is used until 50°—60° abduction

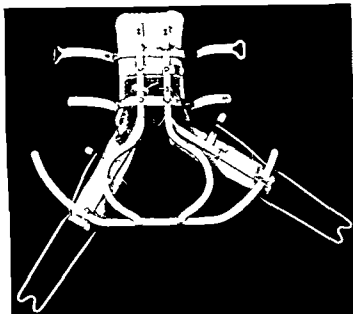

Fig 41

The "Wingfield" type of double abduction frame, used for gradual reduction of a congenital dislocation of the hip

is reached. The second saddle is made with the legs abducted 180° (Fig 40). See also Chap VI Fig 77.

Measurements are exactly as for a double abduction frame and saddle.

Thomas hip splint

This splint is rarely used nowadays, and has become a museum piece, but it may be ordered in the late treatment of inflammatory lesions of the hip, for example, tuberculosis (Chap XI). In construction it resembles one half of a straight

Double abduction frame This presents two longitudinal bars, nipple bars, pelvic bars, and knock knee bars as in the straight frame. The cross bar is pierced by a series of holes and the lower longitudinal bars are jointed at their union with the upper ones as shown in Fig 39. A further joint between the longitudinal and cross bar permits of abduction of both legs to about 90°. When adjusting the degree of abduction, the screws are removed from the joints marked C and D in Fig 39. The lower bars can then be adjusted to the required degree

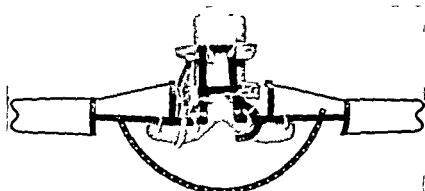

Fig 40

Posterior view of double abduction frame with C shaped cross bar allowing abduction of both hips to 180°

of abduction at joints A and B. The bars terminate in W shaped extension bows, to which skin extensions are fastened (Fig 148).

The guards are applied as described for a straight frame.

The saddle is similar to that used with a straight frame except that the leg portions are more widely abducted.

The groin strap is placed on the sound side to provide counter traction against the pull of skin extensions tied to the extension bows. It is made of boiler felt covered with leather and is fastened by means of eyelets to metal studs at the back and in front of the pelvic bar (Fig 156).

Measurements for a double abduction frame and saddle are exactly the same as for a straight frame. *In addition* state whether 10 ins or 12 ins extension bows are required, according to the size of the patient.

Double abduction frame with C-shaped cross bar This

his sides. *A plaster cast must be taken if deformity of the spine is present (Chap IV)* Measure —

1 From the seventh cervical vertebra to the tip of the coccyx, carrying the tape measure over each small elevation and depression of the spine

2 Round the chest at the nipple line

3 Round the pelvis halfway between the iliac crest and great trochanter

Thomas' collar

Thomas' collar is used in combination with a straight frame or plaster bed to secure immobilisation in tuberculosis of the cervical or upper dorsal spine (Chap X, Fig 123)

It may also be used with a spinal support in the late treatment of that condition (Fig 134)

The collar is made of perforated leather and fastens at the back of the neck by means of a strap and buckle

Measurements

1 Round the neck loosely

2 From the chin to the supra sternal notch, with the head held in the desired position



Fig 43

Jones' posterior spinal support

Torticollis collar

This is used in the correction of torticollis from any cause (Chap VI). It is similar in construction to a Thomas' collar except that it presents an expanded portion on the side to which the head is laterally flexed and a strap passes under the axilla of the opposite side (Fig 45). See also Fig 70

Measurements

1 Round the neck loosely

2 From the angle of the jaw to the clavicle, with the head held in the correct position

State whether a right or left torticollis collar is required

frame, i.e. having one longitudinal bar from nipple line to gluteal fold presenting a gluteal bend as in the straight frame, a further longitudinal bar terminating in an ankle crutch, nipple bars which are fastened in the same manner as in the straight frame and one pelvic bar. Further semicircular bars support the leg half way down the thigh and just above the ankle (Fig 42)

Fig. 4.—
Thomas hip splint

Measurements are as for a straight frame

Crutches are usually ordered

Jones posterior spinal support

This splint is often used in the late treatment of inflammatory disease of the spine. Details regarding its application and care in tuberculosis of the spine will be found in Chap X. It is also used to take the place of weakened or paralysed spinal muscles as in poliomyelitis (Chap XXII Fig 219). More rarely, it may be used in cases of spastic paralysis (Chap XXIII). It may be used in the treatment of spinal deformity from any cause, notably in ankylosing spondylitis (Chap XVIII) or adolescent kyphosis (Chap XX) or osteoarthritis of the spine (Chap XVI).

The Jones' spinal support consists of a framework of malle-

able tubular metal which is padded with felt and covered with leather (Fig 43). Two shoulder straps pass under the axillae and buckle on to the support. A pelvic band buckles on either side, and two groin straps prevent the support from riding upwards. A webbing waist band is also supplied. A collar or abdominal belt may be added (Figs 134 and 140).

Measurements The patient lies prone with his arms to

St Vincents skeleton splint

This is sometimes used in cases of scoliosis. It is constructed of tubular metal covered with leather, a firm leather



Fig 44
Thomas collar

Fig 45
Right torticollis collar

pad is strapped to the framework to support a rib hump, as shown in Fig 88

Measurements

- 1 Round chest just below axillae
- 2 Round pelvis between iliac crest and great trochanter

3 Longitudinal measurement between points in these lines
State whether a right or left splint is required

Thomas' bedsplint

Thomas' bedsplint is widely used to provide immobilisation and traction in inflammatory lesions of the knee joint, for example, tuberculosis. Details of its application and care in this condition will be found in Chap XII. It is also widely used for fracture of the femur (Chap XXVI), to correct flexion

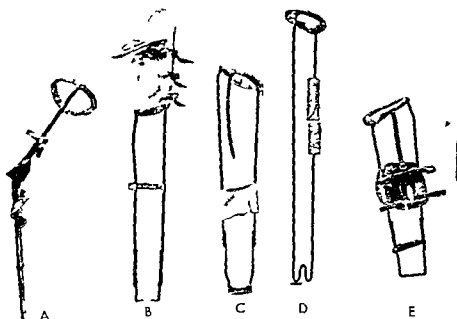

Fig 40

Lower limb splints—A Jointed knee cage B Bucket top caliper C Thomas' pitted ended caliper D Thomas' bedsplint E Walking caliper

contraction of the knee as in rheumatoid arthritis (Chap XVII) very occasionally for poliomyelitis affecting the quadriceps (Chap XXII) or for maintaining extension of the knee in spastic paralysis (Chap XXIII).

It consists of a metal ring padded with boiler felt and covered with leather from which two parallel bars terminate in W shaped extension bows (Fig 46). Skin extensions are fastened to the bows to provide traction which is countered by the pressure of the ring against the ischial tuberosity (Fig 167)

The splint is specially made for the right or left leg. The ring is not circular, but is so shaped that the larger half is at the back. The outer side of the ring is at a higher level than the inside. When choosing a splint from stock, place a tape measure or piece of string across the ring between the parallel bars. Whether it is a right or left splint will then be determined by the fact that the larger half of the ring should encircle the back of the thigh. The slings are made of leather, and support the thigh, the knee and the calf. They are secured to the splint by means of paper clips or safety pins.

Measurements The patient lies comfortably on a couch.
Measure —

1 Round the thigh at the level of the adductor tendon.

In obese patients, the tape measure should be pulled tightly.

2 From the adductor tendon in the groin to the heel, plus 8—12 ins. to allow for the extension bows.

State whether a right or left bedsplint is required.

Walking caliper

A walking caliper is similar in construction to a Thomas' bedsplint except that instead of terminating in extension bows, the parallel metal bars are fitted with prolongations which slot into a tubing placed in the heel of the boot (Fig 47). The knee is supported posteriorly by a leather sling and anteriorly by a knee shield, which is attached to the ring by means of a strap. A heel strap prevents the lower prolongations from slipping out of the tubing and extension pieces allow of alteration in the length of the caliper. It is used for the following purposes —

(1) To prevent direct weight bearing on the lower limb

(2) To maintain extension of the knee

The essential difference in the application of the splint for either of these two purposes lies in its length. If the caliper is applied to relieve weight it must be of such a length as to allow the ring to be pressed firmly against the ischial tuberosity as shown in Fig 47, whilst the under surface of the heel is clear of the inside of the boot. The limb is then suspended in the splint and the body weight is transmitted to the ground by means of the ring and parallel bars. This is known as the

"long" or "weight relieving" caliper, and is used in the late treatment of tuberculosis or other inflammatory lesion of the knee joint (Chap XII), after fracture of the femur (Chap

Fig 47

Weight relieving caliper

The ring is fitted closely beneath the ischal tuberosity and the under surface of the heel is clear of the shoe. Note that the patient should be wearing boots not shoes as shown in the photograph



Fig 48

Non weight relieving calipers applied to protect the knees and hold them in extension (in this case for spastic paraplegia). The calipers are of a comfortable length and the under surface of the heel is in contact with the boot. Note that when two calipers are worn, one ring should be at a slightly higher level than the other

XXVI) or in any other condition in which it is necessary to prevent direct weight bearing through the knee joint

The "short" or "non weight relieving" caliper is ordered in cases of poliomyelitis affecting the quadriceps (Chap XXII) in spastic paralysis (Chap XXIII), or in any other condition

The splint is specially made for the right or left leg. The ring is not circular, but is so shaped that the larger half is at the back. The outer side of the ring is at a higher level than the inside. When choosing a splint from stock, place a tape measure or piece of string across the ring between the parallel bars, whether it is a right or left splint will then be determined by the fact that the larger half of the ring should encircle the back of the thigh. The slings are made of leather, and support the thigh, the knee and the calf. They are secured to the splint by means of paper clips or safety pins.

Measurements The patient lies comfortably on a couch.
Measure —

1 Round the thigh at the level of the adductor tendon.

In obese patients, the tape measure should be pulled tightly.

2 From the adductor tendon in the groin to the heel, plus 8–12 ins. to allow for the extension bows.

State whether a right or left bedsplint is required.

Walking caliper

A walking caliper is similar in construction to a Thomas' bedsplint except that instead of terminating in extension bows the parallel metal bars are fitted with prolongations which slot into a tubing placed in the heel of the boot (Fig 47). The knee is supported posteriorly by a leather sling and anteriorly by a knee shield which is attached to the ring by means of a strap. A heel strap prevents the lower prolongations from slipping out of the tubing and extension pieces allow of alteration in the length of the caliper. It is used for the following purposes —

(1) To prevent direct weight bearing on the lower limb

(2) To maintain extension of the knee

The essential difference in the application of the splint for either of these two purposes lies in its length. If the caliper is applied to relieve weight it must be of such a length as to allow the ring to be pressed firmly against the ischial tuberosity, as shown in Fig 47 whilst the under surface of the heel is clear of the inside of the boot. The limb is then suspended in the splint and the body weight is transmitted to the ground by means of the ring and parallel bars. This is known as the

Thomas' patten-end caliper

This consists of a padded ring and longitudinal bars as in an ordinary caliper, but the bars terminate in a circular plate covered with rubber on which the weight is taken (Figs 46 and 172). A patten is applied to the foot on the sound side, and the affected limb hangs free in the caliper. A leather sling supports the back of the knee and a knee shield is provided. In addition, a webbing strap fastens the caliper ring over the shoulder of the opposite side. It is used in tuberculosis or other inflammatory conditions of the ankle joint (Chap XIII), after amputation of the lower limb, or occasionally, in Perthes's disease (Chap XX).

Measurements

1 Round thigh as for a caliper

2 From the adductor tendon in the groin to the heel, plus sufficient to allow for the patten. If the caliper is to be worn after an amputation, it is made the same length as the sound limb.

Knee-cage

This splint is used in any condition in which it is necessary to protect the knee whilst at the same time allowing weight bearing and a certain degree of movement, for example, in osteoarthritis of the knee (Chap XVI).

It consists of longitudinal bars, jointed at the knee according to the degree of flexion allowed, and joined by leather straps which encircle the thigh at two levels, the calf just below the knee, and the ankle (Fig 46). The outer bar may be prolonged and inserted into tubing in the boot.

Measurements A cast of the leg is necessary. State the degree of knee flexion required. If a prolongation to the heel is required, the boot must be tubed in readiness.

Knock knee iron

This splint is sometimes used for correction of knock knee deformity from any cause. Details of its application will be found in Chap VIII. It consists of a leather strap covering a

in which it is desirable to protect the knee and hold it in extension whilst at the same time permitting weight bearing. It should be of such a length as to allow the ring to fit comfortably in the groin, and the under surface of the heel is in contact with the inside of the boot (Fig 48)

Measurements

1 Round the thigh at the level of the adductor tendon

2 From the adductor tendon in the groin to the heel, with the foot held in right angled dorsiflexion

If the caliper is to be weight relieving, add $\frac{1}{2}$ - $\frac{3}{4}$ ins according to the size of the patient

State whether a right or left caliper is required, the boot is tubed in readiness

Bucket-top caliper

The construction of this splint is similar to that of an ordinary caliper, except that a leather bucket encases the top of the limb instead of the ring. The leather bucket has a turned over lip posteriorly to support the ischial tuberosity (Figs 46 and 179). It is used for conditions already mentioned in connection with an ordinary caliper, but this type is chosen for aged or obese patients in whom an ordinary caliper ring would be uncomfortable.

Measurements are as before. In addition, a plaster cast is taken of the patient's thigh.

Jointed caliper

This may be of the ordinary or bucket top variety and presents a knee joint which can be manipulated by the patient (Fig 179). The degree of flexion allowed is decided by the surgeon. It is used in cases where a certain degree of movement with protection is desired, for example in poliomyelitis affecting the quadriceps (Chap XXII), or in cases of osteoarthritis of the knee joint (Chap XVI).

Measurements are as already described. A paper tracing of the limb is essential and in most cases a cast is necessary especially if deformity is present.

gutter splints riveted back to back (Fig 49) The upper end of the splint is wider than the lower, and it must be of such a length as to extend from the groin to the inner side of the heel Details of application will be found in Chap VIII

Measurements

- 1 Round the leg at mid thigh
- 2 From this point to the knee joint
- 3 From the knee joint to the heel

Braun's splint

This splint is used as a means of support in injuries to the lower limb, particularly where skeletal traction is employed It consists of a metal framework, shaped as shown in Fig 50 A flannel bandage is placed across the upper bars of the splint to support the limb, and a cord carrying weights runs over the pulley placed at the end of the splint (See Chap XXVI, Fig 249)

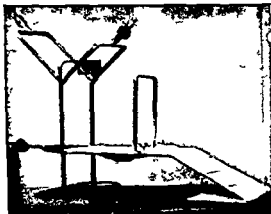

Fig 50

Braun's splint Note that the supporting bandage is loosely applied where the calf of the leg will rest (Aylor)

Double below-knee iron

This splint is used for the following purposes —

1 To prevent movement of the ankle joint whilst at the same time permitting weight bearing, as in the late treatment of tuberculosis of the ankle joint (Chap XIII) *If all movement is to be prevented, the iron is either fixed in the heel of the boot, as shown in Fig 51, or, the boot is fitted with contrary stops i.e. one behind the iron on one side of the boot and one in front of the iron on the other*

2 To prevent plantar flexion of the ankle joint beyond the right angled position as in poliomyelitis affecting the anterior tibial muscles (Chap XXII), in spastic paralysis (Chap

semi circle of metal and encircling the thigh just above the great trochanter. To this is attached a longitudinal bar which passes down the outer side of the leg and fits into a tube in the heel of the boot. A further bar passes behind the knee joint and attached to the first one by a parallel bar just above the ankle. The posterior bar carries a leather pad which can be moved upwards or downwards and which is used to support the knee, as shown in Fig 49A (See also Chap VIII, Fig 94)

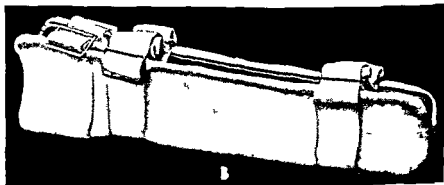

Fig 49

Knock knee splints—A Knock knee iron B Mermaid splint

Measurements

- 1 Round the thigh above the great trochanter
 - 2 From this level to the heel
 - 3 Round the leg $1\frac{1}{2}$ ins above the external malleolus
- The boot is tubed in readiness

The Girdlestone mermaid splint

This is a simple yet effective night splint for use in the treatment of knock knee deformity. It consists of two metal

gutter splints riveted back to back (Fig 49) The upper end of the splint is wider than the lower, and it must be of such a length as to extend from the groin to the inner side of the heel Details of application will be found in Chap VIII

Measurements

- 1 Round the leg at mid thigh
- 2 From this point to the knee joint
- 3 From the knee joint to the heel

Braun's splint

This splint is used as a means of support in injuries to the lower limb, particularly where skeletal traction is employed It consists of a metal frame work, shaped as shown in Fig 50 A flannel bandage is placed across the upper bars of the splint to support the limb, and a cord carrying weights runs over the pulley placed at the end of the splint (See Chap XXVI, Fig 249)

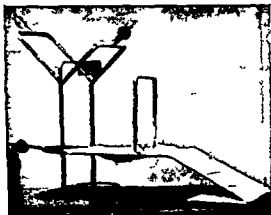

Fig 50

Braun's splint Note that the supporting bandage is loosely applied where the calf of the leg will rest (Aylor)

Double below-knee iron

This splint is used for the following purposes —

1 To prevent movement of the ankle joint whilst at the same time permitting weight bearing as in the late treatment of tuberculosis of the ankle joint (Chap XIII) *If all movement is to be prevented the iron is either fixed in the heel of the boot as shown in Fig 51, or the boot is fitted with contrary stops i.e. one behind the iron on one side of the boot and one in front of the iron on the other*

2 To prevent plantar flexion of the ankle joint beyond the right angled position, as in poliomyelitis affecting the anterior tibial muscles (Chap XXII), in spastic paralysis (Chap

XXIII), or in drop foot deformity from any other cause (Chap VIII) In these cases the stops are placed behind the iron They are referred to as *posterior or drop foot stops* (Fig 52)

3 To prevent dorsiflexion of the ankle joint beyond the right angled position, as in poliomyelitis affecting the calf muscles (Chap XXII) In this condition, the stops are placed in front of the iron—*anterior stops*



Fig 51

Double iron fixed in the heel of the boot to prevent movement at the ankle joint

The double iron consists of a semi circle of metal covered by a circular leather strap which encircles the leg just below the knee and buckles on the outer side Two longitudinal metal bars are attached and fit into tubing in the heel of the boot

Measurements

- 1 Round the leg just below the knee joint
- 2 From head of tibia to heel

State whether a right or left double iron is required The boot is sent to the splintmaker for tubing and fitting of stops

Single below-knee iron

This splint is similar in construction to the double iron, but there is a single longitudinal bar which fits into tubing in the heel of the boot. It is combined with a T strap, i.e. a T shaped piece of leather sewn on to the opposite side of the boot to which the iron is placed, the arms of the T pass over the iron and are fastened by means of a buckle (Fig 53)

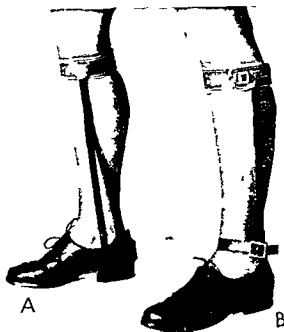

Fig 52

A Lateral view of double iron, drop foot stops

B Lateral view of outside iron, inside T strap

(See Fig 53)

A single iron is used to correct varus or valgus deformity of the foot. It is placed on the side to which the foot is turned so that the corrective force is applied on this side and increased by the pull of the T strap fixed on the opposite side.

An inside iron is therefore used to correct a varus deformity of the foot.

An outside iron is used to correct a valgus deformity (Chap VIII)

A T-strap may also be used in combination with a double iron or a caliper in cases in which a single iron would not provide sufficient support. It is placed on the opposite side to

which the foot is turned, and passes over the longitudinal bar of the double iron or caliper on the opposite side

Measurements for a single iron are exactly as for a double one. State whether right or left inside or outside, and send the boot to the splintmaker for tubing and application of the T strap



Fig 53

A. Anterior view of double iron, drop foot stops. B Medial view of outside iron, showing the attachment of inside T strap (See Fig 52)

Metal gutter splints (back-splints)

These splints are made of malleable metal covered with felt. They are most useful splints and a large number in varying sizes should be kept in stock. They are used for the following purposes —

(1) *As temporary splintage in disease or injury of the lower limb* The back splint is then used in combination with a club foot shoe and must be long enough to extend well above and below the site of disease or injury. For example if it is used as temporary immobilisation in tuberculosis or other inflammatory lesions of the knee joint, it must extend from the upper thigh to the lower calf.

(2) *As an adjunct to other splintage* Metal gutter splints are used in combination with a Thomas' bed splint in tuberculosis or other inflammatory lesions of the knee, (Chap XII) and in fracture of the femur (Chap XXVI)

(3) *As a knee splint* in injuries to the knee, or after removal of a cartilage (Chap XXVI)

Club-foot shoe

This is a metal foot splint consisting of a foot plate and a trough like portion which supports the calf, joined by a piece

Fig 54

Useful emergency splintage for the lower limb A Plain club foot shoe B Metal gutter splints (back splints) of various sizes C Winged club foot shoe

of metal which though shaped to fit the heel, is actually placed at a lower level. The great advantage of this is that the foot can be supported at a right angle to the leg whilst at the same time pressure on the heel is avoided. A detailed account of the application of these splints to support the feet in Pott's paraplegia will be found in Chap X. Their use as temporary splints in combination with metal gutter splints has already been mentioned. Club foot shoes are also used to immobilise the foot and prevent strains of the knee in tuberculosis or other inflam

which the foot is turned, and passes over the longitudinal bar of the double iron or caliper on the opposite side

Measurements for a single iron are exactly as for a double one. State whether right or left inside or outside, and send the boot to the splintmaker for tubing and application of the T strap



Fig 53

A Anterior view of double iron, drop foot stops. B Medial view of outside iron showing the attachment of inside T strap (See Fig 52)

Metal gutter-splints (back splints)

These splints are made of malleable metal covered with felt. They are most useful splints and a large number in varying sizes should be kept in stock. They are used for the following purposes —

(1) *As temporary splintage in disease or injury of the lower limb* The back splint is then used in combination with a club foot shoe and must be long enough to extend well above and below the site of disease or injury. For example, if it is used as temporary immobilisation in tuberculosis or other inflammatory lesions of the knee joint it must extend from the upper thigh to the lower calf.

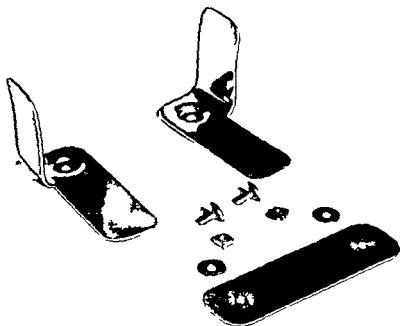

Fig 56
Dennis Browne's club foot splints (See text)

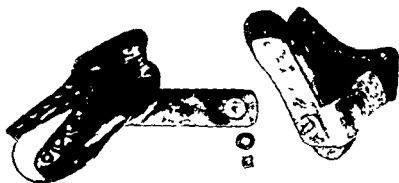

Fig 57
Dennis Browne boots (See text)
(by permission of John Wright & Sons Bristol)

matory lesions of the knee joint (Chap XII) In common with metal gutter splints they are most useful to keep in stock A club foot shoe may be "plain" or "winged", as shown in Fig 54 The winged type is designed to be used in conjunction with a Thomas' bed splint, the wings fitting over the longitudinal bars of the splint, as shown in Fig 166

Measurements

- 1 From the toes to the heel
- 2 From the heel to the top of the calf
- 3 The width across the base of the toes



Fig 55
Crab splint

Crab-splint

This is occasionally used in cases of tuberculosis of the ankle joint in which there are multiple discharging sinuses (Chap XIII) In construction it resembles a skeleton club foot shoe, and consists of a metal bar terminating in a curved expanded portion which supports the upper calf The foot is supported by a bar which fits behind the metatarsal heads and which is placed obliquely so as to conform with their arrangement Two further malleable bars support the ankle and lower calf The splint is covered with leather and the bars are fastened by means of straps and buckles (Fig 55)

Measurements

- 1 From the tips of the toes to the upper border of the calf
- 2 The width across the foot behind the metatarsal heads
- 3 A cast of the limb is required

bars It is used occasionally in fractures of the humerus, skin or skeletal traction is applied to the upper arm and fastened to the end of the splint, whilst the elbow is flexed by means of a Pearson flexion attachment (Fig 58)

Measurements

1 Round the arm in the axilla

2 From the axilla to 10 12 ins beyond the hand

State whether a right or left arm splint is required



Fig 59

Right Littler Jones abduction splint

Littler-Jones abduction arm-splint

This is an abduction arm splint made of a framework of tubular metal. Leather slings support the limb and the splint is fastened round the pelvis by means of a webbing band (Fig 59)

It is a difficult splint to fit and an uncomfortable one to wear, other than over the clothing. It is used in injuries to the shoulder joint (Chap XXV), in late treatment of tuberculosis of the shoulder (Chap XIII), in poliomyelitis affecting the deltoid (Chap XXII), or in circumflex nerve palsy (Chap XXIX)

Measurements If possible, the arm should be held in the

Dennis Browne's club-foot splint

This splint is used in the correction of congenital talipes equinovarus (Chap VI) It consists of two aluminium plates bolted to a transverse bar of the same metal The sole of the foot rests on one plate whilst the other is in contact with the outer side of the ankle (Fig 56) After padding with felt, the foot pieces are strapped on and bolted to the transverse bar as shown in Chap VI, Fig 83

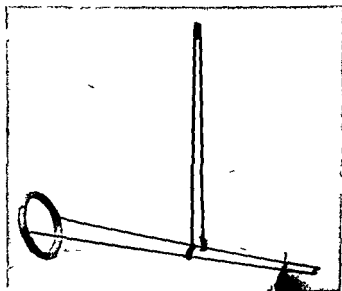

Fig 58

Thomas arm splint fitted with Pearson flexion piece

Measurements —The length of the foot from the toes to the heel

Dennis Browne boots are used as night splints in the later treatment of the same condition They are bolted on to a transverse bar as shown in Fig 57 The toes of the boots are left open to accommodate the growing foot, so that the boots do not require renewal throughout the course of treatment

Measurements are as for Dennis Browne splints

Thomas' arm splint

This is similar in construction to a Thomas bed splint, except that the ring is hinged at its junction with the lateral

Axillary wedge

This is a padded wedge shaped cushion which is placed in the axilla and fastened over the sound shoulder by means of a canvas strap and buckle (Fig 61) It is used in the treat-

Fig 61
Axillary wedge



Fig 62
Jointed elbow cage

ment of injuries to the shoulder (Chap XXV) and occasionally in the late treatment of inflammatory lesions of the shoulder, such as tuberculosis (Chap VIII)

Measurement The wedge is made according to the degree of abduction ordered by the surgeon

desired position while the metal is moulded to the body and limb by the splintmaker. If this is impossible, the limb is held in the correct position by an assistant and measurements are taken as follows —

1 Round the pelvis halfway between crest of ilium and great trochanter

2 From a point in this line above the symphysis pubis to the supra sternal notch

3 From supra sternal notch to shoulder joint anteriorly

4 From shoulder to elbow joint

5 From the elbow to the transverse skin creases in the palm of the hand

6 Round the chest at the nipple line

When ordering *state the position in which the arm is to be held* and whether a right or left splint is required



Fig 60

Thomas' platform abduction arm splint

Thomas' platform abduction arm splint

This splint is used in the same conditions as the Littler Jones abduction splint. It consists of a felt lined aluminium section which encircles one half of the trunk on the affected side and joined by further trough like sections supporting the limb. The Thomas arm splint depicted in Fig 60 was designed for an Erb's palsy (Chap

XXIX), but it can be so constructed as to hold the limb in any position ordered by the surgeon

Measurements are as for a Littler Jones abduction splint
State the position in which the arm is to be held

Moulded block-leather splints

Block leather splints are made on a plaster cast of the part of the body or limb to be supported. The method of making the cast is described in Chap IV. The leather is soaked in water and then stretched tightly over the cast, so that it is moulded closely to its contour. Fig 29 shows a block leather

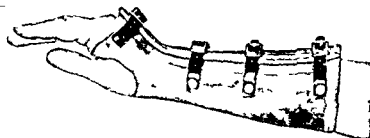

Fig 65
Casted block leather wrist splint

hip spica in process of construction. After the block leather has dried on the cast it is removed and sent for fitting. The edges to be trimmed off are also marked at this time. On return to the splintmaker the block leather is reinforced with metal strips and treated with varnish. Fig 64 shows a moulded block leather spinal jacket and Fig 65 a block leather wrist splint. Block leather hip spicas are shown in Fig 165.

Shoe alterations

The nurse may be asked to advise patients as to the type of shoe suitable for alterations ordered by the surgeon. In general a shoe which the patient knows to be comfortable is preferable to a new one provided that it is in good repair and is otherwise suitable. A shoe presented for alteration should be a perfect fit and having a strong leather upper which is deep enough to embrace the foot firmly, a straight inner border, a rounded toe and a wide flat heel. Women patients who are unused to wearing flat heeled shoes may be averse to this, but they should be persuaded to adopt this type of shoe except on "dress" occasions. In general, slip on shoes or those fastened by means other than lacing are not suitable, and crepe soles are definitely contra indicated. Children are often best served by

Elbow cage

This splint may be ordered in the late treatment of tuberculosis of the elbow joint, or in any other condition in which a degree of protected movement of the elbow is required. It is similar in construction to a knee cage (Fig 62).

Measurements A cast of the limb is required. State the range of movement to be permitted.



Fig 63

Cock up splints supply useful emergency fixation. A Long cock up B Short cock up

Cock up splints

The long and short cock up splints shown in Fig 63 are used as purely temporary splintage in injuries to the wrist, hand or fingers.

Measurements *Long Cock up* From the finger tips to the middle of the forearm.

Short Cock up From the transverse creases in the palm of the hand to mid forearm.

Cramer wire

Cramer wire is used for making abduction splints to support the shoulder and arm as for example in Erb's palsy (Chap XXIX Fig 270). The wire is bent to fit the part and is padded with wool covered by a gauze bandage.



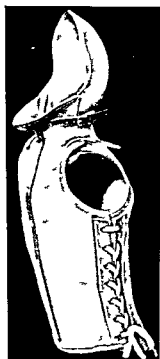

Fig 64

Casted black leather jacket

Insoles

Insoles are made of leather and are worn inside the shoes. They are convenient for the patient as they can be transferred from one pair of shoes to another.

An insole with metatarsal button or bar (Fig 67) is ordered for the same purpose as a metatarsal bar to the shoe.

To trace for an insole with metatarsal bar or button. Place a little ointment on the sole of the foot behind the metatarsal heads, previous experiment with felt pads and strapping should have determined its exact situation (Fig 103). The patient then stands and places the foot on a piece of paper, and a tracing is taken by holding a pencil upright and outlining the



Fig 67

A. Insole with metatarsal bar B. Insole with inside raising to heel
C. Insole with metatarsal button

foot. An impression is left by the ointment which indicates the situation of the button. It is necessary to outline this, or the ointment may soak into the paper and cover too large an area.

Insoles with inside raising to heel and/or sole may be ordered in cases of flat foot. A tracing of the foot is required.

Moulded leather insoles are made on a cast taken with the foot held in the desired position. They are ordered in conditions in which support for the foot is required, as in permanent flat foot (Chap VIII)

the "Start Rite" type of shoe, it is essential that they do not become out grown and that they are kept in good repair

Inside raising to the heel—*crooked heel*, may be ordered in any condition in which inversion of the foot is desired, notably in flat foot and in knock knee (Chap VIII) It consists of a piece of leather, of a thickness decided upon by the surgeon, placed between the upper and the sole on the inner side of the heel of the shoe (Fig 66) More rarely, inside raising is also applied to the sole of the shoe

Single Thomas' heel—*Inside raising of elongated heel*—*crooked and elongated heel*, is ordered in the same conditions when a greater degree of inversion of the foot is desired (Fig 66)



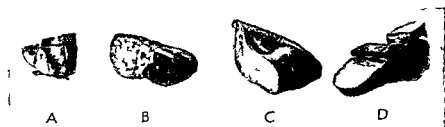

Fig 66

Shoe alterations A Inside raising to heel (crooked heel) B Single Thomas' heel (crooked and elongated heel) C Double Thomas' heel D Metatarsal bar

Double Thomas' heel The crooked elongated heel is prolonged until it merges with the sole It is ordered when still greater inversion of the foot is desired (Fig 66)

Outside raising to the heel of the shoe is applied in the same way as inside raising It is ordered only in the late treatment of congenital talipes equinovarus (Chap VI), and occasionally in the treatment of strain or rupture of the external collateral ligament of the ankle joint (Chap XXVI)

Metatarsal bar This consists of a strip of leather nailed to the sole of the shoe behind the metatarsal heads It is placed obliquely so as to conform with the arrangements of the metatarsal bones (Fig 66) It is ordered in any condition in which it is desirable to relieve weight bearing on the metatarsal heads as in claw foot, hallux valgus and metatarsalgia (Chap VIII)

Insoles

Insoles are made of leather and are worn inside the shoes. They are convenient for the patient as they can be transferred from one pair of shoes to another.

An insole with metatarsal button or bar (Fig 67) is ordered for the same purpose as a metatarsal bar to the shoe.

To trace for an insole with metatarsal bar or button Place a little ointment on the sole of the foot behind the metatarsal heads, previous experiment with felt pads and strapping should have determined its exact situation (Fig 103). The patient then stands and places the foot on a piece of paper, and a tracing is taken by holding a pencil upright and outlining the



Fig 67

A Insole with metatarsal bar B Insole with inside raising to heel
C Insole with metatarsal button

foot. An impression is left by the ointment which indicates the situation of the button. It is necessary to outline this, or the ointment may soak into the paper and cover too large an area.

Insoles with inside raising to heel and/or sole may be ordered in cases of flat foot. A tracing of the foot is required.

Moulded leather insoles are made on a cast taken with the foot held in the desired position. They are ordered in conditions in which support for the foot is required, as in permanent flat foot (Chap VIII).

CHAPTER VI

CONGENITAL DEFORMITIES

Torticollis Congenital torticollis Clinical features Treatment Operative treatment Acquired torticollis Congenital dislocation of the hip joint Pathological changes Symptoms and signs Treatment Conservative treatment Putti's mattress Manual reduction and plaster fixation Nursing care Reduction by traction and cross pull on double abduction frame Nursing care Later treatment Operative treatment Congenital talipes equino varus Clinical features Treatment Correction by manipulation Methods of maintaining correction Application of strapping Application of Dennis Browne splints Application of plaster Nursing care Later treatment Operative treatment Congenital talipes calcaneo valgus

TORTICOLLIS (Wry neck)

THIS is a deformity of the neck in which there is rotation of the head to one side and lateral flexion to the other. It may be congenital or acquired. The congenital type is by far the more common.

The cause may be (1) in the cervical spine itself, or (2) in the muscles controlling it.

(1) *Causes in the cervical spine may be*—(a) *Congenital* due to hemi vertebrae or spina bifida. (b) *Acquired* due to an inflammatory lesion such as tuberculosis or osteomyelitis.

(2) *Causes in the muscles controlling the cervical spine may be*—(a) *Congenital*, due to injury to the sterno cleido mastoid muscle at birth (e.g. during forceps delivery) causing a haematoma called a 'sterno mastoid tumour'. This may later result in an ischaemic condition in the muscle. (b) *Acquired* torticollis may be postural, paralytic, rheumatic or spasmodic. These types will be described later.

Congenital torticollis Clinical features The child is brought to the surgeon because the parents notice that he "holds his head on one side". On examination, it will be seen that the head is rotated to one side and flexed to the other, and on this side the shoulder may be raised. This is due to contracture of the sterno cleido mastoid muscle on one side, which turns the head so that the chin points towards the normal side, and the

neck flexes laterally towards the affected side (Fig 68) On attempting to correct the deformity the sterno cleido mastoid stands out as a tight band, the maximum constricture being in the clavicular head of the muscle In patients in whom the deformity is of long standing, there will be facial asymmetry



Fig 68
Left torticollis

due to an attempt on the part of Nature to maintain the eye level This results in the features of the affected side being smaller than those of the other

Treatment *No treatment is advised until disease of the cervical spine itself has been excluded by X ray examination* It may be conservative or operative Operative treatment is undertaken in late cases or when conservative measures have failed after reasonable period In older patients, if the deformity is not severe, interference is not as a rule advised, as the facial asymmetry will persist and become more noticeable and there may also be complications such as headache and giddiness following alteration of the eye level

Conservative treatment In early life, passive stretchings to the affected muscle are given as soon as possible after birth The mother is usually taught to do this by a physiotherapist, but the nurse may be called upon to assist The baby lies on a firm

couch, and while its shoulders are held by an assistant the head is gently but firmly flexed away from the affected side and rotated towards it. Great care must be taken in handling the baby's head. The baby may also wear a collar made of news paper rolled in a handkerchief or other soft material. Re-education is commenced when the child is old enough to follow moving objects with his eyes.



Fig 6J

Plaster cast applied after operative correction of right sided torticollis

Operative treatment In an older child the most usual treatment is open or subcutaneous tenotomy of the sternomastoid muscle, followed by fixation in the over corrected position, either between sandbags with a towel over the forehead or by plaster fixation. A plaster jacket may be applied immediately after operation or after twenty four hours (Fig 69). If sandbags are used post operatively, it is the nurse's duty to see that the head is held continuously in the over corrected position, i.e. flexed away from the affected side and rotated towards it—"chin towards the dressing". The arm on the affected side may be tied down to the bed. Passive stretchings and active exercises are introduced immediately. The patient must be fed and washed and is not allowed to sit up. The position is maintained for about

ten days, when a collar may be applied and the patient is allowed up (Fig 70) In addition to the special stretchings and exercises, the child is given general postural exercises and taught self correction in front of a mirror The collar is worn until the patient can voluntarily hold the over corrected position



Fig 70

Left sided torticollis wearing collar The collary strap shown in Fig 45 has been omitted in this case

Plaster fixation If plaster fixation is used, the child's hair must be cut and perfectly clean, otherwise pediculi capitis will multiply beneath the plaster The plaster is dried as described in Chap IV, and the same care is needed It is worn for about six weeks

Acquired torticollis *Postural torticollis* is due to habitual bad head position and is usually associated with other postural deformities such as scoliosis or with defective sight or hearing

Treatment Passive stretchings and active exercises are given combined with general postural, breathing, and setting up exercises and attention to the general health Predisposing causes, such as inadequate lighting and seating accommodation in school, are removed Defective sight or hearing will be dealt with

Paralytic torticollis is caused by paresis or paralysis of one sterno mastoid muscle when its opponent is working normally. The head is bent to the side of the healthy muscle and rotated away from it. The paralysis may be due to polio myelitis or to damage to the spinal accessory nerve (e.g. during removal of glands of neck).



Fig 71

Traction applied by means of a head harness for spasmodic torticollis. The head of the bed is raised to supply counter traction.

Treatment usually consists of plaster fixation in the corrected position followed by strengthening exercises for the weak muscle and stretching exercises for the healthy one.

Rheumatic torticollis is a myositis of the sterno mastoid and trapezius or other neck muscles caused by draughts, or by absorption of toxins from a septic focus elsewhere in the body (e.g. septic teeth, tonsils or glands of the neck). The shoulder muscles are often involved too. The deformity is not as a rule a severe one.

Treatment usually consists of local heat, electrotherapy and exercises with attention to the general health and removal of the underlying cause.

Spasmodic torticollis is usually associated with some other

disorder of the central nervous system. It may follow a general illness, especially if there is long continued sepsis.

Treatment consists of removal of the underlying cause, and improvement of the general health. Physiotherapy is usually ordered and traction by means of a head suspension apparatus is sometimes used. (Fig 71). This type of torticollis is disappointing and difficult to treat.

Torticollis due to bony disease requires general treatment and immobilisation as described elsewhere.

CONGENITAL DISLOCATION OF THE HIP-JOINT

This is a partial or complete displacement of the femoral head from the acetabulum. It may be unilateral or bilateral, it is more common amongst girls and tends to run in families. The cause is thought to be (1) an error of development (2) intrauterine pressure.

Pathological changes (1) *In the bones* The acetabulum is shallow and shelving, and does not develop normally owing to the displacement of the femoral head and consequent lack of functional demand. A "false acetabulum" develops with weight bearing if the femoral head is so displaced as to rest on the dorsum of the ilium. The femoral head is displaced upwards and backwards and either stands away from the acetabulum or rests on the dorsum ilii. It is large in comparison with the acetabulum and is often flattened. The femoral neck is shortened and anteverted (i.e. bent forwards) and coxa vara is present.

(2) *Changes in soft structures* The capsule is stretched, and is said to assume an "hourglass" shape, with a central constriction which may prove an obstacle to reduction. The adductor muscles, tensor fascia femoris and sartorius shorten, while the obturators and quadratus femoris are stretched. Gluteus medius and minimus become shortened and are at a mechanical disadvantage.

Symptoms and signs (1) *In early life, before weight bearing* the observant nurse or mother may notice that the legs cannot be fully abducted. The perineum is abnormally broad, and the buttocks flattened. Sometimes a swelling in the gluteal region denotes the displaced position of the femoral head.

Paralytic torticollis is caused by paresis or paralysis of one sterno mastoid muscle when its opponent is working normally. The head is bent to the side of the healthy muscle and rotated away from it. The paralysis may be due to poliomyelitis or to damage to the spinal accessory nerve (e.g. during removal of glands of neck.)



Fig 71

Traction applied by means of a head harness for spasmodic torticollis. The head of the bed is raised to supply counter traction.

Treatment usually consists of plaster fixation in the corrected position, followed by strengthening exercises for the weak muscle and stretching exercises for the healthy one.

Rheumatic torticollis is a myositis of the sterno mastoid and trapezius or other neck muscles caused by draughts, or by absorption of toxins from a septic focus elsewhere in the body (e.g. septic teeth, tonsils or glands of the neck). The shoulder muscles are often involved too. The deformity is not as a rule a severe one.

Treatment usually consists of local heat, electrotherapy, and exercises with attention to the general health and removal of the underlying cause.

Spasmodic torticollis is usually associated with some other

disorder of the central nervous system. It may follow a general illness, especially if there is long continued sepsis.

Treatment consists of removal of the underlying cause, and improvement of the general health. Physiotherapy is usually ordered and traction by means of a head suspension apparatus is sometimes used (Fig 71). This type of torticollis is disappointing and difficult to treat.

Torticollis due to bony disease requires general treatment and immobilisation as described elsewhere.

CONGENITAL DISLOCATION OF THE HIP-JOINT

This is a partial or complete displacement of the femoral head from the acetabulum. It may be unilateral or bilateral, it is more common amongst girls and tends to run in families. The cause is thought to be (1) an error of development, (2) intrauterine pressure.

Pathological changes (1) *In the bones* The acetabulum is shallow and shelving and does not develop normally owing to the displacement of the femoral head and consequent lack of functional demand. A "false acetabulum" develops with weight bearing if the femoral head is so displaced as to rest on the dorsum of the ilium. The femoral head is displaced upwards and backwards and either stands away from the acetabulum or rests on the dorsum illi. It is large in comparison with the acetabulum and is often flattened. The femoral neck is shortened and anteverted (i.e. bent forwards) and coxa vara is present.

(2) *Changes in soft structures* The capsule is stretched, and is said to assume an "hourglass" shape, with a central constriction which may prove an obstacle to reduction. The adductor muscles tensor fascia femoris and sartorius shorten, while the obturators and quadratus femoris are stretched. Gluteus medius and minimus become shortened and are at a mechanical disadvantage.

Symptoms and signs (1) *In early life, before weight bearing*, the observant nurse or mother may notice that the legs cannot be fully abducted. The perineum is abnormally broad and the buttocks flattened. Sometimes a swelling in the gluteal region denotes the displaced position of the femoral head.

(2) *In later life, after weight bearing has commenced*, there is a limp which may be slight at first and becomes more marked as the child grows. In unilateral cases, the limp takes the form of a dip to the affected side, and there will be shortening of the limb. If the condition is bilateral there will be a dip to both sides, resulting in a waddling gait, and the legs will appear short in comparison with the trunk. The perineum is wide, the buttocks broad and flattened, and there is a lumbar lordosis due to the forward tilt of the pelvis. In both unilateral and bilateral cases there is prominence of the great trochanter, limitation of abduction and external rotation, and flexion deformity. There is a hollow in the groin which is normally filled by the femoral head and the femoral vessels may be difficult to palpate.

Telescoping may be elicited, i.e. the limb can be moved upwards and downwards in its long axis.

Trendelenburg's sign. This can be elicited by asking the patient to stand on first one leg and then the other. When standing on the affected side, the pelvis drops on the sound side due to the failure of the gluteus medius and minimus to keep the pelvis level. This is due to their shortening and inability to contract when weight is borne on the affected side. In bilateral cases, this sign is present on both sides.

X rays will show the degree of displacement of the head, and a small, ill developed acetabulum.

An arthrogram may be advised, especially in cases which fail to respond to conservative attempts at reduction. Radio opaque material is injected into the joint and obstacles to reduction are more clearly revealed than by ordinary X ray films.

Treatment. The earlier this is instituted, the better the outlook, as once the femoral head is replaced in the acetabulum, normal development and growth will proceed.

Aims of treatment. To reduce the dislocation to maintain reduction, and to preserve the normal contours and function of the joint.

Conservative treatment. (1) *Putti's mattress*. This consists of a solid triangular wedge which is inserted between the child's legs. It is secured by a series of straps, and the degree of abduction is gradually increased. It is removed daily for cleansing and the limb is meanwhile gently manipulated into

abduction and internal rotation. This method of treatment is useful only during the first year of life (Fig 72)

(2) **Manual reduction and plaster fixation** The dislocation is reduced by manipulation under anaesthesia and X ray control. Plaster fixation may be —(a) Frog plaster (b) Batchelor plaster



Fig 72
Putti's mattress (Farquharson)

(a) **Frog-plaster** This extends from the nipple line to the ankles and is applied on a hip prop with the hips in full abduction and external rotation, and the knees flexed to the right angle (Fig 73)

Immediate nursing care When the plaster is wet, it is supported on three firm pillows covered with waterproof material and arranged as shown in Fig 73. A suitable receptacle such as a kidney dish is kept in position to prevent soiling of the plaster until regular habits are established. Other nursing details will be found in Chap IV

Daily nursing care These patients are healthy children and should be allowed to develop as such. Once the plaster is

dry, and so long as it remains in good repair, activity within the limits of splintage is encouraged, for example, the child is allowed to crawl about the floor. If of a suitable age, he should sit at a table for meals and should be encouraged to play with other children. Contamination of the plaster is avoided by the following means —

(a) Training the child in regular habits, e.g. "holding out", or "potting", in children who are accustomed to it.

(b) In very young children, a suitable receptacle is kept in position until such time as regular habits are established.



Fig 73
Frog plaster

(c) It is sometimes advisable to cover the plaster with jaconet in the region of the genitals, or to arrange a piece so that it falls from the buttocks into a receiver and forms a water shed.

Later treatment The frog-plaster is retained for about nine to eighteen months or until it is thought that reduction is secure. The child may then be allowed to kick free in bed over pillows or successive plasters are applied at four monthly intervals reducing the angle of flexion and abduction each time.

(b) **The Batchelor plaster** After reduction the legs are encased in plaster from the groins to the ankles in abduction and internal rotation. The plasters are then attached to a broomstick. Fixation is thus achieved whilst allowing flexion and extension at the hip joint. (Fig 74)

Nursing care is similar to that required for broomstick plasters. (See Chap XI)



Fig 74
Batchelor Pla ters.

Treatment on removal of plaster consists of free mobilisation and exercises in bed followed by re education in walking. Supervision is continued until growth has ceased.

(3) **Reduction by traction and cross pull on double abduction frame** A double abduction frame with C shaped cross bar and two saddles is required. One saddle is of the ordinary



Fig 75

First stage in reduction by traction and cross pull. Strong traction is exerted by skin extensions and by tying the frame to the raised foot end of the bed.

type while the other has leg portions abducted to 180° (Fig 40)

Method Skin extensions are applied and the child is immobilised on the frame as described in Chap XI. At first, the hips are held in about 20° abduction, and steady traction is exerted (Fig 75). It is usually necessary to tie the frame to the foot of the bed, which is elevated so that counter traction is provided and the pressure of the groin strap is relieved. It is important to remember that over powerful traction and rough handling may result in interference with the blood supply to the femoral head. When check X rays show that the femoral head is opposite the acetabulum gradual abduction is commenced, increasing it a few degrees every second day. When the 80° or 90° position has been reached and further X rays show that the

head still remains opposite the acetabulum, abduction is further increased and cross pull commenced (Fig 76)

Cross pull requirements — A small metal gutter splint moulded to the shape of the patient's thigh, a piece of felt and a strong bandage or piece of ticking

Method of application Cover the gutter splint with felt, and place it on the outer side of the patient's thigh. Slip the bandage under the limb, bring it round the gutter splint and

Fig 76

Showing the method of applying cross pull (See text)

tie it to the frame on the opposite side. Alternatively cross pull may be exerted by passing a canvas sling around the thigh and attaching it to a weighted cord which travels over a pulley fixed to the opposite side of the bed.

In bilateral cases the same procedure is adopted on the other side. The degree of abduction is then further increased traction and cross pull always being maintained until the 180 position has been reached. At this stage there should be clinical and radiological evidence that reduction is complete (Fig 77)

Nursing care This is similar to that described in Chap XI for a patient on an abduction frame. The following special points should be noted

General care In older children, sedatives may be necessary

ary for the relief of pain. This method of treatment is not as a rule ordered for patients over the age of six years.

Daily care of splintage (a) Extension tapes and cross pull must *always* be kept taut. (b) Be sure that the cross pull is exerted as *high up on the femur as possible*, and does not merely exert strain on the knee joint. (c) See that pressure sores do not occur under the gutter splint. (d) Bandaging must not interfere with the blood or nerve supply to the limb.

Fig 77

Final stage in reduction. The legs are now abducted 180°

Later treatment The position is maintained until the femoral head and acetabulum are reconstituted and reduction is stable. Plaster fixation either of the frog or Batchelor type may then be substituted for the frame, or the child is allowed to mobilise the legs in bed and weight bearing is eventually resumed.

Operative treatment (1) If closed reduction fails and an arthrogram shows the presence of a block to full reduction, *open reduction* may be advised. Excision of an inverted limbus may be indicated and this procedure may be followed by a corrective osteotomy.

Osteotomy to correct ante version of the femoral neck may be advised, or a reconstruction operation, when the acetabulum is made deeper and the femoral head covered by its capsule, is brought down into this new socket.

(2) In later cases when deformity is present and where other methods have failed, some type of osteotomy of the femur may be required. In later life, arthrodesis may be advised in these cases where osteo arthritis has supervened particularly if only one hip is affected. In bilateral cases, however, arthroplasty may be the better choice so that some degree of hip movement may be maintained.

After care Open reduction is followed by the application of a plaster spica, either single or double, or occasionally, frame fixation, otherwise a plaster spica is used. Osteotomy and arthrodesis requires fixation in a single or double spica respectively. The after treatment for arthroplasty is described in Chap XVI.

CONGENITAL TALIPES EQUINO-VARUS (Club-foot)

This deformity consists of plantar flexion at the ankle joint inversion at the sub astragaloid joint, and adduction at the mid tarsal joint with internal rotation of the tibia. In extreme cases the foot is so turned inward as to bring the sole into contact with the inner border of the tibia (Fig 78).

Most cases of club foot are termed idiopathic as no satisfactory cause is known, increased intra uterine pressure and developmental error is blamed. Other causes may be *osseous* as when there is a major bony defect such as congenital absence of the tibia, *nervous*, as in spina bifida or *muscular*, as in arthrogryphosis congenita multiplexa. In this condition the muscles of the body fail to split up into the normal groups and by their malfunction many deformities arise. This type of club foot is exceedingly difficult to treat.



Fig 78
Gross club foot deformity.

Clinical features. In bilateral cases one foot is often worse than the other. In unilateral cases the deformity is

ary for the relief of pain. This method of treatment is not as a rule ordered for patients over the age of six years.

Daily care of splintage (a) Extension tapes and cross pull must *always* be kept taut. (b) Be sure that the cross pull is exerted as *high up on the femur as possible*, and does not merely exert strain on the knee joint. (c) See that pressure sores do not occur under the gutter splint. (d) Bandaging must not interfere with the blood or nerve supply to the limb.

Fig 77

Final stage in reduction. The legs are now abducted 180°

Later treatment The position is maintained until the femoral head and acetabulum are reconstituted and reduction is stable. Plaster fixation, either of the iron or Batchelor type may then be substituted for the frame or the child is allowed to mobilise the legs in bed and weight bearing is eventually resumed.

Operative treatment (1) If closed reduction fails, and an arthrogram shows the presence of a block to full reduction, *open reduction* may be advised. Excision of an inverted limbus may be indicated, and this procedure may be followed by a corrective osteotomy.

Osteotomy to correct ante version of the femoral neck may be advised or a reconstruction operation when the acetabulum is made deeper and the femoral head covered by its capsule is brought down into this new socket.

may result in genu valgum, damage to the upper tibial epiphysis, or even fracture of the tibia. *The inversion and adduction of the foot is corrected first, and the plantar flexion last.* We will now assume that the right foot is to be corrected. Whilst an assistant protects the knee, place both thumbs on the head of astralagus, pressing it back into the mortice of the tibia and

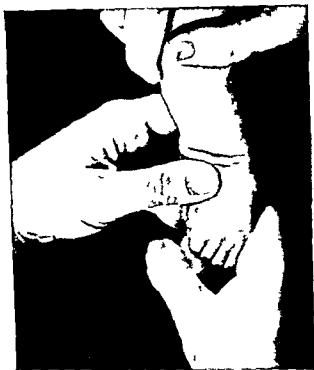

Fig 80

Showing position of operator's hands during manipulation of a congenital club foot

fibula the fingers of the left hand pass round the outer side of the foot and grasp the heel, and the fingers of the right hand pass round the inner side of the foot (Fig 80). Whilst exerting pressure with the thumbs draw the foot *downwards* then *outwards* and *upwards*, so that the toes describe a complete semi circle. Unless this manoeuvre is carried out, the astragalus will not be replaced, correction will occur at the mid tarsal joint only, and a boat shaped foot will result. As the foot is drawn outwards, the adduction and inversion is corrected, when it is certain that this is accomplished the fingers which grasp the heel pull it slowly downwards, and the foot is dorsiflexed

smaller and less well developed than its fellow. The deformity is at first one of soft tissues only, but bony changes eventually occur. The muscles and tendons are poorly developed; they are tensely contracted on the inner side of the foot and stretched on the outer side. The tendo Achilles is shortened. The astragalus can be seen and felt on the dorsum of the foot, and that part which escapes from between the malleoli becomes broadened. The calcaneus is tilted medially so that the heel is small, poorly developed and tucked up, and scaphoid and cuboid become displaced inwards. The skin on the dorsum of the foot



Fig. 79
Right congenital club foot

is stretched and thin and there are abnormal creases on the inner border and on the sole.

In many cases there is genu valgum. If weight bearing is attempted, bursae and callosities develop along the outer side of the foot, and the gait is stumbling and difficult.

Treatment depends upon the stage at which the deformity is first seen. *Ideally it should commence as soon as possible after birth.* In a young baby, treatment consists of correction of the deformity by frequently repeated manipulation.

Method of manipulation. The baby lies on the lap of an assistant or on a convenient table. In the case of a new born baby the mother may not at first be in a fit state to see the manipulations, but once the baby is completely in the care of his mother her co-operation is essential. Manipulation is often difficult because of the smallness of the baby's foot, and it is most essential that an assistant protects the knee from strain by grasping the calf in both hands. Failure to support the leg

with adhesive felt in such a way as to elevate the outer side of the sole of the foot and produce eversion (Fig 82) After manipulation, apply the sole pieces strapping them on firmly. The leg piece projects outwards from the leg. This in turn is strapped on, and pulls the foot into valgus. Both sole pieces are then fastened to the cross bar pointing outwards in as much external rotation as can be gained (Fig 83). If there is a normal foot, it is arranged in a normal position, but pointing outwards about 20°. The child is encouraged to kick and stand in the splint. It provides correction whilst allowing develop-



Fig 82

Dennis Browne's splints
The right foot piece has been padded with adhesive felt so as to elevate the outer side of the foot
(Aylor)



Fig 83

Dennis Browne splints are applied so that the sole pieces point outwards in as much external rotation as can be gained (Aylor)

ment of the musculature. Re-manipulation and re-application is generally required about once weekly. Later, Dennis Browne boots may be worn. They unlace completely so that the toes stick out of the open ends as the child grows (Fig 57).

Application of plaster The plaster may be skin tight, but it is usual to cover the limb with wool roll. While correction of the deformity is maintained apply the plaster in the usual way carrying the bandage from within outwards. Firm pressure is applied beneath the calcaneo cuboid joint. In young children the knee is usually flexed to a right angle and included in the plaster. This tends to prevent the child kicking the plaster off. A strip of elastoplast applied round the leg beneath the top of a below knee plaster will prevent the child kicking it off. Plasters are changed when necessary.

During the procedure, do not release your grasp or allow the foot to fall back into the deformed position, even for a moment. The manoeuvre must be performed, as it were, in one fell swoop, not in a series of disjointed movements. Allowing the foot to fall back only increases reactionary swelling.

Methods of maintaining correction After manipulation the foot is held in the over-corrected position by one of the following —

(1) Adhesive strapping. (2) Dennis Browne splints (Fig 83) (3) Plaster fixation

In very young babies adhesive strapping is generally advised. After the age of three months, when the child is able to kick, Dennis Browne splints may be used. Later still plaster fixation may be employed.

Application of strapping Prepare beforehand a strip of adhesive tape about 2 ins. wide, according to the size of the foot and long enough to extend up to the knee. Place a piece of lint on the strapping to protect the skin, leaving about 1 in. free at each end. Lay the sticky piece on the dorsum of the foot, carry the strapping round the inner side of the foot, under the



Fig 81

Method of applying corrective strapping in congenital club foot

sole then encircle the foot and whilst maintaining full correction, attach it to the outer side of the leg just below the knee (Fig 81). In older children, the strapping may be carried above the knee. A further strip encircles the leg just above the ankle. The strapping must pass directly beneath the calcaneo cuboid joint. Failure to support this joint will result in a boat-shaped foot. Strapping is renewed at two or three day intervals and the manipulation is repeated each time. Further strapping can sometimes be applied over the original application. J-shaped aluminium 'banana' splints may be used in conjunction with the strapping.

Application of Dennis Browne splints Remove the foot pieces from the cross bar. Pad the outer side of the sole piece

is the first sign of relapse. Supervision is continued until growth has ceased, as relapsed cases are difficult to treat.

Operative treatment may consist of elongation of the tendo Achilles, tenotomy of tight structures and wrenching, or some other soft tissue operation. Old untreated cases may require stabilisation of the foot, and amputation may be advised in the case of untreated adults.

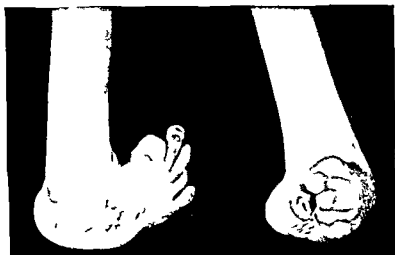

Fig. 84
Untreated congenital club foot in an adult

Congenital talipes calcaneo-valgus

In this deformity, the foot is dorsiflexed and everted, and the tendo Achilles is lengthened. The deformity is the exact opposite of that seen in club foot, but it is more amenable to treatment. There may be a club foot on the opposite side.

Treatment consists of a complete plaster or an anterior plaster shell holding the foot in equino varus. Inside raising to the heel of the shoe and foot exercises may be ordered when the child begins to walk.

Nursing care Whatever method of fixation is chosen, the nursing points to be observed are summarised under one heading

(1) These children are generally treated as out patients *Never allow the child to leave the hospital or clinic until you are satisfied that the circulation in the toes is adequate* Instruct the child's mother to observe the toes and to get in touch with you at once should anything untoward occur Some swelling of the toes is to be anticipated but they should be pink and flush rapidly with blood on release of digital pressure Gross swelling combined with discolouration is a matter for concern *The fixation may have to be renewed, but it is never removed altogether, and there is no excuse for losing the correction gained* A posterior plaster shell in the corrected position can be applied as a temporary measure

(2) The skin must be kept clean and dry During renewal of splintage, wash the leg and foot carefully, always maintaining the corrected position Pay special attention to areas which have received pressure Rub the leg with a little ether or spirit Make every effort to keep the splintage dry A small piece of felt or cardboard may be used to protect the base of the great or little toe from pressure Always put strapping on a slightly different area of skin each time it is renewed *Never cease the splinting because of pressure sores or skin irritation* A partly corrected foot that is set free will become more resistant to treatment than one which has never been touched As already stated, a posterior plaster shell can be used to maintain the corrected position

Later treatment As a rule treatment commenced soon after birth results in complete correction at the age of six months to one year The child is carefully observed when walking commences Dennis Brown boots or plaster shells may be worn at night As soon as he is old enough to co operate *muscle re education* is commenced with special reference to the evertors and dorsiflexors of the foot Re education in walking is essential An inside iron outside T strap with outside raising to the heel of the shoe is occasionally ordered especially in those cases in which there is weakness of the evertor muscles When examining the child at an After care Clinic note whether the tendo Achilles retains its length Contracture of this tendon

Structural kyphosis is due to the following conditions —

(a) *Congenital wedging of vertebrae* Treatment consists of spinal exercises and support such as a Jones' spinal brace

(b) *Inflammatory conditions* such as tuberculosis Treatment consists of general measures and immobilisation as described elsewhere (Chap X)



Fig 85

Dorsal kyphosis of severe degree



Fig 86

Lordosis due to poliomyelitis affecting the abdominal and gluteal muscles

(c) *Epiphyseal derangements* Scheuermann's disease and its treatment is described in Chap XX *Caldie's disease* is a similar condition but only one vertebra is affected as opposed to Scheuermann's disease in which several vertebrae are involved Treatment consists of immobilisation on a frame or plaster bed, followed by a spinal support and exercises

(d) *Spondylitis ankylopoetica* (Chap XVIII)

(e) *Hummel's disease* is a crumbling collapse of one vertebral body, following injury Gross collapse may result in para-

CHAPTER VII

DEFORMITIES OF THE SPINE (KYPHOSIS, LORDOSIS, SCOLIOSIS)

Function of the spine	Kyphosis	Postural kyphosis	Treatment
Structural kyphosis	Lordosis	Causes	Treatment
primary and secondary	Postural scoliosis	Structural scoliosis	
Aims of treatment	Treatment of postural coliosis	Treatment of structural scoliosis	The Risser turnbuckle jacket

THE spine is an organ of great flexibility subservient to the motor functions of the whole body. Its mechanical function can be summarised as follows —

(1) It is a sustaining rod maintaining the upright position, and carrying the weight of the body

(2) It is an anchorage for powerful muscles not only for those of the trunk, but for those of the shoulder and pelvic girdles

(3) It is a buffer spring receiving in endless and rapid sequence innumerable jars and jolts associated with the function of the body

(4) It is a casing of safety for the spinal cord and nerves

Kyphosis is said to be present when there is an exaggeration of the normal dorsal curve (Fig 85) it may be *postural* or *structural*

Postural kyphosis is due to habitual bad position

Predisposing causes Weak musculature especially at the period of rapid growth other predisposing causes include mouth breathing defective sight or hearing bad seating or light ing in schools tight clothing and mental apathy There may be a poking chin contracture of the pectoral muscles and round ing of the shoulders A compensatory lordosis may be present and the hip flexors and hamstrings may be contracted

Treatment includes removal of underlying causes attention to the general health and intensive physiotherapy Exercises are given to strengthen the entire musculature, with special emphasis on the erector spinae and transverse shoulder muscles

Structural kyphosis is due to the following conditions —

- (a) *Congenital wedging of vertebrae* Treatment consists of spinal exercises and support such as a Jones' spinal brace
- (b) *Inflammatory conditions* such as tuberculosis Treatment consists of general measures and immobilisation as described elsewhere (Chap X)



Fig 85

Dorsal kyphosis of severe degree



Fig 86

Lordosis due to poliomyelitis affecting the abdominal and gluteal muscles

(c) *Epiphyseal derangements* Scheuermann's disease and its treatment is described in Chap XX. Calvé's disease is a similar condition but only one vertebra is affected, as opposed to Scheuermann's disease in which several vertebrae are involved. Treatment consists of immobilisation on a frame or plaster bed followed by a spinal support and exercises.

(d) *Spondylitis ankylopoetica* (Chap XVIII)

(e) *Kummel's disease* is a crumbling collapse of one vertebral body, following injury. Gross collapse may result in para-

plegia Treatment consists of immobilisation on a frame or plaster bed, followed by a spinal support or plaster jacket combined with hyperextension exercises A spinal fusion may be advised

(f) *Osteo arthritic kyphosis* is treated by rest, support, and physiotherapy (Chap XVI)

Lordosis is said to be present when there is an exaggeration of the normal lumbar curve (Fig 86)

Causes include the following —

- (a) It may be compensatory to kyphosis
- (b) It may be compensatory to flexion deformity of the hip joint, as in congenital dislocation of that joint
- (c) Wrong idea of posture
- (d) Weakness or paralysis of the abdominal or gluteal muscles

(e) Muscle imbalance, as when there is contracture of the hip flexors with long hamstrings and an increased forward tilt of the pelvis Short hamstrings with backward tilting of the pelvis produces a short sharp lordosis which is accompanied by a long gradual kyphosis

(f) Inflammatory lesions such as tuberculosis

(g) Traumatic lesions such as a fracture of the spine
Spondylolisthesis a condition in which the fifth lumbar vertebra becomes displaced forward on the sacrum, produces a varying degree of lordosis

Treatment depends upon the cause Those cases in groups (a) and (b) require correction of the primary deformity Groups (c) (d) and (e) are treated by exercises Group (f) and (g) require immobilisation as described elsewhere Fusion of the spine is sometimes indicated

Scoliosis is a deformity of the spine in which there is lateral bending with rotation The deformity is described according to the region affected and the direction of the curve, for example, right dorsal left lumbar scoliosis (Fig 87) A deviation of the whole of the spinal column to one side is known as a total or C curve A curve in one direction with compensatory curves above and below in the opposite direction is known as an S curve

Symptoms and signs may be slight at first, depending on the age of the patient and the severity of the curve. In mild cases the only complaint may be the unsightliness of the deformity, later, there is fatigue and aching pain in the back, and in severe cases, where compensation has not been effected, respiratory and cardiac complications may follow and be so severe as to endanger the patient's life.

There are two main types of scoliosis —

1 **Primary scoliosis** This may be *postural* and due to habitual bad position, some correction can be voluntarily achieved by the patient's own efforts. *Structural scoliosis* on the other hand is due to structural changes in the part involved and cannot be voluntarily corrected by the patient.

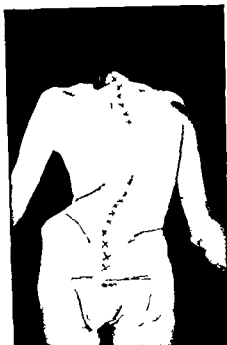

Fig 87
Right dorsal left lumbar scoliosis of severe degree

Scoliosis is further described as *congenital* or *acquired*. Congenital scoliosis is due to a structural defect of the vertebral column such as hemi vertebra, or absence of some vertebrae, acquired scoliosis is due to some condition arising in later life.

Primary scoliosis may be due to one of the following —

- (a) *Idiopathic* scoliosis occurs in about 80 per cent of cases. It is most common in girls.
- (b) *Paralytic* scoliosis occurs as a result of poliomyelitis (Chapter XXII) and may be due to muscle imbalance.
- (c) *Rachitic* scoliosis appears as a manifestation of rickets (Chapter XXI).
- (d) *Diseases of the nervous system*, such as cerebral palsy.
- (e) *Destructive disease of the spine* such as tuberculosis.

2 **Secondary scoliosis** occurs as the name suggests as a result of a deformity of some other part of the body, for example shortening of one leg, epiphyseal changes, empyema

of sciatica *Treatment* is directed at correction of the primary deformity

Treatment Many factors must be considered before treatment is embarked upon, including the age of the patient, the severity of the symptoms the degree of mobility of the spine and the amount of structural change

Broadly speaking *the aim of treatment is to restore the alignment of the spine so that no marked deformity is apparent when the patient is dressed* This aim is achieved not only by correcting existing curves, but by ensuring that individual curves are "compensated" by others above and below, the eyes shoulders and pelvis must be level, so that the patient appears straight The deformity will tend to remain static and the dangerous complications previously mentioned are less likely to occur



Fig. 88

St Vincent skeleton splint used in a case of scoliosis This splint is rarely used nowadays

In established cases, carefully chosen clothes and shoes, skilful dress making and becoming hairstyles can do much to conceal the deformity

Postural scoliosis is treated by physiotherapy and vigilance Exercises are given to restore the muscle tone, poise and balance of the whole body Special exercises are given for the spinal muscles and must be faithfully performed over a long period *Breathing exercises* are of vital importance The general health receives attention

Treatment of other types of scoliosis (1) In many cases treatment may

proceed on the lines already described for postural scoliosis In addition to physiotherapeutic measures some form of support is occasionally ordered such as a Jones spinal brace or a casted block leather jacket similar to that shown in Fig 135

(2) Forceful correction followed by operative fusion of the spine



Fig 89

Turnbuckle jacket applied for correction of right dorsal left lumbar scoliosis

Fig 90

Side lying plaster bed

of sciatica Treatment is directed at correction of the primary deformity

Treatment Many factors must be considered before treatment is embarked upon including the age of the patient, the severity of the symptoms the degree of mobility of the spine and the amount of structural change

Broadly speaking *the aim of treatment is to restore the alignment of the spine so that no marked deformity is apparent when the patient is dressed* This aim is achieved not only by correcting existing curves, but by ensuring that individual curves are "compensated" by others above and below, the eyes, shoulders and pelvis must be level, so that the patient appears straight The deformity will tend to remain static and the dangerous complications previously mentioned are less likely to occur

In established cases, carefully chosen clothes and shoes, skilful dress making and becoming hairstyles can do much to conceal the deformity

Postural scoliosis is treated by physiotherapy and vigilance Exercises are given to restore the muscle tone, poise and balance of the whole body Special exercises are given for the spinal muscles, and must be faithfully performed over a long period *Breathing exercises* are of vital importance The general health receives attention

Treatment of other types of scoliosis (1) In many cases, treatment may

proceed on the lines already described for postural scoliosis In addition to physiotherapeutic measures some form of support is occasionally ordered such as a Jones spinal brace or a cased block leather jacket similar to that shown in Fig 135

(2) Forceful correction followed by operative fusion of the spine



Fig 88

St Vincent skeleton splint used in a case of scoliosis This splint is rarely used nowadays



Fig 89

Turnbuckle jacket applied for correction of right dorsal left lumbar scoliosis

Fig 90

Side lying plaster bed

of sciatica *Treatment* is directed at correction of the primary deformity

Treatment Many factors must be considered before treatment is embarked upon, including the age of the patient, the severity of the symptoms, the degree of mobility of the spine and the amount of structural change

Broadly speaking *the aim of treatment is to restore the alignment of the spine so that no marked deformity is apparent when the patient is dressed* This aim is achieved not only by correcting existing curves, but by ensuring that individual curves are "compensated" by others above and below, the eyes, shoulders and pelvis must be level, so that the patient appears straight The deformity will tend to remain static and the dangerous complications previously mentioned are less likely to occur

In established cases, carefully chosen clothes and shoes, skilful dress making and becoming hairstyles can do much to conceal the deformity

Postural scoliosis is treated by physiotherapy and vigilance Exercises are given to restore the muscle tone, poise and balance of the whole body Special exercises are given for the spinal muscles and must be faithfully performed over a long period *Breathing exercises are of vital importance* The general health receives attention

Treatment of other types of scoliosis (1) In many cases treatment may

proceed on the lines already described for postural scoliosis In addition to physiotherapeutic measures some form of support is occasionally ordered such as a Jones spinal brace or a casted block leather jacket similar to that shown in Fig 135

(2) **Forcible correction** followed by operative fusion of the spine



Fig 83

St Vincent skeleton splint used in a case of scoliosis This splint is rarely used nowadays

The Risser turnbuckle jacket is the method of correction in current use. The patient is immobilised in a spica jacket, which in most cases includes the head and sometimes the arm (Fig 89). The jacket is then split on the side of the concavity of the curve and a turnbuckle is incorporated in the two halves. As the two halves of the jacket are opened out by the turnbuckle gradual correction of the curve takes place. The nursing care is the same as for any other patient wearing a plaster jacket. When correction has been obtained, spinal fusion is performed through a window in the jacket. Spinal fusion is most often performed for paralytic scoliosis.

Other means of attempting forcible correction. The patient may be immobilised in a side lying bed as shown in Fig 90 or, in canvas slings arranged in a similar manner.

Traction by means of a head halter is sometimes ordered, (Fig 71) and a Milwaukee brace may be used in the later stages of treatment (Fig 91).

Other forms of operative treatment have been tried, such as stapling of the spine, removal of articular facets and wedge excision of the convexity of the major curve. Many operations for scoliosis are, however, still at the experimental stage and attempts to describe them are outside the scope of this book.



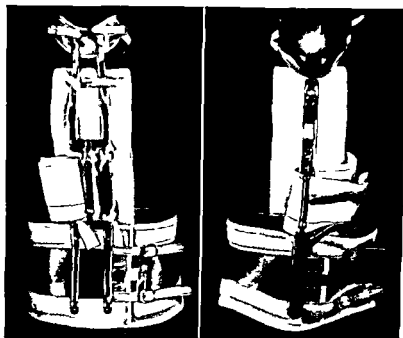

A

B

Fig 91

A Milwaukee brace This
 plant maintains extension of
 the spine from fixed points
 on the pelvis chin and occi-
 put and can be lengthened
 as the child grows by means
 of the key shown in the
 lateral view C



C

Treatment of the congenital type may be by osteotomy. The acquired type requires treatment according to the cause.

Coxa valga is present if the femoral neck shaft angle is increased. It occurs in conditions in which the patient has never walked.

Genu-valgum (knock knee). This deformity is present when the medial malleoli cannot be brought together except by the knees overlapping each other (Fig 92). The medial collateral ligament becomes stretched and the knees unstable. The degree of deformity is generally assessed by the amount of inter-malleolar separation when the knees are in contact with each other.

Causes include the following — (a) Bad posture and gait (b) Weak musculature (c) Flat foot which alters the line of weight bearing (d) Knock knee often accompanies weak valgoid feet in children (e) Obesity (f) Traumatic lesions, such as a sprain or fracture (g) Polio myelitis (h) Rickets and other bone dystrophies (i) Inflammatory lesions of the knee (j) Knock knee may be secondary to flexion adduction deformity of the hip especially in patients wearing a short single spica.



Fig 92
Bilateral genu valgum

(j) A large number of cases are idiopathic.

Treatment is determined by the cause and by the degree of deformity. Attention to the general health and nutrition may be required with avoidance of fatigue and over exertion. Mild cases require inside raising to the heels of the shoes and exercises. *The altered shoes are worn constantly. No other shoes are worn, weight bearing without shoes is not permitted.* The object of the inside raising is to relieve the strain on the medial collateral ligament and prevent overgrowth of the internal femoral condyle. Exercises are aimed at strengthening the musculature of the leg, particularly the quadriceps. Re-education in walking is essential.

CHAPTER VIII

DEFORMITIES OF THE LEGS AND FEET

Coxa vara	Coxa valga	Genu valgum	Causes	Treatment
Girdlestone's mermaid splint	Manipulation and plaster fixation			
Knock knee irons	Nursing care	Genu varum	Causes	Treatment
Genu recurvatum	Causes	Treatment	The arches of the foot	
The supports of the arches		Muscular supports		Causes of foot deformities
Pes planus		Types of flat foot		Acute foot strain
Clinical features		Treatment		Flat foot exercises
Other forms of physiotherapy		Altered shoes		Mobile or voluntary flat foot
Clinical features		Treatment		Mobile or voluntary flat foot in children
Treatment		Rigid or permanent flat foot		Clinical features
Treatment		Hallux valgus		Treatment
Hallux rigidus		Treatment		Hammer toe
Treatment		Pes valgus		Clinical features
Treatment		Operative treatment		Talipes equinus
Treatment		Contracture of the tendo Achilles		Correction in plaster
Permanent drop foot		Operative treatment		Pes cavus
Clinical features		Treatment		Operative treatment
Talipes calcaneus		Treatment		Talipes varus
Treatment		Metatarsalgia		Morton's metatarsalgia
Treatment		Treatment		

COXA VARA, GENU-VALGUM, GENU VARUM, GENU RECURVATUM

Coxa vara The normal adult femur presents an angle between the femoral neck and shaft of between 120 and 140°. In coxa vara this angle is decreased. There is depression of the femoral neck, normal opposition of joint surfaces is lost and the femoral head becomes ill fitting. The great trochanter is displaced upwards and there is limitation of abduction and internal rotation at the hip joint. Bilateral coxa vara produces a waddling gait, and a dip to the affected side is present in unilateral cases. There may be real shortening of the limb with external rotation deformity.

Coxa vara may be *congenital* or *acquired*.

Congenital or infantile coxa vara is due to constitutional or development diseases such as achondroplasia.

Acquired coxa vara may be due to the following conditions —

(a) Perthes' disease (b) Destructive arthritis (c) Congenital dislocation of the hip joint (d) Rickets (e) Fracture of the femoral neck (f) Separation of the upper femoral epiphysis (adolescent coxa vara)

ankle and inserting the prolongation into the tubed boot. Wind a layer of splint wool around the knee, take a firm cotton bandage and start to bandage from without in, taking three turns firmly round the knee joint. The next three turns pass round the knee and the lateral bar of the splint. Finally, slip the leather pad (which is to prevent hyperextension of the knee) into position at the back of the knee and finish by three further turns of bandage (Fig 94).

Nursing care The child's mother must be instructed in daily reapplication of the bandage. It must be tight enough to maintain correction, but not tight enough to produce pressure sores or interfere with the circulation or nerve supply to the limb. Unless otherwise ordered, the splints must be worn constantly. *It is essential that the patella points straight forwards at all times.* External rotation of the limb renders the splint ineffective. Difficulty in holding the splint in the tubing may be overcome by the application of an inside T strap. Inside raising to the boots may be ordered to increase correction. Exercises are given daily to preserve the musculature.



Fig 94
Knock knee irons

Operative treatment usually consists of an osteotomy, followed by fixation in a bed splint or a plaster spica. Gross deformity due to an inflammatory lesion may require arthrodesis of the knee.

Genu-varum (bow leg) is present when both knees and both medial malleoli cannot be brought together. It may be confined to the tibia only or it may affect the whole leg (Fig 95).

Causes include the following — (a) Bad posture and gait (b) Rickets (c) Diseases of bone such as osteomyelitis (d) Injuries

Girdlestone's mermaid splint may be ordered. Measurements are described in Chap V

Application This splint is worn only at night. It is placed between the child's legs, a firm pad of wool is placed between the inner side of the knee joint and the splint, and the straps are fastened (Fig 93A and B). The limbs are covered with a piece of splint wool and a firm bandage is applied around both legs and the splint between them. The bandage must extend to the groin and include the foot to the toes, it is essential that the legs

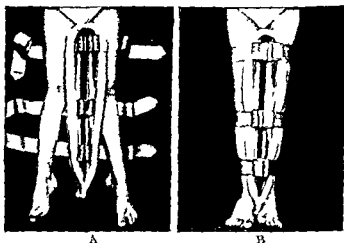

Fig 93

Girdlestone's mermaid splint employed in the correction of knock knee deformity. Note that external rotation of the limbs results in loss of the corrective force (angle)

and feet lie exactly parallel to each other and that the feet and patellae point straight forwards. External rotation of the limb results in loss of the corrective force. During the day, the patient wears altered shoes as already described.

Manipulation and plaster fixation Successive plasters are applied without anaesthesia gaining more correction each time. Alternatively wedged plasters may be used. This is followed by altered shoes, exercises and re education in walking.

Knock-knee irons are very occasionally ordered. Measurements are described in Chap V.

Application A boot is tubed to receive the iron (boots are to be preferred to shoes). The child lies on a couch and the iron is applied by fastening the straps around the thigh and

FOOT DEFORMITIES

(*Pes planus*, *hallux valgus*, *hallux rigidus*, *hammer toe*, *pes valgus*, *talipes equinus*, *pes cavus*, *talipes calcaneus*, *talipes varus*, *metatarsus varus*, *metatarsalgia*)

The foot is an elastic yet powerful structure, consisting of a number of small spongy bones arranged in a series of arches. In standing the foot receives and transmits the entire weight of the body, and in walking, provides a resilient spring for its forward propulsion.

The arches of the foot *The longitudinal arch* consists of an inner and outer portion which rest on a common pillar posteriorly, the tuberosity of *os calcis*. The inner portion is the higher, and extends from *os calcis* behind to the head of the first metatarsal in front, the remaining constituent bones being astragalus, scaphoid and the inner three metatarsals. The astragalus is the key stone of the arch. The outer portion is much lower and extends from *os calcis* to the outer two metatarsal heads, the cuboid intervening.

The transverse arch extends from the first to the fifth metatarsal head.

The supports of the arches The arches are maintained by the following structures — (1) *The shape of the constituent bones* which in general are wedge shaped so as to fit together like the stones used in masonry. (2) *The interosseous ligaments* which bind the individual bones together. (3) *The long ligaments of the foot*, the *spring ligament* supports the inner portion of the arch passing from *os calcis* to scaphoid, and thereby supporting astragalus. The *long and short plantar ligaments* support the outer portion passing from *os calcis* to cuboid and the fourth and fifth metatarsals. The *plantar fascia* acts as tie beam to the arch. The *transverse ligaments* of the metatarsal heads serve as supports to the transverse arch.

Muscular supports *The tibialis posterior* passes under the spring ligament to its attachment on all the bones of the foot except astragalus, and acts as a supporting sling. *Tibialis anterior* also helps to maintain the inner part of the arch. These muscles are balanced on the outer side by the *peroneus longus*, which

Treatment *Conservative treatment* consists of manipulation without anaesthesia and successive plasters, wedged plasters may be ordered. Physiotherapy and re education in walking is introduced when the plaster is discarded. *Operative treatment* consists of an osteotomy at the site of election and plaster fixation until union is sound.



Fig. 95

Bilateral genu varum

when the knee is inadequately supported

(c) Paralysis of the hamstrings as in poliomyelitis

(d) Inflammatory lesions such as tuberculosis

(e) Injuries to the knee joint

Treatment *Exercises* may be sufficient in mild cases. *Splintage* such as a caliper or knee cage may be ordered. In nursing inflammatory lesions and injuries special attention must be paid to *prevention* of this deformity.

Operative treatment consists of an osteotomy or an arthrodesis of the knee.

Genu-recurvatum (back knee) is present when the knee is hyperextended (Fig. 96)

Causes include the following —

(a) Bad posture and gait, especially in patients with long hamstrings

(b) Weak musculature, especially following long periods in recumbency



Fig. 96

Genu recurvatum of severe degree

FOOT DEFORMITIES

(*Pes planus*, *hallux valgus*, *hallux rigidus*, *hammer toe*, *pes valgus*, *talipes equinus*, *pes cavus*, *talipes calcaneus*, *talipes varus*, *metatarsus varus*, *metatarsalgia*)

The foot is an elastic yet powerful structure, consisting of a number of small spongy bones arranged in a series of arches. In standing the foot receives and transmits the entire weight of the body and in walking provides a resilient spring for its forward propulsion.

The arches of the foot *The longitudinal arch* consists of an inner and outer portion which rest on a common pillar posteriorly, the tuberosity of *os calcis*. The inner portion is the higher, and extends from *os calcis* behind to the head of the first metatarsal in front, the remaining constituent bones being astragalus scaphoid and the inner three metatarsals. The astragalus is the key stone of the arch. The outer portion is much lower, and extends from *os calcis* to the outer two metatarsal heads, the cuboid intervening.

The transverse arch extends from the first to the fifth metatarsal head.

The supports of the arches The arches are maintained by the following structures — (1) *The shape of the constituent bones* which in general are wedge shaped so as to fit together like the stones used in masonry. (2) *The interosseous ligaments* which bind the individual bones together. (3) *The long ligaments of the foot*, the *spring ligament* supports the inner portion of the arch, passing from *os calcis* to scaphoid, and thereby supporting astragalus. The *long and short plantar ligaments* support the outer portion, passing from *os calcis* to cuboid and the fourth and fifth metatarsals. The *plantar fascia* acts as tie beam to the arch. The *transverse ligaments* of the metatarsal heads serve as supports to the transverse arch.

Muscular supports *The tibialis posticus* passes under the spring ligament to its attachment on all the bones of the foot except astragalus and acts as a supporting sling. *Tibialis anticus* also helps to maintain the inner part of the arch. These muscles are balanced on the outer side by the *peroneus longus*, which

Treatment *Conservative treatment* consists of manipulation without anaesthesia, and successive plasters wedged plasters may be ordered. *Physiotherapy* and re education in walking is introduced when the plaster is discarded. *Operative treatment* consists of an osteotomy at the site of election, and plaster fixation until union is sound.



Fig 95
Bilateral genu varum

when the knee is inadequately supported

(c) Paralysis of the hamstrings as in poliomyelitis

(d) Inflammatory lesions such as tuberculosis

(e) Injuries to the knee joint

Treatment *Exercises* may be sufficient in mild cases. *Splintage* such as a caliper or knee cage may be ordered. In nursing inflammatory lesions and injuries special attention must be paid to *prevention* of this deformity.

Operative treatment consists of an osteotomy or an *arthrodesis* of the knee.

Genu recurvatum (back knee) is present when the knee is hyperextended (Fig 96)

Causes include the following —

(a) Bad posture and gait especially in patients with long hamstrings

(b) Weak musculature, especially following long periods in recumbency



Fig 96
Genu recurvatum of severe degree

FOOT DEFORMITIES

(*Pes planus*, *hallux valgus*, *hallux rigidus*, *hammer toe*, *pes valgus*, *talipes equinus*, *pes cavus*, *talipes calcaneus*, *talipes varus*, *metatarsus varus*, *metatarsalgia*)

The foot is an elastic yet powerful structure consisting of a number of small spongy bones arranged in a series of arches. In standing the foot receives and transmits the entire weight of the body and in walking provides a resilient spring for its forward propulsion.

The arches of the foot *The longitudinal arch* consists of an inner and outer portion which rest on a common pillar posteriorly, the tuberosity of *os calcis*. The inner portion is the higher and extends from *os calcis* behind to the head of the first metatarsal in front the remaining constituent bones being *astragalus*, *scaphoid* and the inner three metatarsals. The *astragalus* is the key stone of the arch. The outer portion is much lower, and extends from *os calcis* to the outer two metatarsal heads the cuboid intervening.

The transverse arch extends from the first to the fifth metatarsal head.

The supports of the arches The arches are maintained by the following structures —(1) *The shape of the constituent bones*, which in general are wedge shaped so as to fit together like the stones used in masonry. (2) *The interosseous ligaments* which bind the individual bones together. (3) *The long ligaments of the foot*, the *spring ligament* supports the inner portion of the arch passing from *os calcis* to *scaphoid*, and thereby supporting *astragalus*. The long and short plantar ligaments support the outer portion passing from *os calcis* to cuboid and the fourth and fifth metatarsals. The *plantar fascia* acts as tie beam to the arch. The *transverse ligaments* of the metatarsal heads serve as supports to the transverse arch.

Muscular supports *The tibialis posterior* passes under the spring ligament to its attachment on all the bones of the foot except *astragalus*, and acts as a supporting sling. *Tibialis anticus* also helps to maintain the inner part of the arch. These muscles are balanced on the outer side by the *peroneus longus*, which

passes across the sole of the foot to its attachment on the plantar surface of the first metatarsal. The long flexors of the toes and the intrinsic foot muscles also help to support the longitudinal arch. The transverse arch normally does not receive a great deal of weight and depends for its support upon the intrinsic foot muscles and the peroneus longus.

Foot deformities are therefore due to the following causes —

- (1) Alteration in the shape of the bones
- (2) Ligamentous changes,
- (3) Failure of the muscular supports,

In a great many cases, the primary cause of deformity lies in weakness or imbalance of the muscles. Ligaments then become stretched and weakened, and bony changes eventually occur.

PES PLANUS (Flat-foot)

Flat foot is a deformity in which the arch of the foot is flattened to a varying degree. In childhood and adolescence it is usually due in the first instance to failure of the muscular support of the foot. The ligaments then become stretched, the shape of the bones altered and the deformity becomes fixed. In later life there may be arthritic changes in the joints of the foot.

Predisposing causes (a) General muscular hypotonus either constitutional or due to disuse following illness or injury. (b) Too much standing or walking, as in the case of policemen and shop assistants. (c) Obesity. (d) Knock knee. (e) Ill fitting unsuitable shoes. (f) Bad posture in standing and walking. (g) Varicose veins.

Types of flat-foot There are three main types. (1) *Acute foot strain*. (2) *Voluntary or mobile flat foot*, (3) *Rigid or permanent flat foot*.

(1) **Acute foot strain** is generally seen in adolescents or young adults who have undertaken a job or recreation which taxes the foot musculature too heavily, as for example in the student nurse or week end hiker.

Clinical features The patient complains that the feet are hot and uncomfortable that they burn and sweat and that they swell towards the end of the day. Aching pain is felt on the front of the leg and under the base of the toes. The gait

becomes stiff and clumsy, and the pain may be so severe that the patient is confined to bed. Areas of local tenderness may be found for example under the spring ligament. There is no deformity.

Treatment *Rest in bed* is usually ordered, with attention to the general health. *Change of occupation* may be advised in extreme cases.

Flat foot exercises are practised intensively. These should be non weight bearing at first. The patient must thoroughly understand the necessity for their conscientious performance over a long period. Exercises should be simple and easily practised at home. Three examples are given below —

(a) The patient stands with the feet together and turns them over so that weight is borne on the outer borders. The toes are curled under. The position is held for a few moments and *slowly* relaxed.

(b) The weight is taken on the outer border of the foot as in Exercise (a) and the patient walks around the room whilst holding the position.

(c) Sitting with the knees bent and the feet together, the patient reforms the arch and draws the heel towards the toes in a "caterpillar" movement.

Other forms of physiotherapy *Faradic foot baths* may be ordered to stimulate the muscles. *Contrast baths* improve the circulation and help to reduce swelling. The patient sits in front of two bowls or buckets containing hot and cold water respectively. The feet are plunged into first one and then the other.

Altered shoes The inner side of the heel of the shoe is raised $\frac{1}{8}$ in., $\frac{1}{4}$ in. or $\frac{1}{2}$ in. according to the surgeon's orders. A Thomas heel may be ordered (Chap V). The shoe must be flat heeled, well built and well fitting with a straight inner border.

The patient receives the following instructions —

(a) Foot exercises must be carried out several times daily. The patient should be encouraged to voluntarily restore the arch during idle moments for example when waiting for a 'bus.
(b) Altered shoes only must be worn. Carpet slippers and gym shoes are not permitted. (c) The patient must never walk bare foot.

passes across the sole of the foot to its attachment on the plantar surface of the first metatarsal. The long flexors of the toes and the intrinsic foot muscles also help to support the longitudinal arch. The transverse arch normally does not receive a great deal of weight and depends for its support upon the intrinsic foot muscles and the peroneus longus.

Foot deformities are therefore due to the following causes —

- (1) Alteration in the shape of the bones
- (2) Ligamentous changes,
- (3) Failure of the muscular supports,

In a great many cases the primary cause of deformity lies in weakness or imbalance of the muscles. Ligaments then become stretched and weakened, and bony changes eventually occur.

PES PLANUS (Flat foot)

Flat foot is a deformity in which the arch of the foot is flattened to a varying degree. In childhood and adolescence it is usually due in the first instance to failure of the muscular support of the foot. The ligaments then become stretched, the shape of the bones altered and the deformity becomes fixed. In later life there may be arthritic changes in the joints of the foot.

Predisposing causes (a) General muscular hypotonus either constitutional or due to disuse following illness or injury. (b) Too much standing or walking as in the case of policemen and shop assistants. (c) Obesity. (d) Knock knee. (e) Ill fitting unsuitable shoes. (f) Bad posture in standing and walking. (g) Varicose veins.

Types of flat-foot There are three main types (1) *Acute foot strain* (2) *Voluntary or mobile flat foot*, (3) *Rigid or permanent flat foot*.

(1) **Acute foot strain** is generally seen in adolescents or young adults who have undertaken a job or recreation which taxes the foot musculature too heavily as for example in the student nurse or week end hiker.

Clinical features The patient complains that the feet are hot and uncomfortable that they burn and sweat and that they swell towards the end of the day. Aching pain is felt on the front of the leg and under the base of the toes. The gait

becomes stiff and clumsy and the pain may be so severe that the patient is confined to bed. Areas of local tenderness may be found for example, under the spring ligament. There is no deformity.

Treatment *Rest in bed* is usually ordered, with attention to the general health. *Change of occupation* may be advised in extreme cases.

Flat foot exercises are practised intensively. These should be non weight bearing at first. The patient must thoroughly understand the necessity for their conscientious performance over a long period. Exercises should be simple and easily practised at home, three examples are given below —

(1) The patient stands with the feet together and turns them over so that weight is borne on the outer borders. The toes are curled under. The position is held for a few moments and *slowly* relaxed.

(b) The weight is taken on the outer border of the foot as in Exercise (a), and the patient walks around the room whilst holding the position.

(c) Sitting, with the knees bent and the feet together, the patient reforms the arch and draws the heel towards the toes in a 'caterpillar' movement.

Other forms of physiotherapy *Paraffin foot baths* may be ordered to stimulate the muscles. *Contrast baths* improve the circulation and help to reduce swelling. The patient sits in front of two bowls or buckets containing hot and cold water respectively. The feet are plunged into first one and then the other.

Altered shoes The inner side of the heel of the shoe is raised $\frac{1}{4}$ in., $\frac{1}{2}$ in., or $\frac{3}{4}$ in., according to the surgeon's orders. A Thomas' heel may be ordered. (Chap V) The shoe must be flat heeled, well built and well fitting, with a straight inner border.

The patient receives the following instructions —

(a) Foot exercises must be carried out several times daily. The patient should be encouraged to voluntarily restore the arch during idle moments for example when waiting for a 'bus'.
(b) Altered shoes only must be worn. Carpet slippers and gym shoes are not permitted. (c) The patient must never walk bare foot.

NB Correct heel and toe walking and general postural training is essential in all cases

(2) **Mobile or voluntary flat-foot** In this deformity, the arch of the foot is flattened but it can be voluntarily restored by the patient and manually restored when the foot is at rest

Clinical features The deformity may be symptomless, or the patient may complain of similar symptoms to those experienced in acute foot strain, but in a much milder degree. This type of flat foot may follow untreated foot strain. On examination the arch of the foot is seen to be *nearing the ground*



Fig 97

Bilateral flat foot. Note the eversion of the heels (Vaylor)

eversion of the foot is seen not only from the front, but from behind (Fig 97), and painful callosities may form along the inner border of the heel

Treatment proceeds on the lines already described for foot strain. the following additions may be advised —

(1) *Plaster fixation* in the corrected position for four to six weeks

(2) *Arch supports* are seldom advised, as the patient becomes dependent upon them. They may however, be necessary if the patient is inoperative, and may consist of a piece of bevelled felt strapped under the inner side of the arch or a sponge rubber support such as can be bought at a chemist's shop. Occasionally a moulded leather support is made on a cast of the foot in the corrected position

Mobile or voluntary flat foot in children. This is frequently seen in conjunction with knock knee deformity, particularly in children with long narrow feet and poor musculature. It is often symptomless though the child's mother may

complain that the child tires easily and stumbles and falls a great deal

Treatment (a) Attention to the general health and nutrition, with avoidance of fatigue and over exertion, (b) Inside padding to the heels of the shoes, (c) foot exercises (d) a double iron is occasionally ordered. The patient and his mother will



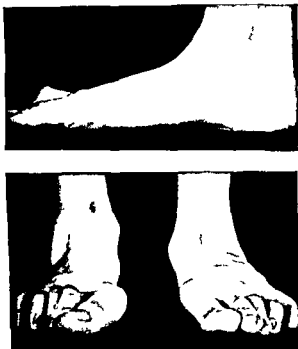

Fig. 98

Rigid flat foot. Note the eversion of the feet, and the co-existing hallux valgus and hammer toes

be instructed as already described, these instructions are so important that they will now be repeated —

(1) The exercises are performed several times a day. Boredom must be avoided. The child may carry out the exercises to music and is taught to pick up marbles or other objects with the toes.

(2) The altered shoes must be worn constantly. *no other shoes are worn*

(3) The child must never bear weight, even for a moment, unless wearing the altered shoes. The mother lifts the child in and out of bed and in and out of the bath so that the bare feet do not touch the floor.

Rigid or permanent flat-foot. This may be the end result of untreated voluntary flat foot. The arch is so flattened that it rests on the ground and cannot be either voluntarily or manually reproduced.

Clinical features Pain and disability is usually due to adhesions or to osteo arthritic changes in the joints of the foot. Eventually, the pain may disappear but the foot becomes completely stiff. The arch may be so flattened that the tubercle of scaphoid or the head of astragalus is prominent on the inner side of the foot. The feet may be so everted as to assume the 'quarter to three' position, and the gait is plodding awkward and devoid of spring. There is often co existing hallux valgus or hammer toe (Fig 98).

Treatment (1) Any of the measures already described may be advised. (2) Manipulation under anaesthesia followed by plaster fixation in the corrected position. (3) As a last resort stabilisation of the foot may be performed.

HALLUX VALGUS

This is a deformity of the great toe, in which it is abducted away from the midline of the body (Fig 98). It may pass under or over the second toe, which often develops a 'hammer' deformity. An exostosis develops over the first metatarsal and friction from the shoe eventually produces a bursa covered with horny skin. This is commonly known as a bunion and it may eventually break down and suppurate.

In the early stages hallux valgus may give rise to no trouble apart from its unsightliness and difficulty in wearing shoes but in later life osteo arthritic changes give rise to increasing pain, stiffness and difficulty in walking.

Treatment Conservative treatment is advised in early cases particularly if it is associated with flat foot. It consists of soft wide shoes with straight inner border, manual stretching and foot exercises.

Operative treatment may consist of the following —

(1) Simple trimming of the metatarsal head is undertaken if there are no osteo arthritic changes. A simple dressing and bandage is applied, foot exercises are commenced in a few days and weight bearing in seven to ten days.

(2) Arthroplasty, either by trimming of the first metatarsal head and excision of the proximal half of the first phalanx of the great toe (Kellar's operation) or, more rarely, by excision of the head of the first metatarsal. After care consists of a simple dressing and bandage; gentle exercises are commenced about the fifth day and weight bearing, in about three weeks. Pulp traction with plaster fixation is sometimes ordered and maintained for about ten days.

HALLUX RIGIDUS

This is a deformity in which the big toe becomes stiff. In extreme cases, dorsiflexion is completely lost and the toe assumes a flexed position, this condition is known as "hallux flexus". The patient is unable to rise on the toes and there is pain and difficulty in walking.

Treatment Conservative treatment in mild cases consists of a metatarsal bar to the outside of the shoe or, a metal plate worn inside the shoe. Foot exercises are also ordered.

Operative treatment usually consists of a Kellar's operation.

N.B. In both hallux valgus and hallux rigidus correct foot wear, foot exercises, and re-education in walking are an essential part of the after care.

HAMMER-TOE

This deformity consists of dorsiflexion of the proximal phalanx, plantar flexion of the second, and either flexion or extension of the distal phalanx (Fig. 98). The second toe is most commonly affected. The head of the first phalanx is subjected to pressure from the shoe and painful bursae and corns appear. It is commonly associated with other foot deformities, especially hallux valgus and pes cavus. It may be caused by squeezing the toes into ill fitting shoes. The corn over the first phalanx gives rise to more symptoms than the deformity itself, and there is difficulty in fitting shoes, with pain and difficulty in walking.

Treatment Conservative treatment consists of manual correction and foot exercises. Strapping may be used in mild cases to maintain correction, especially in children. In adults, small felt pads arranged to relieve pressure on the toe may alleviate the symptoms.

Operative treatment consists of an excision and arthrodesis, often by the "spike" or "wire" method, of the joints of the offending toe with correction of the deformity, followed by fixation in plaster for four six weeks. Alternatively, a 'filleting' operation may be performed, when the proximal phalanx of the offending toe is completely excised. This procedure requires only a simple dressing and bandage and weight bearing is allowed as soon as the sutures are removed.

PES VALGUS (Spasmodic flat foot)

This deformity is not as the name suggests, associated with spastic paralysis. The foot is everted due to spasm of the peroneal muscles. It is thought that this spasm is protective in nature and associated with derangements of the mid tarsal or subastragaloid joints.

Clinical features This condition is generally unilateral. The foot is very painful and walking is difficult. On examination the foot is strongly everted and the peronei can be seen to stand out as a tight band behind the external malleolus.

Treatment (1) Manipulation under anaesthesia followed by plaster fixation in the corrected position. The plaster is worn for six or eight weeks and may be followed by the application of an outside iron and inside T strap and in any case is followed by foot exercises.

(2) *Operative treatment* may be —(a) Tenotomy of the peronei, followed by plaster fixation. (b) Stabilisation of the foot is often the ultimate fate.

TALIPES EQUINUS (Drop-foot)

This deformity is said to be present when the foot cannot be dorsiflexed (Fig 99). It may be a postural deformity, and due to pressure of bedclothes or neglect of foot exercises, especially in very ill or debilitated patients or it may be caused by diseases of the central nervous system in which there is muscle imbalance notably in poliomyelitis and spastic paralysis. In the former, it is due to weakness of the dorsiflexors of the foot when the plantar flexors are functioning in a flail limb it may be due to the action of gravity. In spastic paralysis it is due to spasm of the calf muscles and contracture of the tendo Achilles.

Drop foot may be due to injury to the external popliteal nerve, which may be pressed upon by tight bandages, splints or plasters or the nerve may be damaged during injury to the knee joint. Other causes include injury or disease of the ankle joint.



Fig. 99

Equinus deformity of the foot following poliomyelitis

Treatment depends upon the cause. Postural and paralytic drop foot requires support in a club foot shoe or plaster shell, with the foot at a right angle. Physiotherapy is employed to re-educate weak muscles and to stretch contracted ones and to restore muscle balance.

Contracture of the tendo-Achilles may require fixation in successive plasters to overcome the deformity.

Method of application The patient lies on a table, an assistant grasps the knee, protecting it from strain and *maintaining it in right angled flexion*. The limb is covered with wool roll, the foot grasped in both hands and pushed into as much dorsiflexion as the patient can stand. The plaster is then applied in the usual way.

The following important points should be noted —

(1) The foot must be in neutral rotation, neither in varus nor in valgus.

(2) Correction must take place at the ankle joint, not at the mid tarsal joint.

(3) The knee remains flexed to the right angle. The plaster is applied below the knee first, when it has set firmly, slowly straighten the knee and incorporate it in the plaster. A few turns of wool roll at the junction of the upper and lower portions of the plaster will prevent pressure sores.

The plasters are changed at weekly intervals until full correction is obtained

If conservative measures fail, open or subcutaneous elongation of tendo Achilles may be performed

Permanent drop foot requires a double iron with posterior stops with plaster shell for night wear

Operative treatment may consist of tendon transplants or certain forms of stabilisation

PES CAVUS (Claw-foot)

Claw foot is a deformity in which there is exaggeration of the longitudinal arch of the foot, dropping of the metatarsal



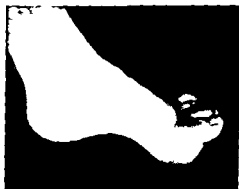

Fig 100
Claw foot (Farquharson)

heads and clawing of the toes (Fig 100) Idiopathic claw foot is the most common but it may be associated with diseases of the nervous system such as poliomyelitis or Friedreich's ataxia, when the intrinsic foot muscles are weakened. Claw foot sometimes follows disease or injury of the bones of the foot

Clinical features The patient tires easily and the gait is clumsy. Painful callosities form beneath the dropped metatarsal heads and corns appear on the interphalangeal joints of the clawed toes. On dorsiflexing the foot the tight plantar fascia can be seen and felt

Treatment Conservative treatment in mild cases consists of a metatarsal bar to the shoe, manual stretching and foot exercises

Operative treatment Numerous operations are employed often in combination

(1) Tenotomy of the plantar fascia and wrenching followed by plaster fixation for four months. Weight bearing in plaster is allowed in a few days. Foot exercises are commenced on removal of plaster and a metatarsal bar is sometimes ordered

(2) Correction of clawing of the toes by tenotomy of the extensor tendons, plaster fixation for six or eight weeks

(3) Arthrodesis of the interphalangeal joints of all the toes, with or without multiple tendon transplants. Plaster fixation is required for six or eight weeks

(4) In later life correction can be obtained only by bone resection for example, some form of stabilisation. In extreme cases, amputation of all the toes or of the foot itself may be advised



Fig. 101

Paralytic calcaneo-cavus deformity of the left foot

TALIPES CALCANEUS (Long-heel)

This is a deformity in which the tendo Achilles is lengthened, so that the heel is at a lower level than the forefoot. It is sometimes combined with a cavus deformity (Fig 101). Causes include poliomyelitis affecting the calf muscles, stretching of the tendo Achilles from any cause or injury to the tendo Achilles in childhood.

Treatment Conservative treatment consists of a heel elevator (a piece of cork or sorbo rubber is inserted inside the heel of the shoe) and exercises

Operative treatment may consist of transplantation of active muscles to the tendo Achilles, this is often combined with stabilisation of the foot

TALIPES VARUS

This is a deformity in which there is inversion of the foot. It is due to muscle imbalance, as in poliomyelitis, when the evertors are paralysed and the invertors functioning normally, in spastic paralysis it is due to spasm of the invertors. Other causes include disease or injury of the bones of the ankle or foot.

Treatment Conservative treatment may be —

- (a) Plaster fixation in the corrected position
- (b) Inside iron outside T strap
- (c) Physiotherapy to restore muscle balance

Operative treatment may consist of transplantation of tendons from the inner to the outer side of the foot, or, some form of stabilisation



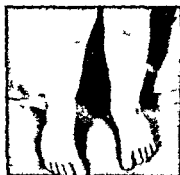

Fig 102
Metatarsus varus

METATARSUS VARUS

This is a deformity in which there is adduction of the forefoot at the mid tarsal joint (Fig 102)

Treatment consists of wearing the right shoe on the left foot and vice versa. The shoe may be raised on the outer side of the heel, when the shoes are worn on opposite feet this brings the raising to the inner side. Correction by moulding in

successive plasters is sometimes advised

METATARSALGIA

Metatarsalgia is the name given to a pain experienced under the metatarsal heads. In many cases it is due to weakness of the intrinsic foot muscles and may be combined with foot strain, painful callosities develop under the metatarsal heads and the

toes are sometimes clawed. In "Morton's metatarsalgia", there is inflammation, pain between the third and fourth toes and the condition is then due to a neuroma of the interdigital nerve.

Treatment consists of intensive foot exercises to strengthen the intrinsic muscles combined with some device to relieve the



Fig 103
Felt pad and strapping
applied for metatarsalgia
(Farquharson)

weight taken by the metatarsal heads. This may consist of a pad of white felt placed behind the metatarsal heads and retained by strapping as shown in Fig 103. Alternatively, an insole with metatarsal bar or button may be advised or a metatarsal bar attached to the shoe itself (Figs 66 and 67). Experiment may be necessary to determine the exact situation of the bar or button and rational foot wear is essential.

Morton's metatarsalgia requires removal of the neuroma between the third and fourth toes.

CHAPTER IX

TUBERCULOSIS OF BONES AND JOINTS

Mode of infection Changes in infected joints Diagnosis of tuberculosis General symptoms and signs Local symptoms and signs Aims of treatment General treatment Complications

TUBERCULOSIS of bones and joints is caused by the invasion of the body by Koch's bacillus, and occurs most frequently in childhood. It is influenced by economic and hereditary factors in that bad living conditions resulting in a low state of general health predispose the subject to tuberculosis and overcrowded dwellings encourage its spread. In many cases there is a family history of tuberculosis. At one time, our orthopaedic hospitals were filled with patients suffering from skeletal tuberculosis. This is no longer the case. The incidence of the disease has been greatly reduced by improvement in living conditions, in public health services, and by vaccination of persons who show a negative reaction to tuberculin skin tests with BCG (Bacille Calmette Guérin). In addition, treatment has been revolutionised by the discovery of streptomycin and other antibiotics (see Page 136). Nevertheless, cases such as are described in the following pages with all their terrible attendant complications are still seen in some countries and resistant cases are sometimes seen in our own hospitals. Moreover, the principles of nursing care about to be described are applicable to other orthopaedic conditions and should be known to every orthopaedic nurse.

The invading organism may be one of two types —

(1) *Human* type which is acquired by inhalation from persons suffering from tuberculosis of the lung

(2) *Bovine* type which is ingested in milk from infected cows. The infection spreads via the lymph vessels and blood stream. Lymph glands become infected, and may send showers of organisms into the lymph and blood streams from time to time. In joints, the local lesion frequently commences in the synovial membrane especially near its reflection from bone. In many cases there is a history of injury producing a haematoma which is the ideal breeding ground for invading organisms. In

children, if the resistance is high and treatment efficient and prolonged the lesion may remain synovial only.

The local reaction of tissue to the presence of tuberculous bacilli is known as a *tubercle* or *tuberculous follicle*. This is seen microscopically to consist of lymphocytes surrounding clumps of bacilli and a typical feature is the presence of a giant cell. Toxins are liberated by the bacilli which destroy the protective cells in this process which is called caseation, the damaged cells soften and liquefy, and as the disease progresses various tuberculous follicles fuse together in a cheesy mass, which may become obvious as a "cold abscess". Further changes depend on the virulence of the infection and the degree of resistance of the individual. If the progress of the disease is arrested fibrous tissue is laid down which eventually walls off the disease and healing takes place, calcification in abscess walls often marking its site permanently.

Changes which occur in affected joints The synovial membrane becomes thickened and the synovial fluid increased in amount. The cartilage becomes dull, disintegrated and eroded, and may become separated from the bone. The bone at and around the lesion becomes decalcified, due to the increased blood supply, and appears less dense than normal bone on X ray examination. As the disease progresses there is erosion and destruction of bone with the formation of cavities and some times, sequestra (fragments of dead bone). The soft tissues undergo degenerative changes. Ligaments and tendons become swollen stretched and lax muscles atrophy, and cold abscesses may appear as fluctuant swellings.

The diagnosis of tuberculosis is made from the following points —

- | | |
|--|------------------------------------|
| (1) History | (2) Clinical signs |
| (3) X ray signs | (4) Skin tests, e.g., Mantoux test |
| (5) The presence of tuberculous bacilli in pus if obtainable | |

(6) The presence of tuberculous glands in the abdomen of a guinea pig killed six weeks after it has been injected with suspected pus. This is the most sensitive test, but suspected early cases are diagnosed and treated on clinical grounds alone even in the absence of X ray and other signs.

(7) In some cases biopsy of synovial membrane or of neighbouring lymph glands may help to establish the diagnosis.

CHAPTER IX

TUBERCULOSIS OF BONES AND JOINTS

Mode of infection Changes in infected joints Diagnosis of tuberculosis General symptoms and signs Local symptoms and signs Aims of treatment General treatment Complications

TUBERCULOSIS of bones and joints is caused by the invasion of the body by Koch's bacillus, and occurs most frequently in childhood. It is influenced by economic and hereditary factors, in that bad living conditions resulting in a low state of general health predispose the subject to tuberculosis, and overcrowded dwellings encourage its spread. In many cases there is a family history of tuberculosis. At one time, our orthopaedic hospitals were filled with patients suffering from skeletal tuberculosis. This is no longer the case. The incidence of the disease has been greatly reduced by improvement in living conditions, in public health services, and by vaccination of persons who show a negative reaction to tuberculin skin tests with BCG (Bacille Calmette Guérin). In addition, treatment has been revolutionised by the discovery of streptomycin and other antibiotics (see Page 136). Nevertheless, cases such as are described in the following pages with all their terrible attendant complications are still seen in some countries, and resistant cases are sometimes seen in our own hospitals. *More over the principles of nursing care about to be described are applicable to other orthopaedic conditions, and should be known to every orthopaedic nurse.*

The invading organism may be one of two types —

(1) *Human type* which is acquired by inhalation from persons suffering from tuberculosis of the lung

(2) *Bovine type* which is ingested in milk from infected cows. The infection spreads via the lymph vessels and blood stream. Lymph glands become infected, and may send showers of organisms into the lymph and blood streams from time to time. In joints the local lesion frequently commences in the synovial membrane, especially near its reflection from bone. In many cases, there is a history of injury, producing a haematoma which is the ideal breeding ground for invading organisms. In

children if the resistance is high and treatment efficient and prolonged the lesion may remain synovial only

The local reaction of tissue to the presence of tuberculous bacilli is known as a *tubercule* or *tuberculous follicle*. This is seen microscopically to consist of lymphocytes surrounding clumps of bacilli and a typical feature is the presence of a giant cell. Toxins are liberated by the bacilli which destroy the protective cells, in this process which is called *caseation*, the damaged cells soften and liquefy, and as the disease progresses, various tuberculous follicles fuse together in a cheesy mass, which may become obvious as a "cold abscess". Further changes depend on the virulence of the infection and the degree of resistance of the individual. If the progress of the disease is arrested, fibrous tissue is laid down which eventually walls off the disease and healing takes place calcification in abscess walls often marking its site permanently.

Changes which occur in affected joints The synovial membrane becomes thickened and the synovial fluid increased in amount. The cartilage becomes dull, disintegrated and eroded, and may become separated from the bone. The bone at and around the lesion becomes decalcified, due to the increased blood supply, and appears less dense than normal bone on X ray examination. As the disease progresses there is erosion and destruction of bone, with the formation of cavities, and some times sequestra (fragments of dead bone). The soft tissues undergo degenerative changes. Ligaments and tendons become swollen stretched and lax, muscles atrophy, and cold abscesses may appear as fluctuant swellings.

The diagnosis of tuberculosis is made from the following points —

- (1) History
- (2) Clinical signs
- (3) X ray signs
- (4) Skin tests e.g., Mantoux test
- (5) The presence of tuberculous bacilli in pus, if obtainable
- (6) The presence of tuberculous glands in the abdomen of a guinea pig killed six weeks after it has been injected with suspected pus. This is the most sensitive test, but suspected early cases are diagnosed and treated on clinical grounds alone even in the absence of X ray and other signs
- (7) In some cases biopsy of synovial membrane or of neighbouring lymph glands may help to establish the diagnosis

General symptoms and signs of tuberculosis of joints

The patient is pale and listless, and does not enjoy his work or play. He is tired on slight exertion and there may be marked loss of appetite and loss of weight. There may be rise of temperature in the evenings, with night sweats and disturbed sleep. Later the blood sedimentation rate may be raised.

Local symptoms and signs There may be aching pain sometimes referred to neighbouring parts, swelling, local heat and local tenderness on palpation. There may be protective muscle spasm around the part, and later, muscle wasting from disuse. Movements of an affected joint are limited in all directions and deformity may be present.

Aims of treatment (1) *To save life* (2) *To induce healing of the diseased part in the best possible functional position*. These aims are achieved by (1) *general treatment*, including the provision of conditions under which the patient's resistance can overcome the disease, and (2) *local treatment*, which consists of rest of the affected part. Most cases of joint tuberculosis require prolonged treatment in hospital, sometimes for many months.

General treatment The importance of efficient general treatment cannot be too heavily stressed and it is particularly important for the nurse to remember that the lesion in bone is only a local manifestation of a generalised tuberculous infection. It is useless to splint a patient's limb because he has a tuberculous joint if the state of his general health is ignored or if he remains in the surroundings which predisposed him to the disease. The general treatment outlined here applies to all cases of tuberculosis of bone, no matter how trivial the local lesion may seem. A tuberculous wrist may seem a minor condition to the uninitiated but it is none the less a local manifestation of a deadly generalised infection.

(1) **Fresh air** This is absolutely essential. The patient should be nursed out of doors as much as possible. He should sleep in a ward which can be completely opened down one side, and should be exposed to all changes of weather except actual rain, snow or direct sunlight. Exposure to changes of wind and weather improves the appetite, stimulates metabolism, increases the patient's powers of resistance and promotes a sense of well-being. *The early morning air is especially beneficial.*

(2) **Sunshine in moderation** Sun baths, properly supervised and regulated are excellent, but a word of warning is necessary. Exposure to *direct* sunlight causes loss of body fluid and may result in dangerous dehydration. It produces not a sense of well being, but lassitude, headache and painful sunburn, and may actually exacerbate a tuberculous lesion. The patient whose lesion is active, or who is still febrile, should never be exposed to the sun, except in the early morning or evening *never* at mid day. This is especially important in the case of children whose skins are delicate who quickly become dehydrated and who will bask uncomplainingly if left to do so by a careless nurse.

(3) **Liberal diet** Food must be adequate, well cooked, varied and pleasantly served. Fruit and vegetables are important, and a high protein diet is usually ordered. The nurse must not allow a patient rendered helpless by his splintage to struggle ineffectually with his food. She must report any patient refusing food and must exercise charm and tact in feeding children and old people.

(4) **Fluids** All tuberculous patients require extra fluids in order to maintain adequate urinary output and thereby diminish the risk of renal stones. The nurse will explain to the adult patient the necessity for taking more fluid than he wants, and gently insist on it in the case of a child.

(5) **Cleanliness** The nurse must realise the importance of this in her patient, herself, and her surroundings. The tubercle bacillus like all other organisms thrives in dust and dirt. Hair, teeth and nails must be clean, and nurses should encourage patients to take an interest in their appearance.

(6) **Warmth** These patients develop a high resistance to cold but extra bed clothes and personal clothing may be required out of doors and hot water bottles are necessary in winter.

(7) **Treatment of co existing disease** Tuberculous patients usually have a chest X ray on admission. Septic foci such as may be present in the teeth or tonsils, or indeed any condition which may retard the patient's recovery, are investigated and treated. The observant nurse will report anything she considers abnormal to the ward sister.

(8) **A happy atmosphere, freedom from anxiety, and**

occupation for the hands and mind (see Chap II and Appendix) These are obviously of paramount importance to the patient who may spend many months in hospital

(9) **Chemotherapy** The discovery of streptomycin and other antibiotics has largely revolutionized the treatment of tuberculous lesions. These drugs have proved particularly successful in early cases and in those in which soft tissues only are chiefly involved for example, in synovial tuberculosis of the hip or the knee and in cases of pulmonary or meningitic infection. Chemotherapy is used *in conjunction with the measures already described* and as a result the period of hospital treatment required by patients suffering from bone and joint tuberculosis is shorter than in the past. Operative treatment can be undertaken earlier than formerly and with greater safety.

Streptomycin is manufactured from a soil fungus and has a lethal effect on the tubercle bacilli, which however soon become immune to its action if it is used alone. It is given by intramuscular injection for a period of about three months, the average adult dose being 0.5 grammes twice daily—this course of treatment may be repeated after a short remission. It is most important that the injections are given carefully, especially in the case of children. It is usual to vary the site of injection from time to time to prevent local skin irritation, and scrupulous aseptic technique must be observed. The nurse must protect her own skin from contamination by the drug lest she develop an allergic skin condition.

Local injections of streptomycin may be given into joint cavities, into abscess cavities or occasionally into the cerebrospinal fluid in tuberculous meningitis (page 140).

Para amino salicylic acid (P.A.S.) is given in conjunction with streptomycin because it prevents the tubercle bacilli from becoming resistant to streptomycin and so prolongs its effectiveness. It is given orally in fluid, tablet or cachet form and the average adult dose is from 15 to 20 grammes daily in two or four doses.

Isonicotinic acid hydrazide (isoniazid) (INH) is also given orally in fluid form and is thought to have a lethal effect on the tubercle bacilli. The average adult dose is 50 milligrammes twice or four times daily.

These drugs may be given over a long period in various

combinations and sequences, especially in patients who show intolerance to one or the other. Streptomycin may be given with P.A.S. or I.N.H. or the last two may be given simultaneously.

Complications which may result from the use of these drugs —

Streptomycin sometimes causes toxæmia which damages the eighth cranial nerve, giving rise to symptoms such as headache, giddiness, faintness, ringing noises in the ears, or even total and permanent deafness. The nurse must be on the alert for such symptoms and must report them at once, it may be necessary to cease administration of the drug, at least for a short period. In some patients, intolerance to streptomycin is shown by skin eruptions, these are treated by local application of a soothing lotion such as Calamine and by giving anti histamine drugs such as Benadryl. P.A.S. if given in liquid form has a repellent taste, sometimes it acts as a gastro intestinal irritant and there is abdominal pain, nausea and vomiting. If these symptoms persist and become serious administration of the drug must be stopped.

Complications of tuberculosis of joints

The following complications may occur in any case of tuberculosis. Special complications for each region will be enumerated later.

(1) **Deformity of the affected part** This may be due to protective muscle spasm, destruction of bone or ankylosis of joints, and can be seen on examination.

(2) **Abscess formation** When the tubercle bacillus invades the body it is immediately assailed by the special cells in the blood stream whose function it is to combat infection (i.e. the lymphocytes). The battle which ensues causes the formation of pus containing dead and dying bacteria and dead or dying blood and tissue cells. If the invading organism is of such a virulent nature as to set up a severe systemic reaction (as for example in acute osteomyelitis) pus is formed in large quantities and quickly comes to the surface as an abscess. In most cases of tuberculosis, however, the battle is slow and sustained and the formation of pus may give rise to little or no systemic reaction. Such a collection of pus is spoken of as a "cold abscess". It may remain adjacent to the affected bone, or

taking always the line of least resistance through the surrounding tissues, track to the skin and appear as a fluctuant swelling. Abscess formation is often quite symptomless, or it may be indicated by pain, rise of temperature, loss of appetite, disturbed sleep, and finally by the appearance of a fluctuant swelling which may be at a very great distance from the site of the disease. The pus is evacuated by repeated aspiration through healthy skin under strictly aseptic conditions. This is to prevent the abscess breaking down and the formation of sinuses. Incision and drainage of an abscess may be carried out in certain selected cases.

(3) **Sinus formation** In many cases the skin over an abscess becomes so thin, reddened and devitalized that it yields and breaks down in spite of repeated aspirations, and a passage between the skin and the deeper tissues appears. A sinus must be dressed with meticulous care and aseptic precautions always observed, no matter how small and innocuous a wound it may appear. *Dressings should be changed as infrequently as possible.* One carelessly applied dressing will be sufficient to introduce other micro-organisms into the wound, so that the patient has two infections to combat instead of one. This may result in a severe general illness and the condition may become chronic with the attendant evils of long continued sepsis.

Penicillin may be ordered in cases where an abscess has become infected with penicillin sensitive organisms.

(4) **Amyloid disease** In cases of long standing, and particularly in those where there are multiple sinuses and long continued sepsis waxy deposits are laid down in the vital organs (for example, the liver, kidneys, spleen and intestines). This results in a gradual replacement of vital cells by lardaceous material with consequent slowing down of metabolic processes and a gradual decline in the patient's general condition. Discharging sinuses result in loss of albumin and plasma protein resulting in oedema. There may be periodic vomiting, diarrhoea alternating with constipation and albuminuria. There is progressive loss of weight, the skin becomes yellow and dry and the features hagard and drawn. The patient may live for months in an emaciated, exhausted state until death supervenes. Mercifully since the advent of the antibiotic drugs (page 136) the miserable lingering death which was formerly the fate of

the patient suffering from this condition is now a rare occurrence. In addition to the high protein diet and other general measures already described, intravenous infusion of concentrated plasma may be given in suspected cases, as a last resort and in suitable cases (e.g. the ankle) amputation of the affected limb may be advised.

(5) **Tuberculosis of other parts** (other than the primary lymphatic infection). This is a common complication, as the bacilli are carried all over the body by the blood and lymph stream. The part attacked may be another joint, the lung, the kidney, or the mastoid cells. Such lesions may be manifested by pain in another joint, by rise of temperature, by cough, by urinary symptoms or by digestive upsets, according to the part attacked. Any indication of a tuberculous lesion elsewhere must be promptly reported and dealt with.

(6) **Deformity of other parts**. These are most commonly due to bad nursing and will be enumerated later.

(7) **Renal complications**. When bone is decalcified and destroyed by disease, the liberated calcium salts are eliminated by the kidneys. Prolonged fixation in the lying position prevents adequate drainage of the kidneys, and this, combined with insufficient fluid intake, results in the retention of salts within the renal pelvis. This may lead to the formation of stones, which predispose the urinary tract to infection. The urine must be tested at regular intervals as changes in its composition (e.g. the presence of albumin) may indicate urinary complications. If this is suspected, a fluid intake and output chart must be kept and it will be necessary to obtain a sterile specimen of urine for bacteriological examination. Elevating the head and foot of the bed alternately for short periods assists in drainage of the kidneys, or, frequent change of position in those cases in which it is not injurious.

Renal complications may be (1) Renal stones (2) Renal colic (3) Renal infection.

(1) *Renal stones* may be symptomless, or, there may be haematuria on turning.

Treatment (a) Frequent change of position (e.g. turning) within the limits of correct orthopaedic treatment. (b) Copious fluids. (c) Surgical intervention.

taking always the line of least resistance through the surrounding tissues, track to the skin and appear as a fluctuant swelling. Abscess formation is often quite symptomless or it may be indicated by pain, rise of temperature, loss of appetite, disturbed sleep, and finally by the appearance of a fluctuant swelling, which may be at a very great distance from the site of the disease. The pus is evacuated by repeated aspiration through healthy skin under strictly aseptic conditions. This is to prevent the abscess breaking down and the formation of sinuses. Incision and drainage of an abscess may be carried out in certain selected cases.

(3) **Sinus formation** In many cases the skin over an abscess becomes so thin, reddened and devitalized that it yields and breaks down in spite of repeated aspirations, and a passage between the skin and the deeper tissues appears. A sinus must be dressed with meticulous care and aseptic precautions always observed, no matter how small and innocuous a wound it may appear. *Dressings should be changed as infrequently as possible.* One carelessly applied dressing will be sufficient to introduce other micro organisms into the wound, so that the patient has two infections to combat instead of one. This may result in a severe general illness and the condition may become chronic with the attendant evils of long continued sepsis.

Penicillin may be ordered in cases where an abscess has become infected with penicillin sensitive organisms.

(4) **Amyloid disease** In cases of long standing, and particularly in those where there are multiple sinuses and long continued sepsis, waxy deposits are laid down in the vital organs (for example, the liver, kidneys, spleen and intestines). This results in a gradual replacement of vital cells by lardaceous material, with consequent slowing down of metabolic processes and a gradual decline in the patient's general condition. Discharging sinuses result in loss of albumin and plasma protein, resulting in oedema. There may be periodic vomiting, diarrhoea alternating with constipation and albuminuria. There is progressive loss of weight, the skin becomes yellow and dry, and the features haggard and drawn. The patient may live for months in an emaciated, exhausted state until death supervenes. Mercifully, since the advent of the antibiotic drugs (page 136), the miserable lingering death which was formerly the fate of

CHAPTER X

TUBERCULOSIS OF THE SPINE (POTT'S DISEASE)

Symptoms and signs. Treatment. Splintage for different regions of the spine. Immobilisation on a Thomas' straight frame. Immediate nursing care. Daily nursing care. Daily care of splintage. Turning. Protection of a kyphos. Maintenance of correct position on a frame. Prevention and correction of deformity. Summary of sequelae associated with prolonged immobilisation. Management during X-ray examination. Nursing care of a patient in a plaster bed. Special nursing points for tuberculosis of particular regions of the spine. Pott's paraplegia. Splintage. Application of club foot shoe. Daily nursing care. Later treatment for tuberculosis of the spine. Conservative treatment, including splintage for different regions. Application of a Jones spinal support. Daily nursing care. Treatment of pressure sores. Application of black leather or celluloid jacket. Daily nursing care. Operative treatment. Preparation for a spinal operation. Post-operative nursing care.

THE spine is more often attacked by tuberculosis than any single joint. The vertebral bodies in the dorso-lumbar region are most frequently affected, because it is in this region that most weight is borne and most movement takes place. The vertebral body becomes eroded, and collapse occurs due to muscle spasm and weight bearing on diseased bone. This is always marked in the dorsal region, as owing to the normal backward convexity of the spine in this area, most weight is thrown on the front of the bodies, predisposing them to collapse. In cervical and lumbar curves, collapse is never so marked, as the spine is convex forward in these areas and weight is borne chiefly on the articular processes and the back of the bodies respectively.

Symptoms and signs of tuberculous disease in particular regions of the spine

The general symptoms and signs are set out in the previous chapter.

(1) **Cervical region.** The patient will walk carefully, with short steps, and if the condition is advanced he may support his head in his hands. There is limitation of neck movement in all directions. Pain will be present, sometimes referred to the top of the head. There will be loss of the normal forward cervical

(2) *Renal colic* The passage of a stone down the ureter may produce renal colic, with vomiting, pain in the loin or abdomen or referred to the groin, the testicles or the labia. Albumen and blood is found in the urine.

Treatment (a) Morphine and Atropine, or Pethidine is ordered for the relief of pain, with attention to the general comfort. (b) Surgical intervention.

(3) *Renal infection* This may be either (a) pyelitis, an inflammatory condition of the renal pelvis, or, (b) pyonephritis in which the kidney substance is involved. The infection may be blood borne or it may ascend from the bladder, and is commonly associated with renal stasis. It is indicated by the following *general symptoms*—malaise, pyrexia, headache and vomiting. The *local symptoms* are—Pain in the loin, frequency of micturition, and burning pain on micturition which is referred to the urethra. The urine contains pus and organisms.

Treatment Medical treatment, which includes the administration of drugs, fluids, and dietary measures as ordered by the physician.

(8) *Pott's paraplegia* This is a complication of tuberculosis of the spine and will be described under that heading.

(9) *Tuberculous meningitis* This may be characterised in the prodromal stage by loss of appetite, apathy, and general loss of interest in life. There is then severe headache, restlessness, neck rigidity, and intolerance to light, with pyrexia, vomiting and sometimes, delirium. The patient finally relapses into unconsciousness, and death supervenes. *Streptomycin* is usually ordered and in cases diagnosed early, holds out hope of recovery.

(10) *General miliary tuberculosis* The patient's body becomes the seat of multiple virulent tuberculous lesions manifested by any or all of the signs and symptoms previously enumerated and death supervenes.

patient will not stoop. Pain radiates down the legs and there may be flexion of the hips due to spasm of the psoas muscle. Kyphos is not often marked but there is obliteration of the normal lumbar lordosis. There may be abscess formation in the loin, or the abscess may track down the sheath of the psoas muscle and appear in the groin or in front of the thigh. A psoas abscess is the most common complication of tuberculous disease of this area.

X-ray examination is carried out in all cases. It may reveal diminution of the joint space between two adjacent vertebrae, or, evidence of bony destruction.

Fig. 10a

Plaster bed used in a case of tuberculosis of the spine with large angular kyphos in the lower dorsal region

- Treatment** (1) *General treatment* as already described
(2) *Local treatment*, i.e. rest of the affected part

Splintage is applied according to the part affected and each case is considered individually. All splintage described here is subject to variations according to the surgeon's wishes, the age, build, and general condition of the patient, and his particular lesion. Children require more stringent immobilisation than adults because of their greater activity. Immobilisation is carried out by means of a *Thomas' straight frame* or a *plaster bed*.

Advantages of a frame over a plaster bed It is comfortable if well fitting, easy to lift without disturbing fixation, it allows the maximum of sun and air to reach the body, and facilitates examination of the patient. It can be kept in stock and used for other patients.

Advantages of a plaster bed This is cheap and comfortable

curve, and swelling denoting an abscess may be palpated in the suboccipital region or a retropharyngeal abscess may be present. If the condition is far advanced, there may be signs of cord pressure, varying from exaggerated reflexes to actual spastic or flaccid paralysis. The arms will be affected first, and the legs follow.

Dorsal region The spine is held stiffly, the gait is erect and careful and the patient dislikes sitting. Spasm of the erector spinae muscle may be visible. Collapse of the affected vertebral bodies will cause the spinous processes to protrude.

Fig. 104

Kyphos due to collapse of vertebral bodies in tuberculous disease of the lower dorsal spine

causing a bony projection called a kyphos or gibbus (Fig. 104). This is frequently the first thing to be noticed. The kyphos may be tender on palpation and hot to the touch. Pain may be referred around the chest wall (girdle pains) or may be described as aching in character. There may be fullness or swelling in the loins or along the ribs indicating an abscess though as a rule tuberculous abscesses in this region remain peri spinal and do not escape to the skin. It is because of this that paraplegia is most common in dorsal lesions. In early cases, cord pressure may be indicated by ataxic gait and exaggerated tendon reflexes and later paralysis of the legs may occur. In the most advanced cases sensory changes may be present below the lesion.

Lumbar region There is rigidity, a careful gait and the

patient will not stoop. Pain radiates down the legs and there may be flexion of the hips due to spasm of the psoas muscle. Kyphos is not often marked, but there is obliteration of the normal lumbar lordosis. There may be abscess formation in the loin, or the abscess may track down the sheath of the psoas muscle and appear in the groin or in front of the thigh. A psoas abscess is the most common complication of tuberculous disease of this area.

A ray examination is carried out in all cases. It may reveal diminution of the joint space between two adjacent vertebrae, or evidence of bony destruction.

Fig. 105

Plaster bed used in a case of tuberculosis of the spine with large angular kyphos in the lower dorsal region

Treatment (1) *General treatment* as already described
(2) *Local treatment*, i.e. rest of the affected part

Splintage is applied according to the part affected and each case is considered individually. All splintage described here is subject to variations according to the surgeon's wishes, the age, build, and general condition of the patient, and his particular lesion. Children require more stringent immobilisation than adults because of their greater activity. Immobilisation is carried out by means of a *Thomas' straight frame* or a *plaster bed*.

Advantages of a frame over a plaster bed It is comfortable if well fitting, easy to lift without disturbing fixation, it allows the maximum of sun and air to reach the body, and facilitates examination of the patient. It can be kept in stock and used for other patients.

Advantages of a plaster bed This is cheap and comfortable

and is made to fit the individual patient, and is therefore indicated if there is gross deformity (e.g. marked kyphos) or if the patient is excessively thin, fat, old or frail. It is more cumbersome than a frame as it is mounted on a wooden support (Fig 105), but it is probably more fool proof and nursing is somewhat easier.

Splintage for different regions of the spine (1) *Cervical region (first to seventh cervical vertebrae)*

(a) A straight frame with saddle, sunken headpiece, collar and brow band. (b) A plaster bed with sunken headpiece, collar and brow band.

(2) *Upper dorsal region (above the sixth dorsal vertebra)*

(a) A straight frame with sunken headpiece and collar. (b) A plaster bed with sunken headpiece and collar.

NB In all lesions of the cervical or high dorsal region, a tilting mirror must be fixed to the bed (Fig 125).

Mid dorsal region (between the sixth and ninth dorsal vertebrae) (a) A straight frame with a sunken headpiece, no pillow allowed. (b) A plaster bed with a sunken headpiece, no pillow allowed.

Lower dorsal region (between the ninth and twelfth dorsal vertebrae) (a) A straight frame with straight headpiece, one pillow allowed. (b) A plaster bed with one pillow. Groin straps or a pelvic band should be applied if the patient is young and lively.

(3) *Lumbar and sacral region* (a) A straight frame with or without headpiece, in conjunction with a pelvic band or two groin straps. A pillow is allowed. (b) A plaster bed with pelvic band or groin straps incorporated. *In a child a straight or sunken headpiece is always required* regardless of the site of the lesion in order to prevent him from slipping up the frame.

An anterior plaster shell in which the patient is turned is made in all cases. The method of measuring for a frame and of making a plaster bed and a turning case is described elsewhere (Chaps IV and V).

To immobilise a patient on a Thomas' straight frame

(1) **Preparation of the patient** Explain to the patient what is about to be done, and reassure him. Nervous individuals may require sedation for a few days prior to fixation. The

patient must be immaculately clean, and if a sunken headpiece is ordered the hair should be cut short. The bowels should be regulated and an enema is given before immobilisation. This helps to prevent frame sickness by putting the bowel at rest. Never place a patient on a frame or plaster bed in the evening unless absolutely essential.

(2) Preparation of the frame Remove the saddle and guards. Bind all metal surfaces with strips of old linen to protect the bedclothes. Pad the ankle crutches with splint wool covered with a gauze bandage. Tie a calico bandage in a clove hitch to the centre of the upper cross bar and thread it through the shoulder guards. If a headpiece is used, cover the screws with a little wool and strapping to prevent them from becoming loose. Place the saddle in position on the frame, but do not tie it on. Prepare a tray containing cotton bandages for the legs, splint wool and felt for padding and a Lucas wrench for adjusting the nipple and pelvic bars.

Procedure Undress the patient, keeping him covered with a blanket and see that he is lying straight. Four or five assistants are necessary, depending on the size of the patient. In a cervical lesion, one nurse must support the head throughout. Nurse 1 will place the frame under the patient, while Nurses 2, 3 and 4 lift. Nurse 1 takes up her position at the side of the bed, holding the frame with saddle in position opposite to the patient. Nurse 2 stands at the top of the bed and instructs the patient to clasp his hands behind the back of his neck. She then grasps him under the scapulae and the patient's flexed elbows are pressed against her forearms. Nurse 3 stands at the side of the bed facing the patient and grasps the pelvis firmly. Nurse 4 stands at the foot of the bed supporting the legs just below the knees (Fig 106). At the command, given by Nurse 1, "one two three lift" the patient is quietly and smoothly raised all in one piece. Nurse 1 slips the frame into position and the patient is lowered on to it.

Nurse 1 now proceeds to satisfy herself on the following points —

- (1) The patient is in correct position on the saddle i.e. the tip of the coccyx approximates to the fork of saddle
- (2) The buttocks lie equally in the fork of saddle
- (3) The saddle supports the shoulders as far as the seventh



Fig 106

First stage in immobilisation showing correct method of lifting the patient on to the frame

Fig 107

Second stage in immobilisation. The patient is lifted to each side of the bed while the bars are kinked to fit the body and the saddle is tied to the frame

cervical vertebrae and extends to the level of the head of the tibia. If it extends below this level it will press on the calf muscles and cause them to waste.

(4) The patient and saddle are in correct position on the frame so that the ischial tuberosity fits into the gluteal bend of the frame.

(5) The head fits snugly into the headpiece.

(6) The neck is supported.

(7) The ankles are comfortably supported by the crutches.

Next the frame is lifted to first one and then the other side of the bed and the nipple and pelvic bars are knied with a



Fig. 105

Third stage in immobilization. Wool packing is placed beneath the knee so that it is flexed 5°. The knee bandages have not yet been applied. Note that the knock knee bars lie parallel to the long axis of the lower limb. (See also Fig. 111.)

Lucas wrench so that they embrace the body closely and the saddle ties are securely fastened at the same time (Fig. 107). It is essential that the pelvic bars are closely moulded so as to prevent lateral movement of the spine. The nipple bars should be just sufficiently tight to allow full respiration. Cross the shoulder ties, and fasten by threading them through the openings on the nipple bars and tie them in a bow. They should be firm but must not press into the patient's neck. Cover the patient with a blanket except for the legs. Fold a piece of felt into a square and place behind the head of the tibia. Supplement this with folded splint wool then graduate splint wool packing down the entire length of the leg below the knee, so that the thigh is supported by the saddle in the neutral position and the knee is comfortably flexed (Fig. 108).

Adjust the knock bars with a wrench, if necessary. It is essential that they fit closely in the long axis of the leg to

prevent knock knee Place a block under the cross bar to raise the frame, and proceed to bandage the legs Be sure that the patella is in mid line Cover the limb with wool and start to bandage from without in take the end of the bandage round the knock knee bar, then continue round the limb In adults, the bandage should cover the knee only, but in children it is necessary to bandage the entire length of the limb In very lively children, it is better to start bandaging by taking a few turns round the knee and saddle only, continuing round the knock knee bar Bandaging should be firm, even and tight enough to hold the leg comfortably, but not tight enough to press on the quadriceps muscle and cause it to waste Secure the end of the bandage neatly with a safety pin Next, see that no day light is visible between the back of the neck and the headpiece If this is so, make a 'sausage' by stuffing a piece of tubular stockinette with splint wool Thread a gauze bandage through the 'sausage', slip it beneath the neck and tie it behind the headpiece If a sunken headpiece is used, it will be necessary to support the frame on three wooden blocks placed under the shoulders the hips and the cross bar The headpiece and the heels will then be clear of the bed The block under the hips is to prevent sagging of the frame and saddle at this point In cases where a sunken headpiece is not used the frame is placed directly on to the bed Replace the patient's clothing and make the bed, first placing a cradle in position to keep the weight of the bedclothes off the feet See that the heels do not press into the bed A pillow under each arm adds to the patient's comfort Leave the patient warm and comfortable

Clothing Ordinary night wear is unsuitable, as putting it on involves undesirable movement of the spine Nightgowns, shirts and jerseys must either be large enough to be worn over the frame or split down the back and fastened with tapes or buttons

Immediate nursing care

Children take very kindly to frame fixation and as a rule suffer no ill effects Adults on the other hand, find it a great ordeal The lying position puts the abdominal muscles on the stretch and gives rise to nausea and vomiting This is known as frame sickness, a dangerous condition which has been known

to result in death. Every effort must be made to prevent its occurrence by correct preparation of the patient and by ensuring warmth, quiet, adequate sleep, a light diet and evacuation of the bowels during the early stages of fixation. Should vomiting commence, it is reported to the surgeon at once, and sips of water and glucose only should be given. The knee bandages are removed and the knees are flexed on pillows to relieve the abdominal stretch. If vomiting persists saline is given either rectally or intravenously and severe cases may require continuous gastric suction. When the condition has subsided flexion of the knees is gradually reduced until the patient can tolerate the desired position.

Retention of urine The nurse must observe and report whether or not the patient succeeds in passing urine naturally. The administration of copious fluids, warmth and privacy will as a rule suffice to enable the patient to pass urine. Diuretics may be ordered or, parasympathetic stimulants of the rectal choline group. As a last resort, catheterisation must be carried out.

Constipation commonly follows frame fixation, due to the cessation of activity and to the new position. This should be prevented by the administration of copious fluids and fresh fruit and vegetables. Liquid Paraffin may be given and should an evacuation of the bowels not occur in forty eight hours a simple enema is less distressing to the patient than drastic purgatives. The nurse must encourage the patient in regular habits by giving bedpans at the same time each day.

Pain This is most often felt in the small of the back, and is due to the "settling" of the lumbar spine on to the saddle. It may also be felt down the front of the thigh if there is contracture of the hip flexors. It is usually of short duration and warmth, sedatives and attention to the general comfort will alleviate it. The nurse must never place pillows, pieces of wool or other material between the patient's back and the saddle.

If the patient's condition is such that he is unable to feed or wash himself, these offices must be performed for him at the discretion of the sister in charge. Once the patient has settled down and become reconciled to frame fixation he usually prefers to do these things for himself, but the nurse must satisfy herself at all times that the necessary materials for meals or for the toilet are within the patient's reach.

Daily nursing care

The general nursing care as previously set out must be faithfully carried out in all cases. The nurse must learn truly to observe her patient and to report if he shows any signs of deterioration in his general condition.

Daily toilet Prepare a tray with necessary washing materials and take it to the patient's bed. If the patient is able to wash himself allow him to do so under supervision. No patient with a lesion of the cervical spine or of the dorsal region above the sixth dorsal vertebra should be allowed to wash himself, other than the face and hands. In the case of children, all exposed surfaces should be washed at least once each day and in adults at least three times weekly. If a collar is worn remove it for washing the neck but do not lift the head out of the headpiece.

The nipple and pelvic bars may be loosened for washing the chest and abdomen. Using a flannel and towel kept specially for the purpose wash the external genitalia without exposing the patient unnecessarily. If groin straps are worn, pay special attention to the areas beneath them. Unless the fixation is so stringent as absolutely to preclude it adolescent boys and men should be given the opportunity of washing themselves under cover of the bedclothes the nurse handing flannel and towel in turn. The anal region however cannot be reached by the patient and should be washed each time a bedpan is used. As much of the saddle as can be reached should be rubbed with a fairly dry well soaped flannel at the same time. It is vital that particular attention is paid to cleanliness of the external genitalia in female patients. Neglect may result in either urethral infection (usually bacillus coli) which may later cause cystitis, or an offensive vaginal discharge. If anything of this nature is noticed it should be reported at once.

NB Treatment of the skin of the back, except when the patient is turned, is both unnecessary and harmful. It involves undesirable movement. In the writer's experience, pressure sores on the back never occur except in the following circumstances —

(a) When there is an *unprotected* kyphos protection is discussed later and a plaster bed must be used in cases of gross deformity.

(b) When the frame is so ill fitting as to allow the patient to slip about on the saddle, producing sores from friction

(c) When the saddle is old, cracked, dirty, and misshapen. Do not attempt to economise in saddles. It is better to order a new one from time to time than to allow the patient to develop sores. Only those saddles which are perfectly smooth and shapely should be kept in stock for use in emergencies

(d) When urine and faeces are allowed to track up the saddle. This may produce a sore on the buttock, or even on the scrotum. If it occurs it is a grave reflection on the nurse, as it indicates that bedpans are carelessly given, and that the toilet after their use is neglected. It is essential that the patient is cleaned, washed and dried after each bedpan and urinals should be used for females as well as males. (Fig. 110)

Daily care of splintage When the toilet is complete, the nurse must satisfy herself that the patient is comfortable and in correct position on the frame. Place the fingers on the tip of the coccyx and see that it exactly approximates to the fork of the saddle. If it is above the saddle, this will become contaminated with faeces, if below, the buttocks are unsupported and become swollen and indurated. See that the buttocks lie equally on the saddle. Inspect the nipple bars. These should be tight but not tight enough to impede respiration and they should not press into the patient's body. See that they do not impede the patient's view, or prevent him balancing objects (e.g. a book or writing pad) on his chest. If this is so, they are either too long or incorrectly moulded. Examine the chest, abdomen and thighs for swelling. See that the anterior superior iliac spines are level and that the hips are held in extension. Inspect the pelvic bars, see that they fit snugly without causing pressure. The bars will require re-kinking and adjusting from time to time and must be kept well fitting. If groin straps are worn, see that they fit firmly and comfortably without pressure. Next inspect the knee bandages. In an adult patient it may not be necessary to adjust these every day, but in children daily re-application is usually needed. Place a block under the cross bar and remove the bandages, rolling them up tidily. Do not allow them to trail on the floor. Inspect the limbs for signs of pressure, swelling or deformity. Make sure there is full movement of the feet, but do not encourage dorsiflexion beyond the

Daily nursing care

The general nursing care as previously set out must be faithfully carried out in all cases. The nurse must learn truly to observe her patient and to report if he shows any signs of deterioration in his general condition.

Daily toilet Prepare a tray with necessary washing materials and take it to the patient's bed. If the patient is able to wash himself allow him to do so under supervision. No patient with a lesion of the cervical spine or of the dorsal region above the sixth dorsal vertebra should be allowed to wash himself other than the face and hands. In the case of children all exposed surfaces should be washed at least once each day, and in adults at least three times weekly. If a collar is worn remove it for washing the neck, but do not lift the head out of the headpiece.

The nipple and pelvic bars may be loosened for washing the chest and abdomen. Using a flannel and towel kept specially for the purpose wash the external genitalia without exposing the patient unnecessarily. If groin straps are worn, pay special attention to the areas beneath them. Unless the fixation is so stringent as absolutely to preclude it, adolescent boys and men should be given the opportunity of washing themselves under cover of the bedclothes, the nurse handing flannel and towel in turn. The anal region, however, cannot be reached by the patient and should be washed each time a bedpan is used. As much of the saddle as can be reached should be rubbed with a fairly dry well soaped flannel at the same time. It is vital that particular attention is paid to cleanliness of the external genitalia in female patients. Neglect may result in either urethral infection (usually *bacillus coli*) which may later cause cystitis, or an offensive vaginal discharge. If anything of this nature is noticed it should be reported at once.

NB Treatment of the skin of the back, except when the patient is turned, is both unnecessary and harmful. It involves undesirable movement. In the writer's experience pressure sores on the back never occur, except in the following circumstances —

(a) When there is an *unprotected* kyphos, protection is discussed later and a plaster bed must be used in cases of gross deformity.

section leaving a space under the frame in which the bedpan is placed (Fig 109) Remove the section, but do not put it on the floor place the bedpan in position, cover the patient and leave him Adult patients usually advise the nurse as to the exact position of the bedpan When the bedpan has been used, clean the patient thoroughly with toilet paper tow, or wool wrapped round the fingers *In females, this must always be done in a downward direction* so that faeces are not introduced into the vagina or urethra Remove the bedpan, wash the patient's anal region and leave him clean, dry and comfortable No patient must be left indefinitely on a bedpan, as this leaves the hips

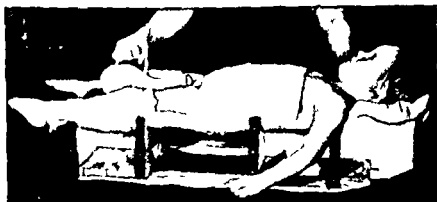

Fig 110

It is essential that a urinal is used by patients of both sexes to prevent contamination of splintage This illustration shows a urinal being given to a patient on a plaster bed which is even more readily soiled than a frame and saddle This little girl became expert at holding a urinal herself

unsupported and the frame will gradually yield to the patient's weight and a flexion contracture of the hips will follow Children are not as a rule nursed on a section mattress To give a bedpan raise the frame by the nipple bars and slip the bedpan into position Raise the head and shoulders on a block Clean and wash in the same way

Importance of the use of a urinal in female patients It is advisable to teach and encourage all female patients on frames to use a urinal of some kind Experiment will determine the type of urinal most suited to the individual patient Long necked pickle jars or jam jars can be used for patients who find the ordinary type of urinal unmanageable Most patients even quite small girls, can be taught to hold the urinal for themselves

right angle as this produces calcaneus deformity of the feet and hyperextension of the knees, due to constant stretching of the calf muscles. Foot exercises will be given by a physiotherapist. It is vital that sufficient padding is placed under the knee to prevent hyperextension, especially in children, whose muscles and ligaments are lax. *The knee must be comfortably supported in slight flexion at all times.* Padding should be under the head of the tibia, as it is this bone which becomes displaced back



Fig 109

Showing section of mattress removed for placing a bedpan under a patient on a frame

wards. Padding under the lower end of the femur will not prevent hyperextension and it may lead to flexion contracture of the hip. Always bandage the knees over splint wool. Make sure the patella is in midline and bandage as previously described. Place the cradle in position, make the bed and leave the patient comfortable with his locker and belongings within reach.

To give a bedpan to a patient on a frame Aluminium pie dishes or enamel trays are to be preferred to the ordinary type of bedpan. Screen the bed (unless a bedpan round is being done when the ward will be closed) and carry the covered bedpan to the patient's bed. A urinal is also given. Adult patients on frames are usually nursed on mattresses which have a removable

patient should be turned, it is left to the discretion of the ward sister who is conversant with the individual needs of each of her patients, but the general rule should be "not more often than necessary" and no patient should be turned just because "it's Thursday". Regular and frequent turning is, however, essential in cases where urinary complications are suspected or established, as the change of position assists drainage of the kidneys. Some patients find it exhilarating to be turned in others it induces headache and vomiting.



Fig. 112

Plaster of paris turning case with struts to support the head in tuberculosis of the cervical or upper dorsal spine (Used for the patient depicted in Fig 123)

The method of making a plaster turning case is described in Chap IV

Indications for turning a patient (1) In an adult, rise of temperature or complaint of pain in the back which may indicate the beginning of a pressure sore or, in a child disturbed sleep or fretfulness. Though it is not desirable to turn a patient in the evening because of the systemic upset which may be caused, no complaint of pain or pressure must be ignored. If left overnight a deep sore may result. (2) A broken nipple or pelvic bar, this must be mended at once while the patient lies in his turning case, or a suitable temporary frame must be found. (3) Renal complications. (4) Wet and dirty frames or saddles in very young or incontinent patients. (5) For treatment of

but if splintage precludes this the nurse will find that she is amply repaid for her time and trouble in holding the urinal by the increased comfort and cleanliness of the patient, and of her frame and bedding (Fig 110)

To lift a patient on a straight frame A child can easily be lifted by one nurse, grasping the nipple bars in one hand and the cross bar in the other (Fig 111) A heavier patient requires two nurses one lifting by the nipple bars and the other grasping the lock knee bars

Fig 111

The method of lifting a patient on a straight frame This illustration also shows the knee bandages applied.

Hair washing If the lesion is above the ninth dorsal vertebra, the hair must not be washed except when the patient is turned. It should be cut short at the back if a sunken head piece is used, as in any case it will be worn off from constant contact with the headpiece. Enough should be left in front to satisfy the patient's vanity. In lesions below this level or in any case where a headpiece is not indicated, the patient can safely be brought to the end of the bed and the hair washed by the accepted method.

Turning All cases of tuberculosis of the spine are 'turned' from time to time to allow of the following procedures —(1) Inspection and treatment of the back (2) For hair washing and attention to the general cleanliness.

It is not possible to lay down the law as to how often a

patient should be turned, it is left to the discretion of the ward sister who is conversant with the individual needs of each of her patients but the general rule should be "not more often than necessary" and no patient should be turned just because "it's Thursday". Regular and frequent turning is, however, essential in cases where urinary complications are suspected or established, as the change of position assists drainage of the kidneys. Some patients find it exhilarating to be turned in others it induces headache and vomiting.



Fig 112

Plaster of paris turning case with struts to support the head in tuberculosis of the cervical or upper dorsal spine (Used for the patient depicted in Fig 123)

The method of making a plaster turning case is described in Chap IV

Indications for turning a patient (1) In an adult, rise of temperature or complaint of pain in the back, which may indicate the beginning of a pressure sore, or, in a child, disturbed sleep or fretfulness. Though it is not desirable to turn a patient in the evening because of the systemic upset which may be caused, no complaint of pain or pressure must be ignored. If left overnight, a deep sore may result. (2) A broken nipple or pelvic bar. This must be mended at once while the patient lies in his turning case or a suitable temporary frame must be found. (3) Renal complications. (4) Wet and dirty frames or saddles in very young or incontinent patients. (5) For treatment of

the skin of the back and for leg exercises to regain flexion of the knees preparatory to a spinal graft. In very rare cases, for exercises for the spinal muscles. These are ordered only if the lesion is completely quiescent and are given by a physiotherapist.

Procedure Screen the bed. Collect on a tray the necessary articles, washing bowl, toilet materials, clean wool and bandages, material for re-binding the frame, a Lucas wrench, a wooden block and three turning straps (one long and two short). Place the turning case in readiness. Strip the bed, and the patient, leaving him covered with a blanket. Lift him



Fig. 113

First stage in turning. The patient is lifted to the end of the bed, and the turning case is strapped on as shown.

to the end of the bed so that the feet will hang over and not be pressed into the bed. Place the straps ready in position *before* undoing bars or bandages so that the patient is disturbed as little as possible. Place a block under the cross-bar and remove the knee bandages. Untie the shoulder ties and bend the nipple bars out over the block. Bend the pelvic bars back in the same way. The bars will break unless a block is used. Next, cover the trunk and legs with splint wool. If the lesion is in the cervical or high dorsal region a brow band will be incorporated in the turning case so that the head is supported. (Fig. 112) Place the turning case in position on the patient's body, and while an assistant presses it down fasten the straps firmly and buckle at the side. The short ones are fastened just below the knees. (Fig. 113) Four nurses at least are needed to turn an

adult patient and more may be necessary. Two nurses stand on each side of the bed. Nurse 1, standing on the patient's left, slips the right arm under the frame and grasps the opposite nipple bar as low down as possible, grasping the other nipple bar with her left hand. Her opposite number, Nurse 2 faces her, and grasps the nipple bars as close to Nurse 1 as possible. Nurse 3, standing on the patient's left, slips her right arm under the frame and grasps the opposite knock knee bar, while Nurse 4 faces Nurse 3 and grasps the left knock knee bar with her right



Fig 114

Second stage in turning showing the method of lifting the patient

hand and the right one with her left (Fig 114). At the command given by Nurse 1 "one two three up over and down" the patient is raised, turned in the air and brought smoothly down on to the bed (Fig 115). It will be seen that the position of the nurses' arms is then reversed. Quickly undo the straps and remove the frame, a pillow under the head and neck adds to the patient's comfort and he should be reassured from time to time. Turnings must not be carried out in a jerky manner. The patient must not be tossed high into the air and all movements must be smooth and orderly, so as to disturb fixation as little as possible. Mechanical turning devices such as the Cullen crane are used in some hospitals, but such

devices are not always available and every orthopaedic nurse should be able to turn her patient without recourse to mechanical aids

Inspect the back, and note the following points —(1) The presence of a pressure sore or local redness indicating that one is impending (2) The general condition of the skin (3) The shape of the spine and any change in the kyphos, if present (4) Examine the back for swelling which may indicate an abscess Next wash the whole area of the back with hot water and soap It is also a good opportunity to wash the



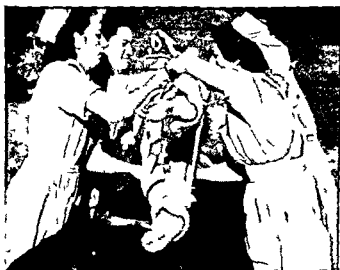

Fig 115

Third stage in turning The patient is being quickly and smoothly raised and turned in the air

buttocks the back of the legs and the hair Then with a good lather of soap treat all areas subjected to pressure, i.e. the kyphos the angles of the scapulae the posterior superior iliac spines and the sacrum Rub in the lather until it disappears and the skin is flushed and rosy (Fig 116) If sores are present, they are treated with sterile dressings and the surrounding areas rubbed to improve the circulation At all costs further pressure must be avoided and this is done by either (a) padding off the area with felt, (b) grooving the saddle to the shape of the bony prominence, or (c) substituting a plaster bed for the frame It is quite useless to cover areas subjected to pressure with bits of wool or felt This will only increase the pressure

To protect a kyphos (1) Cut strips of felt of suitable length and bevel the edges. Place them on either side above and below the bony prominence so that the kyphos protrudes through the square thus formed. If the kyphos can still be felt when the hand is pressed over it the felt is not of sufficient thickness and more must be added. *The edges of the felt strips must be bevelled* or further pressure will result. Felt is never placed directly on to the skin. Lint or old soft linen is used



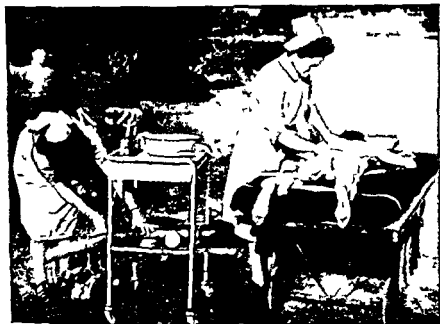

FIG. 116

The patient lies in her turning case whilst the back is treated and the saddle and frame cleaned. Note that when possible treatment is carried out in the open air.

for protection. (2) Cut out pieces of felt in the shape of laurel leaves, bevelling the edges. Lay these over the kyphos and cut a cross in the centre of the "leaves" in such a manner as to allow the kyphos to rest in a hollow. The same test is used to determine the thickness. (3) *To groove a saddle* Place a little oily white ointment (e.g. zinc ointment) on the highest point of the kyphos. Lay the saddle on the back in the correct position and press down gently. When it is removed, an impression is left on it by the ointment, indicating where the groove should be. Mark out the groove and send it to the splintmaker with

devices are not always available and every orthopaedic nurse should be able to turn her patient without recourse to mechanical aids

Inspect the back, and note the following points —(1) The presence of a pressure sore, or local redness indicating that one is impending (2) The general condition of the skin (3) The shape of the spine and any change in the kyphos if present (4) Examine the back for swelling which may indicate an abscess Next, wash the whole area of the back with hot water and soap It is also a good opportunity to wash the



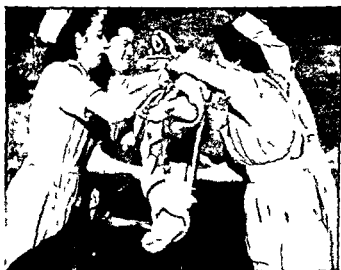

Fig 115

Third stage in turning The patient is being quickly and smoothly raised and turned in the air

buttocks the back of the legs and the hair Then, with a good lather of soap treat all areas subjected to pressure i.e. the kyphos the angles of the scapulae the posterior superior iliac spines and the sacrum Rub in the lather until it disappears and the skin is flushed and rosy (Fig 116) If sores are present, they are treated with sterile dressings and the surrounding areas rubbed to improve the circulation At all costs further pressure must be avoided and this is done by either (a) padding off the area with felt (b) grooving the saddle to the shape of the bony prominence or (c) substituting a plaster bed for the frame It is quite useless to cover areas subjected to pressure with bits of wool or felt This will only increase the pressure

To protect a kyphos (1) Cut strips of felt of suitable length, and bevel the edges. Place them on either side above and below the bony prominence so that the kyphos protrudes through the square thus formed. If the kyphos can still be felt when the hand is pressed over it the felt is not of sufficient thickness and more must be added. *The edges of the felt strips must be bevelled* or further pressure will result. Felt is never placed directly on to the skin. Linen or old soft linen is used



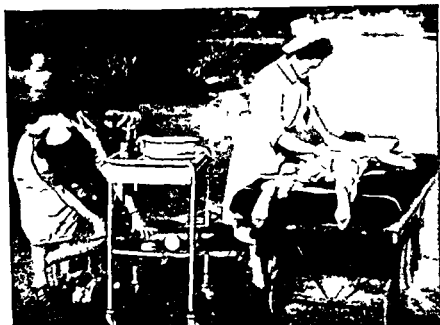

Fig. 116

The patient lies in her turning cage whilst the back is treated and the saddle and frame cleaned. Note that when possible treatment is carried out in the open air.

for protection. (2) Cut out pieces of felt in the shape of laurel leaves beveling the edges. Lay these over the kyphos and cut a cross in the centre of the "leaves" in such a manner as to allow the kyphos to rest in a hollow. The same test is used to determine the thickness. (3) To groove a saddle. Place a little oily white ointment (e.g. zinc ointment) on the highest point of the kyphos. Lay the saddle on the back in the correct position, and press down gently. When it is removed, an impression is left on it by the ointment indicating where the groove should be. Mark out the groove and send it to the splintmaker, with

instructions as to width and depth. The part thus marked is hollowed out and lined with chamois leather. The kyphos fits snugly into the groove and pressure is relieved (Fig 117).

When the patient's back has been treated, cover him with a blanket and inspect the frame. Remove the saddle, clean thoroughly with saddle soap, scraping off all dead skin and

debris. Put it in the fresh air for a time. It is always advisable to keep two saddles for a child or an incontinent patient. Renew the binding of the frame, inspect and renew the guards if necessary. Thread a clean bandage through the shoulder guards. Collect helpers remove the blankets and place the first saddle, then the frame, in correct position on the patient's back. Fasten the straps and turn the patient back in the same way. Remove the turning case. Tie the saddle by lifting the patient to the side of the bed—be sure he is in correct position. Replace the packing under the knees, then the bars and shoulder ties. Replace the clothing bandage the legs and leave the patient comfortable.

Fig 117

Grooved saddle to protect a kyphos

time may have some gravel or even larger calculi in the renal pelvis. On turning this is disturbed and may start to pass down the ureter, with resultant haematuria and sometimes renal colic. This usually clears up and is rarely sufficient in amount to require treatment. (2) *Vomiting or haematemesis*. Vomiting is due to the change to an unaccustomed position, and if violent may be accompanied by haematemesis. This also rapidly settles down. (3) *Acute dilatation of the*

Occasional sequelae associated with turning (1) *Haematuria*. The patient who has been lying on his back for any length of

stomach This is due to the change of position and constitutes a medical emergency

Maintenance of correct position It is of the greatest importance that the patient is in correct position on the frame from the first moment. Many patients will tend to slip downwards (i.e. the tip of the coccyx will be below the fork of the saddle) during the first few days. This is due to the 'settling' of the lumbar spine on the saddle and to stretching and relaxation of the abdominal muscles and hip flexors. It may be necessary to adjust the pelvic bars daily for a short time. If a patient is left day after day in an incorrect position, the saddle will gradually accommodate itself to the body and become so deformed and misshapen that no matter how often the patient is adjusted, he will slip back into the grooves and will never be either comfortable or in correct position. The only remedy for this is a new saddle and renewed vigilance on the part of the nurse. If a patient perpetually "slips down his frame", it is probably due to some activity on his part (e.g. raising himself on his hands to view the passers by) and the application of groin straps will usually correct it. It may also be due to faulty and uneven mattresses, fracture boards, beds or flooring, or to careless lifting or insufficient immobilisation. If the tip of the coccyx is found to be above the fork of the saddle, it may be due to any of the faults aforementioned, or to a too large block under the cross bar. When the patient is found to be in a wrong position, he must be adjusted forthwith.

Procedure Four helpers are necessary for an adult. Strip the bed, remove the clothing, remove bandages and bend the bars out as for a turning. The nurses take up their positions as for placing a patient on a frame (Fig 106) and at a command, lift him up or down the frame as the case may be. When the correct position is obtained the bandages, bars etc. are replaced and the patient left comfortable.

Prevention and correction of deformity

The nurse must be acquainted with the common deformities associated with prolonged frame fixation, and her aim must be to prevent their occurrence by strict observation, *daily* attention to splintage, and close co-operation with the physiotherapist.

instructions as to width and depth. The part thus marked is hollowed out and lined with chamois leather. The kyphos fits snugly into the groove and pressure is relieved (Fig 117)

When the patient's back has been treated, cover him with a blanket and inspect the frame. Remove the saddle, clean thoroughly with saddle soap, scraping off all dead skin and

debris. Put it in the fresh air for a time. It is always advisable to keep two saddles for a child or an incontinent patient. Renew the binding of the frame, inspect and renew the guards if necessary. Thread a clean bandage through the shoulder guards. Collect helpers remove the blankets, and place the first saddle, then the frame in correct position on the patient's back. Fasten the straps and turn the patient back in the same way. Remove the turning case. Tie the saddle by lifting the patient to the side of the bed—be sure he is in correct position. Replace the packing under the knees, then the bars and shoulder ties. Replace the clothing, bandage the legs and leave the patient comfortable.

Occasional sequelae associated with turning (1) *Haematuria*. The patient who has been lying on his back for any length of



Fig 117
Grooved saddle to protect a
kyphos

time may have some gravel or even larger calculi in the renal pelvis. On turning this is disturbed and may start to press down the ureter with resultant haematuria, and sometimes renal colic. This usually clears up and is rarely sufficient in amount to require treatment. (2) *Vomiting or haematemesis*. Vomiting is due to the change to an unaccustomed position and if violent may be accompanied by haematemesis. This also rapidly settles down. (3) *Acute dilatation of the*

between the kyphos and the saddle, gradually increasing them in thickness so that continuous pressure is exerted on the kyphos. The edges of the pads must be bevelled and a careful watch must be kept for signs of pressure on the kyphos.

(2) *Hyperextension of the frame* The patient is turned, and the frame is marked opposite to the highest point of the kyphos. It is then sent to the splint maker and hyperextended to the degree ordered. The patient is turned back in the usual way and the frame is supported on blocks. As a rule, not more than 5 or 10 hyperextension is ordered.

(3) *1 Calie shell* is made as the patient lies on his face in



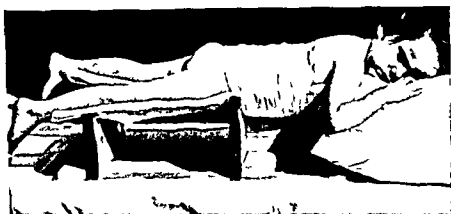

Fig. 119

Anterior plaster shell used in tuberculosis of the lower dorsal or lumbar spine

his turning case. Take a piece of felt, of sufficient size to cover the whole back between the kyphos and the seventh cervical vertebra. Cut several further pieces each slightly smaller than the other. Lay the layers of felt between the kyphos and the seventh cervical vertebra until the highest point of the kyphos and the layers of felt are in the same plane. Place the layers of felt on a flat surface and slope the edges next to the kyphos with a sharp knife. Lay them in position and proceed as for making a plaster bed (Chap. IV). When the bed has been dried and lined, the patient is placed in it. He is then turned at weekly intervals and one layer of felt removed each time. As the felt is removed, the part of the spine above the kyphos is gradually hyperextended. As the layers of felt are removed,

Deformity of the spine A *kyphos* is due to collapse of the vertebral bodies and is the result of Nature's effort to fuse the diseased vertebrae together and promote healing. In many cases it is unwise to attempt to undo this, as though deformity may be corrected the diseased vertebrae may be so "opened out" as to prevent healing. In most cases, it is considered



Fig 118

Large kyphos due to tuberculosis of the lower dorsal spine, showing compensatory curves above and below the lesion. Note that when the patient is dressed the kyphos is scarcely discernible.

desirable to attempt to develop compensatory curves above and below the lesion so that when weight bearing is resumed the spine will appear straight (Fig 118). Correction can be attempted by the following methods —(1) By pads under the kyphos (2) By hyperextension of the frame (3) By a Calve shell (4) By nursing the patient on his face.

(1) *Pads under the kyphos* The patient is turned, and leaf shaped pads of felt covered by linen or lint are placed

Treatment The patient lies in his turning ease for part of each day, or he may be nursed on his face in a plaster shell. Correction is not attempted until the lesion is quiescent, and the application of a well fitting spinal support, and the assumption of the upright position will usually correct this.

Deformity of the thorax This may be compensatory to a deformity of the spine (e.g. the "pigeon chest" seen in cases where there is gross kyphos formation) or it may be due to a flattening and sinking of the chest wall during prolonged fixation in the lying position.

Treatment If the deformity is secondary to a kyphos, no attempt at correction is advised other than perfect immobilisation. If merely due to prolonged lying the patient may be nursed on his face or if the lesion is quiescent, and in the lumbar region, breathing exercises may be given. As a rule, this rights itself once the patient gets up.

Deformity of the pelvis Lateral tilt or rotation of the pelvis may occur if there is unilateral collapse of the vertebral bodies in the lumbar region, or it may be due to a groin strap being too tight on one side, or to habitual bad position.

Treatment Abduction frame, skin extensions on the side on which the pelvis is raised, with groin strap on the opposite side. If a plaster bed is used extension bows are incorporated in it.

Flexion contracture of the hip This may be secondary to a lordosis, or to spasm of the psoas muscle, or to a gradual yielding of the frame and saddle to the patient's weight. The hip flexor muscles quickly adjust themselves to their shortened position and the deformity becomes fixed.

Treatment Skin extensions and a groin strap may be

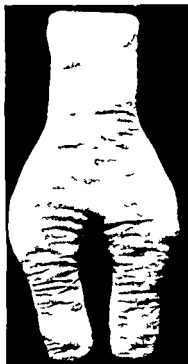

Fig 120
"Breeches" saddle

they are placed in the turning case, or all correction is lost when this is used

(4) *Interior plaster shell* In young subjects excellent compensatory curves can be obtained by nursing the patient in an anterior plaster shell (Fig 119) As a rule, this treatment is advised only when the lesion is in the lower dorsal or lumbar regions and is approaching quiescence The anterior plaster shell has other advantages —(1) The patient enjoys a welcome change of position after prolonged lying on his back (2) There is free drainage from the kidneys (3) The tone of the erector spinae and gluteal muscles is improved prior to getting up (4) Flexion of the knees can be regained

Nursing care Children should be fitted with a buckled on plaster 'lid' or be firmly bandaged over felt The bed must be inspected each day for cracks Female patients must be encouraged to use a urinal or urine tends to seep into the bed and may set up severe skin irritation Scrotal oedema may occur in a male patient A posterior shell is made and the patient is turned periodically for inspection of the abdomen

Lordosis This may be secondary to a kyphos, or to flexion contracture of the hip

Treatment Skin extensions may be applied if there is flexion contracture of the hip, or the surgeon may order the knees to be flexed on pillows in order to obliterate the lumbar curve When the lumbar spine is flat on the saddle, flexion is gradually reduced until the limbs are held in extension

Scoliosis May be secondary to a tilted pelvis or it may occur if the patient habitually lies with the same arm behind his head, or to his locker being placed always on the same side

Treatment As a rule, no treatment other than stringent and perfect immobilisation is ordered, though a padded metal back splint can be placed between the bars and the patient's body to correct a postural curve If it is due to pelvic tilt this must be corrected by skin extension and a groin strap If of a postural nature (e.g. habitual bad position of the arms) the situation must be explained to the patient or, his locker is changed to the other side The nurse must exercise special vigilance in the case of children

Flat back Sometimes prolonged fixation in the lying position results in obliteration of all the normal spinal curves

nerve supply to the limb. It should be removed at once should the patient complain of pain, numbness, tingling, or inability to dorsiflex the foot.

Foot deformities *Talipes equinus* (drop foot) may be postural, due to pressure of bedclothes and neglect of exercises, especially in very ill or debilitated patients or to pressure on the external popliteal nerve by tight bandages. *Treatment* Remove the cause. Support the foot at a right angle in a club foot shoe or plaster shell. Exercises and electrotherapy may be ordered. All areas subjected to pressure from the club foot



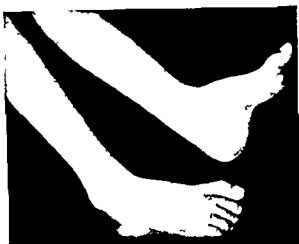

Fig. 122
‘Frame feet’ Calcarneo cavus deformity of both feet occurring during frame fixation

shoe or plaster shell (e.g. the heel) must be treated regularly with soap and water to prevent pressure sores, the foot being supported at the right angle throughout.

Pes cavus (claw foot) is due to neglect of foot exercises or to pressure of bedclothes. *Treatment* Remove any pressure. Special exercises are given by a physiotherapist.

Talipes calcaneus (long heel). This is due to insufficient padding under the knee and stretching and wasting of the gastrocnemius. It may also be due to incorrect foot exercises which force the foot into extreme dorsiflexion. *Treatment* See that the padding under the knee is always adequate. Foot exercises are given by a physiotherapist.

ordered. Strict attention to the position of a patient on a frame will as a rule, prevent it occurring. A very heavy patient with large buttocks quickly makes a deep impression on the saddle. Sometimes it becomes so thin and flattened that the hips are practically unsupported and become fixed in flexion. Such patients (they are usually of the fair sex) should have a special saddle made in the shape of a pair of riding breeches with widened portions to accommodate the hips (Fig 120). The only alternative is to exchange the frame for a plaster bed.



Fig 121

Genu recurvatum due to insufficient packing under the head of the tibia during prolonged frame fixation

Deformity of the lower limbs
Internal or external rotation of the hips is due to insecure and inadequate bandaging and is rarely a fixed deformity.

Genu recurvatum (Fig 121)
The importance of continual and adequate support for the head of the tibia has already been stressed.

Genu valgum. This is especially likely to occur in women and children, but can be largely prevented by firm correct bandaging.

Treatment Cover three pads of felt of suitable size with splint wool. Place one on the inner side of the knee and bandage to the knock knee bar from without inwards over plenty of wool. Place the other two pads above and

below the outer side of the knee to provide counter pressure and bandage from within outwards.

Genu varum is usually due to faulty bandaging.

Treatment Place pads of felt on the limb in the opposite manner to that described for knock knee (i.e. one pad on the outer side of the knee and two on the inner side) and bandage in the opposite way. Be sure that corrective bandaging is not so tight as to cause pressure and interfere with the blood or

with these crises. Sometimes the decline in the patient's physical and mental condition is so gradual as to pass unnoticed, and he may appear quite well. The nurse must do all in her power to prevent this sad deterioration by thorough and conscientious treatment of the patient's body, and by encouraging him to retain a lively attitude of mind.

Management during X-ray examination

The patient is lifted on his frame on to a sheet spread on the X-ray table. The bars are unfastened and bent back over a block and the knee bandages removed. Three nurses are required to lift the patient, grasping the shoulders, pelvis and legs. At a command, he is lifted "*en masse*" whilst a fourth nurse removes the frame, and laid on the table. *The spine must be kept in exactly the same position as it was on the frame.* In a cervical lesion, a nurse steadies the head throughout. Small pieces of wool are placed beneath the knees to prevent hyperextension. The antero-posterior film is now taken. For the lateral view, place a pillow between the legs, grasp the sheet and draw the patient towards you. Then carry the sheet over the patient's body and roll him gently and smoothly on to his side. **This is positively the only occasion when the patient is turned on his side.** A small pillow may be used to fill in the curve of the waist, and the head must be comfortably supported. When the lateral X-ray film has been taken, roll the patient back in the sheet in the same way. Three nurses lift the patient while a fourth places the frame beneath him in the correct position. Replace the bandages and clothing, return the patient to bed and leave him comfortable.

Nursing care of a patient in a plaster bed

The patient is lifted into the plaster bed in the same manner as for a straight frame. The daily routine is similar, with special attention to the following points —

- (1) The bed is inspected daily for softening or cracks.
- (2) Urine and faeces must not be allowed to soak into the bed, a urinal should be used for patients of both sexes. (Fig 110)

Talipes calcaneo cavus (long heel and claw foot) This is probably the most common foot deformity to occur during frame fixation (Fig 122) It is a combination of the two above mentioned deformities and is caused by inadequate support for the knee pressure of bedclothes on the toes and fore foot, and incorrect exercises *Treatment* Remove the cause Exercises will be given by a physiotherapist

Operative correction Should any foot deformity become fixed the surgeon may decide to correct it by operation when the convalescent stage of the disease has been reached

Summary of sequelae associated with prolonged immobilisation in tuberculosis

(1) **Physical sequelae** *Deformities* which commonly occur during fixation have already been described Many of these tend to right themselves with weight bearing and improvement of the musculature In a great many cases for example those immobilised for a year or more the problem is not one of a particular deformity but of gross enfeeblement of the entire general musculature This is often accompanied by a corresponding slowing down of normal physiological processes The abdominal wall loses its tone and *constipation* becomes a bug bear Many patients reach a stage when the bowels are never completely emptied except by artificial means

Renal complications due to prolonged decubitus have already been described *Amenorrhoea* is not uncommon

(2) **Mental sequelae** In many cases the physical inertia induced by prolonged fixation is accompanied by corresponding mental lassitude The patient becomes lethargic, morose, disagreeable and difficult to please A special note is necessary with regard to children in whom this mental deterioration is particularly distressing to see The normal cheerfulness is replaced by whining fretfulness and tantrums, and the child becomes refractory and dirty in habits 'Spoiling' of individual children is to be deplored and each child should receive his full share of sweets toys, etc and (most important of all) of his nurse's attention

Conclusion The nurse has a great responsibility in dealing

with these cases. Sometimes the decline in the patient's physical and mental condition is so gradual as to pass unnoticed, and he may appear quite well. The nurse must do all in her power to prevent this sad deterioration by thorough and conscientious treatment of the patient's body and by encouraging him to retain a lively attitude of mind.

Management during X-ray examination

The patient is lifted on his frame on to a sheet spread on the X-ray table. The bars are unfastened and bent back over a block and the knee bandages removed. Three nurses are required to lift the patient, grasping the shoulders, pelvis and legs. At a command, he is lifted "*en masse*" whilst a fourth nurse removes the frame, and laid on the table. *The spine must be kept in exactly the same position as it was on the frame.* In a cervical lesion, a nurse steadies the head throughout. Small pieces of wool are placed beneath the knees to prevent hyperextension. The antero-posterior film is now taken. For the lateral view, place a pillow between the legs, grasp the sheet and draw the patient towards you. Then carry the sheet over the patient's body and roll him gently and smoothly on to his side. **This is positively the only occasion when the patient is turned on his side.** A small pillow may be used to fill in the curve of the waist, and the head must be comfortably supported. When the lateral X-ray film has been taken, roll the patient back in the sheet in the same way. Three nurses lift the patient while a fourth places the frame beneath him in the correct position. Replace the bandages and clothing, return the patient to bed and leave him comfortable.

Nursing care of a patient in a plaster bed

The patient is lifted into the plaster bed in the same manner as for a straight frame. The daily routine is similar, with special attention to the following points —

- (1) The bed is inspected daily for softening or cracks.
- (2) Urine and faeces must not be allowed to soak into the bed, a urinal should be used for patients of both sexes. (Fig 110)

(3) The space which is cut out of the bed for nursing purposes must be of exactly the right size. If it is too small, it will be impossible to keep either the patient or the bed clean. If it is too large, the buttocks will bulge through and become swollen and indurated. A V shaped space is preferable to a half circle for very heavy patients.



Fig 123

Immobilisation in tuberculosis of the cervical spine. Note the tilting mirror—an essential adjunct to the splintage.

(4) As the bed is raised on wooden blocks the feet must be supported on pillows to prevent contracture of the tendo-Achilles (Fig 105).

(5) Turning is carried out as for a straight frame, and the bed is relined with clean stockinette.

Special nursing points for tuberculosis of particular regions of the spine

(1) **Cervical spine** The head must always be comfortably contained in a sunken headpiece and controlled by a collar and brow band (Fig 123). The collar fits comfortably round the



Fig 124A



Fig 124B

These photographs show an alternative method of immobilisation of the head in tuberculosis of the cervical or upper dorsal spine. Adjustable temporal clamps are attached to a sunken headpiece (Nangle)

neel and buckles at the side. It is covered with lint or other soft material, which can be easily renewed when soiled. The *brow band* is made of perforated leather lined with chamois, and is fitted with a strap and buckle. It is essential that it is made on a cast of the forehead, when it will conform exactly to its contours, and ensure both immobilisation and comfort. It is also essential that the strap is threaded through slits made in the headpiece so that it embraces the head just below the occiput, buckling on the other side.

A *tilting mirror* should be fixed to the patient's bed, so that he can observe his surroundings without being tempted to move his head. He must be fed and washed. The collar and brow band is removed for toilet purposes, and the eyes, nose and mouth require special attention. Watch for pressure sores on the back of the head, the mastoid processes, the mandible, and on the forehead. See that the ears are not pressed upon, crumpled up, or protruding over the sides of the headpiece. Watch for swelling in the neck, and never ignore any complaint of pain in the neck or throat, hoarseness, or difficulty in swallowing as this may indicate a retro pharyngeal abscess. Look for signs of muscle weakness or spasticity of the extremities.

(2) **Dorsal spine** If a headpiece is used, treat as for cervical region, watch for abscess formation along the ribs or in the loins, and especially keep a close watch for signs of pressure on the spinal cord (e.g. spasm of the feet) as it is in this region that paraplegia is most likely to occur.

(3) **Lumbar spine** See that the lumbar spine and pelvis is always perfectly immobilised either by groin straps or pelvic band. Remember that abscess formation is common in this region and examine the patient daily for swelling in the loins, abdomen or thighs.

POTT'S PARAPLEGIA

Paraplegia is one of the most serious complications of tuberculous disease of the spine. It is also one of the most distressing to the patient—"in an infant most melancholy to see in an adult most miserable to endure" (Percival Pott). It is caused by pressure on the spinal cord which may be due to one of the following factors—(a) Abscess formation, (b) sequestra, (c) sudden collapse of a vertebra, (d) vascular catastrophe. As

the spinal cord extends only to the level of the second lumbar vertebra paraplegia occurs most commonly in cases of the cervical and dorsal regions

Paraplegia may be roughly divided into two types — (1) that of early onset, i.e. manifest within eighteen months from the commencement of disease, (2) that of late onset, i.e. manifest later than two years from the commencement of disease. This division is made chiefly from the point of view of prognosis, the likelihood of recovery being greater in cases of early onset.

Paraplegia may be either partial or complete, and consists of an interruption of normal transmission of impulses along the spinal cord. The earliest sign is usually spasticity of the lower limbs and inco-ordination of voluntary movement. This is due to diminution of the inhibitory effect of the higher centres on the lower reflex arcs. The ankle and knee jerks are increased, the abdominal reflexes are lost, and Babinski's sign may be positive. Passive movements of the limbs are accompanied by some resistance and there may be clonus of the ankle and patella. Voluntary power may be at first weak, and later, absent. One leg may be involved before or to a greater extent than the other. If the condition progresses, voluntary power may be completely lost together with loss of control of the bladder and rectum, and finally, anaesthesia may develop. When this stage is reached the patient is virtually "cut in half" so that the lower part of the body, i.e. that part supplied by nerves arising from the spinal cord below the lesion, is governed only by its reflexes and is no longer under the control of the higher centres in the brain. Any stimulus of the skin initiates violent spasm often in the nature of a mass reflex in which the limbs are flexed and the bladder and rectum emptied.

N.B. As the onset of paraplegia is usually insidious, all cases of tuberculosis of the spine, particularly those with lesions in the cervical and dorsal regions, must be carefully watched and systematically examined for the above signs, and treatment instituted at once.

Treatment (a) *Conservative treatment* consists of general measures as already laid down combined with strict immobilisation of the patient as a whole and the elimination of all sensory stimuli to the lower limbs. (b) *Operative treatment* may be adopted to relieve pressure on the spinal cord.

Conservative treatment In addition to the general measures already described the following important points should be noted (1) The patient's bed must be in a corner of the ward, jolting or jarring of the bed must be avoided (2) Everything must be done for the patient, movement of the arms is not encouraged All routine procedures such as washing and bed making, are carried out in a smooth, orderly manner,

Fig 125

A case of Pott's paraplegia immobilised on a hyperextended frame. The lower limbs are immobilised in club foot shoes. Note the tilting mirror, in spite of her stringent fixation this little girl enjoyed lessons and games with other children.

avoiding the slightest ungentle handling in fact handling of any kind must be reduced to the minimum compatible with proper nursing care

Splintage consists of a frame or a plaster bed with a sunken headpiece collar and brow band if the lesion is high. Hyperextension of the frame or plaster bed may be ordered in an endeavour to open out the diseased vertebrae and relieve pressure on the spinal cord (Fig 125). The patient is fixed on the frame in the usual way. The feet are then immobilised in club foot shoes, so as to hold the lower limbs at

rest and eliminate all sensory stimuli. Plaster shells should not be used, as when spasm occurs the heels malleoli, and metatarsal heads are rubbed against a hard surface and pressure sores are certain to occur. Correctly applied club foot shoes supply comfortable support without pressure on bony points.



Fig. 126

Shows the method of padding the club foot shoe before application

Application of the club foot shoes These must be of the correct size, and preferably of the "winged" variety (Fig 54). Place a layer of splint wool on the sole piece; further layers are placed on the calf piece and must be of sufficient thickness to allow the heel to rest in the curved portion of the shoe without actually touching it (Fig 126). If there is severe spasm, an assistant steadies the limb using a firm, steady, yet gentle grasp. The club foot shoe is then gently slipped into position beneath the foot and leg. The padding on the calf piece must be of sufficient thickness to allow of the introduction of two fingers between the heel and the metal bar of the shoe (Fig 127). See that the top of the shoe does not dig into the calf, and that the head of the tibia is supported. Place a thick pad of wool over the ankle joint and start to bandage at this point. The first turn of bandage must pass directly over the heel and hold it firmly in the shoe (Fig 128). Bandage firmly

and evenly in "figures of eight" carrying two or three turns through the wings of the shoe. Continue until the foot and ankle is covered, leaving the toes visible for inspection. (Fig



Fig 127

Application of the club foot shoe. There must be sufficient wool packing on the calf piece to allow of the introduction of two fingers between the heel and the metal bar of the shoe.

Fig 128

A thick pad of wool is placed over the front of the ankle and the heel is bandaged firmly into the shoe.

129) It is advisable for beginners to practise this procedure on a colleague before attempting it on a paraplegic patient. Bandage the legs over plenty of wool using a separate bandage. See that the bedclothes do not *touch* the toes and that the club foot shoes are clear of the bed.

Daily nursing care The golden rule in nursing cases of Pott's paraplegia is "*immobilise the patient, make him comfortable, then leave him alone*" So long as the lower limbs are *comfortably fixed, do not interfere with them* Do not touch the feet and legs, much less wash them, and do not cut the toe nails They should be left severely alone for weeks, as handling the limbs constitutes a sensory stimulus which will be answered by a motor response and increased spasm



Fig 129
The completed bandage

Pressure-sores need not occur—and their appearance should be regarded as a major calamity Not only will the painful and distressing spasm be increased thereby, but the necessary treatment will entail the very thing one tries to avoid—handling and movement of the limbs resulting in increased spasm Sores are especially likely to occur on the heels either from pressure or from friction if the heel rubs against the club foot shoe when spasms occur It is therefore of vital importance that the club foot shoes are correctly applied Though the slightest disturbance of the patient is undesirable, no complaint of pain, pressure, or *increased spasm* must be ignored Sores are treated with sterile dressings, and *further pressure must be prevented*

Turning and readjustment of splintage will be carried out at the discretion of the ward sister, but if fixation is stringent, perfect and comfortable, the patient can be left undisturbed for many weeks Turning is best carried out with the club

foot shoes still in position. While the patient lies in his turning case an assistant grasps the feet and steadies them, and the club foot shoes are removed. The heels should *not* be rubbed unless there are signs of pressure, which does not occur if the shoes are correctly applied.

Loss of control of the sphincters This must be carefully



Fig 130

Permanent Pott's paraplegia
bowing apparatus for
ambulation

watched for and if it occurs, evacuation of the bowels by enemata, and drainage of the bladder by a supra pubic cystostomy may become necessary. Every effort must be made to prevent urinary infection. If, in spite of prolonged conservative treatment or operative interference, it is thought that paralysis may be permanent, the patient may be fitted with ambulatory splintage and allowed up. This usually consists of a spinal support strapped to two calipers which combined with crutches enables the patient to get about with a "tripod" gait (Fig 130).

Operative treatment is directed towards relieving pressure on the spinal cord, and may be (1) Costo transversectomy (2) Laminectomy (3) Antero lateral decompression. The last named is the one most com-

monly performed and the result is sometimes dramatic. Preparation for a spinal operation and immediate nursing care is outlined on page 188.

LATER TREATMENT OF TUBERCULOSIS OF THE SPINE

Later treatment for tuberculosis of the spine may be *conservative* or *operative*.

Conservative treatment is continued if the patient is too young, too old, or too ill for operation, or if it is thought that spontaneous fusion of the affected vertebral bodies will take place without operative interference. In uncomplicated cases,

later treatment consists of weight bearing in some form of retentive splintage, applied according to the part affected

Indications that weight bearing may be resumed (a) The patient's general health is at a high level, indicating that he has overcome the primary lymphatic infection. He is up and about, looks well, eats well, sleeps well, is free from pain, and the blood sedimentation rate is within normal limits (b) Serial X-rays show no further destructive changes over a sufficiently long period (e.g. six months) and recalcification is occurring (c) Absence of complications, e.g. abscess formation

On the other hand the presence of certain complications



Fig 131

A plaster pelvic band is applied and the legs are mobilised over pillows in preparation for weight bearing

is sometimes an indication for terminating prolonged fixation. Urinary or chest complications may render prolonged decubitus undesirable or the presence of chronic discharging sinuses, and suspected amyloid disease. Sometimes the improvement in the morale of the patient justifies the termination of fixation in spite of such complications as these. As a preliminary measure, a plaster pelvic band may be ordered and the patient allowed to mobilise his legs over pillows in preparation for weight bearing (Fig 131)

Retentive splintage for different regions

(1) *Cervical region* (a) Doll's collar, either plaster, leather or celluloid (Fig 132) (b) Minerva jacket (Fig 133)

(2) *High dorsal region* (a) Plaster jacket including the neck in some cases the head too (b) Spinal support with collar attached (Fig 134) (c) Block leather or celluloid jacket with collar attached



Fig 132
Doll's collar (Farquharson)



Fig 133
Minerva jacket applied for tuber-
culosis of the cervical spine



Fig 134
Spinal support and collar
applied for tuberculosis of the
upper dorsal spine



Fig 135
Casted block leather jacket used
in the late treatment of an ex-
tensive tuberculous lesion of the
lower dorsal spine

(3) *Lower dorsal region* (a) Plaster jacket from clavicles to hip joints (b) Spinal support (c) Block leather or celluloid jacket (Fig 135)

(4) *Lumbar and sacral region* (a) Plaster spica including one leg (above knee) (b) Block leather or celluloid spica including one leg (Fig 136) (c) Supporting belt (Fig 137)

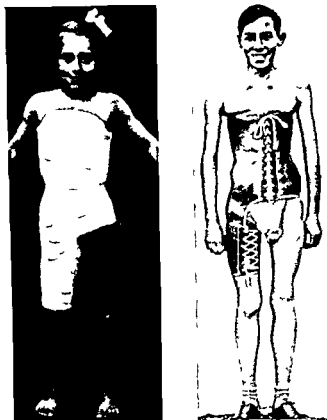

Fig 136

Splintage for tuberculous disease of the lumbar spine. The first picture shows a plaster spica jacket the second a casted block leather spica. Note that the patient has outgrown the leg piece of this splint, it should extend to just above the knee.

To apply a spinal support Screen the bed. Prepare the necessary articles, the turning case, straps, splint wool, back support bender, and toilet articles. Strip the bed, remove the clothing and bandages, and bend out the bars as for a turning. Undo the shoulder straps of the support at the lower buckle and the webbing waist band. Detach the pelvic band and lay it with the groin straps attached round the pelvis half way

between the iliac crests and great trochanters. Cover the trunk and limbs with splint wool and turn in the usual way. Lay the support on the patient's back, it should terminate exactly opposite the tip of the coccyx. When pressed down against the sacrum it should stand away from the shoulders for three finger breadths (Fig 138). If, not, place the lower end of the support with its posterior surface towards you, between the bars of the back support bender, and gently bend it backwards to the required angle (Fig 139). Only experience can teach the nurse the amount of bending required, as it will depend entirely on the individual case. Lay the support again on the patient's back. It should then conform closely to the curves of the spine whilst standing away at the shoulders. With the aid of an assistant, fasten the pelvic band, taking care not to pinch the skin. See that an even amount of strap is present on either side. It is vital that the pelvic band is *always* kept tight, as it provides the fixed point from which extension of the spine takes place and the integrity of the support depends upon it. Fasten the shoulder straps, by placing the hands under the front of the shoulders and drawing them back to the support always using the lower buckle. Do not pinch the skin, and see that it



Fig 137

Supporting belt used in the late treatment of tuberculous of the lumbar or sacral region

is not wrinkled beneath the straps. Fasten the grom straps, these need not be tight whilst the patient is recumbent, but once he becomes ambulant they must always be kept tight or the support will ride up. If a collar is ordered apply by slipping it under the chin and fastening it at the back on to the buckles provided on the support as shown in Fig 134. An abdominal belt is sometimes ordered (Fig 140).

The turning straps are then applied, and the patient turned on to pillows placed in readiness at strategic points so as to avoid pressure from the straps as far as possible

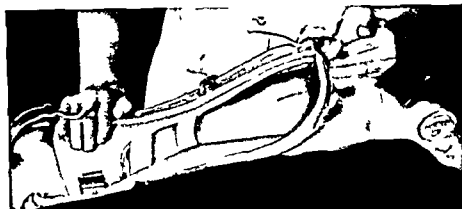

Fig 138

Application of a spinal support When the lower end is pressed down against the sacrum, the upper end should stand away from the shoulder for three finger breadths

Fig 139

Bending a spinal support

Most patients are comfortable if the pillows are arranged in the following manner —(a) One or two pillows placed so as to form an elevation under the lumbar spine The shoulders and hips then tend to “fall away” from the pressure of the straps in front (b) One pillow under the shoulders (c) One pillow

under the head (d) One or two pillows under the knees so that they are comfortably flexed (Fig 141) The patient should be encouraged to move about in bed once he has become used to the support Some patients prefer to wear a vest under the support If worn, it must have sleeves and be of smoothly woven material It is cut down the front and fitted with tapes so that it is put on like a coat as the patient lies on his face A woolly vest is not suitable for wearing under a back support



Fig 140

Spinal support with abdominal belt

Daily nursing care At first it will be necessary to treat the areas under the pelvic band and the shoulder straps every four hours Once the skin has become accustomed to the pressure, twice daily should be sufficient, and later once daily The whole back is treated once a day

Procedure Prepare a tray with toilet articles After the routine toilette, strip the bed and remove the clothing, leaving the patient covered with a blanket Undo the webbing waist band turn the patient on to his face, bring him to one side of the bed, and arrange the pillows so that one supports the chest, and another the flexed knees The patient must be lying in a comfortable position when the straps are undone and *all movement must be forbidden* until they are refastened Undo the shoulder straps carefully so as not

to damage the skin Undo the pelvic band, and lay the support back across the patient's legs (Fig 142) The pelvic band is always unfastened last and refastened first

Look for signs of pressure over the kyphos if present, the angles of the scapulae, the posterior superior iliac spines and the sacrum Note any swelling or change in the shape of the back Wash the whole area of the back and treat it with a good lather of soap especially those areas subjected to pressure Wash the axillae, then, with a good lather of soap treat the

areas beneath the shoulder straps. It is usually most convenient to treat both shoulders at the same time. Dry very carefully and powder lightly. Inspect the support and the straps. Clean with saddle soap and scrape off any dead skin. Treat the



Fig 141

Showing method of arranging pillows so that pressure on the shoulders and hips is relieved.

Fig 142

The support is unfastened and laid across the patient's legs for treatment of the skin of the back.

shoulder straps and groin straps as you would the skin, keeping them always in their curves to avoid cracks. Cracked straps are a contributory cause of pressure sores. Fasten the pelvic band, then the shoulder straps. When these are secure turn the patient on to his back, undo the pelvic band and groin straps and treat the areas beneath them in the same way. It

is not advisable to treat the areas beneath the pelvic band while the patient lies on his face, as the areas most subjected to pressure cannot then be reached without undesirable movement. Also the pelvic band can be tightened up more easily without pinching the skin while the patient lies on his back. The shoulder straps and pelvic band must be buckled into the same holes each time. Always note which hole is being used before undoing the strap. After a time, the straps tend to stretch and will require to be tightened. Fasten the webbing waist band, rearrange the pillows if necessary, make the bed and leave the patient comfortable.

If, in spite of conscientious treatment, pressure sores occur, the following measures may be adopted —

Pressure sores over a lymphos The lymphos may be padded off with leaf shaped pieces of felt as described on page 159. In very thin patients it may become necessary to cover the entire surface of the back support with felt.

Procedure Remove all straps and lay the back support on a piece of sterilised felt. Cut out round it with a sharp knife, leaving a little for turning. Roll the felt on to the support from below upwards, cover with lint or old linen, and stitch firmly.

Pressure sores under the shoulder straps The aim must always be to distribute pressure over a larger area. The tendon of the pectoralis major is the most usual site for a pressure sore. It is useless to tuck in bits of wool as this only increases the pressure. (a) Lay the patient on his back and undo the shoulder straps. Take a soaked plaster bandage and lay it in smooth layers over the shoulder, moulding it closely. Remove it when 'set'. When dry, it can be worn under the shoulder strap and will distribute its pressure. (b) Take a piece of soft leather (e.g. a frame shoulder guard) and soak thoroughly in warm water. Whilst it is still wet apply it to the shoulder and mould it closely. When dry this will distribute pressure in the same way. (c) Cover the entire surface of the shoulder straps with felt covered with lint.

Pressure sores under the pelvic band (a) Cover the entire surface of the pelvic band with felt and lint. Make sure that it is firmly secured or it will slip about and cause further pressure. (b) If there is a localised sore apply two small

pieces of adhesive felt to the pelvic band, on either side of the sore

If these measures fail, it may be necessary to make the patient comfortable on his pillows and leave the straps undone for short periods or alternatively, the patient must lie in his turning case

A restrainer must be applied in the case of a child and *all* movements must be forbidden

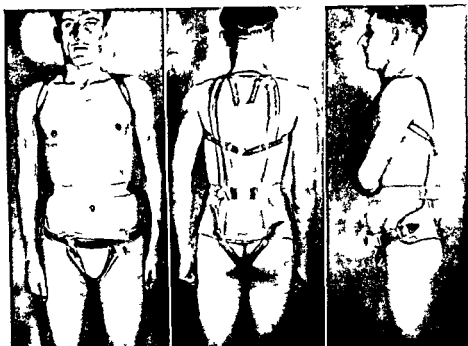

Fig 143

Jones' spinal support for use in tuberculosis of lower dorsal or upper lumbar spine. Note that when the patient is examined from the side, no daylight is visible between the spine and its support

After a preliminary period of mobilising in bed, when leg exercises are practised intensively the patient is allowed up. Gradual weight bearing will be introduced by a physiotherapist. The support will require moulding, tightening and adjustment from time to time when the patient stands. **No daylight must be visible between the spine and its support, and the straps must always be tightly fastened.** A loose, ill fitting spinal support is neither use nor ornament.

Block-leather or celluloid jacket This is indicated if

there is an extensive lesion with gross deformity. It is made on a cast, and a collar may be attached as in the spinal support. An axillary crutch may be ordered on one side to support a low shoulder. Girth straps may also be ordered. The jacket may be made in two halves laced up each side or, it may lace in front as shown in Fig 135.

To apply the jacket The patient is lifted "en masse" from the frame into the support and it is tightly laced. The patient is made comfortable on pillows.

Daily nursing care All areas subjected to pressure must be treated four hourly at first and thereafter once or twice daily as already described for a spinal support. If the jacket is made in two halves, the lacing is unfastened and the front of the body treated first. The jacket is then laced, the patient is turned on to his face and the back treated in the same way. Pressure points may be padded off with felt as described for a kyphos. Small bumps in the black leather can be hammered out. It is always advisable to keep the turning case handy until it is certain that the jacket fits comfortably and no further adjustments are necessary.

A plaster spica including one leg is applied and nursed as described in Chap IV. When changing the spica, it is usual to immobilise alternate legs.

Black leather or celluloid spica This is more comfortable if made in two halves. The nursing care is as already described for a jacket. If the support terminates above the knee the patient must be watched for genu valgum on the side which is immobilised and it may be necessary to raise the inner side of the foot wear.

A supporting belt (Fig 137) is made on a cast and is applied in the same manner as a black leather, the nursing care is the same.

Operative treatment consists of a spinal fusion of the Hibbs or Albee type and is generally performed only when the disease is quiescent the object being to promote healing and prevent recurrence.

Preparation for a spinal operation (a) The nature of the operation is explained to the patient or his guardian, and written consent is obtained. (b) The general health must be maintained at a high level. Chest and urinary complications are excluded.

by examination, and the blood group ascertained in case transfusion is necessary. (c) The patient is turned daily for attention to the general cleanliness and for treatment of the skin of the back—this must be in perfect condition. Also for exercises to be given so that flexion of the knee is regained to at least 90°, if a graft is to be taken from the tibia. (d) A new turning case is made, which must be cut down into a Y shape in front so as not to interfere with respiration during the anaesthetic. (e) A new saddle is obtained for use after the operation, unless a plaster bed is being used.

On the evening prior to operation, the patient is given an enema. He is then turned, and the skin of the whole back prepared with an antiseptic according to the surgeon's wishes and covered with sterile towels kept in position by tapes. If a graft is to be taken from the leg it is shaved and prepared in the same way. On the morning of operation he is given a light breakfast and after premedication, is taken to the anaesthetic room accompanied by his turning case, the necessary straps and the new saddle. The operation is carried out as the patient lies in his turning case, the patient is then turned on to his frame and new saddle (or plaster bed if this is used), and a club foot shoe applied to the lower limb if a graft has been taken.

Post operative nursing care. Shock is often marked after operation on the spine. Salines and blood transfusion may be necessary and sedatives, warmth and quiet are essential. The pulse and blood pressure is recorded hourly. Sips of water may be given when the patient recovers consciousness. Loss of movement of the toes must be reported to the surgeon at once. After about ten days the patient is turned and the stitches removed. After spinal fusion, frame fixation is continued for three to six months, thereafter the patient is fitted with a plaster jacket or spinal support, and after a preliminary period of mobilising in bed is allowed up. On discharge relatives are instructed in the care of the support. The patient is either re-admitted to hospital from time to time for review, or he is supervised at an After-care Centre. The support may later be gradually discarded.

CHAPTER XI

TUBERCULOSIS OF THE HIP JOINT

Symptoms and signs Thomas' test for flexion contracture Real shortening Apparent shortening Aims of treatment Treatment Splintage Skin extensions Method of application Temporary extension Pugh's traction Daily nursing care Immobilisation on an abduction frame Immediate nursing care Daily nursing care Treatment of the groin Pressure sores under a groin strip Maintenance of correct position Treatment of extension sores Unna's paste extensions Deformities Turning a patient on an abduction frame X ray examination Later treatment Later treatment in children Gradual mobilisation Weight and pulley traction Nursing care Broomstick plaster Nursing care Plaster spica, patten and crutches Plaster spica with weight bearing Compensation for shortening Block leather spica Nursing care Thomas' hip splint Operative treatment Preparation for operation Post operative care Later treatment in adults

THE hip joint is more often attacked than any other single joint, and is second only to the spine. The lesion may be synovial only, especially in childhood or it may be situated in any of the constituent bones of the hip joint with erosion, destruction and formation of cavities.

Symptoms and signs (1) *The general symptoms and signs* are already described. (2) *Local symptoms and signs* A limp is almost always the first symptom and becomes more marked when the patient is tired. Pain may be felt in the hip joint itself or it may be referred along the course of the obturator nerve to the knee especially in children in whom this is a very common and misleading symptom. In childhood, when the cartilage has been eroded and sub chondral bone exposed, there will be a history of disturbed sleep and night cries. This is due to the relaxation of protective muscle spasm during sleep. Muscle spasm is an effort on the part of nature to immobilise an inflamed joint. During sleep the muscles relax their guard, the sensitive joint surfaces rub together and the child wakes with a characteristic sharp cry. Immediately protective spasm reappears and the child drops off to sleep again. *The orthopaedic nurse on night duty must always be on the alert for such cries and must report them at once as their occurrence during treatment is indicative of inadequate immobilisation.*

Examination of a suspected hip is carried out in the following manner —(1) Inspection (2) Palpation (3) Test of movement (4) Measurements (5) X rays

Inspection The patient lies on a firm couch, in an early case, the hip will be held in flexion, abduction and external rotation. This is due to protective muscle spasm, and to the fact that it is in this position that there is most room in the inflamed joint, it is the position of rest, gives maximal synovial space, and pressure within the joint is relieved.

Palpation may reveal swelling and thickening around the hip and perhaps local tenderness.

Test of movement will reveal limitation of all movements in all directions by pain and muscle spasm.

Comparative measurements at this stage often reveal apparent lengthening. Measurements taken round the thighs at the same level may reveal muscle wasting, and there may be wasting of the buttock.

X rays In a very early case, there may be no X ray changes at all but as the X ray appearances always lag behind the inflammatory process, the case is diagnosed and treated on the clinical signs only. *Both hip joints must be X rayed for purposes of comparison.*

Osteoporosis (the bones appear decalcified, i.e. less dense to X rays than normal bone) is an important early sign. It may be present throughout the joint, or be confined to the site of the original focus.

In a later case, where muscle spasm has continued over a longer period, the pull of the powerful adductors combined with habitual lying on the unaffected side, produces adduction and internal rotation, but the flexion remains. Palpation may reveal swelling and tenderness, or even abscess formation. Measurements at this stage usually show apparent shortening. X rays may show evidence of osseous foci. Later still in addition to any or all of the above signs, there may be an extreme lumbar lordosis indicating flexion contracture of the hip. The surgeon will determine whether or not this is present by Thomas' test. Measurements may reveal real shortening indicating destruction or dislocation of the hip. Gross destruction of the acetabulum causing it to "wander" may result in a pathological subluxation of the femoral head.

CHAPTER XI

TUBERCULOSIS OF THE HIP JOINT

Symptoms and signs Thomas test for flexion contracture Real shortening Apparent shortening Aims of treatment Treatment Splintage Skin extensions Method of application Temporary extension Pugh's traction Daily nursing care Immobilisation on an abduction frame Immediate nursing care Daily nursing care Treatment of the groin Pressure sores under a groin strap Maintenance of correct position Treatment of extension sores Unna's paste extensions Deformities Turning a patient on an abduction frame X ray examination Later treatment Later treatment in children Gradual mobilisation Weight and pulley traction Nursing care Broomstick plasters Nursing care Plaster spica patten and crutches Plaster spica with weight bearing Compensation for shortening Block leather spica Nursing care Thomas hip splint Operative treatment Preparation for operation Post operative care Later treatment in adults

THE hip joint is more often attacked than any other single joint and is second only to the spine. The lesion may be synovial only, especially in childhood, or it may be situated in any of the constituent bones of the hip joint with erosion, destruction and formation of cavities.

Symptoms and signs (1) *The general symptoms and signs* are already described. (2) *Local symptoms and signs* A limp is almost always the first symptom and becomes more marked when the patient is tired. Pain may be felt in the hip joint itself or it may be referred along the course of the obturator nerve to the knee especially in children in whom this is a very common and misleading symptom. In childhood, when the cartilage has been eroded and subchondral bone exposed, there will be a history of disturbed sleep and night cries. This is due to the relaxation of protective muscle spasm during sleep. Muscle spasm is an effort on the part of nature to immobilise an inflamed joint. During sleep the muscles relax their guard, the sensitive joint surfaces rub together and the child wakes with a characteristic sharp cry. Immediately protective spasm reappears and the child drops off to sleep again. *The orthopaedic nurse on night duty must always be on the alert for such cries and must report them at once, as their occurrence during treatment is indicative of inadequate immobilisation.*

Splintage (1) A Jones abduction frame with skin extensions (2) A plaster bed with extension bows and a bar to provide fixation for the groin strap incorporated, skin extensions (3) A plaster spica, either single or double

The nursing care of a patient in a plaster spica is described elsewhere (Chap. IV). If used in the early stages of treatment, a double spica is usually ordered, as a single spica does not prevent adduction deformity. As a general rule, it is used only in the late stages of treatment, or if complications such as renal infection render frame fixation undesirable, or if the skin is so delicate as to counter indicate skin traction. In most cases, traction over a long period is considered the most satisfactory method of treatment. A plaster bed is used if there is deformity of the spine or if the patient is so misshapen as to render fixation on a frame and saddle impossible. The nursing care is similar to that necessary for a Jones abduction frame, which will now be described.

In very acute cases, it may be necessary to apply extensions and frame fixation under an anaesthetic. The frame may be single or double but if more than 15-20° abduction of the hip is indicated, a double frame must be used. The single abduction frame permits of abduction of one limb only, *and both hips must be equally abducted unless otherwise ordered*.

The degree of abduction is decided by the surgeon and is governed by the clinical and X-ray signs. As a rule, the acutely inflamed hip joint is nursed in the position which it has adopted unless there is a great deal of adduction. Wide abduction is necessary if there is danger of pathological subluxation, and children as a rule require more abduction than adults. The method of measuring for an abduction frame and saddle is described in Chap. V.

The patient is generally allowed a day or so in hospital before being fixed on his frame. If, however, the condition is acute and painful, immobilisation must be carried out *at once*. The nurse who has once seen the dramatic result of prompt immobilisation of an acutely inflamed hip joint will lose no time in anticipating the surgeon's wishes and preparing skin extensions and a frame immediately the patient is admitted. Even if the condition is not acute, it is a bad policy to allow a patient with an inflamed hip joint to lie in bed for several

Thomas' test for flexion contracture of the hip The patient lies on a firm couch. The sound limb is flexed on to the abdomen until the lumbar lordosis is obliterated. This position is then held and if the patient cannot lay the affected leg flat on the couch flexion contracture is present (Fig 144)

Real shortening is due to destruction or displacement of bone. *Measurements* The patient lies on a firm couch. The anterior superior spines of the ilia must be level. Mark these bony points and the upper border of the medial malleoli. Any difference in measurements between these points constitutes real shortening.

Apparent shortening is due to pelvic tilt. *Measurements* The patient lies on a firm couch, with the legs in the position



Fig 144

Thomas' test for flexion contracture of the hip

in which they are habitually held. Mark the medial malleoli. Measure from the umbilicus to the points marked. If there is no *real* shortening apparent shortening of the limb indicates *adduction*. On the other hand, apparent lengthening indicates *abduction*.

Aims of treatment (1) *In children*, to induce healing with either —(a) full free movement or (b) sound ankylosis in the best possible functional position. (2) *In adults* to induce healing with sound ankylosis in the best possible functional position. A tuberculous hip joint which is neither freely movable nor soundly ankylosed is unsafe and is liable to become the seat of chronic grumbling disease.

Treatment (1) *General treatment* has already been described. (2) *Local treatment*. In the early stages this is standard for both adults and children and consists of immobilisation of the affected joint in the position of choice.

into two equal halves. Divide measurement (c) into two, and mark in the middle of the strapping at the lower border. Rule and cut down to these two points. The inner extension will obviously be cut 2.3 ins shorter than the outer one. Cut a small square out of the lower end of each extension and sew a loop of lampwick firmly on to the stick side. Holding the extensions loop end down, slit the sides obliquely downwards and inwards so that they can be moulded to the shape of the limbs



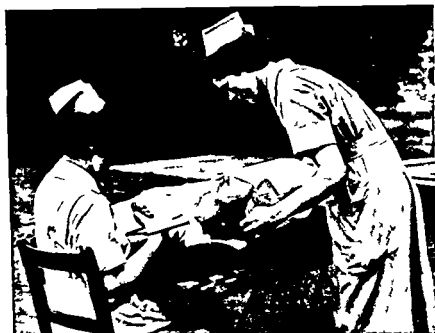

Fig 146

Application of Holland strapping skin extensions. Note that the nurse maintaining traction on the leg is comfortably seated.

Hang them up in the air for a short time as this helps to make them stick. In some hospitals traction is applied by means of simple strips of strapping but the closely fitted ones described here have the advantage of covering a larger area so that the traction force is more widely distributed over the skin surface.

Method of application Prepare a tray with the extensions, gauze bandages, needle and cotton, bottle of Tinct Benz Co cotton wool and receiver, splint wool and bandages (Fig 145). The patient lies on a firm couch, covered except for the legs. The limb is steadied throughout by an assistant. *N.B. Exercise great care in handling the limb, even if it is not con*

weeks whilst a frame is being made. A suitable temporary frame must be found, or Pugh's traction can be applied as a temporary measure.

Preparation of the patient for frame fixation. The patient is prepared as for a straight frame (Chap. X). In addition skin extensions are applied to both legs preferably overnight,



Fig. 145

Trolley set for application of Holland strapping
skin extensions

or at least a few hours prior to fixation. Cleanliness of the skin is essential but shaving of the limbs is unnecessary.

Skin extensions. (1) *Measurements.* The patient lies on a firm couch. Measure (a) from the great trochanter to $1\frac{1}{2}$ ins. above the external malleolus. (b) round the thigh at the level of the great trochanter. (c) round the ankle 1 in. above the external malleolus. (2) *Making extensions.* Lay a roll of Holland strapping on a table. Rule out measurement (a) = total length. Rule out measurement (b) = total width. Cut

In no circumstances is an extension covered by a stiff bandage or piece of strapping. This may dig into the limb and cause sores or, it may interfere with the blood or nerve supply to the limb. Only soft gauze bandages are used, and "figures of eight" or other turns are not recommended. The bandage should be lightly applied in plain spiral turns, each turn overlapping about half of the previous one. If an extension is covered by a thick bandage, sores beneath it may pass unnoticed. Gauze bandages are best because they are inexpensive and easily cut for removal without moving the limb.

Except in an emergency, all extensions are not tied immediately. A temporary extension may be applied. While an assis-



Fig. 148

Method of applying temporary extension by means of a clove hitch over a pad of felt and wool. Lampwick has been used instead of bandage for the sake of clearness.

stant steadies the limb, roll several pieces of splint wool and felt round the ankle just above the malleoli. Tie a bandage over them in a clove hitch, and tie to the extension bows (Fig. 148). If this type of temporary extension is used, the foot must be inspected frequently for signs of swelling, blueness, and loss of movement, and *no complaint of pain or pressure must be ignored* or a drop foot may result. A temporary extension of this type should not be left on overnight as it constitutes a grave menace to the blood supply of the foot especially in cold weather. If for some reason it must be left on, the night nurse is instructed to inspect the foot at hourly intervals and to report on its colour and movement. If the extensions are being applied prior to frame fixation metal back splints must be bandaged on to the legs to prevent flexion of the knees and creaking of the extensions. Sufficient padding must be placed

spicuously painful, maintain gentle traction, avoid "pump handling" this not only irritates the joint, but may cause dissemination of tuberculous bacilli to other parts of the body Paint the whole surface of the limb with Tinct Benz Co This not only assists in making the extensions adhere quickly and closely to the skin, but is a safeguard against their irritating effect Take two turns of gauze bandage round the ankle just above the malleoli, turn it over, and stitch down without a knot This is to prevent friction between the skin and extension loops Apply the inner extension first Hold the sticky side in front of a radiator or fire, moving it about until the whole surface glistens *It must not be heated so that the glue comes through*



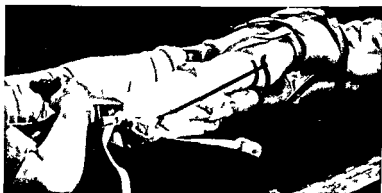

Fig 147

The completed extension For the sake of clearness, a piece of black paper has been placed between the skin and the knot

in dark patches on the other side, overheating will cause extension sores Place the loop just above and behind the internal malleolus and quickly smooth the extension on to the leg Make sure that the extension loop is correctly placed just above and behind the malleolus so that traction force will be exerted in the long axis of the limb *There must be no creases in the extension* or sores will form beneath it Apply the outer extension in the same way (Fig 146) The extensions should overlap smoothly at the back but not in front and the patella and crest of the tibia must always be left free for inspection Continue the bandage up the leg in spiral turns making sure that no tight strands are present which might impede the circulation of the limb The patella is not covered by the bandage Finish off by stitching the end down neatly (Fig 147)

nurse must never remove it, or all traction on the inflamed joint will be lost

Daily nursing care After the routine toilet, remove the leg bandages, inspect the extensions, and see that there is sufficient packing under the knee to prevent hyperextension. See that the back splint is not pressing into the thigh or the calf, that the extension tapes do not chafe the ankles or feet, and that the feet are warm, of good colour, and moving freely. The heels must not press into the bed, and bed clothes must be supported. Examine the patient for swelling or deformity. Pugh's traction exerts no control over pelvic tilt, and it is for this reason that it is as a rule ordered only in the very early or late stages of



Fig 150

The frame is prepared by moulding the pelvic bar on the sound side and applying the guard and groin strap. Traction and countertraction can then be applied as soon as the patient is lifted on to the frame.

treatment. Apart from this it is not an agreeable position for the patient. Copious fluids must be given, and the urine tested regularly as the position prevents proper drainage of the kidneys.

Preparation of the frame Remove saddle and guards. The degree of abduction is adjusted according to the surgeon's orders by moving the joints of the frame as described in Chap V. Bind the frame in the manner already described. In addition, cover all screws with a little wool and adhesive strapping, to prevent them from becoming loose and to protect the bedclothes. Place the frame on a table with the saddle in position but not tied. With a Lucas wrench, *link the pelvic bar on the side of the unaffected hip and apply the guard and groin strap* (Fig 150). Apply the shoulder ties.

under the knee to prevent hyperextension. When the extensions are ready for tying, fasten a length of lampwick through the loops with a slip knot (Fig 147)

Pugh's traction may be ordered, until the frame arrives, and is applied in the following manner —

After applying the skin extensions, well padded back splints are applied to the legs. extension ties of sufficient length are attached to the extension loops, and tied to the end of the bed, or to a special wooden cross bar. The knees must be held in 5

Fig 149
Pugh's traction

flexion. In the original Pugh bed the knees were supported in flexion by a piece of wood inserted beneath the mattress, and back splints were not used. It has been found, however, that the skin extensions last longer if covered by bandages and splints and are not easily interfered with by the patient. The foot end of the bed is then elevated either on a chair (if it is merely a temporary measure) or by special upright supports (Fig 149). This should always be done if the Pugh's traction is to be maintained over a long period, as it facilitates moving the bed from place to place without interfering with the traction. If a chair or block is used to elevate the foot of the bed, the

nurse must never remove it, or all traction on the inflamed joint will be lost.

Daily nursing care After the routine toilet, remove the leg bandages inspect the extensions and see that there is sufficient packing under the knee to prevent hyperextension. See that the back splint is not pressing into the thigh or the calf, that the extension tapes do not chafe the ankles or feet, and that the feet are warm, of good colour, and moving freely. The heels must not press into the bed, and bed clothes must be supported. Examine the patient for swelling or deformity. Pugh's traction exerts no control over pelvic tilt, and it is for this reason that it is as a rule ordered only in the very early or late stages of



Fig. 150

The frame is prepared by moulding the pelvic bar on the sound side and applying the guard and groin strap, traction and counter traction can then be applied as soon as the patient is lifted on to the frame

treatment. Apart from this it is not an agreeable position for the patient. Copious fluids must be given, and the urine tested regularly as the position prevents proper drainage of the kidneys.

Preparation of the frame Remove saddle and guards. The degree of abduction is adjusted according to the surgeon's orders by moving the joints of the frame as described in Chap. V. Bind the frame in the manner already described. In addition, cover all screws with a little wool and adhesive strapping to prevent them from becoming loose and to protect the bedclothes. Place the frame on a table with the saddle in position but not tied. With a Lucas wrench, *link the pelvic bar on the side of the unaffected hip and apply the guard and groin strap* (Fig. 150). Apply the shoulder ties.

Immobilisation of a patient on an abduction frame

The patient lies on a firm couch. Five operators are necessary. Nurse 1 takes up her position at the bed side holding the frame with saddle in position level with the patient's body. Nurse 2 stands at the head of the bed and grasps as previously described for tuberculosis of the spine (Fig 106). Nurse 3 will lift the pelvis. Nurse 4 steadies the affected limb, one hand beneath the knee and the other around the ankle exerting gentle traction against Nurse 1. Great care must be taken in handling the limb and Nurse 4 must concentrate her whole attention upon her particular task. Nurse 5 steadies the unaffected limb in the same way. At the command given by Nurse 1, the patient

Fig 151

The extensions are tied whilst an assistant exerts traction in the long axis of the limb

is lifted "en masse" and the frame slipped beneath him. Nurse 1 satisfies herself that he is correctly placed, as described for a straight frame. Then, the already kinked pelvic bar is pressed into position round the patient's body and the grom strap is fastened to the studs as shown in Fig 153. Nurse 1 then exerts traction *above the knee* in the long axis of the limb, as shown in Fig 133, and Nurse 4 ties the extensions by standing at the foot of the bed grasping an extension tie in either hand and pulling them gently until they are taut. One tie passes over and the other under the extension bows, when they are crossed and tied in a bow (Fig 152). The unaffected limb is dealt with in the same way. This means that traction and counter traction has been applied and the affected joint immobilised. Other adjustments can then be made without disturbing fixation. The patient is lifted to each side of the bed, the saddle is tied, the remaining bars kinked and

the shoulder ties fastened. See that the anterior superior iliac spines are exactly level. Support the knees in the same way as previously described. Be certain that the knock knee bars fit closely in the long axis of the limb, and always bandage the



Fig. 152

A patient immobilised on a Jones' double abduction frame for tuberculosis of the left hip



Fig. 153

Showing the moulding of the bars and the attachment of the groin strap. The legs are bandaged in their entire length. Note that the right knock knee bar is in correct position, i.e. fitting closely in the long axis of the limb. The left one is incorrectly moulded and is standing away from the limb.

whole length of the limb in order to prevent adduction. When bandaging pay special attention to the position of the limb. Unless otherwise ordered, the patella must point straight forward. It is sometimes difficult to correct rotation and special strapping may be necessary, as described in Chap. XX., Fig. 185.

Immobilisation of a patient on an abduction frame

The patient lies on a firm couch. Five operators are necessary. Nurse 1 takes up her position at the bed side, holding the frame with saddle in position level with the patient's body. Nurse 2 stands at the head of the bed and grasps as previously described for tuberculosis of the spine (Fig 106). Nurse 3 will lift the pelvis. Nurse 4 steadies the affected limb, one hand beneath the knee and the other around the ankle exerting gentle traction against Nurse 1. Great care must be taken in handling the limb and Nurse 4 must concentrate her whole attention upon her particular task. Nurse 5 steadies the unaffected limb in the same way. At the command given by Nurse 1, the patient

Fig 151

The extensions are tied whilst an assistant exerts traction in the long axis of the limb

is lifted 'en masse' and the frame slipped beneath him. Nurse 1 satisfies herself that he is correctly placed, as described for a straight frame. Then the already kinked pelvic bar is pressed into position round the patient's body and the grommet strap is fastened to the studs as shown in Fig 153. Nurse 1 then exerts traction *above the knee* in the long axis of the limb as shown in Fig 133 and Nurse 4 ties the extensions by standing at the foot of the bed grasping an extension tie in either hand and pulling them gently until they are taut. One tie passes over and the other under the extension bows when they are crossed and tied in a bow (Fig 152). The unaffected limb is dealt with in the same way. This means that traction and counter traction has been applied and the affected joint immobilised. Other adjustments can then be made without disturbing fixation. The patient is lifted to each side of the bed the saddle is tied, the remaining bars kinked and

Daily nursing care

Once traction and counter traction has been applied, it is *the duty of the nurse to see that it is never relaxed*. The extension ties must be kept taut at all times. They must never be loosed unless an assistant is holding the limb above the knee in order to maintain traction, as shown in Fig 151. The groin strap must never be unfastened unless counter traction is provided. This is done either by an assistant exerting traction on



Fig 155

Treatment of the groin by rubbing with soap and water is essential, to prevent sores. Note that the foot of the bed is elevated to provide counter traction.

the shoulders or by elevating the foot end of the bed, so using the patient's own body weight to provide the counter traction. Flexion contracture, if present, will be reduced by the traction. The lumbar spine will settle on to the saddle and readjustment of the pelvis bars will be necessary. The extension ties must be inspected frequently as the lampwick may stretch.

The daily toilet is carried out as for a straight frame. After washing the exposed surfaces of the body, pay special attention to the area under the groin strap.

To treat a groin. Raise the foot end of the bed on a

Fig 152 shows a patient correctly immobilised on a double abduction frame Fig 153 shows the moulding of the bars and the position of the groin strap

Immediate nursing care

General care is as previously described for a straight frame The onset of frame sickness requires general treatment as already described for a straight frame In this connection, the



Fig 154

Strong traction and wide abduction is necessary if there is upward subluxation of the femoral head Note that the frame is tied to the elevated foot end of the bed In this case, a 6 in nail is passed through the extension tapes as a "Spanish windlass" to ensure strong traction

This is necessary only in exceptional cases

importance of correct preparation of the patient for immobilisation and of immediate measures to prevent vomiting from becoming established cannot be too heavily stressed If vomiting commences the nipple bars may be unfastened and the head and shoulders raised on pillows In extreme cases it may be necessary to remove the patient from the frame and apply Pugh's traction until the condition subsides

Treatment of the groin This must be carried out four hourly until the skin has become accustomed to the pressure of the groin strap The method of treating the groin is described in the paragraph dealing with the daily toilet

Daily nursing care

Once traction and counter traction has been applied, it is the duty of the nurse to see that it is never relaxed. The extension ties must be kept taut at all times. They must never be loosened unless an assistant is holding the limb above the knee in order to maintain traction, as shown in Fig 151. The groin strap must never be unfastened unless counter traction is provided. This is done either by an assistant exerting traction on



Fig 155

Treatment of the groin by rubbing with soap and water is essential, to prevent sores. Note that the foot of the bed is elevated to provide counter traction.

the shoulders or by elevating the foot end of the bed, so using the patient's own body weight to provide the counter traction. Flexion contracture, if present, will be reduced by the traction. The lumbar spine will settle on to the saddle and readjustment of the pelvis bars will be necessary. The extension ties must be inspected frequently as the lampwick may stretch.

The daily toilet is carried out as for a straight frame. After washing the exposed surfaces of the body, pay special attention to the area under the groin strap.

To treat a groin. Raise the foot end of the bed on a

block or a chair. Remove the groin strap carefully, so as not to pull on the skin, wash the areas beneath the strap, and the external genitalia. Then, with a good lather of soap, rub the groin with a circular movement, using the whole of the relaxed hand (Fig 155). It is useless to polish the surface of the skin with the finger tips. When the lather has been rubbed in and the skin is pink and smooth, dry, and powder lightly. Too much powder will collect in little lumps under the strap and cause pressure. Cover the patient and treat the groin strap. *Do not straighten it* or the leather will crack and cause sores.



Fig 156

Pressure of the groin strap on a localised sore is relieved by placing lint rolls on either side of the sore

Clean the strap with a fairly dry well soaped flannel. When it is perfectly clean rub it in the same way as the groin, using plenty of saddle soap. Do not wet it too much. Powder when dry and reapply it taking care not to damage the skin. A groin strap which is perfectly clean, soft and smooth will not cause pressure sores and constant attention to this is as necessary as the treatment of the skin itself.

Pressure sores under the groin strap The most usual site for a localised sore is the adductor tendon. Once the skin has broken only the surrounding areas must be rubbed and the sore itself is treated with sterile dressings. Pressure can be relieved in the following manner —(1) By placing rolls of lint on either side of the sore and applying the groin strap over them.

They must be of sufficient thickness to prevent the groin strap touching the sore (Fig 156) (2) By making a plaster or leather guard to distribute the pressure as described for the shoulder straps of a back support in Chap X (3) By elevating the foot of the bed and temporarily removing the groin strap This must only be done in extreme cases and the frame must be tied to the end of the bed by the cross bar Very young or incontinent patients may require the application of grease instead of powder Zinc and castor oil ointment with the addition of sufficient Tinct Benz Co to render it beige coloured, has been found to be very useful It should not be used unless absolutely necessary as it quickly runs the groin strap, making it black and soggy If blisters should form beneath a groin strap they should be aspirated and treated with sterile dressings It is always advisable to keep two groin straps for a child or an incontinent patient

To give a bed pan to a patient on an abduction frame This is given as to a patient on a straight frame, it is not good nursing to elevate the foot of the bed and remove the groin strap, as urine and faeces may track upwards and ruin the saddle Female patients should be taught to use a urinal and cleansing is done in the same way as for a straight frame Adult patients are nursed on section mattresses as described for a straight frame

Maintenance of correct position The patient is inspected daily to see that the tip of the coccyx approximates to the fork of the saddle and that the ischial tuberosity rests in the gluteal bend of the frame If incorrect, the patient must be adjusted forthwith

Procedure Four nurses are necessary Remove the bandages and shoulder ties and bend back the nipple bars Nurse 1 exerts traction under the shoulder blades as previously described Nurse 2 steadies the affected limb, Nurse 3 the unaffected one Nurse 4 then unties the extension tapes, removes the groin strap and bends back the pelvic bars She then grasps the pelvis, and at her command the patient is lifted up or down the frame The pelvic bar on the unaffected side is then adjusted and the groin strap applied Nurse 1 can now release her hold Nurse 4 then grasps the affected limb above the knee, and exerts smooth gentle traction while Nurse 1 ties the exten

sion Similar traction is exerted on the unaffected limb and the extensions are tied The extensions should be tight enough to twang like a violin string *They must never be tied without traction being exerted on the limb above the knee or the strapping will merely be stripped off the skin and no real traction obtained* The pelvic bar is then adjusted on the affected side The anterior superior spine of the ilia must be exactly level at all times Pelvic tilt will result in compensatory deformity of the spine Place the thumbs on the anterior superior iliac spines and see that they are in the same line The patient can be taught to do this

Tilting of the pelvis may be due to one of the following —

(1) Extensions being tighter on one side than the other If so, tighten the extension on the side on which the pelvis is raised

(2) Pressure of the groin strap The groin strap should be tight enough to press against the groin, but not so tight as to produce a deep groove in the skin The patient may tilt the pelvis down on the unaffected side in an effort to escape the pressure of the strap In cases where a second groin strap is necessary to secure immobilisation (e.g. in young and lively children) it must never be so tightly applied as to press on an acutely inflamed hip joint

The limbs are then examined for swelling or deformity Special care is needed in supporting the knees Subluxation is even more likely to occur than in the straight frame, as the traction tends to pull the knee into hyperextension

The extensions must be inspected for signs of sores, and no complaint of irritation or pain under them must be ignored The presence of a sore may be indicated by rise of temperature by disturbed sleep and finally by an unpleasant smell or an offensive discharge Any patient with extensive sores is liable to toxic absorption and albuminuria The urine must be tested and copious fluids given the bowels must be kept open In patients whose skins contain very little pigment extension sores may become so severe and intractable that a plaster spica is substituted for frame fixation but this is an admission of failure and is only employed as a last resort

Treatment of extension sores A localised sore is easily dealt with by cutting a hole round it in the strapping and apply

ing a sterile dressing. Sloughing sores require a Eusol dressing until the sloughs separate. Thereafter a simple dry dressing is usually adequate. A generalised skin irritation under extensions is more troublesome and may necessitate removal of the extensions. A temporary extension (Figs 148 and 157) is then applied, but the dangers of its use have already been stressed, and new extensions must be applied at the first possible movement. A generalised skin irritation will often heal quickly if the skin is cleansed with saline and the limb exposed to the air. The application of Calamine lotion or of cod liver oil compresses may prove effective. In cases which do not tolerate Holland strapping, extensions made of Taylor's perforated zinc oxide

Fig 157

Sorbo rubber temporary extensions

strapping may be used instead. These have the added advantage of adhering quickly to the skin, so that they can be tied almost immediately. Alternatively, Unna's paste extensions may be applied.

Sorbo rubber temporary extension. A very satisfactory temporary extension can be made by preparing below knee extensions of Taylor's perforated zinc oxide strapping and sticking them on to matching strips of $\frac{1}{4}$ " sorbo rubber (Fig 157). The extensions are then placed rubber side inwards, on each side of the leg and bandaged on firmly with a crepe bandage (Fig 176). The extension ties are then fastened to the end of the splint in the usual manner or they may be attached to a spreader, cord and weight as shown in Fig 178.

To apply Unna's paste extensions. Melt the Unna's

paste by standing the jar in a saucepan of water over a gas ring. It must be comfortably warm to the hand, but not hot enough to burn the patient. Prepare extensions of strong old linen or cotton material, cut out exactly as for the strapping ones, but do not split the sides. It is advisable to make them of double thickness. The bedclothes must be protected while the extensions are being applied. While an assistant steadies the limb, paint its entire surface with the melted paste. Apply a gauze bandage around the ankle as previously described then dip the prepared linen extensions in the paste, and apply them



Fig 158

Application of Unna's paste extensions

quickly and smoothly to the limb (Fig 158). If made of double thickness the gauze bandage can be applied over one layer then more paste applied and the second layer treated in the same way. This makes a more durable extension. The patella is left free and the whole extension covered with a gauze bandage. A temporary extension is applied for at least twenty-four hours or until the Unna's paste has set firmly enough for the lampwick ties to be inserted in the loops and tied in the ordinary manner.

The ankle must be inspected daily as the Unna's paste tends to stand away from the skin after a time and as traction is applied to it, slips down the limb and may cause pressure behind or in front of the ankle joint.

The feet When the toilet is complete and splintage adjusted, inspect the feet. Be certain that full movement is present and that they are warm and of good colour, especially if corrective bandaging of any kind is used. Foot exercises will be given by a physiotherapist.

Deformities The patient may develop any or all of the deformities mentioned in connection with a straight frame. The ones specially to be guarded against are — (1) Tilting of the pelvis (2) External or internal rotation at the hip (3) Genu recurvatum or genu valgum (4) Talipes equinovarus. Children

Fig. 159

Cases of tuberculosis of the hip joint should not be turned unless it is absolutely necessary. The patient is lifted from the frame and the extensions are tied to the elevated foot end of the bed. Adjustments to the frame can then be made without harm to the patient.

must be specially watched for this as they curl their feet inwards under the extension bows.

Turning a patient on an abduction frame

Patients with tuberculosis of the hip joint must not be turned unless it is absolutely necessary, as some movement at the hip joint and interference with traction is certain to occur. It is preferable in most cases to elevate the foot end of the bed, remove the patient en masse from the frame and tie the extensions to the end of the bed (as in Pugh's traction) for such procedures as cleansing, adjustments and repairs to

splintage to be carried out (Fig 159) If, however, renal complications or some other condition make turning a dire necessity, it is carried out in the following manner —

The turning case is made with extension bows and bar for the groin strap incorporated After placing the straps in position, remove the clothing and bandages, elevate the foot end of the bed, and unfasten the groin strap Cover the patient with splint wool and place the turning case in position, strapping it on firmly Fasten the groin strap to the turning case Turn in the usual manner Holding the extension tapes as steadily as possible in order to maintain traction, tie them on the extension bows of the turning case Proceed as for a straight frame When the procedure for which the turning has been carried out is finished, apply the saddle and frame to the patient's back Turn in the usual manner, and tie the extensions to the extension bows of the frame Replace the bars groin strap, bandages and clothing, and lower the bed Leave the patient comfortable

To X-ray a patient on an abduction frame

Four or five assistants are necessary, depending on the size of the patient If the condition is acute, it must be the responsibility of one person to steady the affected leg The traction is not released except by the surgeon's orders The patient is laid on the X ray table on his frame, and the leg bandages and shoulder ties are unfastened Four assistants then take up their positions, one grasps the affected leg, another the sound leg, another the shoulders, and a fourth will lift the pelvis The extensions are untied, the groin strap removed and at a command the patient is lifted en masse, a fifth assistant quickly removes the frame from beneath the patient, and he is laid smoothly and gently on to the table Traction on the hips and shoulders is maintained throughout After the X ray has been taken the patient is replaced on the frame and made comfortable In small children it may be possible to take an X ray without removing the frame While an assistant exerts traction on the shoulders, or while the foot of the X ray table is tilted the groin strap is removed and the pelvic bars bent back The cassette is then inserted between the patient's pelvis and the saddle

LATER TREATMENT OF TUBERCULOSIS OF THE HIP-JOINT

Frame fixation and traction is continued until there is clinical and radiographic evidence of quiescence of the lesion. The general indications for the termination of fixation are as already described for tuberculosis of the spine. The later treatment will then depend on whether the aim of treatment is —

- (1) *Healing with full free movement of the joint, or*
- (2) *healing with sound ankylosis in the best possible functional position*

In general it is considered advisable to aim for movement only in those cases in which the joint has escaped gross destruction, and in which at least a semblance of normal joint surfaces remain. As a rule this is possible only in children, whose period of general treatment and frame fixation may be continued for a very long period, often two to three years. In adults the period of fixation is often only a prelude to operative measures though it is essential in order to combat the systemic disease and to secure quiescence of the local lesion.

Later treatment in children

If it is decided that the aim is to be (1) **healing with full free movement**, the following measures may be adopted —

Free mobilisation. The patient is either removed from the frame altogether and allowed to mobilise the legs freely over pillows or the extensions may be loosed for increasing periods each day until the frame is gradually discarded. Exercises for the general musculature to strengthen the legs and regain flexion of the knees are practised intensively, but *formal exercises to the affected joint should not be given*, as any forced movement is contraindicated.

If pain, spasm, flexion contracture, or rise of temperature should occur, indicating that all is not well with the joint, fixation is immediately reapplied. If however none of these signs arise and free movement quickly returns, weight bearing is gradually resumed, and the patient is eventually allowed home without splintage.

Pugh's traction, followed by free mobilisation. The method of applying this, and its nursing care, has already been described. Sitting up is gradually introduced and a careful watch must be kept for kyphosis and scoliosis. When movement of the affected joint is regained, the patient is allowed a period of free mobilisation in bed and weight bearing is gradually resumed.



Fig. 160

Simple weight and pulley traction

Weight and pulley traction, followed by free mobilisation.

Application. A wooden cross bar is attached to the end of the bed directly above the mattress and fitted with small pulleys in line with the lower limbs. Strapping extensions are attached to a spreader and to a cord which runs over the pulley, carrying a small weight. As shown in Fig. 160. The foot end of the bed is then elevated to provide counter traction and the patient is encouraged to pull the weight over the pulley.

Nursing care. The extensions are inspected daily and the knees must not become hyperextended. See that the cord does not slip off the pulley and that the weight does not rest on the

floor. If no untoward signs arise, the patient may be allowed free in bed, and eventually, weight bearing is resumed without splintage.

Broomstick plasters, followed by free mobilisation. Well moulded plasters are applied to both legs from the toes to the groin, and fixed to a broomstick by means of a plaster bandage (Fig 161). Sitting up is gradually introduced, and flexion of the hip joint regained.

Nursing care. The plasters are inspected daily for cracks and for signs of pressure sores. Broomstick plasters can give rise to certain complications unless the patient is nursed with unceasing vigilance.

(a) *Scoliosis.* If the child sits up unsupervised or too soon



Fig. 161
Broomstick plasters

he will rotate the pelvis forwards on the unaffected side due to limitation of flexion in the affected hip. A curve of the lumbar spine will then follow, with a compensatory dorsal curve above, and scoliosis results.

(b) *Kyphosis.* The general musculature is always weak after frame fixation. If sitting up is unsupervised and the back muscles are not strong enough to maintain the upright position, the child crouches in bed and a kyphosis results.

(c) *Lordosis* may be compensatory to kyphosis or flexion contracture of the hip, or to stretching and weakness of the abdominal muscles.

(d) *Flexion contracture of the hip.* In the sitting position the hip flexors are shortened and prolonged sitting in any splint will lead to contracture of these muscles.

(e) *Genu recurvatum.* Some laxity of the knee joints is

almost certain to occur, as the hamstrings are constantly on the stretch in the sitting position, but *genu recurvatum* can be largely prevented by the application of very carefully moulded plasters holding the knees in slight flexion

(f) *Genu valgum* or *genu varum* can be prevented by correctly moulded plasters

(g) *Foot deformities* can be prevented by correct moulding of the plasters and by free movement of the toes

Exercises for the spinal, abdominal and gluteal muscles are practised intensively, and the patient should spend part of each day lying on his face (Fig 161) When flexion of the hip has been regained, the patient is allowed to kick free in bed with pillows under the knees and is eventually allowed up without splintage

Aim 2—healing with sound ankylosis in the best possible functional position. Treatment directed to this may be either *conservative* consisting of retentive splintage with or without weight bearing until spontaneous fusion has occurred, or, *operative* treatment may be advised

Retentive splintage (1) Plaster spica, patten and crutches (2) Plaster spica, direct weight bearing (3) Block leather spica (4) Caliper (sometimes) (5) Thomas' hip splint (sometimes)

Plaster spica, patten and crutches The plaster spica may be single extending below the knee or including the foot, or, it may be double if more fixation is desired The plaster spica is applied and dried as described in Chap IV and the patient is encouraged to roll about in bed Exercises are given by a physiotherapist to regain flexion of the free knee, and to strengthen the arms preparatory to using crutches Meantime, crutches are ordered and a patten is applied to the boot of the unaffected side The height of the patten varies with the size of the patient For a child 3 ins at the heel sloping to 2½ ins at the toe is usually sufficient, but it must be remembered that though a high patten makes for an unsteady gait, one which is too low will allow the patient to take weight on the toes of the affected side

To measure for crutches The patient lies on a firm couch with his arms to his sides Measure from the axilla to the heel of the boot and add sufficient to allow for the patten Crutches must be exactly the right length If they are too long the

patient may develop a crutch palsy, if they are too short he stoops over them and develops a kyphosis. When the general musculature is good and flexion of the free knee has been regained to at least 90°, weight bearing is gradually introduced. A physiotherapist will get the patient up for short periods several



Fig 162

Plaster spica pattern and crutches



Fig 163

Compensation for shortening

times a day to avoid fatigue. Exercises particularly quadriceps drill, are continued and standing and balancing on the crutches must be taught before actual walking is commenced (Fig 162). If the patient is to be discharged in this apparatus he must be taught to get on and off his bed unassisted and to negotiate steps. *On discharge* the nurse must instruct the patient's relatives in the care of the plaster. He is either supervised

at an After care clinic or re admitted to hospital for review after a few months

Splintage with weight-bearing Some patients may be allowed to weight bear in plaster without crutches after frame fixation (after a preliminary period of kicking about in bed) depending on the individual case, or, direct weight bearing may be ordered after a period on crutches, if the general health remains good and the X rays show further healing. The patient may continue to wear a below knee plaster spica, or, it may terminate above the knee. During the change from a below knee to an above knee spica, the patient must regain 90° flexion of



Fig 164

The shoe is raised to compensate for shortening of the limb. A layer of cork is placed between the upper and the sole.

the newly freed knee before weight bearing is introduced. Any patient wearing an above knee spica must be watched for genu valgum, and it may be necessary to raise the inner side of the heel of the boot.

Compensation for shortening Real shortening of $\frac{1}{2}$ in. or less can safely be ignored but more than this must be compensated for by raising the foot wear, or deformity will result. To ascertain the amount of raising required the patient stands upright and graduated wooden blocks ($\frac{1}{4}$ in., $\frac{1}{2}$ in., 1 in., etc.) are placed under the foot of the affected side until the anterior superior spines of the ilia are level (Fig 163). The amount ordered is generally $\frac{1}{2}$ in. less than the amount of real shortening, and the heel of the boot is usually raised $\frac{1}{2}$ in. more than

the sole, for example, a patient with 2 ins real shortening may require $1\frac{1}{2}$ ins raising to heel, and 1 in to sole. The boot is raised by layers of cork placed between its upper and sole (Fig 164)

Block leather spica After a further period of weight bearing in plaster, the surgeon may decide to substitute a block leather spica for the plaster. This is made as described in Chap IV. It may be made in two halves, or laced down the centre

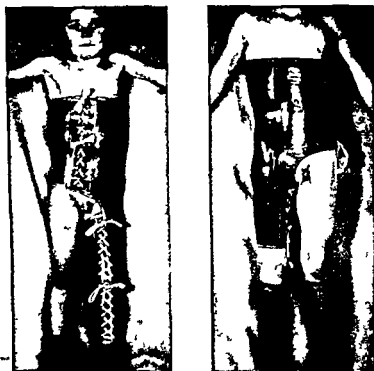

Fig 165

Moulded block leather spicas used in the late treatment of tuberculosis of the hip

or down one side only, and it may terminate above or below the knee (Fig 165)

Application The patient is lifted en masse into the block leather

Daily care of a patient in block leather spica Four hourly treatment of pressure points must be carried out when the splint is first applied, once or twice daily is usually sufficient once the skin has become accustomed to it. After the routine toilet, remove the top half of the block leather by undoing the

lacings Wash the exposed surfaces, and treat all pressure points (e.g. the iliac spines) with soap and water. It may be necessary to pad them off with felt, or to hammer out the block leather a little. Lace the block leather, turn the patient on to his face and treat the back in the same way. Inspect the spica daily for signs of wear. It is always advisable to keep the bivalved plaster from which the patient has been removed so that it can be worn should alterations or repairs to the block leather become necessary.

A caliper In some cases a caliper may be ordered to afford some protection to the hip joint. This is applied as described in Chap. XII and the same care is needed.

Thomas' hip splint (Fig. 42) This is rarely used nowadays but it may be ordered in cases where there are multiple sinuses which render the wearing of a plaster or block leather spica impossible. It is usually combined with crutches. As it exerts no control over pelvic tilt the patient must be closely watched for progressive deformity.

Operative treatment When a child has reached a suitable age (about nine years) and it is thought that in spite of prolonged treatment bony union will not occur, operative treatment may be considered. Operations are performed for the following purposes—(a) To correct deformity and promote healing (osteotomy). (b) To fuse the hip joint (arthrodesis). (c) Operations are also performed to adjust the length of the limbs (leg shortening or leg lengthening) especially if there has been interference with epiphyseal growth at the knee joint. (d) In cases in which it is thought that local excision of a focus will prevent spread into the hip joint this may be attempted.

Preparation for operation The general health must be at a high level and investigation of the urine, the blood and chest condition is carried out as for a tuberculous spine. If a graft is to be taken from the tibia, the knee is mobilised until at least 90° flexion is obtained. An area of skin from the nipple line to the toes and including the area from which the graft is to be taken, is shaved and prepared according to the surgeon's wishes. After operation either a single or double plaster spica is applied. The surgeon will hold the limb in the position he desires whilst the plaster is applied.

Post operative care On return from the theatre, in addi-

tion to the routine treatment for shock, the plaster is dried as set out in Chap IV and the amount of oozing of blood through the plaster is noted. The extremities must be watched for circulatory interference. After *arthrodesis*, a double plaster spica is worn until there is some degree of union. This will later be changed to a single spica, and weight bearing may be introduced after about six months, depending on the degree of union in the individual case. When union is complete, and flexion of both knees has been regained to at least 90°, weight bearing without splintage is introduced. After *osteotomy*, a single plaster spica is worn for about three months. Exercises are then commenced, and the patient allowed up.

Later treatment in adults

Conservative treatment may be continued either as a preliminary to operative interference or because the presence of some complication (e.g. discharging sinus) contraindicates operation. Retentive splintage may then be ordered as already described for children.

Operative treatment (i.e. either osteotomy or arthrodesis of the hip) is more frequently advised in adults than in children, because the aim is sound ankylosis in any case, and if there is no sign of this occurring by conservative methods, operation is advised. Also, operative interference may shorten the period of hospitalization, which is highly desirable in the case of an adult.

CHAPTER XII

TUBERCULOSIS OF THE KNEE JOINT

Symptoms and signs Aims of treatment Splintage Thomas' bedsplint and guarding splints Application of skin extensions Guarding splints Application of bedsplint and guarding splints Daily nursing care Pressure sores under a bedsplint ring Daily care of splintage X ray examination Later treatment in children Application of caliper and guarding plaster Nursing care Operative treatment in childhood Later treatment in adults Preparation for operation Post operative care

LIKE all other tuberculous lesions in bone this is always part of a generalised infection. As in tuberculosis of the hip joint the original site of infection is often in the synovial membrane and in childhood may remain synovial only if treatment is promptly and efficiently carried out over a very long period. Later, the infection may spread to the constituent bones of the knee joint with ulceration of the cartilage and destruction of the joint surfaces.

Symptoms and signs (1) *General symptoms and signs* are as already enumerated. (2) *Local symptoms and signs* In an early case loss of function is usually more noticeable than pain. The patient avoids putting his heel to the ground and the knee is held in slight flexion. Examination may reveal a hot and swollen knee and the thickened synovial membrane feels peculiarly 'doughy' on palpation. Wasting of the thigh muscles renders the appearance of the swelling more noticeable and gives the limb a fusiform appearance. Movements of the joint are limited by pain and muscle spasm and there may be local tenderness over bony points. X rays may reveal generalised decalcification of the knee joint or the presence of an osseous focus. In a later case pain will be increased and continued muscle spasm may result in flexion contracture of the knee or pathological subluxation may occur.

The aims of treatment are—*In childhood*—either (a) healing with full free movement or (b) healing with sound ankylosis of the joint in the best possible functional position. *In adults*—healing with sound ankylosis in the best possible func-

tional position. As in the hip joint, the knee is safe only when either freely movable or soundly ankylosed.

Treatment may be conservative or operative. In adults, conservative measures are as a rule only a prelude to operative treatment, but they are carried out in all cases in order to allow the patient to overcome the primary lymphatic infection before operation.

In childhood, prolonged conservative treatment is always carried out before operation is considered.

As in the hip joint, a long period of traction is generally considered the best method of treatment.

Conservative treatment is standard for both adults and children. It consists of general treatment as already outlined combined with fixation in the position of choice.

Splintage (1) Thomas' bed splint with skin extensions and guarding splints. (2) A plaster spica from the toes to the waist.

An acutely inflamed knee joint must be immobilised at once. If it is impossible to obtain a bed splint of the correct size a back splint and club foot shoe must be applied as a temporary measure.

Thomas' bed-splint and guarding splints

The method of measuring for a Thomas' splint is described in Chap. V. Below knee skin extensions are applied and allowed to adhere to the skin for a few hours before being tied.

To apply below knee skin extensions *Measurements*

- (1) From the head of the tibia to $1\frac{1}{2}$ ins. above the malleolus.
- (2) Round the leg just below the knee.
- (3) Round the leg just above the ankle.

Prepare the extensions as described in Chap. XI and apply in the same manner. An assistant steadies the affected limb throughout by grasping the foot. Apply a back splint and club foot shoe to prevent the extensions wrinkling.

Guarding splints A bed splint alone is not sufficient to immobilise a tuberculous knee, guarding splints of some kind must be applied to prevent rotation strains. These may be — (1) *Three metal back splints* (Fig. 54). One rests on top of the slings and supports the limb. The other two are bent into a spiral to fit the limb and embrace it on either side. A club foot shoe may be used in conjunction with metal splints. See

that it is not pressed so closely to the sole of the foot as to interfere with the traction (2) *Metal back splint, two plaster*



Fig 166

A Thomas' bed splint alone is insufficient immobilisation for an acute tuberculous knee. A metal back splint closely moulded lateral plaster slabs and a club foot shoe are applied to prevent lateral movement and rotation trains. The bandage which encircles the splints has not yet been applied. It is shown in Fig 168



Fig 167

Thomas' bed splint with anterior and posterior plaster shells. The anterior shell has been removed for inspection of the knee

lateral splints with or without a club foot shoe. Two plaster slabs are closely moulded to each side of the knee and are used in the same way as the metal side splints (Fig 166) (3)

Anterior and posterior plaster shells A plaster cylinder is applied over stockinette in the usual way. Particular attention is paid to moulding of the plaster and the knee is supported in slight flexion. When set the cylinder is cut down each side, but not removed until it is dry. This method of applying guarding splintage has been found most satisfactory, especially in children. Though initially more troublesome in that the plaster splints must be very carefully made for each individual patient, they are labour saving in the end and present the following advantages over other methods of guarding splintage (a) Once fitted, one can be certain that the correct position of the knee is constantly maintained. Hyperextension of the knee is prevented by the closely moulded posterior half of the cylinder, and knock knee is not likely to occur. (b) The smoothly moulded shells do not cause pressure sores, as may be the case if metal splints are used. (c) The knee can be inspected at any time without disturbing fixation, by removal of the top half of the cylinder. (Fig 167) (d) They are economical of material, as no splint wool is necessary other than sufficient packed in on the outer side to prevent external rotation. (e) Splintage including the foot is unnecessary except in very acute cases.

To apply the bed-splint and guarding splints Prepare a tray with bed splint, guarding splints, wool, bandages, and large pins. Two nurses are needed. The patient lies (not sits) on a firm couch, and the affected limb is steadied throughout by an assistant. Great care must be taken in handling the limb. While an assistant steadies the limb below the knee, slip the ring of the bed splint over the patient's foot. The assistant then changes her grasp to the foot and exerts gentle traction. Grasp the splint in the right hand and push it gently up the limb. As the ring reaches the thickest part of the thigh, do not continue to ram it higher in such a manner as to pinch the skin. With the free hand draw the skin and subcutaneous fat from under the ring, and finally press it firmly into the groin. *The bed splint ring must fit exactly*, one which is too small will cause sores from pressure, one which is too large will cause sores from friction. Adjust the slings with large safety pins not with clips. The slings should be at just sufficient tension to allow two thirds of the limb to be seen above the splint. Lay three strips of bandage across the slings ready to secure the

guarding splintage Apply the posterior part of the guarding splintage, whether a metal or plaster splint If a metal splint is used, it must be padded with splint wool, and sufficient padding must be placed under the head of the tibia to prevent hyperextension The splint must not dig into the thigh or calf Grasp the ankle above the malleoli and exert smooth gentle traction whilst the assistant ties the extension tapes Traction and counter traction has now been applied and must never be released Counter traction is provided by the pressure of the ring against the tuberosity of the ischium Apply either the



Fig 168

After applying the bed splint and guarding splints, the whole is covered by a bandage

metal or plaster side splints or the top half of the cylinder Fasten securely with the tapes placed in readiness, one above the knee, one over the knee and one below If a cylinder is used, pack the space between the cylinder and the lateral bar of the splint with wool or felt to prevent external rotation Bandage firmly and finish with a safety pin (Fig 168) See that the heel is not pressed into the bed and that the bed clothes are supported Leave the patient comfortable

Daily nursing care

At first, it will be necessary to treat the area beneath the bed splint ring four hourly Once the skin has become

accustomed to the pressure once or twice daily should be sufficient. After the routine toilet, wash the area beneath the ring, and ring itself with a fairly dry well-soaped flannel. Then, with a good lather of soap, rub the area subjected to pressure with a circular movement until the lather disappears. Dry, and powder lightly. Ease the skin and soft tissues away from the ring so that a slightly different area is receiving pressure. The patient should be taught to do this regularly. It is usually permissible to turn the patient on to his side to treat the posterior part of the ring. If, however, the condition of the knee is very acute, the following procedure may be adopted. Two nurses are necessary. A nurse stands on the side of the splinted limb and grasps the anterior part of the ring in one hand and the extension bows with the other, steadying the splinted limb while the patient raises himself on his hands (or with the help of a pulley fixed over the bed) and the second nurse treats the posterior part of the ring, the area beneath it, and the patient's back. If the patient is very old or ill a third assistant may be necessary, who will stand at the other side of the bed and lift the patient's buttocks. It may become necessary to use grease if the patient is incontinent. An air cushion or water pillow may be used for an old or helpless patient. The bed splint ring should rest just inside the inner circle of an air cushion.

Pressure-sores under the bed splint ring These should not occur if the splint is a perfect fit and is kept immaculately clean and if the skin is conscientiously treated from the first moment. The most usual sites for localised pressure sores are the adductor tendon in the groin, the front of the hip joint, and the ischial tuberosity. The aim in treating these must always be to relieve the pressure which is the exciting cause, and this can usually be effected by changing the position of the splinted limb. If the sore is on the adductor tendon, abduct the limb so that pressure in the groin is relieved. If on the front of the hip joint, tie the splint to the end of the bed, elevate the foot of the bed on a chair or block and keep the patient lying so that the body weight falls away from the ring and pressure is relieved. Pressure sores on the ischial tuberosity may be treated by elevating the end of the splint on a 10 in. block so that the hip is flexed. Generalised skin irritation under the

ring is best relieved by tying the splint to the elevated foot-end of the bed and keeping the patient recumbent

Daily care of splintage After the toilet and treatment of the ring area, inspect the extensions and make sure that they are taut

To tighten extensions Two nurses are necessary, and the patient must be down. Remove the bandages. If plaster or metal lateral splints are used, remove them. If anterior and posterior shells are used, the anterior shell only should be removed. Nurse 1 grasps the limb above the malleoli and exerts smooth gentle traction whilst Nurse 2 secures the extension ties. Inspect the knee for swelling, increased local heat or increasing deformity. Inspect the extensions. If extension sores form they may be treated as described in the previous chapter and extensions are reapplied in the same way, the limb being supported throughout by an assistant. Replace the guarding splintage and if packing is used under the knee be certain that it is sufficient in amount to prevent hyperextension. See that the foot is warm, of good colour and moving freely. Foot exercises are given by a physiotherapist. A back rest adds to the comfort of the older patient but it should be removed at night unless there are chest complications. Once the acute condition has subsided the patient should spend part of every day lying on his face with the foot over the end of the bed. This preserves the tone of the back muscles and gluteal muscles and prevents the contracture of the hip flexors which may follow prolonged sitting.

To give a bed-pan to a patient in a bed splint If the patient is able to raise himself the bed pan is placed beneath him in the usual way. If however the condition is acute or the patient is old or ill one or two nurses may be necessary to raise the patient whilst a third places the bed pan in position. Female patients should be encouraged to use a urinal. The patient is either turned on to his side or lifted as already described for cleansing purposes.

To X ray a patient in a bed splint

The patient lies comfortably on the X ray table. An assistant steadies the limb by grasping the foot, the extensions are untied, the guarding splintage and finally the bed splint itself is

removed. This must be done with the utmost care, *the knee must not be allowed to hyperextend, nor must it be subjected to rotation strains*. The antero-posterior view is then obtained, by slipping the cassette beneath the knee. For the lateral view, the patient is rolled gently towards the affected side, the assistant turning the leg at the same time, so that the body and limb turn as one unit: the sound hip and knee are flexed on to the abdomen. The patient is then turned back in the same way, splintage is reapplied and the patient made comfortable. A visit to the X-ray Department, when splintage is removed, is a good opportunity to wash the area beneath the bed splint ring and treat it with soap and water. The bed splint ring can be thoroughly cleansed and rubbed with saddle soap at the same time.

Later treatment

(1) *In children*. Later treatment in childhood will depend upon whether the aim of treatment has been full free movement, or sound ankylosis of the knee.

If the aim is full free movement, the surgeon may decide to discard all splintage and allow the patient to kick free in bed with the limb over a pillow. If movement quickly returns with no adverse signs exercises and weight bearing are gradually introduced. Any adverse sign such as pain swelling, or rise of temperature must be promptly reported and reapplication of splintage is ordered. *Gradual mobilisation* may be ordered, commencing with quadriceps drill, then graduated exercises combined with fixation at night. No forced movements are ever given. Finally all splintage is discarded and gradual weight bearing introduced.

If the aim is sound ankylosis the treatment may be —

(a) Conservative consisting of retentive splintage, or (b) operative consisting of arthrodesis of the knee.

Indications for retentive splintage are as already described for tuberculosis of the hip joint viz evidence that the primary lymphatic infection has been overcome with quiescence of the local lesion. *Retentive splintage* usually consists of a weight relieving caliper combined with a guarding plaster cylinder. Measurements for a caliper are as previously described (Chap V).

To apply a caliper and guarding plaster The boot must be tubed to receive the caliper. Prepare a tray with gauze bandage slabs, receiver, a cleansing agent such as ether, roll of elastoplast, the caliper and a screw driver, and materials for applying the plaster cylinder (Chap IV). Two nurses are necessary and the patient must lie down. While an assistant steadies the limb by grasping the foot, the bandage and guarding splintage is removed. Slide the bed splint down the



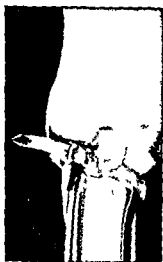

Fig. 169

Split caliper ring fastened with trap and buckle

limb, the nurse who is steadying the limb supporting the head of the tibia with one hand whilst maintaining traction with the other. Remove the extensions and clean the limb with ether or spirit. Apply the gauze bandage from the webs of the toes to half way up the calf. This is to protect the skin. Then apply the elastoplast bandage smoothly and evenly, leaving no gaps. It must extend from the web of the toes to well up the calf beneath the guarding plaster to prevent swelling of the foot. Slide the caliper up the limb until the ring fits snugly into the groin. Apply the plaster cylinder over stockinette moulding it well over the knee and

supporting it in slight flexion. The caliper must be applied first as no really well fitting caliper will go on over a guarding plaster. If for some reason the guarding plaster must be applied first the caliper ring can be split and fastened with a strap and buckle (Fig 169). When the plaster has set, put on the boot and lace it. Slip the prolongations into the tubed heel. It may be necessary to shorten or lengthen the caliper by adjusting the screws. Fasten the sling behind the knee with safety pins, place the limb on a pillow, and allow the cylinder to dry. When it is dry fasten the knee shield. It is advisable to thread the straps of the knee shield through slits cut in the back sling. One can then be sure that the knee is completely supported between the slings and knee shield. A guarding plaster used with a caliper has advantages

in that the caliper cannot be readily removed by the patient. To relieve weight efficiently, the ring of the caliper must fit closely against the ischial tuberosity, and the under surface of the heel must be just clear of the boot, so that the limb is suspended in the caliper and weight is borne through the ring and not directly through the knee joint. Boots are to be preferred to shoes, especially in children because if the caliper is truly weight relieving the heel tends to slip out of a shoe. It may be necessary to place the heel tubing at an oblique angle to correct a persistent intoeing gait. Later, the guarding plaster may be discarded and a caliper only be worn. The application of a caliper only is carried out in the same way but special care must be taken to see that the sling behind the knee is tight enough to prevent hyperextension, as shown in Fig. 47. The soft portion in the centre of the knee shield should fit exactly over the patella and the lower straps must be tight enough to hold the knee firmly. The upper straps should not be so tight as to press on the quadriceps.

Nursing care. The caliper must be worn continually unless otherwise ordered. The boot should be wrapped in old linen to protect the bed clothes and the ring area and the heel must be inspected for signs of pressure. If pressure sores occur under the ring area the patient is confined to bed and they are treated as for a bed splint. For pressure sores on the heel the boot is reversed i.e. while an assistant steadies the limb the boot is removed and the sole covered by a piece of felt. The sole of the boot is then placed against the patient's foot and the



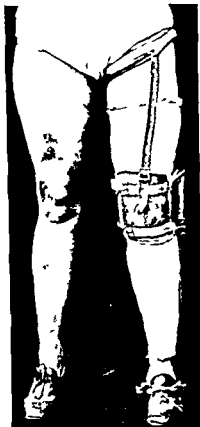

Fig. 170

Weight relieving caliper and guarding plaster applied in late treatment of tuberculosis of the knee

To apply a caliper and guarding plaster The boot must be tubed to receive the caliper. Prepare a tray with gauze bandage, swabs, receiver, a cleansing agent such as ether, roll of elastoplast, the caliper and a screw driver, and materials for applying the plaster cylinder (Chap IV). Two nurses are necessary, and the patient must lie down. While an assistant steadies the limb by grasping the foot, the bandage and guarding splintage is removed. Slide the bed splint down the



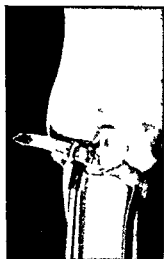

Fig. 169

Split caliper ring fastened with trap and buckle

limb the nurse who is steadying the limb supporting the head of the tibia with one hand whilst maintaining traction with the other. Remove the extensions and clean the limb with ether or spirit. Apply the gauze bandage from the webs of the toes to half way up the calf. This is to protect the skin. Then apply the elastoplast bandage smoothly and evenly, leaving no gaps. It must extend from the web of the toes to well up the calf beneath the guarding plaster to prevent swelling of the foot. Slide the caliper up the limb until the ring fits snugly into the groin. Apply the plaster cylinder over stockinette moulding it well over the knee and supporting it in slight flexion. The caliper must be applied first as no really well fitting caliper will go on over a guarding plaster. If for some reason the guarding plaster must be applied first, the caliper ring can be split and fastened with a strap and buckle (Fig 169). When the plaster has set, put on the boot and lace it. Slip the prolongations into the tubed heel it may be necessary to shorten or lengthen the caliper by adjusting the screws. Fasten the sling behind the knee with safety pins place the limb on a pillow and allow the cylinder to dry. When it is dry, fasten the knee shield. It is advisable to thread the straps of the knee shield through slits cut in the back sling. One can then be sure that the knee is completely supported between the slings and knee shield. A guarding plaster used with a caliper has advantages

is "short" (i.e. non weight relieving) and the ring should fit comfortably in the groin but not be pressed against the ischial tuberosity, and the under surface of the heel is in contact with the boot. When union is complete, the caliper is discarded and normal weight bearing resumed. Any discrepancy in the length of the limbs is compensated for by raising the boot.

Arthrodesis by the compression method (Charnley) In this operation Steinman pins are driven through the excised bone ends and joined by a turnbuckle device which can be adjusted to compress the bone ends together and hasten union. After operation, the limb is placed on a Thomas bed splint for three weeks, the pins and turnbuckle are then removed and a knee guarding plaster is applied. Weight bearing is allowed as soon as the plaster is dry, and it is removed when union is sound. This method of arthrodesis of the knee has the advantage of reducing the length of time spent in bed and in hospital.

Nursing care *General care* is already described. Daily inspection of the pins and observation of the temperature chart is required. Movement of the pins is to be avoided at all costs. Suspension of the splint is usually ordered and is similar to that described in Chapter XVI and shown in Fig 174. When the guarding plaster is applied it requires the same care as described in Chapter IV. Shortening of the limb is compensated for by raising the boot.

is "short" (i.e. non weight relieving) and the ring should fit comfortably in the groin but not be pressed against the ischial tuberosity, and the under surface of the heel is in contact with the boot. When union is complete, the caliper is discarded and normal weight bearing resumed. Any discrepancy in the length of the limbs is compensated for by raising the boot.

Arthrodesis by the compression method (Charnley) In this operation, Steinman pins are driven through the excised bone ends and joined by a turnbuckle device which can be adjusted to compress the bone ends together and hasten union. After operation, the limb is placed on a Thomas bed splint for three weeks, the pins and turnbuckle are then removed and a knee guarding plaster is applied. Weight bearing is allowed as soon as the plaster is dry, and it is removed when union is sound. This method of arthrodesis of the knee has the advantage of reducing the length of time spent in bed and in hospital.

Nursing care *General care* is already described. Daily inspection of the pins and observation of the temperature chart is required. Movement of the pins is to be avoided at all costs. Suspension of the splint is usually ordered and is similar to that described in Chapter XVI and shown in Fig. 174. When the guarding plaster is applied it requires the same care as described in Chapter IV. Shortening of the limb is compensated for by raising the boot.

caliper ends are replaced in the tubing. Fixation is thereby maintained, but pressure on the heel is removed. When the patient is accustomed to the caliper, he is taught to stand and walk by a physiotherapist. The patient is taught to lift the affected leg straight forwards. He must not be allowed to swing it out sideways.

Operative treatment in childhood This consists of excision of diseased synovium and bone, with arthrodesis and is undertaken when there has been such destruction of bone as to obviously preclude restoration of movement. The epiphyses are not involved so that growth in length of the limb is maintained. Plaster fixation is applied post-operatively, most commonly in the form of a spica. When union is sound a guarding plaster and caliper is worn, and one retained until growth of the limb has ceased.

Later treatment in adults may be (a) *Conservative* i.e. retentive splintage as described for children, if for some reason (e.g. discharging sinuses) operation is contraindicated. (b) *Operative treatment*. The indications for operation are as previously described for tuberculosis of the hip joint. The operation consists of an excision and arthrodesis of the knee.

Preparation for operation (1) *General preparation* as already described (i.e. investigation of urine, blood, etc.) (2) *Local preparation*. A large area of skin (i.e. from the nipple line to the toes) is prepared by shaving, painting with some antiseptic and sterile towelling. A plaster spica is usually applied post-operatively.

Post-operative care On return from the theatre in addition to the usual post-operative care the plaster is dried as previously set out. There is almost certain to be some oozing of blood through the plaster and this should be carefully observed. The extremities must be watched for signs of circulatory interference. When the plaster is completely dry, the surgeon may order the head of the bed to be elevated while the foot rests against a block or board at the foot of the bed. This is to press the excised surfaces closer together and hasten union. After about three weeks a window is cut over the knee and the sutures removed. The plaster spica is worn until union between the excised surfaces is well established when the patient is allowed up in a caliper and guarding plaster. The caliper

is 'short' (i.e. non weight relieving) and the ring should fit comfortably in the groin but not be pressed against the ischial tuberosity, and the under surface of the heel is in contact with the boot. When union is complete, the caliper is discarded and normal weight bearing resumed. Any discrepancy in the length of the limbs is compensated for by raising the boot.

Arthrodesis by the compression method (Charnley) In this operation Steinman pins are driven through the excised bone ends and joined by a turnbuckle device which can be adjusted to compress the bone ends together and hasten union. After operation, the limb is placed on a Thomas bed splint for three weeks the pins and turnbuckle are then removed and a knee guarding plaster is applied. Weight bearing is allowed as soon as the plaster is dry, and it is removed when union is sound. This method of arthrodesis of the knee has the advantage of reducing the length of time spent in bed and in hospital.

Nursing care *General care* is already described. Daily inspection of the pins and observation of the temperature chart is required. Movement of the pins is to be avoided at all costs. Suspension of the splint is usually ordered and is similar to that described in Chapter XVI, and shown in Fig. 174. When the guarding plaster is applied it requires the same care as described in Chapter IV. Shortening of the limb is compensated for by raising the boot.

CHAPTER XIII

TUBERCULOSIS OF OTHER BONES AND JOINTS

Tuberculosis of the sacro iliac joint Symptoms and signs Conservative treatment Later treatment Operative treatment Tuberculosis of the shoulder Symptoms and signs Treatment Splintage Plaster spica Nursing care Later treatment Abduction plint Nursing care Operative treatment Preparation for operation Post operative nursing care Tuberculosis of the elbow joint Symptoms and signs Treatment Splintage Splintage in later stages Nursing care Operative treatment Tuberculosis of the wrist joint Symptoms and sign Treatment Immobilisation in a plaster cast Nursing care Later treatment Splintage Operative treatment Tuberculosis of the ankle joint Symptoms and signs Treatment Immobilisation in a plaster cast Later conservative treatment Splintage Double iron Thomas' patten ended caliper Operative treatment Tuberculosis of the carpal and tarsal bones Tuberculous diactylitis

TUBERCULOSIS OF THE SACRO-ILIAC JOINT

TUBERCULOSIS of the sacro iliac joint is frequently combined with other tuberculous lesions. Young adults are most commonly affected. The disease may commence in the synovial membrane the lower part of the sacro iliac joint is most often attacked when the lesion becomes osseous.

Symptoms and signs The general symptoms and signs are already described. The onset is insidious and the presence of an abscess is frequently the first thing to be noticed. This may be seen over the sacro iliac joint or it may track forwards under the ilio psoas and point in the groin. There is pain, aggravated by sudden movements and by strain such as prolonged stooping. The gait is careful, and there is sometimes a list of the spine towards the unaffected side. There may be local tenderness on pressure over the affected joint.

X rays may show generalised osteoporosis and blurring of the joint outlines followed by destructive changes and sometimes the formation of sequestra.

Conservative treatment consists of immobilisation of the affected joint with general measures as already described.

Splintage (a) A straight frame, with two groin straps or

- (c) A plaster pelvic band (b) A plaster bed with pelvic band (c) A double abduction frame with grom straps and skin extensions (d) A double plaster spica

Nursing care is carried out on the lines already described for tuberculosis of the spine in Chap. X. A careful watch must be kept for abscess formation which is the rule rather than the exception in stercorine tuberculosis. Abscesses will be treated by aspiration.

Later treatment *Helentic splintage* is ordered when the disease has reached quiescence. It consists of —(a) A plaster corset from the costal margins to the hip joints, with grom straps incorporated, or a plaster spica incorporating the leg to the knee on the affected side. (b) A stercorine belt. This may be made of leather or celluloid, and may later be exchanged for one of the corset variety.

Operative treatment consists of arthrodesis of the stercorine joint. Preparation and after care is as for any other operation on the spine.

TUBERCULOSIS OF THE SHOULDER JOINT

Tuberculosis of the shoulder is comparatively rare, especially in children. There is commonly a pulmonary lesion on the same side. The lesion may be synovial or osseous, it is sometimes of the atrophic type which is known as "caries sicca."

Symptoms and signs The onset is insidious, in an early case inflammation of the synovial membrane gives rise to pain, swelling, local heat, tenderness, and limitation of movement.

X-rays may show osteoporosis without erosion. Later, the arm is held to the side and there is muscle wasting particularly of the deltoid. The patient cannot raise his arm from his side and there is extreme limitation of movement. X-rays may then reveal gross osteoporosis with loss of joint outline and perhaps the presence of osseous foci.

Treatment As the shoulder is not a weight bearing joint, the surgeon may be satisfied with a fibrous ankylosis, which would be dangerous in joints subjected to such stresses and strains as the hip or the knee. In cases where gross destruction of bone has not occurred, a useful degree of movement, aided by the movements of the scapula on the chest wall may be recovered.

(1) **Conservative treatment** (a) *General treatment* is carried out in all cases (b) *Local treatment* consists of immobilisation of the affected shoulder in the position of choice, and is carried out in the early stages in both adults and children (2)

Operative treatment is carried out when neither a strong fibrous union nor the recovery of a useful range of movement is expected

Splintage *In the early stage* a plaster spica is usually ordered, *in the later stage* splintage may be (a) plaster spica with removable lid, or (b) an abduction splint

A plaster spica is applied as described in Chap IV. It includes the whole of the upper limb and must extend below the iliac crests (Fig 171). The wrist and hand may or may not be included. The position of the shoulder is decided by the surgeon and is governed by the clinical and X ray signs, and the patient's age and occupation. The most usual position for an adult is abduction 70°, flexion 40°, and enough external rotation to allow the mouth to be reached by the fingers when the elbow is flexed. In all cases, the elbow is flexed to the right angle, the forearm is held in mid rotation and the wrist is dorsiflexed. Children are as a rule fixed in a greater



Fig 171

Plaster shoulder spica used in the treatment of tuberculosis of the shoulder

degree of abduction than adults on account of the greater mobility of the scapula

Nursing care Care of the plaster is described in Chap IV. Unless the patient is ill, he can sit in front of a fire until the spica is dry. If however he is confined to bed he will be most comfortable propped up with a back rest and plenty of pillows except at night. The arm must be supported and the extremities

watched for circulatory interference. If the general condition is good the patient is usually allowed up for at least part of the day, though adequate rest must be ensured. A careful watch must be kept for scoliosis, particularly in a child, and exercises and games to improve the general health and musculature are usually ordered once the acute stage has passed.

Later treatment. (1) *Conservative treatment.* The plaster spica is retained until the lesion is clinically and radiologically quiescent. The upper part of the spica may then be removed and graduated exercises commenced under the supervision of a physiotherapist. No passive or forced movements are ever given.

An abduction splint may then be substituted for the plaster, this may be of the Littler Jones or aeroplane type. Measurements are given in Chap. V.

Application. The plaster is bivalved in readiness. Unless otherwise ordered, the splint is worn under the clothes. The patient sits on a stool and an assistant steadies the shoulder throughout. Remove the plaster, and wash the areas of skin which have been covered. Powder the axilla, slide the splint underneath the arm, and fasten the pelvic band firmly. Gently lower the arm on to the splint and adjust the slings so that it is supported in its entirety. Fasten the webbing band over the unaffected shoulder. Place a pad of splint wool under the head of the humerus and *be sure that it is supported at all times*. Cover the limb with splint wool and bandage firmly. See that the splint grips the pelvis firmly. (Fig. 59).

Daily nursing care. An abduction splint is reasonably comfortable to wear so long as the patient is up and about, if he is confined to bed the splinted limb must be supported on pillows.

Pressure sores. These most frequently occur at the point where the pelvis is held by the splint and under the posterior bar or, the internal condyle of the humerus may be pressed against the splint. If a sore occurs under the pelvic band the whole of this can be covered with felt and lint, or, two pieces of felt can be secured to the bar on either side of a localised sore. Sores under the posterior bar can be prevented by padding the whole bar with felt and lint or by inserting a strip of sorbo-rubber beneath it. The internal epicondyle can be surrounded by a ring of felt. The patient must be carefully watched for

scoliosis and the shoulder must be inspected daily for swelling or deformity. When the splint is removed for toilet purposes the arm must be steadied by an assistant. Later, if movement is being recovered or ankylosis is progressing the patient may be allowed to wear the splint over his clothes, until it can be discarded altogether. An axillary wedge is occasionally ordered (Fig 61).

(2) **Operative treatment** consists of an arthrodesis of the shoulder.

Preparation for operation General preparation is as already outlined. The skin from the iliac crests to the supra-sternal notch is shaved and prepared. In some cases the body-portion of the plaster cast which is to be worn post-operatively is applied beforehand, and completed after the operation. In any event the surgeon will hold the limb in the position he desires whilst the plaster is applied.

Post-operative care The patient is received into a warm bed in the usual way and the cast supported on pillows. Oozing of blood through the plaster must be carefully watched. The fingers must be observed for circulatory changes and when consciousness is recovered inability to move the fingers must be reported at once. The plaster cast is worn until union is sound. Exercises to re-educate the scapular and shoulder muscles are gradually introduced, and eventually all splintage is discarded.

TUBERCULOSIS OF THE ELBOW JOINT

The elbow joint is more frequently attacked by tuberculosis than the shoulder or the wrist and more often in adults than in children. As in other joints, the lesion may be synovial in the first instance. An osseous focus is most commonly found in the ulna.

Symptoms and signs The onset is insidious, pain, aggravated by movement, may first be confined to the joint itself, and later may be referred to the forearm. There may be swelling, local heat and tenderness, movements are limited by pain and muscle spasm and the joint eventually becomes stiff at a mid position. Muscle wasting is pronounced and as in the knee joint exaggerates the appearance of the swelling. *X-rays* may show generalised osteoporosis of the joint and a bony focus in one of its constituent bones.

Treatment Early and efficient treatment usually preserves a useful joint especially in children. As in the shoulder, a fibrous ankylosis is regarded as satisfactory.

General treatment has already been described. *Local treatment* consists of immobilisation in the position of choice. *Splintage* in the early stage may be a plaster spica including the shoulder, or an above elbow plaster and sling. In the later stage, splintage may be a posterior plaster slab with collar and cuff, a collar and cuff only, an elbow cage, or a block leather or celluloid splint.

(1) *Plaster spica* In very acute cases a plaster spica may be ordered and is applied as already described for the shoulder joint.

(2) *Above elbow plaster* A plaster is applied from the axilla to the web of the fingers. The position of the limb is decided by the surgeon. As a rule the elbow is held in just above right angled flexion, the forearm in mid position and the wrist dorsiflexed (Fig. 12). The plaster is supported in a sling or a collar and cuff but free movement of the shoulder and fingers must be maintained.

Splintage in later stages

(1) *Plaster slab and collar and cuff* When the disease is quiescent, a well moulded posterior slab may be ordered and graduated exercises commenced.

(2) *Collar and cuff* This may be ordered in the quiescent stage and is applied with the elbow held in the required amount of flexion. *Application* Thread two short lengths of bandage through two shoulder guards. Tie one round the neck and the other round the wrist. Join them with a third piece of bandage (Fig. 12).

(3) *Elbow cage* (Fig. 62)

(4) *Block leather or celluloid splint* Either of these may be ordered in the quiescent stage to protect the joint. A cast must be taken.

Daily care Whatever form of splintage is adopted, it is the duty of the nurse to inspect it daily, and to see that all other joints are not becoming stiff. The patient is usually allowed up once the acute stage is over, but adequate rest must be insisted upon.

Operative treatment usually consists of excision of the joint.

with or without subsequent arthrodesis in the position of choice, followed by plaster fixation until union is sound

TUBERCULOSIS OF THE WRIST JOINT

Tuberculosis of the wrist is relatively uncommon, especially in children. The synovial membrane may be first attacked or an osseous lesion may be found in one of the constituent bones of the wrist joint usually in the lower end of the radius.

Symptoms and signs There may be pain, swelling, local heat and tenderness, limitation of movement and deformity. The wrist is usually held in palmar flexion. Abscesses are superficial and quickly break down and form sinuses. *X rays* may show generalised osteoporosis or the presence of an osseous focus.

Treatment (1) *General treatment* as for other tuberculous lesions. (2) *Local treatment* consists of immobilisation in plaster.

The plaster extends from the knuckles to just below the elbow, or an above elbow plaster may be ordered for more stringent fixation. Particular attention must be paid to the position of the wrist. About 30° dorsiflexion is usually ordered and if the thumb is included it must be held in opposition. Unless otherwise ordered the plaster extends only to the transverse creases in the palm as shown in Fig. 11. If the metacarpophalangeal joints are included, they must be held in slight flexion and the normal palmar arch maintained.

Nursing care The plaster is inspected daily for cracks or softening as described in Chap. IV. A careful watch is kept for signs of pressure sores. Full movements of the shoulder and fingers must be preserved. The patient is allowed up once the acute stage is over and general exercises are usually ordered, though it should be noted that when ambulant these patients often tend to do too much. Adequate rest must be ensured.

Later treatment Plaster fixation is continued until the disease is quiescent (usually 1-2 years).

Retentive splintage may be ordered consisting of a leather or celluloid moulded splint made on a cast of the wrist (Fig. 65). A watch must be kept for pressure sores on such bony prominences as the ulnar styloid.

Operative treatment is undertaken when the lesion is quie-

seent and usually consists of an arthrodesis. The wrist is immobilised in plaster in the position of choice until union is complete.

TUBERCULOSIS OF THE ANKLE JOINT

The clinical picture of tuberculosis of the ankle joint is similar to that of the wrist and in other joints the lesion may be synovial or osseous. Abscess formation is common.

Treatment (1) *General treatment* is standard. (2) *Local treatment* consists of immobilisation in a well moulded below-knee plaster cast; occasionally, an above-knee cast is necessary. If multiple sinuses are present a club splint may be ordered (Fig. 55). This is applied in the same way as a club foot shoe. Recumbency is essential in the acute stage; weight bearing in plaster is gradually introduced when the disease is approaching quiescence or, crutches may be ordered.

Daily care is as for any tuberculous joint immobilised in plaster.

Later conservative treatment consists of retentive splintage, which may be —(a) Double iron, either fixed in the boot or held by contrary stops, and a plaster shell for night wear. (b) Thomas' patten ended caliper and a plaster shell for night wear.

Measurements for these splints will be found in Chap. V.

(a) **Double iron** The heel of the boot is either fitted with square sockets which exactly fit the iron (Fig. 51) or, tubed and fitted with contrary stops.

Application The plaster is divided in readiness and the skin cleaned. An elastoplast or crepe bandage may be applied for the first few days to control swelling. Unfasten the strap and apply the iron, put on the boot and fit the lower ends into the tubing.

A T strap placed on the opposite side to the deformity may be ordered to control incipient varus or valgus deformity of the foot. The patient is then taught correct walking by a physiotherapist and exercises are given for the general musculature.

Daily care See that the iron fits closely just below the knee. A tendency to pressure sores can be controlled by padding the surface of the rim with felt. The boot must be kept in good

repair and if contrary stops are used, they must be constantly inspected as they tend to yield to the pressure of the iron and allow a little movement. See that the ring of the iron does not cause pressure on the lateral popliteal nerve and produce a drop foot.

(b) Thomas' patten ended caliper (Figs 46 and 172) A

Fig 172

Thomas patten ended caliper worn for tuberculosis of the right ankle

patten (usually 3 ins at the heel sloping to 2 ins at the sole) is applied to the boot of the unaffected side. It should compensate exactly for the length of the caliper. Apply as for a walking caliper. See that the knee is properly supported and that the affected limb hangs free in the splint. Fasten the webbing band on the opposite shoulder. The patient is taught to walk by a physiotherapist.

Daily care Care of the skin under the ring as for an ordinary caliper. Watch the patient closely for signs of scoliosis, as this quickly develops due to the pull of the webbing band on the shoulder.

Operative treatment may consist of an excision and arthrodesis of the joint followed by plaster fixation until union is sound. In severe cases amputation of the limb may be necessary to save the patient's life.

Tuberculosis of the carpal or tarsal bones

Treatment consists of general measures combined with immobilisation of the hand or foot in a plaster cast care being taken to maintain the normal palmar or plantar arches and the function of the fingers or toes. Tuberculosis of the tarsal bones in adults usually indicates a severe infection and amputation of the foot may be necessary.

Tuberculosis dactylitis

This is confined to young children and affects the metacarpals, metatarsals, or phalanges of the fingers or toes. The fingers or toes become stiff, swollen, and painful, and abscesses quickly break down and form sinuses.

Treatment (1) *General treatment* as for other tuberculosis lesions. (2) *Local treatment* is conservative or operative.

(a) *Conservative treatment* If the foot is affected, plaster fixation in recumbency is usually ordered. In the case of the metacarpals or phalanges of the fingers, fixation is not as a rule ordered because of the resulting stiffness and impairment of use of the hand, though a light plaster splint may be ordered for a short time if the condition is very acute and the patient ill. The prognosis is good with efficient and prolonged general treatment.

(b) *Operative treatment* consists of excision of a local focus, or amputation of an affected finger or toe.

repair and if contrary stops are used, they must be constantly inspected as they tend to yield to the pressure of the iron and allow a little movement. See that the ring of the iron does not cause pressure on the lateral popliteal nerve and produce a drop foot.

(b) **Thomas' patten-ended caliper** (Figs 46 and 172) A

Fig 172

Thomas patten ended caliper worn for tuberculosis of the right ankle

patten (usually 3 ins at the heel sloping to 2 ins at the sole) is applied to the boot of the unaffected side. It should compensate exactly for the length of the caliper. Apply as for a walking caliper. See that the knee is properly supported and that the affected limb hangs free in the splint. Fasten the webbing band on the opposite shoulder. The patient is taught to walk by a physiotherapist.

Daily care Care of the skin under the ring is for an ordinary caliper. Watch the patient closely for signs of scoliosis as this quickly develops due to the pull of the webbing band on the shoulder.

Operative treatment may consist of an excision and arthrodesis of the joint followed by plaster fixation until union is sound. In severe cases amputation of the limb may be necessary to save the patient's life.

Tuberculosis of the carpal or tarsal bones

Treatment consists of general measures combined with immobilisation of the hand or foot in a plaster cast care being taken to maintain the normal palmar or plantar arches and the function of the fingers or toes. Tuberculosis of the tarsal bones in adults usually indicates a severe infection and amputation of the foot may be necessary.

paroxysm, often 103-104, and the disease may be ushered in by a rigor. The pulse is rapid, the face flushed and the tongue furred. There is fretfulness, headache, disturbed sleep, and sometimes delirium, anorexia and constipation are usually present, the urine contains albumen and examination of the blood reveals raised blood sedimentation rate and an increased white cell count. Anaemia quickly occurs in severe cases. Before the discovery of penicillin and other antibiotics, this disease caused much suffering and many deaths and a large number of cases became chronic. This state of affairs happily no longer exists though many cases are still acutely ill in the early stages.

Local symptoms and signs. The patient resents examination and the limb is held in the position he finds most comfortable. Neighbouring joints may be held in flexion to accommodate effusion. There is exacerbation of pain with local heat and swelling, in view of exquisite local tenderness is an important diagnostic sign. If pus is present fluctuation may be elicited.

X rays of an early case reveal no abnormality.

Treatment. *Conservative treatment* consists of chemotherapy, rest of the whole body and of the affected part, and the maintenance of fluid balance.

Operative treatment may be carried out in conjunction with the above measures.

Nursing care. *General care.* The patient is received into a warm bed in a quiet corner of the ward. A fracture board supports the mattress and a cradle is used to support the weight of the bed clothes. The temperature, pulse and respiration is recorded four hourly. A light nourishing diet is given, the bowels are regulated and the mouth cleansed. Pressure points are treated by rubbing with soap and water in the usual way and the affected limb must be handled with the utmost gentleness.

The maintenance of fluid balance is of vital importance. If large quantities of fluid cannot be taken by mouth, it must be given intravenously, and if anaemia is present, transfusions of whole blood may be necessary.

Chemotherapy. *Penicillin* is given in massive doses at three hourly intervals in order to kill the bacteria in the blood stream and in the local lesion. It is usually given by intra

CHAPTER XIV

ACUTE HAEMATOGENOUS OSTEOMYELITIS

Mode of infection Pathological changes Symptoms and signs
Treatment Nursing care Chemotherapy Splintage Operative
treatment Treatment by closed plaster Convalescence Chronic
osteomyelitis Treatment

ACUTE haematogenous osteomyelitis is an acute inflammation of bone occurring mostly in boys under the age of sixteen years. The invading organism is in most cases the staphylococcus aureus and there is frequently a history of a lesion in the skin such as a boil or infected abrasion. The organism becomes blood borne and septicaemia is present even in mild cases. The most common site of local infection is the metaphysis of a long bone. There may be mild trauma, such as a blow or an epiphyseal strain, producing a local haematoma in that part of the bone where the blood supply is already abundant and relatively sluggish i.e. the metaphysis. In these ideal surroundings the bacilli and their toxins increase and multiply, blood vessels become thrombosed by infection and by pressure, the blood supply to that part of the bone is cut off, and necrosis results. If the disease is unchecked, pus forms in large quantities and spreads through the Haversian systems. It then tracks upwards and downwards under the periosteum, thus separating it from the bone and further depriving it of blood-supply. Spread is limited by the epiphyses but occasionally a neighbouring joint becomes involved. Sometimes the nutrient vessel becomes thrombosed resulting in necrosis and death of the entire diaphysis of the bone and if the progress of the disease is unchecked pus eventually tracks through the tissue planes to the skin. Meanwhile bacilli and their toxins are rapidly multiplying in the local abscess and in the bloodstream and a severe general illness results.

Symptoms and signs There may be a history of a skin lesion as already mentioned, and of a minor injury, followed by a few days general malaise. *General symptoms and signs* There is

pyrexia, often 103-104, and the disease may be ushered in by a rigor. The pulse is rapid, the face flushed and the tongue furred. There is restlessness, headache, disturbed sleep, and sometimes delirium, anorexia and constipation are usually present. The urine contains albumen, and examination of the blood reveals raised blood sedimentation rate and an increased white cell count. Anaemia quickly occurs in severe cases. Before the discovery of penicillin and other antibiotics, this disease caused much suffering and many deaths, and a large number of cases became chronic. This state of affairs happily no longer exists, though many cases are still acutely ill in the early stages.

Local symptoms and signs. The patient resents examination and the limb is held in the position he finds most comfortable. Neighbouring joints may be held in flexion to accommodate effusion. There is excruciating pain, with local heat and swelling. An area of exquisite local tenderness is an important diagnostic sign. If pus is present fluctuation may be elicited.

X-rays of an early case reveal no abnormality.

Treatment. *Conservative treatment* consists of chemotherapy, rest of the whole body and of the affected part, and the maintenance of fluid balance.

Operative treatment may be carried out in conjunction with the above measures.

Nursing care. *General care.* The patient is received into a warm bed in a quiet corner of the ward. A fracture board supports the mattress and a cradle is used to support the weight of the bed clothes. The temperature, pulse and respiration is recorded four hourly. A light nourishing diet is given, the bowels are regulated and the mouth cleansed. Pressure points are treated by rubbing with soap and water in the usual way, and the affected limb must be handled with the utmost gentleness.

The maintenance of fluid balance is of vital importance. If large quantities of fluid cannot be taken by mouth, it must be given intravenously, and if anaemia is present, transfusions of whole blood may be necessary.

Chemotherapy. *Penicillin* is given in massive doses at three hourly intervals in order to kill the bacteria in the blood stream and in the local lesion. It is usually given by intra

muscular injection. In addition, sulphonamides are sometimes ordered, and other antibiotics such as aureomycin may be ordered in resistant cases.

Rest of the affected part *Splintage* is applied according to the part affected and should allow of free inspection and palpation. Plaster shells are frequently ordered, for example in the case of the tibia. Osteomyelitis of the femur usually requires fixation on a frame, or in a plaster spica with a window. As soon as the acute symptoms have subsided and the convalescent stage entered, fixation in a closed plaster may be advised.

Operative treatment This may be undertaken early in the treatment, if an obvious subperiosteal abscess is present, or after a few days when local tenderness persists. It is directed towards the removal of pus and the relief of tension in bone and consists of drainage of a subperiosteal abscess with or without drilling of the bone. In severe cases the wound may be left open to allow free drainage; in others, it may be closed.

No operation is performed unless or until the general condition allows and chemotherapy maintenance of fluid balance, and splintage is continued throughout. As a rule chemotherapy is continued until the temperature has been normal for about twelve days.

Treatment by closed plaster After incision and drainage of an abscess a complete padded plaster cast may be applied. This may quickly become stained with pus but so long as the patient remains afebrile and well it is not changed more often than is absolutely necessary. Meddlesome dressing of the wound will prevent healing not accelerate it. Simple dry gauze dressings are advised. Saline or cetavlon is used for cleansing the skin and strong antiseptics should not be used. The disagreeable smell from these plasters can be minimised by enclosing the limb in a bag made of deodorant felt though this is unnecessary if the patient is nursed in an open ward. These patients thrive on open air treatment.

Later X rays may reveal patchy decalcification and the formation of subperiosteal new bone. This is called the involucrum. Later still sequestra may be present.

Discharging sinuses may appear spontaneously, or at the site of an operation wound. These should be dressed as in

frequently as possible. Occasionally, a sequestrum is extruded from a sinus.

Convalescence Rest in bed and splintage (usually plaster fixation) is continued until the general condition is good and recalcification and healing of the affected bone has occurred. Exercises for the unaffected limbs are commenced. The patient may eventually be allowed up without splintage (after a preliminary period of graduated exercises) or, weight bearing in plaster may be advised.

Chronic osteomyelitis This is said to be present when full healing and recalcification does not take place. Relapses may occur when the general health becomes poor and the patient's powers of resistance lowered. Discharging sinuses may be present, and deformity may occur from interference with bone growth or instability of joints. Occasionally, a cavity filled with pus and surrounded by sclerosed bone appears. This is known as a Brodie's abscess.

Treatment consists of a healthy out door life, the maintenance of a high level of general health, and splintage to prevent deformity or to relieve weight.

Operative treatment The following operations may be performed — sequestrectomy, evacuation of a Brodie's abscess, osteotomy to correct deformity, amputation of the limb.

CHAPTER XV

PYOGENIC ARTHRITIS

(Septic arthritis, infective arthritis)

Mode of infection	Pathological changes	Symptoms and signs
Treatment	Splintage	Later treatment
Some other affections of joints	Toxic arthritis of childhood	Syphilis of joints.
	Gonococcal arthritis	Haemophilia

PYOGENIC arthritis is due to the infection of a joint cavity by pyogenic organisms. The staphylococcus is most frequently found, especially in children, other organisms are the streptococcus the pneumococcus the gonococcus or more rarely the bacillus typhosus. The organism may be blood borne, and gain entrance as in acute osteomyelitis or, it may enter the joint from a wound or compound fracture. Pyogenic arthritis may occur as a complication of acute infections such as pneumonia.

The reaction of the joint depends on the virulence of the infection and the resistance of the individual. In all cases there is distension of the joint by an exudation of fluid, in early cases this may be serous and due to a simple synovitis. Later the joint becomes filled with sero-fibrinous exudate, and in severe cases frank pus may be found. If the disease is unchecked destruction of joint surfaces will occur and sometimes pathological subluxation. In early cases, good function is often preserved but gross destruction generally leads to ankylosis of the joint.

Symptoms and signs There is pain swelling local heat and tenderness. Movements of the joint are impossible because of pain and muscle spasm and the joint is fixed in flexion. The systemic upset is great and the clinical picture is similar to that of acute osteomyelitis (Chap. XIV) which indeed is often an accompanying feature. There is pyrexia (100-103°) and the patient is of toxic appearance. Dehydration and anaemia rapidly occur. As in osteomyelitis the mortality in this disease has been greatly reduced since the discovery of penicillin.

Treatment proceeds on the lines already described for acute osteomyelitis—rest both general and local combined with chemotherapy and the maintenance of fluid balance.

Aspiration of the joint is sometimes performed, and in cases where frank pus is present, this may be followed by drainage, when pus is evacuated and the joint washed out.

Splintage is applied according to the joint involved and should permit of free inspection. **Traction** is usually ordered. An affected hip requires fixation on an abduction frame, with skin extensions. A Thomas' bed splint with skin extensions and lateral guarding splints is used for the knee.

Later treatment consists of free mobilisation in bed, with graduated exercises and eventual weight bearing. Gross destruction rendering ankylosis certain may necessitate protected weight bearing in splintage, e.g. a plaster spica for the hip, or a caliper for the knee.

SOME OTHER AFFECTIONS OF JOINTS

(1) **Transient or toxic arthritis of childhood** It is thought that this may be secondary to infection of the tonsils. The hip or the knee is commonly affected, and the symptoms and signs may simulate a tuberculous or other infective arthritis in its early stages.

Treatment is instituted as if this is in fact the case. If, after two to three months' treatment, the condition has subsided and X rays show no change, the surgeon may advise gradual mobilisation in bed. This is followed by gradual weight bearing, and if there is no return of symptoms, the child is allowed home. On discharge, the parents are asked to communicate with the hospital if there is a return of the symptoms, and *supervision is continued until it is certain that the condition has in fact subsided*.

(2) **Syphilis of joints** is usually symmetrical, e.g. affecting both knees. It is accompanied by other signs of the disease, and the Wassermann reaction is positive.

Clutton's joint is the name given to the painless effusion in the knees of the congenital syphilitic.

Charcot's joint is the name given to the swollen, deformed and disorganised joints which may accompany tabes dorsalis or general paralysis of the insane.

Treatment consists of medical measures for the systemic disease. Splintage to prevent deformity or to relieve weight may be ordered e.g. a caliper or knee cage.

Physiotherapy to strengthen the musculature may be advised. In rare cases, arthrodesis of the joint may be performed.

(3) **Gonococcal arthritis** may be acute, affecting one large joint or many joints may be affected when the condition resembles rheumatoid arthritis. There is pain, stiffness and swelling of the joint. Eventually the articular cartilage is dissolved and ankylosis occurs.



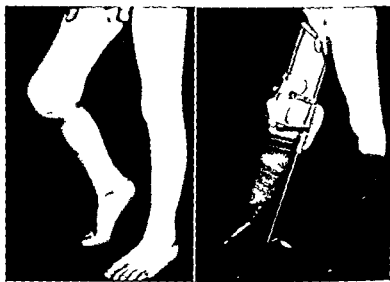

A Haemarthrosis of right knee with flexion contracture
B Same case wearing caliper after correction by traction on a Thomas' bed splint

Treatment consists of medical measures for the systemic disease. Splintage and physiotherapy may be ordered.

(4) **Haemophilia** is a hereditary sex-linked disease in which the clotting of blood is retarded. Extravasation of blood into a joint may follow a trivial injury. The knee is most commonly affected and becomes swollen, hot and painful. Flexion contracture may occur (Fig. 173).

Treatment consists of rest and splintage to the affected joint with correction of deformity where necessary. Physiotherapy is begun when haemorrhage has ceased, and splintage such as a caliper may be ordered to protect the joint (Fig. 173a and b).

CHAPTER XVI

OSTEO ARTHRITIS

Pathological changes Symptoms and signs Aims of treatment
Outline of treatment General treatment Local treatment Oper-
ative treatment Osteo arthritis of the spine Treatment Osteo
arthritis of the hip Treatment Conservative treatment Oper-
ative treatment Arthroplasty After treatment Osteo arthritis
of the knee Treatment

OSTEO ARTHRITIS is a degenerative condition affecting the joints of the middle aged and elderly. It is usually mono articular (i.e. affecting one joint) unlike rheumatoid arthritis, which affects many joints. In general osteo arthritic patients are otherwise healthy.

Pathological changes There is erosion and destruction of the articular cartilage with narrowing of the joint space. The joint surfaces become polished and ivory like, a process known as "churnation". Bone outgrowths called "osteophytes" appear at the articular margins, occasionally, loose bodies are found. The synovial membrane becomes thickened and presents shaggy outgrowths. In spite of these changes, ankylosis does not occur.

The cause of osteo arthritis may be a mechanical disturbance in a joint due to alteration in the shape of its articulating surfaces. This alteration may be due to an injury such as a fracture involving joint surfaces, in the case of the hip joint, it may be due to growth disturbances in childhood such as Perthes' disease or epiphyseal coxa vara, or to congenital dislocation of the hip.

In the absence of a specific cause of mechanical disturbance in a joint, osteo arthritis occurs simply from the wear and tear of life.

Predisposing causes include occupational strains (for example, osteo arthritis of the spine is often seen in miners) poor posture, poor musculature, obesity, and metabolic changes such as occur in women at the menopause.

Symptoms and signs There is gnawing pain in the affected joint, aggravated by changes of weather. Stiffness is worse after rest and tends to improve with activity. There

may be creaking and grating sounds in the joint, and the patient feels that the bones are being ground together. In the later stages, deformity may be present.

X rays show progressive diminution of the joint space, with osteophytic lipping and sclerosis.

The aims of treatment are —the relief of pain, the prevention or correction of deformity, and the preservation or restoration of the function of the joint. Treatment is determined by the following factors —(1) The stage of the disease, i.e. the amount of pain and disability suffered. (2) The age of the patient. (3) The physical and mental condition of the patient.

Outline of treatment *General treatment* consists of attention to the general health with removal of any predisposing cause, for example, the reduction of weight. Salicylates may be ordered for the relief of pain. The patient is advised to adopt a healthy regime of life, avoiding excesses in eating and drinking and though regular outdoor exercise is encouraged, fatigue should be avoided.

Local treatment is aimed at preserving a useful range of painless movement in the joint. The patient is examined as a whole so that predisposing factors can be eliminated. For example, a patient suffering from osteoarthritis of the spine may be found to have shortening of one leg. Compensation for this by raising the footwear may relieve the pain in the back.

Supports may be ordered to protect the joint and to prevent deformity by limiting movement or relieving weight. For example, a back support or a belt may be ordered in the case of the spine and a caliper or knee cage in the case of the knee.

Physiotherapy *Active exercises* are practised intensively to re-educate all muscle groups controlling the affected joint. Exercises may be non-weight bearing at first and gradually progress to full movements within the limits of pain. In addition to special exercises, general postural training and re-education in walking, is essential. Passive and forced movements are not given. Heat in all its forms is useful in relieving pain.

Cortisone injections are sometimes ordered, followed by active exercises.

Manipulations In selected cases, gentle manipulation under anaesthesia may be advised. It is followed by active

exercises, so that any movement gained is controlled by the musculature

Operative treatment This may be advised if the general health and mentality is good, and may be —(1) *ostectomy*, to correct deformity, (2) *arthrodesis*, to provide a stiff but stable and painless joint, (3) *arthroplasty*, to provide a movable and painless joint

Osteo arthritis of the spine

This condition is characterised by pain in the back, accompanied by gradually increasing stiffness and lumpy deformity

Treatment Early cases require general measures as already described. Physiotherapy is generally advised, with special emphasis on back raising exercises

Supports A plaster jacket may be applied as a temporary measure, and if pain is thereby relieved, it may be replaced by a strong corset or body belt, a belt of the Goldthwaite type similar to that shown in Fig 137, a Jones' spinal support, or some other type of spinal brace

Manipulation under anaesthesia may be advised, followed by active exercises

Operative treatment A spinal fusion may be performed if the disease is localised, e.g. following an old wedge fracture of a vertebra

Osteo arthritis of the hip-joint

This produces greater disability than osteo arthritis of any other joint. There is constant nagging pain and stiffness is a marked feature, though the flexion extension range of movement is often preserved. Eventually there may be flexion adduction deformity and apparent shortening of the limb

Treatment Early cases require treatment by general measures and physiotherapy as already described. In later cases, treatment may be conservative or operative

Conservative treatment usually consists of continued physiotherapy combined with some form of support for the hip, which may take the form of a flannel or elastoplast spica, a plaster spica, a block leather spica or strong corset with leg piece

Raising to the shoe on the affected side may be required to compensate for apparent shortening

Manipulation under anaesthesia may be advised, and is followed by active exercises

Operative treatment Various operations may be performed Those directed towards the correction of deformity include —(a) *Tenotomy of adductors*, (b) *obturator neurectomy* which cuts the nerve supply to the hip joint, (c) *ostectomy*

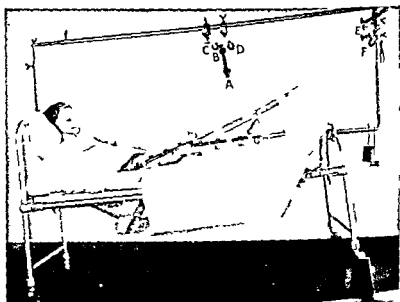

Fig 174

Shows the traction applied

Arthrodesis of the hip joint may be performed in those cases in which only one hip is affected It is followed by immobilisation in a double plaster spica

Arthroplasty of the hip is aimed at providing a movable but painless hip joint It may be one of two operations —(a) *Excision of the femoral head and neck* followed by traction and early movements This will be discussed later (b) *Cup arthroplasty*

Cup-arthroplasty In this operation a vitallium cup is placed in the acetabulum to contain the femoral head Movement of the cup in the acetabulum and of the femoral head in the cup provides a varying degree of movement at the hip joint

Though this operation has been largely superseded by acrylic head arthroplasty (in which the prosthesis is made of acrylic material) it may still be performed in selected cases. In both operations, the preparation and after care is similar, as described below.

Preparation. *General preparation* is required as for any other major operation, including skin preparation from the waist to the toes of the affected leg. A Thomas splint or half ring Hodgen's splint with Pearson knee flexion piece

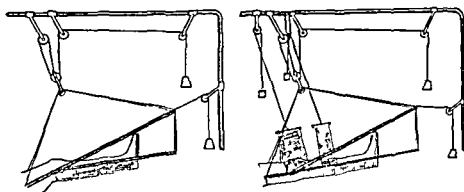

Fig. 175 A and B

Fig. A shows the method of arranging the cords, pulleys, and weights. Fig. B shows the method of applying internal rotation bandages, which are necessary in nearly every case after an arthroplasty of the hip. A crepe bandage is applied to the limb, either above or below the knee (or as in this case in both situations) passing from without inwards. The end is then rolled round a piece of wood of suitable size, and to this is attached a paper clip. A weighted cord is then tied to the paper clip and arranged over a pulley as shown.

is prepared. When measuring the thigh, make allowance for a large dressing over the hip. Below knee extensions are applied and covered with a towel, extensions extending from the upper thigh to just above the knee and having long ties will be required at the time of operation. The bed is fitted with a Balkan beam (Fig. 174) and is taken to the operating theatre ante room together with a tray containing the extensions and ready mentioned slings, cord, clips, pulleys and weights.

Application of traction. At the conclusion of the operation the splint is guided over the leg until the ring rests against the ischial tuberosity. Slings are placed beneath the limb and fastened with paper clips. A pad is placed below the head of the tibia and the limb is laid gently on to the slings. The

Raising to the shoe on the affected side may be required to compensate for apparent shortening

Manipulation under anaesthesia may be advised, and is followed by active exercises

Operative treatment Various operations may be performed Those directed towards the correction of deformity include — (1) *Tenotomy of adductors*, (2) *obturator neurectomy* which cuts the nerve supply to the hip joint, (3) *osteotomy*

Fig 174

Shows the traction applied

Arthrodesis of the hip joint may be performed in those cases in which only one hip is affected It is followed by immobilisation in a double plaster spica

Arthroplasty of the hip is aimed at providing a movable but painless hip joint It may be one of two operations — (a) *Excision* of the femoral head and neck followed by traction and early movements This will be discussed later (b) *Cup arthroplasty*

Cup arthroplasty In this operation a vitallium cup is placed in the acetabulum to contain the femoral head. Movement of the cup in the acetabulum and of the femoral head in the cup provides a varying degree of movement at the hip joint

post-operative care is given, blood transfusion will invariably be commenced in the operating theatre

Daily nursing care From the first, strict attention to the posture of the patient in bed as well as the position of the affected limb is of vital importance. Internal rotation or adduction of the limb must be prevented. The internal rotation sling must be kept taut and the extensions inspected daily. The

Fig 177

Modified Hamilton Russell traction with internal rotation bandage used after pseud arthrosis

patient is nursed in a semi recumbent position (Fig 174), but should lie flat on the back for short periods during the day to prevent flexion contracture at the hip

Breathing exercises and exercises for foot and for the sound leg are commenced the day after operation. At this stage the patient must be lifted on to a bedpan by a team of nurses, but as soon as he is judged to be well enough he is encouraged to raise himself and to do as much for himself as possible. The skin under the bed splint ring (Chapter XII) and all other pressure areas require attention.

The dressing is usually changed on the fourth day and on

below knee skin extensions are now fastened to the flexion piece the above knee extensions with long ties are then applied and fastened to the end of the splint (Fig 174) *Fixed traction* has now been applied to the limb, heavier traction can be exerted by raising the foot end of the bed (*balanced traction*) Two cords are now knotted on either side of the top of the bed splint and passed over the double pulley A shown in Fig 174 and fastened to the end of the splint holding it at the angle of flexion required Another cord is knotted around pulley B, passed back over pulley C over pulley D and finally over pulley E at the foot of the bed Sufficient weight is applied to allow the patient

Fig. 176

Student nurses should practise the application of traction in the classroom (In this instance skeletal traction is being demonstrated)

to lift the splinted limb easily — usually one two or three pounds depending on the weight of the patient The weighted cord attached to the end of the splint and passing over pulley F is simply to ease the pressure of the splint in the groin

Various modifications of this arrangement will be found The student nurse should study the particular method used in her hospital in the classroom and practise it on a colleague or on the skeleton before attempting it on a patient (Fig 176) The splinted limb is now suspended from the Balkin beam in the degree of flexion and abduction desired by the surgeon, as shown in Fig. 174 A sling or bandage to maintain internal rotation may also be ordered (Fig 175A and B)

The patient is then returned to the ward and the usual

weeks after the operation, and is worn continuously, even in bed. Daily nursing care is described in Chapter XI. Weight bearing in the caliper (Fig. 179) is gradually introduced at about the eighth or twelfth week following operation and a raising to the boot is always necessary to compensate for shortening (Page 215). The caliper is worn continuously for about six months but non weight bearing knee exercises are practised assiduously and when flexion of the knee and some degree of stability of the hip has been regained the caliper is gradually discarded.

Fig. 179
Bucket top caliper worn after pseud
arthrosis

Alternative methods of after treatment (1) About four weeks after operation the traction apparatus may be replaced by a plaster shell holding the limb in internal rotation. Some times the plaster shell is fitted with a roller skate and this is worn for abduction—adduction exercises on a sloping board.

(2) In some cases post operative fixation consists of a plaster spica holding the limb in abduction and internal rotation. This may be retained for about three weeks and is followed by roller skating exercises as already described.

the fifth day static muscular contractions of the muscles on the affected side are introduced. On the fourteenth day, the sutures are removed and active hip exercises are commenced. In about three weeks, the splint is removed and modified Russell traction set up (Fig. 177). This is relaxed for exercises, and to allow prone lying for gradually increasing periods each day. At this stage sorbo rubber extensions may be substituted for strapping.

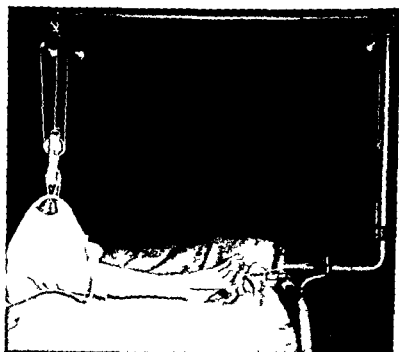

Fig. 178

Sorbo rubber extensions may be substituted for strapping ones (See also Chap. VI.) This picture also shows modified Hamilton Russell traction which is applied to the limb after the operation of pseudarthrosis.

(Figs. 178 and 157) Weight bearing is gradually introduced four weeks after operation and if all goes well the patient is discharged home after six weeks.

Pseud arthrosis Preparation, after treatment and daily nursing care is similar to that already described for right hemiarthroplasty except that at a point between the fourteenth and twentieth day modified Russell traction is applied (Fig. 177) and a cast is taken for a bucket top knee jointed caliper as described in Chapter IV. The caliper is fitted eight

CHAPTER XVII

RHEUMATOID ARTHRITIS

Pathological changes Symptoms and signs Aims of treatment
General treatment Local treatment Correction of flexion de-
formity of the hip joint Dame Agnes Hunt plan for Correction
of flexion deformity of the knee Foot deformities

RHEUMATOID arthritis is a painful and crippling condition of joints. It is commonest in early adult life, though it may appear at any age. In children, it is called "Still's disease". It is usually polyarticular, affecting many joints; more rarely, it is monoarticular, affecting one large joint. The cause is not clearly understood. A hereditary predisposition may be present.

Pathological changes There is cell infiltration of the synovial membrane, and a layer of granulation tissue called "pannus" spreads over the articular cartilage and destroys it. The bones become decalcified, the joint capsule thickened, and there is a strong tendency to subluxation or dislocation. Unlike osteoarthritis, ankylosis is common.

Symptoms and signs As a rule, the general health is not robust, and there is loss of weight and energy. The blood sedimentation rate is raised and anaemia may be present. The onset may be acute or subacute, with progressive stiffness and lameness, pain, swelling, thickening, local heat, and effusion into the joints. Pain and stiffness gradually increases, and joint after joint may become affected, a new joint flaring up as another settles down. Deformities may eventually become fixed by adhesions and muscle spasm, and later by bony fusion, with distortion or even dislocation of the joints.

The deformities most commonly seen are —*Upper limbs*—flexion of the elbow, palmar flexion of the wrist with ulnar deviation of the hand. *Lower limbs*—flexion and adduction of hip, flexion of the knees, and plantar flexion of the ankles (Fig 180A).

The extremities may be cold and blue, and there is localised sweating, the skin becomes thick and sallow and the nails

(3) Broomstick plasters are sometimes used (Fig 187) These are applied in abduction and internal rotation, and are followed by exercises as already described

Physiotherapy Supervised exercises and intensive re education is essential in all cases and are continued over a very long period

Osteo arthritis of the knee-joint

This is frequently seen in obese women especially at the menopause In early cases, treatment consists of general measures as before, with special regard to the treatment of predisposing causes such as obesity or flat feet Physiotherapy consists of the application of local heat and graduated exercises for the knee joint *Quadriceps drill* must be practised intensively Occasionally a supporting bandage is ordered

In later cases, conservative treatment may consist of some form of splintage, such as a plaster cylinder a knee cage, or a caliper Physiotherapy is continued Injections of cortisone or manipulation under anaesthesia may be advised, followed by active exercises

Operative treatment may be —(1) Removal of loose bodies
(2) Synovectomy (3) Arthrodesis of the knee joint

CHAPTER XVII

RHEUMATOID ARTHRITIS

Pathological changes Symptoms and signs Aims of treatment
General treatment Local treatment Correction of flexion de-
formity of the hip joint Dame Agnes Hunt plaster Correction
of flexion deformity of the knee Foot deformities

RHEUMATOID arthritis is a painful and crippling condition of joints. It is commonest in early adult life, though it may appear at any age. In children, it is called "Still's disease". It is usually polyarticular, affecting many joints, more rarely, it is monoarticular, affecting one large joint. The cause is not clearly understood. A hereditary predisposition may be present.

Pathological changes There is cell infiltration of the synovial membrane, and a layer of granulation tissue called "a pannus" spreads over the articular cartilage and destroys it. The bones become decalcified, the joint capsule thickened, and there is a strong tendency to subluxation or dislocation. Unlike osteoarthritis ankylosis is common.

Symptoms and signs As a rule, the general health is not robust, and there is loss of weight and energy. The blood sedimentation rate is raised and anaemia may be present. The onset may be acute or subacute, with progressive stiffness and lameness, pain, swelling, thickening, local heat, and effusion into the joints. Pain and stiffness gradually increases, and joint after joint may become affected, a new joint flaring up as another settles down. Deformities may eventually become fixed by adhesions and muscle spasm, and later by bony fusion, with distortion or even dislocation of the joints.

The deformities most commonly seen are —*Upper limbs*— flexion of the elbow, palmar flexion of the wrist with ulnar deviation of the hand. *Lower limbs*—flexion and adduction of hip, flexion of the knees and plantar flexion of the ankles (Fig. 180A).

The extremities may be cold and blue, and there is localised sweating. The skin becomes thick and sallow and the nails

(3) Broomstick plasters are sometimes used (Fig 187) These are applied in abduction and internal rotation, and are followed by exercises as already described

Physiotherapy Supervised exercises and intensive re education is essential in all cases and are continued over a very long period

Osteo arthritis of the knee-joint

This is frequently seen in obese women especially at the menopause In early cases treatment consists of general measures as before, with special regard to the treatment of predisposing causes, such as obesity or flat feet Physiotherapy consists of the application of local heat and graduated exercises for the knee joint *Quadriceps drill* must be practised intensively Occasionally a supporting bandage is ordered

In later cases, conservative treatment may consist of some form of splintage such as a plaster cylinder a knee cage or a caliper Physiotherapy is continued Injections of cortisone or manipulation under anaesthesia may be advised, followed by active exercises

Operative treatment may be —(1) Removal of loose bodies
(2) Synovectomy (3) Arthrodesis of the knee-joint

(2) *Local treatment* In the acute stage, splintage is applied to rest a painful joint and to prevent or correct deformity. Particular care must be taken to avoid subluxation of a joint, and the limbs must be handled gently but firmly. During the period of splintage non weight bearing exercises, with static muscular contractions are practised within the limits of pain. The possibility of ankylosis must be borne in mind and a nice balance maintained between rest and activity. The general health of the patient and the amount of pain and swelling will be the guide to the progress of the treatment.

Cortisone injections into joint cavities may be ordered in the hope of relieving pain and improving the range of movement.

Upper limbs A light plaster or metal cock up splint to the wrist may be ordered. The wrist is held in about 30° dorsal flexion, if the fingers are splinted they are held in slight flexion, the palmar arch must be maintained and subluxation of the metacarpophalangeal joints prevented. As the acute condition subsides the splintage is gradually discarded, and active movements are introduced. The patient must be constantly encouraged to maintain such movement as he has by using the hands as much as possible. The occupational therapist will encourage activities such as knitting, basket making or leather work, but the nurse must constantly encourage her patient to feed himself, to write and knit and to play games which involve the use of the hands.

Lower limbs Flexion deformity of the hips and knees constitutes a severe disability. Conservative measures to correct these deformities may be ordered if ankylosis has not occurred, otherwise operative procedures are employed when pain and swelling have been absent for about six months and the general health is good. The operation may be an osteotomy or an arthroplasty of the hip or an excision of the knee.

Correction of flexion deformity of the hip-joint (1) In early cases *fixation on a double-abduction frame with skin extensions* may be ordered for a short time but the possibility of early ankylosis must be borne in mind. If ordered frame fixation is applied and nursed as described in Chap. XI. Movements are commenced as soon as possible.

(2) *Dame Agnes Hunt plaster* This may be ordered in late cases where deformity is already established.

thickened and striated. There is generalised muscle atrophy with lassitude and inertia and the anxious expression denotes the distress of body and mind. X rays show decalcification of the bones of an affected joint, with progressive loss of joint space and eventually, ankylosis.

Aims of treatment To relieve pain, to prevent or correct deformity and to retain useful movement where possible.



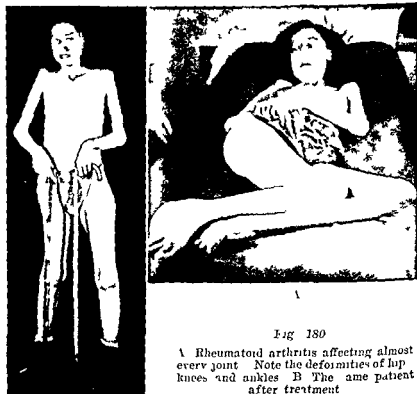

Fig. 180

A Rheumatoid arthritis affecting almost every joint. Note the deformities of the knees and ankles. B The same patient after treatment.

18

(1) *General treatment* is carried out on the advice of a physician. Rest is essential in the acute stage. *Aspirin* is valuable in the treatment of this condition and the administration of tonics, vitamins, gold salts and other substances may be ordered. *Cortisone* may be given in selected cases. Constipation is avoided, fluids are given freely and possible septic foci are investigated and treated. Warmth is an important factor, and a warm dry climate is ideal. Chronic sufferers may benefit from treatment at a medicinal spa.

Fig. 182

Turnbuckle plaster for correction of flexion contracture of the knee-joint (See text)

(2) *Thomas' bed splint* which is either bent at the knee or combined with a Pearson flexion attachment

(a) The Thomas' bed splint is bent at the level of the knee joint to the same degree of flexion as the knee. It is applied in the usual way, and the extensions tied. The splint is then gradually straightened a few degrees every second or third day until the extended position is reached. *The knee must not be allowed to become subluxated*, adequate support for the head of the tibia must be ensured.

(b) The Thomas' splint is applied in the usual way, with Pearson flexion knee piece attached at the level of the knee joint. The skin extensions are tied to the flexion piece, and this is gradually straightened until the extended position is reached.

Foot deformities are usually corrected by manipulation and plaster fixation. Operative treatment consists of stabilisation of the ankle or foot. Occasionally, gross deformity may warrant amputation of a limb.

Application A single plaster spica is applied with the sound hip and knee flexed at the right angle and the lumbar lordosis obliterated. The foot may or may not be included. The opposite limb is then fixed in a Thomas' bed splint with skin extensions in the usual way. At first, the splint is supported on pillows in the flexed position, then gradually lowered until it



Fig 181

Dame Agnes Hunt plaster for correction of flexion contracture of the hip (See text.)

rests on the bed. The flexion contracture of the splinted limb is thus gradually reduced (Fig 181).

In cases where both hips are affected, correction of one will be followed by application of a single spica. The opposite limb is then fixed in a Thomas' bed splint which is gradually lowered in the same way.

Correction of flexion deformity of the knee (1) *By corrective plasters* (a) *Wedge plaster* The knee is covered with a thick layer of felt and wool and the limb is immobilised in a plaster cast. When it has thoroughly set, the back of the plaster is split three-quarters of the way round at the line of the knee joint. The split is opened, pieces of cork are wedged in and gradually increased in size until the desired position has been reached. This method of correction is not without danger because the knee joint is hidden inside the plaster and may easily become dislocated. (b) *Turnbuckle plaster* The limb is covered with a thick layer of wool roll or with felt, and plaster is applied from the top of the thigh to just above the knee joint, and from just below the knee to the malleoli. The two halves are joined by a turnbuckle which is opened a few degrees each day and the knee is gradually brought into the extended position (Fig 182).

Treatment The aims of treatment are as follows — To relieve pain, to arrest the progress of the disease, to prevent deformity of the spine, and to maintain other joints in the best functional position should ankylosis occur.

General treatment Rest is essential in the active stage, and measures to improve the general health may be advised by a physician. These patients are subject to disorders of the eyes and skin.

Local treatment consists of —

- (1) Recumbency on a firm mattress with one flat pillow may be sufficient to prevent deformity in early cases.
- (2) Splintage to prevent or to correct deformity.
- (3) Physiotherapy, to improve the musculature, and to preserve movement where possible.
- (4) Deep X ray therapy.

Splintage A plaster bed is usually ordered though a frame may be used.

To restore the alignment of the spine by means of a plaster bed The plaster bed is made in the usual way while the patient lies in as good a position as can be obtained. A headpiece is usually included. When it is almost completed, two or three pieces of strip aluminium are incorporated down the length of the bed. It is then mounted on blocks in the usual way, except that the block beneath the shoulders is so constructed as to enable it to be gradually lowered. The patient is placed in the bed, and nursed as already described in Chap. X. A day or so is allowed for the patient to become reconciled to fixation, and hyperextension is commenced.

Method The patient is lifted out of the bed on to pillows. The bed is then split at the site of maximal deformity. It can be hyperextended the desired amount whilst its original form is still maintained by the aluminium strips. The block beneath the kyphos is lowered and the patient is replaced on the bed. Successive beds can be made until full correction is obtained. During the correction the possibility of complete ankylosis must be borne in mind, and the aim should be *restoration of the normal spinal curves*. It may be necessary to split the bed in two or more places (e.g. in both the lumbar and dorsal regions) in order to produce normal alignment of the spine. (Fig. 184.) Traction may be ordered if the hips are becoming involved.

SPONDYLITIS ANKYLOPOEIIICA

(Ankylosing spondylitis, Marie-Strumpell's disease)

Symptoms and signs Treatment Restoration of alignment of the spine by means of a plaster bed Physiotherapy Ambulatory splintage Operative treatment

THIS condition is characterised by a gradual ankylosis of the spine by deposits of bone in the ligaments. It occurs most commonly in males between the ages of twenty and thirty five. The individual is typically thin, sallow, dark haired and of a pleasant disposition. The cause is obscure.



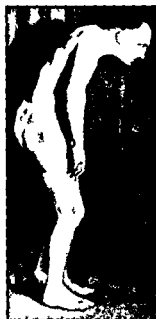

Fig. 183

Typical deformity of the spine in ankylosing spondylitis. In this case the hip joints are also affected.

Symptoms and signs There is general malaise with pain in the back, accompanied by gradually increasing stiffness and deformity. The deformity is characteristic and consists of an obliteration of all the normal spinal curves until the spine becomes C shaped when viewed from the side (Fig 183). The head is carried forwards, the shoulders are rounded, and the chest sunken. The intercostal articulations become involved so that the chest expansion is markedly limited, and breathing becomes abdominal in character. The hip joints may be affected and flexion deformity occurs. Other joints such as the knees and ankles may become involved. In the active stage

the blood sedimentation rate is raised.

Ray changes The earliest X ray signs are those of obliteration of the sacroiliac joints. In late cases the lumbar spine shows a type of fusion between the vertebral bodies known as "bambooning".

CHAPTER XIX

LUMBAGO AND SCIATICA

Definition Cause Sacro iliac strain Treatment Lumbo sacral strain Treatment Sciatic scoliosis Rupture of an intervertebral disc Clinical features Treatment Operative treatment

LUMBAGO is the name given to a pain in the lower back. Sciatica is the name given to a pain referred along the course of the sciatic nerve down the back of the leg and sometimes into the foot.

Pain in the lower back is a very common affliction, and may be due to a multitude of conditions. Many of these such as visceroptosis or gynaecological upsets in women, are outside the scope of the orthopaedic surgeon. Low back pain may be due to strain of the sacro iliac or lumbo sacral joints or of the muscles or ligaments surrounding them. Postural errors, poor musculature and congenital abnormalities of the lumbo sacral region are predisposing causes. The sacro iliac or lumbo-sacral joints may be the seat of osteo arthritic changes or of inflammatory disease such as tuberculosis. A careful examination is always made to exclude tuberculosis, which is insidious in onset and may simulate a simple strain. It is also borne in mind that ankylosing spondylitis is first manifest in the sacro iliac joints.

Sacro iliac strain *Clinical features* There is pain and tenderness referred to the sacro iliac joints, pain is aggravated by changing from sitting to standing and vice versa by turning in bed, and by compression of the pelvis between the surgeon's hands. The gait is careful movements of the spine are guarded, and there may be a list of the whole spine towards the unaffected side.

Treatment usually consists of a plaster jacket or strapping support. If this relieves the pain a supporting belt may be ordered similar to the one shown in Fig 137. The belt is gradually discarded as the symptoms subside. Exercises are generally ordered, and Novocain injection is sometimes advised. Operative fusion of the affected joint is sometimes performed in cases which do not respond to conservative treatment.

Physiotherapy (1) *Back raising exercises* The patient is usually removed from the bed daily for exercises for the spinal muscles, so that any correction gained can be maintained (2) *Breathing exercises* These are of vital importance in order to retain as much respiratory excursion as possible It is encouraging to the patient to measure the chest expansion If none can be gained, at least none should be lost (3) *General exercises* These are aimed at retaining as much movement as possible and improving the general musculature When weight bearing is resumed, postural training and reeducation in walking is introduced

Fig 184

Split plaster bed used in correction of spinal deformities due to ankylosing spondylitis In this case the bed is split in the cervical dorsal and lumbar regions

Ambulatory splintage is worn to prevent relapse and further deformity It may be —(1) A plaster jacket (2) A Jones spinal support (3) Any other type of spinal support

NB The support must be closely moulded so as to preserve the normal curves of the spine

Operative treatment is most commonly employed in the treatment of ankylosed hip joints when either a cup arthroplasty, or an excision of femoral head and neck is undertaken Osteotomy of the spine may be performed in cases in which ankylosis with deformity has taken place

backward displacement of the disc so that a nerve is subjected to pressure and friction and sciatica results. The fifth lumbar and first sacral nerves are most commonly affected.

Clinical features. There is sometimes a history of injury, often in the nature of a sudden strain while in the stooping position as in lifting a weight. The patient feels a sudden snap in the back, followed by a sharp pain in the lumbosacral region. Sciatica then develops either immediately or after a few days. There is a burning pain aggravated by sneezing and coughing and by turning in bed. Pain is referred down the back of the thigh and calf to the outer side of the ankle and the outer side of the sole of the foot and this may be accompanied by tingling and numbness. There is rigidity of the spine, loss of the normal lumbar lordosis and sciatic scoliosis may be present. Straight leg raising is limited and painful. In many cases the ankle jerk is absent.

X Rays may reveal no abnormality.

Lumbar puncture may reveal altered spinal pressure indicating a partial obstruction of the neural canal, a *myelogram* may be ordered, when opaque material is injected into the dural space, subsequent x rays may reveal an obstruction.

Treatment. Simple rest in bed may be sufficient in some cases. Traction by means of a weight and pulley is sometimes advised. A plaster jacket or spica may be ordered. A plaster jacket may be applied in head suspension, as shown in Fig. 14. Weight bearing in plaster is generally allowed after a few days. The plaster is worn for about three months and a supporting belt of the Goldthwaite type is prepared pending its removal. This may be worn for an indefinite period. Bed raising exercises are generally ordered.

Operative treatment. If the symptoms are not relieved by conservative means or if there is recurrence of symptoms operative treatment may be advised. This consists of a laminectomy and removal of the ruptured disc, with or without spinal fusion.

After treatment. Following laminectomy the patient is received on to a soft mattress and the usual post operative care is given. He is nursed in the side lying position, with one pillow under the head and another between the knees. It may be necessary to place a pillow under the uppermost arm and in

Lumbo-sacral strain *Clinical features* Pain and tenderness is referred to the lumbo sacral junction, and there is limitation of spinal movement in all directions

Treatment proceeds on the lines already described for sacro-iliac strain

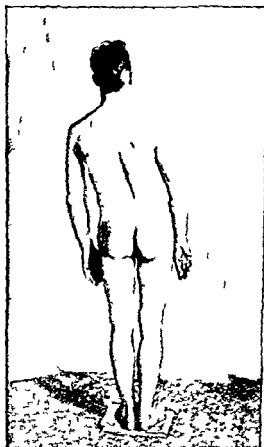

Fig. 185

Sciatic scoliosis with list of spine to the left (Watson Jones)

Sciatic scoliosis This deformity consists of a total list of the spine to one side (Fig. 185). It is the posture adopted by the patient in an effort to relieve sciatic pain which may be due to strains of the sacro-iliac or lumbo-sacral joints or of the muscles or ligaments or to irritation or compression of nerves by rupture of an intervertebral disc.

Rupture of an intervertebral disc occurs in young adults and is more common in men than women. There is lateral and

EPIPHYSAL LESIONS

Epiphysal coxa vara Symptoms and sign Aims of treatment Conservative treatment Frame fixation and skin traction Methods of maintaining internal rotation of the hip Nursing care Sliding bed traction Later treatment Operative treatment Little disease Symptoms and sign X-ray changes Treatment Splintage Convalescence Scheuermann's lesion Symptoms and signs Treatment Correction of deformity by means of hyperextended frame Nursing care Physiotherapy Application of a spinal support Later treatment Other epiphysal lesions Osgood Schlatter's disease Kohler's disease Becker's disease Freiberg's disease Kleinboch's disease

EPIPHYSITIS or osteochondritis is a non-inflammatory disturbance of the epiphysis occurring during the period of growth, i.e. in childhood. The cause is obscure.

EPIPHYSEAL COXA-VARA

(Slipped upper femoral epiphysis)

This is a separation of the upper femoral epiphysis occurring mostly in boys aged ten to seventeen years. They are often of the obese type. The condition may be unilateral or bilateral.

Symptoms and signs There is seldom any impairment of the general health. A history of previous injury such as a fall or blow is not uncommon. The onset is gradual with fatigue on slight exertion accompanied by a limp. Pain is present in the hip joint or referred to the knee. Later, the limb is turned outwards and there is a waddling gait. On examination the hip is found to be held in external rotation and adduction and the femur passes into external rotation as the hip is flexed. There may be muscle spasm and internal rotation and abduction is limited or absent. Late cases may show flexion contracture of the hip, and real or apparent shortening.

X-ray changes Antero-postero and lateral views of both hips are required. (1) X-rays in the very early or 'preslipping' stage show increased density and fluffiness of the epiphysis. (2) Once separation has occurred, the femoral head may be

the small of the back and sand bags or pillows may be required to support the feet. The patient is turned carefully from side to side every two hours during the first week, though this regime may vary with the individual surgeon. Great care must be taken to avoid strain on the spine when giving a bed pan, a pillow is placed under the back and the patient is rolled, rather than lifted on to the bedpan. After a week a limited period of lying face downwards or on the back is allowed. Deep breathing exercises are commenced at once and leg exercises as soon as the patient is well enough to co-operate. After the first day or two the patient is usually willing and able to feed himself but he is not allowed to sit up without assistance for the first two weeks. Sitting with the knees flexed over the edge of the bed is gradually introduced, but the long sitting position (i.e. with the knees straight) is strictly forbidden. If all goes well weight bearing is permitted in four weeks. Exercises and postural training are continued, and a supporting belt or corset may be ordered. Patients are advised to avoid heavy lifting whilst in the stooping position for at least six months.

Rupture of the intervertebral disc in the cervical region of the spine. This causes similar symptoms to those already mentioned but they are referable to the upper limbs.

Treatment proceeds on the lines already described. If laminectomy is performed, the nursing care remains the same except that during the first few weeks special care is necessary when turning the patient the head should be steadied by one person throughout the procedure. A supporting collar is sometimes ordered in the later stages of treatment.

After spinal fusion the patient is nursed in a plaster bed for about three months as described in Chapter X. A plaster jacket is then applied and gradual weight bearing commenced. The jacket is worn for a further six weeks and exercises to strengthen the spinal muscles are commenced. Later, a supporting belt may be ordered.

CHAPTER XX

EPIPHYSAL LESIONS

Epiphyseal coxa vara. Symptom and sign. Aim of treatment. Conservative treatment. Frame fixation and skin traction. Methods of maintaining internal rotation of the hip. Nursing care. Sliding bed traction. Later treatment. Operative treatment. Perthe's disease. Symptoms and signs. X-ray change. Treatment. Splintage. Convalescence. Scheuermann's disease. Symptom and signs. Treatment. Correction of deformity by means of hyper-extended frame. Nursing care. Physiotherapy. Application of a spinal support. Later treatment. Other epiphysal lesions. Osgood Schlatter's disease. Kohler's disease. Sever's disease. Freiberg's disease. Kleinboch's disease.

EPIPHYSITIS or osteochondritis is a non-inflammatory disturbance of the epiphysis occurring during the period of growth, i.e. in childhood. The cause is obscure.

EPIPHYSEAL COXA-VARA

(Slipped upper femoral epiphysis)

This is a separation of the upper femoral epiphysis occurring mostly in boys aged ten to seventeen years. They are often of the obese type. The condition may be unilateral or bilateral.

Symptoms and signs. There is seldom any impairment of the general health. A history of previous injury such as a fall or blow is not uncommon. The onset is gradual, with fatigue on slight exertion, accompanied by a limp. Pain is present in the hip joint or referred to the knee. Later, the limb is turned outwards and there is a waddling gait. On examination the hip is found to be held in external rotation and adduction and the femur passes into external rotation as the hip is flexed. There may be muscle spasm, and internal rotation and abduction is limited or absent. Late cases may show flexion contracture of the hip and real or apparent shortening.

X-ray changes. Antero-postero and lateral views of both hips are required. (1) X-rays in the very early or "preslipping" stage show increased density and fluffiness of the epiphysis. (2) Once separation has occurred, the femoral head may be

rotated until its lower and posterior borders are displaced backwards and downwards (3) In advanced cases the articular surface of the femoral head is displaced inwards, backwards and downwards, and the head may lie loose in the acetabulum

Aims of treatment To replace the displaced epiphysis, to maintain reduction until fusion takes place and to retain the function of the joint

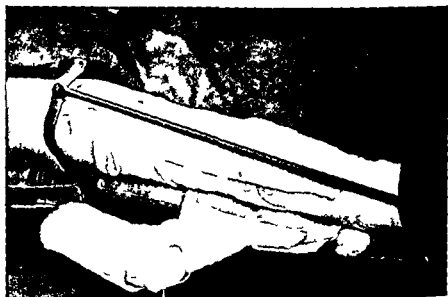

Fig 186

Method of applying strapping to maintain internal rotation at the hip joint. A thick pad of wool is placed over the knee before bandaging

Treatment is determined by the following factors —

(a) The *degree* of separation (b) The *duration* of the separation. It may be conservative or operative

Conservative treatment

(1) Manipulative reduction followed by frame or plaster fixation in the desired position

(2) Frame fixation with skin traction

(3) Sliding bed combined with frame fixation and skin traction

Frame fixation and skin traction This is applied and nursed exactly as described for tuberculosis of the hip joint (Chap. XI) with the following additions

The position of the limb is decided by the surgeon. It is

usually abduction and internal rotation. Abduction is maintained by the frame itself but internal rotation must be secured and maintained by the following means:

Bandaging. In mild cases this may be sufficient. A thick pad of wool is placed over the knee, and bandaging is commenced from without inwards and must be tight enough to maintain internal rotation at all times.

Strapping. Take a piece of Holland or other adhesive strapping of sufficient width to extend two to three inches

Fig. 18

Patient immobilized on abduction frame with sliding bed traction and internal rotation strapping. The skin extensions are tied to the fixed part of the elevated foot end of the bed. Very heavy traction can be applied by this method. Note that in this case the frame is ill fitting. It is too long in the leg and the knock knee bars do not lie in the long axis of the limb.

above and below the knee joint. Lay it on the outer side of the knee cutting a hole for the patella and carry it around and underneath the knee, as shown in Fig. 186. The free end is then stitched to a bandage which is continued round the knock knee bar of the frame in the usual way or stitched to a bandage or piece of ticking which is tied to the knock knee bar of the opposite side of the frame as shown in Fig. 187. Alternatively, it may be attached to a cord carrying a weight which runs over a pulley fixed to the opposite side of the bed.

Nursing care. The daily care is as already described.

rotated until its lower and posterior borders are displaced backwards and downwards (3) In advanced cases, the articular surface of the femoral head is displaced inwards, backwards and downwards, and the head may lie loose in the acetabulum

Aims of treatment To replace the displaced epiphysis, to maintain reduction until fusion takes place, and to retain the function of the joint



Fig 186

Method of applying strapping to maintain internal rotation at the hip joint A thick pad of wool is placed over the knee before bandaging

Treatment is determined by the following factors —

(a) The *degree* of separation (b) The *duration* of the separation It may be conservative or operative

Conservative treatment

(1) Manipulative reduction followed by frame or plaster fixation in the desired position

(2) Frame fixation with skin traction

(3) Sliding bed combined with frame fixation and skin traction

Frame fixation and skin traction This is applied and nursed exactly as described for tuberculosis of the hip joint (Chap XI) with the following additions

The position of the limb is decided by the surgeon It is

usually abduction and internal rotation. Abduction is maintained by the frame itself, but internal rotation must be secured and maintained by the following means:

Bandaging. In mild cases this may be sufficient. A thick pad of wool is placed over the knee and bandaging is commenced from without inwards and must be tight enough to maintain internal rotation *at all times*.

Strapping. Take a piece of Holland or other adhesive strapping of sufficient width to extend two to three inches

Fig. 18

Patient immobilised on abduction frame with sliding bed traction and internal rotation strapping. The skin extensions are tied to the fixed part of the elevated foot end of the bed. Very heavy traction can be applied by this method. Note that in this case the frame is ill fitting. It is too long in the leg and the knock knee bars do not lie in the long axis of the limb.

above and below the knee joint. Lay it on the outer side of the knee cutting a hole for the patella and carry it around and underneath the knee as shown in Fig. 186. The free end is then stitched to a bandage which is continued round the knock knee bar of the frame in the usual way, or stitched to a bandage or piece of ticking which is tied to the knock knee bar of the opposite side of the frame, as shown in Fig. 187. Alternatively, it may be attached to a cord carrying a weight which runs over a pulley fixed to the opposite side of the bed.

Nursing care. The daily care is as already described.

In addition, special attention must be paid to the following points —

(1) Be sure that the corrective bandaging or strapping is in fact maintaining internal rotation at the hip joint not merely exerting strain on the knee joint and producing a knock knee deformity

(2) Though bandaging and strapping must necessarily be tight it must not be allowed to interfere with the blood or nerve supply to the foot. The external popliteal nerve is very liable to become pressed upon where it winds round the neck of the fibula. The foot must be inspected at frequent intervals and no complaint of pain, tingling numbness or inability to dorsiflex the foot must be ignored. Should it occur, corrective bandaging must be adjusted at once whilst an assistant steadies the limb in the desired position.

N.B. The sound hip is examined from time to time as the epiphysis on that side may slip, even during immobilisation.

Sliding bed traction This is usually combined with frame fixation, skin traction and corrective bandaging or strapping as already described. The frame is tied to the sliding portion of the bed, but the extensions are tied to the fixed part so that strong traction is obtained (Fig 187)

Later treatment Fixation and traction is continued until reduction and fusion of the epiphysis has taken place. Exercises for the general musculature and those which encourage internal rotation and abduction of the hip joints are commenced and weight bearing is gradually introduced.

Operative treatment may consist of the following —

(1) *Reduction and internal fixation*

(a) Manipulation and insertion of a Smith Petersen pin, or (b) Open reduction and insertion of a Smith Petersen pin. Weight-bearing is not allowed until fusion of the epiphysis has occurred, and it is usual to remove the pin at some later date.

(2) *Osteotomy* may be advised in those cases in which fusion has occurred in deformed position.

(3) *Arthrodesis* of the hip joint may be performed in those cases in which arthritis has supervened as when interference with the blood supply has produced aseptic necrosis of the femoral head.

PERTHES' DISEASE

(Legge-Calve Perthes' disease, pseudo coxalgia)

This is an affection of the upper femoral epiphysis occurring mostly in boys between the ages of five and ten years. It may be unilateral or bilateral, and is characterised by certain changes in the femoral head and neck. It is thought that these changes are due to impairment of the blood supply to the femoral head, and that this may be of traumatic, infective, or endocrine origin. It has been noted that Perthes' disease may occur following forcible manipulation of a congenital dislocation of the hip joint.

Symptoms and signs The general health and vigour is unimpaired. A limp is usually the first thing to be noticed and is of a carefree 'stomping' nature, as opposed to the painful hesitant limp which occurs in tuberculosis of the hip joint. Pain is not a marked symptom though it is usually present in some degree and may be referred to the knee. On examination, there will be limitation of *abduction and internal rotation*, as opposed to tuberculosis of the hip joint in which there is limitation of *all* movements. In addition, pain and muscle spasm is never so marked. In cases of very long standing, there may be flexion contracture of the hip joint.

X-ray changes Serial X rays of a typical case of Perthes' disease will show three stages — (1) Sclerosis (2) Fragmentation and mushrooming (3) Recalcification and healing. The three stages merge gradually into each other, and the whole disease process, from the time of onset to complete recalcification, is thought to occupy from two to three years. Most cases are treated in hospital for at least two years.

Stage 1 Sclerosis In early Perthes' disease the femoral head will be of *increased density* in the X ray film. This is due to the impairment of the blood supply with local death of the head. In bone local death is spoken of as "sclerosis" or 'avascular necrosis'. There may be flattening and broadening of the femoral head, and, sometimes changes in the neck and acetabulum. *Coxa vara* (decrease in the angle between femoral neck and shaft) is almost always present in some degree.

Stage 2 Fragmentation and mushrooming As the blood supply begins to be re-established, islands of rarefaction appear in the dense bone giving it a moth eaten appearance. If weight

is borne on the femoral head gross flattening and distortion will occur which is aptly named 'mushrooming'

Stage 3 *Recalcification and healing* The blood supply is re-established and the areas of rarefaction and sclerosis are gradually replaced by normal bone

Treatment This is aimed at the prevention or correction of deformity, and the preservation of the normal contours and function of the hip joint. This is achieved by the prevention of weight bearing and by the relief of pressure on the femoral head by muscle pull

The general health must be kept at a high level. As the period of hospitalization is long an open air life and continued education in the company of other children is obviously desirable. Treatment varies according to the X ray signs and the surgeon's wishes. Frequent X rays are taken so that the progress of the disease can be closely watched

Recumbency Some surgeons maintain that to keep the child off his feet is sufficient but as the period of recumbency must necessarily be uninterrupted and prolonged in any case some form of splintage is usually ordered

Splintage (1) *Jones double abduction frame*, skin extensions. The application and nursing care is exactly the same as that already described for tuberculosis of the hip joint in Chap XI. The degree of abduction is decided by the surgeon. Frame fixation is usually continued until revascularisation of the femoral head is established (generally eighteen months to two years) when the patient is either allowed free in bed with the legs supported on pillows or some less stringent form of fixation is substituted for the frame

(2) *Pugh's traction*. This is applied and nursed as already described in Chap XI

(3) *Bromstick plasters*. These are occasionally ordered in those cases in which the femoral head has commenced to "flow" out of the acetabulum. They are applied in full abduction and internal rotation and it is thought that the re-calcifying femoral head is moulded by the movement of the pelvis on the femora as the patient sits up (Fig 188). The nursing care has already been described in Chap XI. special care is necessary with regard to the prevention of deformity. Some laxity of the knee joints is certain to occur due to stretching of the hamstrings

and the position of internal rotation predisposes the knee to genu valgum owing to the constant pressure of the plaster on its outer side. Quadriceps drill should be practised throughout. Scoliosis must be guarded against and the patient should spend at least half the day in the prone position (Fig 161). Back raising exercises are practised intensively.

Convalescence When recalcification of the femoral head is complete, all splintage is removed and the child allowed to kick free in bed with a pillow under the knees to prevent

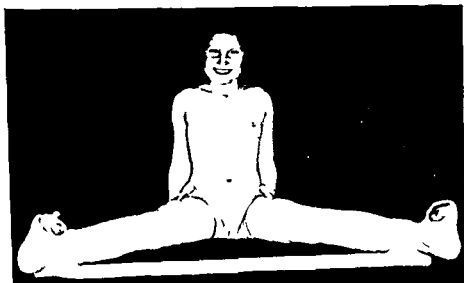

Fig 188

Broom tick plasters applied in full abduction and internal rotation. Note that in this illustration the knees appear to be in full extension—they are in fact held in 5° of flexion.

hyperextension. Non weight bearing exercises for all muscle groups are practised but kneeling or standing is strictly forbidden. When the musculature is good and the bone texture of the femoral head is normal, weight bearing is gradually introduced. A caliper is occasionally ordered or, a Thomas patten ended caliper with crutches and patten on the sound side as described in Chapter XII, Fig 172. Correct balance is first taught followed by reeducation in walking. Exercises and games are continued throughout. In early cases prolonged fixation and traction followed by reeducation usually produces a very satisfactory end result. Even in cases where treatment has been instituted very late a good functional result is to be

expected. If, however, there is gross flattening and distortion of the femoral head with disorganisation of the joint surfaces, arthritic changes will almost certainly supervene in later life, giving rise to such pain and stiffness as to necessitate arthrodesis or arthroplasty of the hip.



Fig. 189
Adolescent Kyphosis
(Same case as Figs. 190
and 191)

SCHEUERMANN'S DISEASE (Adolescent Kyphosis)

This is an osteochondritis of the spine, occurring in children aged twelve to sixteen years.

Predisposing causes (a) Poor general musculature (b) Poor posture (c) Rapid growth

Symptoms and signs The onset is insidious, with fatigue, pain in the back and gradually increasing kyphosis. The patient is often tall for his age and of the type of whom it is said 'that he is outgrowing his strength.' The lower dorsal spine is the commonest site of the disease and there may be a localised kyphosis in this region. The shoulders are rounded and the pectoral muscles may be contracted, with a flat chest and a poking chin. The hamstrings are frequently found to be tight.

A ray examination reveals wedging of the affected vertebrae and sclerosis of the epiphyses.

Treatment This is aimed at the restoration of the normal contours and function of the spine. In mild cases recumbency on a firm mattress and spinal exercises may be all the treatment necessary. In more severe cases treatment consists of hyperextension of the spine on a straight frame followed by a spinal support and re-education of the general and spinal musculature. The general health receives attention.

Splintage A straight frame with a saddle and straight or sunken head piece. Alternatively a plaster bed may be used as described for ankylosing spondylitis (Chap. XVIII).

The preparation of the patient and the frame, and the method of immobilisation is as already described for tuberculosis of the spine in Chap. X.

Hyperextension of the frame After a few days, when the patient has become accustomed to frame fixation, he is turned and the frame is marked opposite to the point of maximal deformity. It is then sent to the splint maker and hyperextended to the degree ordered e.g. 10°. The patient is refixed on the frame in the usual way, and it will now be necessary to support the frame on blocks, placed under the shoulders, the hips and the knees. The frame is then further hyper-



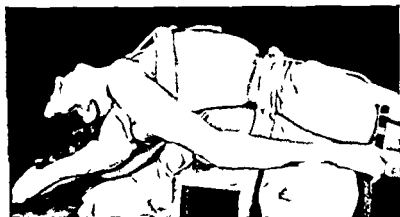

Fig. 190

Dorsal kyphosis due to Scheuermann's disease, corrected by means of a hyperextended frame (Same case as Figs 189 and 191) The frame is hyperextended opposite to the apex of the kyphosis.

extended every few days until there is clinical and radiographic evidence of correction of the deformity. Fixation in hyperextension is usually continued for about three to six months (Fig. 190).

Nursing care This is already described in Chap. X. The following points should be noted —

(1) *General care* As a rule these patients are phlegmatic children and tolerate their treatment well. Occasionally, however, sedatives are needed in the early stages and abdominal upsets may occur due to the altered position.

(2) *Care of splintage* The frame must be supported on blocks so that the headpiece does not touch the bed. Unless the

blocks are very substantial and are grooved to fit the frame, the patient feels that his position in bed is precarious and unsafe. It is therefore advisable to pack the spaces between the blocks with hard pillows. These also prevent the frame yielding to the patient's weight, and add to his comfort by preventing draughts.

Arm pillows must not be used if the pectoral muscles are tight. A pillow under the head may or may not be allowed according to the individual case.

Physiotherapy If the deformity is severe and the musculature feeble, it may be thought advisable to continue immobilisation for a month or so before exercises are commenced. In the majority of cases, however, and certainly in those in which deformity is not pronounced and the musculature is reasonably good daily exercises off the frame are advised. Good results are achieved by this method, as the muscular development then keeps pace with correction of the spinal deformity, and muscle wasting from disuse is avoided.

Method The patient is lifted to the side of the bed and pillows are arranged so that the hyperextended position of the spine is not lost. He is then lifted "en masse" from the frame on to the pillows. In this position he is given breathing, abdominal, and leg exercises. He is then turned on to his face (still maintaining hyperextension of the spine) and given back-rising exercises, as well as those designed to strengthen the gluteal muscles. In addition head, arm and foot exercises are given so that the entire musculature is developed. Special stress is laid on re-education of the erector spinae and the patient is taught postural control so far as is possible whilst lying in bed.

Application of a spinal support This is fitted as described in Chap. X and the skin is treated in the same way. Special attention must be paid to the following points —

(1) There must be sufficient hyperextension of the spine at the level of deformity to ensure its continued correction.

(2) The support must not be so moulded in the lumbar region as to produce an exaggeration of the normal curve.

At the first application it may be impossible to fit the support closely in this region without producing a lordosis. This must be avoided at all costs. Provided sufficient hyperextension

occurs at the level of deformity, no harm will be done even if the support does not conform closely to the lumbar spine. Once weight bearing, general postural training, and further re-education of the abdominal muscles is instituted it will be found that the lumbar spine will adjust itself to the support without exaggerating its curve, and the normal alignment of the spine is preserved. A plaster jacket may be used instead of a spinal support.

Later treatment. *Physiotherapy* is continued and general postural training and re-education in walking is essential. The development of pride in the appearance is a great asset.

On discharge the patient must thoroughly understand the necessity for the continuation of exercise over a long period. Games and activities which improve the general posture, e.g., dancing, should be encouraged. When full healing of the affected epiphyses has occurred the support is gradually discarded.

OTHER EPIPHYSEAL LESIONS

Osgood Schlatter's disease

This is a separation of the epiphysis of the tibial tubercle occurring mostly in boys in the ten to fifteen age group. It is nearly always associated with trauma or over exertion. There is pain and difficulty in walking with oedema and local tenderness referred to the tibial tubercle. X rays show separation and fragmentation of this epiphysis.

Treatment. A plaster cylinder, Quadriceps drill and weight bearing in the cylinder is gradually introduced. The plaster cylinder is removed when healing is complete and graduated exercises commenced. Full flexion of the knee is not allowed for about five weeks.



Fig. 131

Same patient as shown in Figs. 129 and 130 wearing spinal support

Köhler's disease

This is an osteochondritis of the tarsal scaphoid, and occurs mostly in boys of the five to ten age group. There is pain in the foot, exaggerated by weight bearing, with swelling and tenderness over the tarsal scaphoid. A limp is present and weight is borne on the outer border of the foot. X rays show a sclerosed scaphoid which looks like a sixpence on edge.

Treatment A walking plaster until recalcification occurs, followed by foot exercises and re-education in walking. The heel of the shoe may be raised on the inner side. Possible septic foci are investigated and treated.

Sever's disease

This is an osteochondritis of the epiphysis of the calcaneum. It is of gradual onset, and occurs in the five to ten age group. There is pain in the heel on weight bearing which is exaggerated by exercise and by wearing low heeled shoes. A limp is present and the patient walks with short steps avoiding putting the heel to the ground. X rays show irregularity of the epiphysis of the calcaneum.

Treatment A walking plaster until recalcification takes place usually four to six weeks followed by exercises and re-education in walking. A piece of sorbo rubber may then be worn in the heel of the shoe.

Friberg's disease

This is an osteochondritis of the head of the second metatarsal and occurs in adolescents. There is pain, swelling, difficulty in walking and local tenderness over the second metatarsal head. X rays show irregularity of this epiphysis.

Treatment A plaster slipper or walking plaster until recalcification occurs followed by foot exercises. A metatarsal bar to the shoe or an insole with bar or button may be ordered.

Operative treatment consists of removal of the metatarsal head.

Keinboch's disease

This is an osteochondritis of the carpal semilunar, it occurs in adolescents and is often associated with trauma. There is aching pain, swelling, loss of function of the hand, and local tenderness on pressure. X rays show increased density and irregularity of the epiphysis.

Treatment Plaster fixation in the optimum position for two to six months or until recalcification has occurred. This is combined with finger exercises and free use of the hand. Resulting osteoarthritis may later necessitate arthrodesis of the wrist.

Kohler's disease

This is an osteochondritis of the tarsal scaphoid, and occurs mostly in boys of the five to ten age group. There is pain in the foot, exaggerated by weight bearing with swelling and tenderness over the tarsal scaphoid. A limp is present and weight is borne on the outer border of the foot. X rays show a sclerosed scaphoid which looks like a sixpence on edge.

Treatment A walking plaster until recalcification occurs, followed by foot exercises and re education in walking. The heel of the shoe may be raised on the inner side. Possible septic foci are investigated and treated.

Sever's disease

This is an osteochondritis of the epiphysis of the calcaneum. It is of gradual onset and occurs in the five to ten age group. There is pain in the heel on weight bearing which is exaggerated by exercise and by wearing low heeled shoes. A limp is present and the patient walks with short steps avoiding putting the heel to the ground. X rays show irregularity of the epiphysis of the calcaneum.

Treatment A walking plaster until recalcification takes place usually four to six weeks followed by exercises and re education in walking. A piece of sorbo rubber may then be worn in the heel of the shoe.

Friberg's disease

This is an osteochondritis of the head of the second metatarsal and occurs in adolescents. There is pain swelling difficulty in walking and local tenderness over the second metatarsal head. X rays show irregularity of this epiphysis.

Treatment A plaster slipper or walking plaster until recalcification occurs, followed by foot exercises. A metatarsal bar to the shoe or an insole with bar or button may be ordered.

Operative treatment consists of removal of the metatarsal head.

Skeletal deformities *The skull* is broadened, the forehead is square, broad and bossy, and the fontanelles are late in closing.

The thorax There is enlargement of the costochondral junctions, producing the so called "rickety rosary." The ribs bend with respiration and a "pigeon chest" may be present, especially if there is also kyphotic deformity of the spine.

The lower ribs may be sucked in, forming a groove known as "Harrison's sulcus."

The spine Kyphosis is the most common deformity, though scoliosis is sometimes seen.



Fig. 192
Rachitic tibial bow leg



Fig. 193
Rachitic knock knee
Note the pot belly and
enlargement of the epiphyses

The femur The normal forward and outward bowing becomes exaggerated. The femoral neck yields to weight bearing producing coxa vara.

The tibia is bent forwards and outwards. Bowing of both femur and tibia may be present producing genu varum (bow leg) (Fig. 79) or bowing may be confined to the tibia only, when it is spoken of as "tibial bow leg" (Fig. 192). On the other hand genu valgum (knock knee) may be present (Fig. 193), or the deformities may be combined (i.e. knock knee on one side and bow leg on the other) in a child who has been carried on his mother's arm (Fig. 194). In addition there is broadening

CHAPTER XVI

RICKETS

Pathology	Symptoms and signs	Skeletal deformities	Treat
ment.	Preventive measures	Medical treatment	Orthopaedic
	treatment	Operative treatment	

RICKETS is a deficiency disease of childhood. It is due to lack of Vitamin D either because of inadequate diet or insufficient sunlight. It is characterised by skeletal deformities, which are however only one aspect of a general constitutional disorder. At one time it was common in industrial areas, but since the introduction of cod liver oil for children in 1917, rickets in its active state is rarely seen though many children may pass through a mild attack.

Vitamin D is found in cod liver oil and in certain fatty food stuffs. It is also manufactured in the skin by the action of ultra violet rays, as found in sunlight. Its role is to promote the absorption of fats from the alimentary tract, and thereby facilitate the absorption of calcium salts. When this process is disturbed, bone formation is impaired. The orderly replacement of cartilage by bone in the epiphysis is upset, with the result that this region becomes expanded and the bone formed is soft and pliable. Under the stress of weight bearing and muscular activity the bones become bent and curved and the whole skeleton may become stunted.

Symptoms and signs. The child is usually between the ages of six months and two years. thereafter activity of the disease ceases but the effects on the skeleton may be permanent. The child may appear well nourished and in fact is often heavy, flabby and pale. He is disinclined to move or be moved and standing and walking is attempted late. Dentition is delayed. Recurrent bronchitis and diarrhoea is common and there may be nervous symptoms such as convulsions. There is excessive sweating of the head and upper part of the body with disturbed sleep and fretfulness. In severe cases muscle wasting and muscle weakness is marked. The glands and spleen may be enlarged and micemur may be present.

Ironclatis or anaemia will be carried out according to the instructions of the physician

Orthopaedic treatment is aimed at the prevention or correction of deformity

Mild cases with little or no deformity require just sufficient splintage to prevent the child sitting up or standing. An ordinary "restrainer" may be used in conjunction with either metal or plaster gutter splints for the lower limbs. These are removed several times daily for treatment of pressure points and for gentle exercises to preserve the musculature.

Severe cases, in which the bones are still soft but there is established deformity are treated according to the part affected

Deformity of the spine requires immobilisation on a Thomas' straight frame or a plaster bed. The application and care is already described in Chap X.

Deformity of the pelvis may necessitate a Jones' abduction frame with skin traction.

In most cases deformity of the lower limbs presents the greatest problem.

Knock knee or *bowl leg* may be treated by the following means

(a) Gradual correction by manipulation and plaster fixation, or by wedged plasters

(b) Thomas' bedsplint with skin extensions plus corrective bandaging over pads of felt as described in Chap X. Gentle exercises are commenced as soon as possible. Weight bearing is resumed when activity of the disease has ceased.

Operative treatment may be undertaken when the bones are no longer soft and deformities have become fixed.

(1) *Osteoclasis* The bone is fractured at the point of maximal deformity either manually or by using an osteoclaster. The limb is then fixed in plaster until union is sound.

(2) *Osteotomy* may be performed for correction of deformity.

of the epiphyses, especially of the lower ends of the radius and tibia

The *pelvis* assumed a trefoil shape it is flattened and its diameter is lost This may prove a serious obstacle to child bearing in later life

X rays during the active stage show broadening and blurring of the epiphyses Later, the bone ends are broadened and have a scooped out appearance and deformities such as coxa vara may be evident



Fig 194

The result of untreated rickets
Right leg—genu varum Left
leg—genu valgum

The typical appearance of the rachitic child has been summarised as follows —The brow of a philosopher the chest of a pigeon, the legs of a grand piano and the belly of a poisoned pup

Treatment *Preventive measures* include breast feeding, followed by a full adequate diet, rich in those foods containing Vitamin D especially milk and butter The administration of cod liver oil should be continued at least until the age of three years, and the growing child should be exposed to fresh air and sunlight Treatment of the established condition is both *medical and orthopaedic*

Medical treatment is aimed at restoring the Vitamin D content and arresting the disease

(1) *Rest* is essential during the active stage sitting up, crawling or walking is not allowed

(2) *The diet* will be as ordered by the physician, and will be rich in those foods containing Vitamin D

(3) *Sunlight* either real or artificial, will be given in carefully graduated doses

(4) *Cod liver oil* or halibut liver oil will be given on the advice of the physician Other preparations may be ordered

(5) *Treatment of other manifestations of the disease* eg

tracheitis or anaemia will be carried out according to the instructions of the physician

Orthopaedic treatment is aimed at the prevention or correction of deformity

Mild cases, with little or no deformity require just sufficient splintage to prevent the child sitting up or standing. An ordinary 'restrainer' may be used in conjunction with either metal or plaster gutter splints for the lower limbs. These are removed several times daily for treatment of pressure points and for gentle exercises to preserve the musculature

Severe cases, in which the bones are still soft but there is established deformity are treated according to the part affected

Deformity of the spine requires immobilisation on a Thomas' straight frame or a plaster bed. The application and care is already described in Chap. X

Deformity of the pelvis may necessitate a Jones abduction frame with skin traction

In most cases, deformity of the lower limbs presents the greatest problem

Knock knee or *bow leg* may be treated by the following means

(a) Gradual correction by manipulation and plaster fixation, or by wedged plasters

(b) Thomas' bedsplint with skin extensions plus corrective bandaging over pads of felt as described in Chap. X. Gentle exercises are commenced as soon as possible. Weight bearing is resumed when activity of the disease has ceased

Operative treatment may be undertaken when the bones are no longer soft and deformities have become fixed

(1) *Osteoclasis* The bone is fractured at the point of maximal deformity, either manually or by using an osteoclast. The limb is then fixed in plaster until union is sound

(2) *Osteotomy* may be performed for correction of deformity

of the epiphyses, especially of the lower ends of the radius and tibia

The pelvis assumed a trefoil shape, it is flattened and its diameter is lost. This may prove a serious obstacle to child bearing in later life.

Years during the active stage show broadening and blurring of the epiphyses. Later, the bone ends are broadened and have a scooped out appearance and deformities such as coxa vara may be evident.



Fig. 194

The result of untreated rickets
Right leg—genu varum Left
leg—genu valgum

The typical appearance of the rachitic child has been summarised as follows — The brow of a philosopher, the chest of a pigeon, the legs of a grand piano, and the belly of a poisoned pup.

Treatment Preventive measures include breast feeding, followed by a full adequate diet, rich in those foods containing Vitamin D especially milk and butter. The administration of cod liver oil should be continued at least until the age of three years, and the growing child should be exposed to fresh air and sunlight. Treatment of the established condition is both medical and orthopaedic.

Medical treatment is aimed at restoring the Vitamin D content and arresting the disease.

(1) *Rest* is essential during the active stage. sitting up, crawling or walking is not allowed.

(2) *The diet* will be as ordered by the physician, and will be rich in those foods containing Vitamin D.

(3) *Sunlight*, either real or artificial will be given in carefully graduated doses.

(4) *Cod liver oil* or halibut liver oil will be given on the advice of the physician. Other preparations may be ordered.

(5) *Treatment of other manifestations of the disease* e.g.

Symptoms and signs These may be so slight at first as to be confused with a feverish cold or some other disease of childhood. Sore throat and enlargement of the cervical lymph glands is usually present. There is pyrexia, and the patient is flushed, irritable and apprehensive. He dislikes being touched, and complains of pain in the back and limbs. Muscle tenderness may be present, with tremors, weakness and unsteadiness of voluntary movements and sometimes spasm of muscles not affected by paralysis. Meningeal symptoms include headache, convulsions, drowsiness, or even delirium. Neck rigidity is an important diagnostic sign. Gastrointestinal upsets are common and there may be anorexia, nausea, vomiting, diarrhoea or constipation. Retention of urine frequently occurs. Lumbar puncture may reveal the presence of increased cells and protein in the cerebrospinal fluid.

Paralysis commonly occurs from one to three days from the time of onset and varies from weakness of one muscle to complete paralysis of the trunk and limbs; the respiratory muscles or the muscles of deglutition may be involved. Certain muscles are particularly liable to be picked out, notably the quadriceps, the anterior tibial group, the peronei and the deltoid. The last named rarely recovers. As the inflammation in the spinal cord subsides, those nerve cells which are not actually destroyed are released from pressure, and the muscles supplied by them gradually recover.

Preventive measures

Poliomyelitis is an infectious disease and *isolation* of suspected cases and of contacts should be instituted immediately. Persons in contact with known or suspected cases should remain in the environs of their own home. Strict personal hygiene, particularly with regard to washing the hands, is imperative. It should be borne in mind that the virus is excreted in the stools. Food should be protected from flies and during the months when poliomyelitis is prevalent unwashed fruit and vegetables should not be eaten. If an outbreak is suspected it is advisable to avoid crowded places, particularly swimming pools. Children and young adults who are feverish and unwell should be kept in bed. Rest in the early stages of an attack may

CHAPTER XXII

ACUTE ANTERIOR POLIOMYELITIS

(Infantile Paralysis)

<i>Mode of infection</i>	<i>Symptoms and signs</i>	<i>Preventive measures</i>
<i>Aims of treatment</i>	<i>Treatment of acute stage</i>	<i>Position of limbs</i>
<i>and trunk</i>	<i>Splintage</i>	<i>Physiotherapy</i>
<i>paralysis</i>	<i>Bulbar paralysis</i>	<i>Baths</i>
<i>Bulbo spinal paralysis</i>	<i>Management of the stage of recovery</i>	<i>Respiratory</i>
<i>Management of the convalescent stage</i>	<i>Operative treatment</i>	<i>Summary of treatment.</i>

ACUTE anterior poliomyelitis is an acute infectious disease occurring sporadically and in epidemics usually in the late summer and autumn. It is caused by the invasion of the central nervous system by a minute filtrable virus, of which there are at least three known varieties. The incubation period is thought to be from five to thirty days. In the past, children were most frequently attacked, hence the name "infantile paralysis" but no age group is immune and recent years have shown an increase in adult cases.

The virus is believed to enter the body via (a) the respiratory tract (by inhalation) or (b) the alimentary tract (by ingestion). There are two main types (a) the *bulbar* type affecting the brain stem (b) the *spinal* type, affecting the spinal cord. It is the last named which chiefly concerns the orthopaedic nurse though both types may be present in the same individual.

The virus is believed to enter the spinal cord via the nerves and the blood stream. There is hyperaemia of the cord with extensive inflammatory exudate and oedema. The anterior horn cells are either pressed upon by the products of this inflammation or they may be partially or completely destroyed by the toxic action of the virus. As a result the nerve from the affected cell degenerates the muscle supplied by it is partially or completely deprived of its nerve supply and flaccid paralysis ensues. The cranial nerves may be affected sensory changes are rare. 'Abortive' or non paralytic cases occur, and persons who have been in contact with the disease but do not contract it may become carriers.

in the space between the mattress and the foot board (Fig 195) The foot board also serves to support the weight of the bed clothes, if one is not available a bed cradle must be used Other requirements are regulated by the extent of paralysis, but if this is not known it is as well to prepare the following —Soft pillows of various sizes lent for making shoulder pads, knee pads and hand rolls sand bags If respiratory involvement is feared a respirator is prepared and the hospital engineer is asked to stand by Bulbar involvement may call for the use of



Fig 195

The patient is nursed in a position which is comfortable yet posturally correct Note the position of the footboard and the lent rolls supporting the limbs

an electric sucker, an oxygen cylinder should be kept in the ward and if the diagnosis is still in doubt a lumbar puncture may be advised

General Nursing Care

Until the extent of the paralysis is known, the patient is not left unattended, particularly if there is any sign of respiratory or bulbar paralysis If the patient is nursed in a single room a bell system whereby he can summon his nurse is fixed up immediately In cases where the upper limbs are paralysed, the hospital engineer will fit a foot operated bell In extensive paralysis one which can be operated by a very light touch or even by the pressure of the chin or the temple may be required

The temperature, pulse and respiration is recorded four hourly, and the slightest sign of respiratory or bulbar involvement is reported at once (A description of these signs will be given later)

minimise its severity, violent exercise is known to increase it. It has been noted that an attack of poliomyelitis may follow tonsillectomy, so that this operation is usually avoided during the epidemic season. Inoculation (e.g. against diphtheria) is also discontinued during this time because it has been noted that in the event of an attack of poliomyelitis the most severe paralysis is seen in the limb which was the site of injection.

Passive immunisation by injection of gamma globulin has been tried and gives some degree of protection, but *active immunisation* by means of a vaccine is now in process of trial and experiment and hopes are high that it will eventually prove effective.

Aims of treatment

(1) To save life (2) To prevent deformity and minimise disability (3) In established cases, to rehabilitate the patient as far as possible for normal living.

Treatment of acute stage

As a rule, acute cases are not received in an orthopaedic hospital, but are sent to a special hospital for infectious diseases where there are facilities for practising full isolation technique. Occasionally, however, particularly during an epidemic and where complications such as respiratory paralysis do not exist, they are transferred early to an orthopaedic unit. There is still some doubt as to the actual period of infectivity, but *barrier nursing* is usually carried out for at least three weeks from the time of onset and the stools are regarded as infected for six weeks. Gowns and masks are worn by all personnel attending the patient and by his visitors. scrupulous attention to the toilet of the hands is essential. Excretions and soiled linen are dealt with as for typhoid fever and all crockery is boiled after use.

The patient is received into a warm bed in a warm, well ventilated room or into a ward reserved for these cases and is nursed on a Dunlopillo or other soft yet firm mattress which is slightly shorter than the bed itself. A foot board covered with felt or with a pillow is placed at the end of the bed so that the feet are supported at a right angle to the leg and the heels rest

spasm may be marked. The limbs should always be supported in their entirety, e.g. never lift a leg by grasping the foot only. At the same time, the fingers must not dig into tender muscle bellies. It is also borne in mind that joints deprived of their muscular supports are easily subluxated or even dislocated.

Position in bed. The patient is nursed in a position which is comfortable yet posturally correct. A soft pillow is placed beneath the head; many patients are made more comfortable by placing a small roll of soft material under the neck. The head should be held in a central position, paralysis of one sternomastoid muscle may result in torticollis. The chin is not allowed to poke forward. If the upper limbs are involved, they

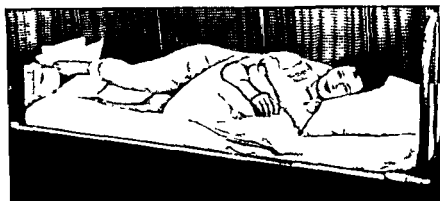

Fig. 196

Regular turning helps to relieve discomfort and prevents bed sores and chest complications

are supported on soft pillows with the shoulders in a comfortable degree of forward flexion and the elbows comfortably flexed (Fig. 195). The hands are conveniently supported by lint rolls made to fit the grip. The trunk is held in a central position; sometimes a small flat pillow or folded blanket is needed to support the "hollow of the back." Low back ache is often severe in these cases. The lower limbs are held in the neutral position, the knees are held in 5-10° of flexion and a pillow, sandbag or roll of blanket material may be needed to control rotation at the hip joints. The feet are supported at a right angle to the legs by the foot board or by sandbags as already described (Figs. 195, 196, 197). In the later stages, light plaster splints may be ordered to support the hands or feet (Fig. 198).

Complete bed rest is absolutely essential at this stage. If the patient is restless, sedation may be required, and if the patient is old enough to co-operate the necessity for complete rest is explained to him. Everything must be done for the patient, he is fed, washed and turned by the nursing team, at the same time it should be remembered that the muscles may be acutely tender and all nursing procedures are carried out with the utmost gentleness. A daily blanket bath is given and areas subjected to pressure are rubbed with soap and water. In acute cases, however, handling should be reduced to the minimum and each case varies in the amount of disturbance tolerated. When giving a bedpan the patient is lifted by one or two nurses and the bedpan slipped beneath him, a pillow is then placed under the lumbar spine and under the thighs, so that good alignment of the trunk is not lost.

Retention of urine is common and catheterisation may be come necessary.

Abdominal upsets will be dealt with on the advice of the surgeon. Constipation is common, and may require the administration of glycerine suppositories or enemata. Liquid Paraffin may be ordered. Abdominal distention may require the use of a rectal tube and injections of Pituitrin. Acute dilation of the stomach sometimes occurs. A light nourishing diet is given and fluids administered freely. The mouth should be cleansed after each feed.

The relief of pain. Sedatives are usually ordered though these are administered with caution if respiratory or bulbar involvement is suspected. Change of position is helpful, both in this connection and in preventing chest complications. Warmth is an important factor, an even temperature is essential and *the limbs must never become cold*. Well covered hot water bottles may be indicated or the use of an electric blanket. Hot packs are helpful in relieving pain, particularly before physiotherapeutic treatment and the value of warm baths will be discussed later.

Meningeal symptoms necessitate a quiet, darkened room and the use of sedatives. It should be borne in mind that irritability may herald complications such as respiratory involvement.

Careful handling is important at all stages of the treatment especially in the acute stage when muscle tenderness and

spasm may be marked. The limbs should always be supported in their entirety, e. g. never lift a leg by grasping the foot only. At the same time, the fingers must not dig into tender muscle bellies. It is also borne in mind that joints deprived of their muscular supports are easily subluxated or even dislocated.

Position in bed. The patient is nursed in a position which is comfortable yet posturally correct. A soft pillow is placed beneath the head, many patients are made more comfortable by placing a small roll of soft material under the neck. The head should be held in a central position; paralysis of one sterno-mastoid muscle may result in torticollis. The chin is not allowed to poke forward. If the upper limbs are involved, they

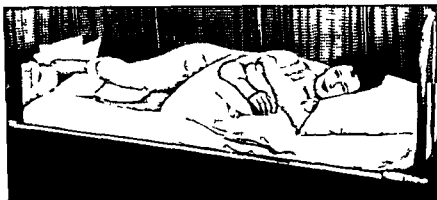

Fig. 196

Regular turning helps to relieve discomfort and prevents bed sores and chest complications.

are supported on soft pillows with the shoulders in a comfortable degree of forward flexion and the elbows comfortably flexed (Fig. 195). The hands are conveniently supported by lint rolls made to fit the grasp. The trunk is held in a central position; sometimes a small flat pillow or folded blanket is needed to support the "hollow of the back." Low back ache is often severe in these cases. The lower limbs are held in the neutral position; the knees are held in 5-10° of flexion and a pillow, sandbag or roll of blanket material may be needed to control rotation at the hip joints. The feet are supported at a right angle to the legs by the footboard or by sandbags as already described (Figs. 195, 196, 197). In the later stages, light plaster splints may be ordered to support the hands or feet (Fig. 198).

Turning The patient is turned from side to side and from the supine to the prone position, two, four, six or eight hourly according to the needs of the individual case. Change of position helps to relieve pain, and to prevent chest complications and pressure sores. Figs 195, 196, 197, show the various positions in which the patient may be nursed. At first the prone position may not be well tolerated but it should be introduced as soon as possible, if only for a short period each day.

Prevention of pressure sores These are prevented by the use of a soft mattress, by changing the position of the limbs and by ensuring that prominent bony parts such as the heels, malle

Fig 197

The prone position is introduced as soon as possible for at least a short period each day. Note that correct anatomical alignment is still maintained. The patient is wearing a glove splint on the right hand.

oli, and elbows are protected from pressure by the use of pillows, lint rolls or pads. In the stage of acute muscle tenderness, handling is reduced to a minimum and treatment of pressure areas by rubbing with soap and water is carried out with the greatest care. Needless to say a dry, smooth bed and scrupulous cleanliness of the skin are essential factors in the prevention of pressure sores.

Prevention of deformity Deformity is due to the following —

(1) *Bad posture*, a paralysed limb which is constantly held in a certain position will eventually adopt that position permanently.

(2) *The action of gravity*, for instance, an unsupported

paralysed foot assumes the drop foot position, which may eventually become fixed

(3) *Muscle imbalance*, if one muscle or group of muscles is paralysed or weak and its opponent functioning normally the healthy muscle will pull the limb into a deformed position, for example, if the peronei group is paralysed and the tibialis anticus and posticus functioning normally, the foot is held in the inverted position

(4) *Muscle contracture* it, as in the example given above,



Fig 198

Poliomyelitis affecting all four limbs. Plaster shells are used for the hands and the arms are supported on pillows. Note that the foot shells are very shallow at the heel so that there is no doubt as to the position of the foot. Deep shells may lead to contracture of the tendo Achilles.

the unopposed invertors were allowed to become contracted, the inversion deformity would become fixed

Deformity can therefore be prevented by the following measures —

- (1) By maintaining correct position of the limbs
- (2) By eliminating the action of gravity by supports
- (3) By preventing overstretching of paralysed muscles and the contracture of healthy ones by —(a) support (b) by preserving full mobility of the joints, (c) by re-education of the weakened or paralysed muscles

Splintage This is applied according to the surgeon's

orders, and should be as light and simple as possible, and unless there is incipient deformity, either from the action of gravity or from muscle imbalance the use of pillows and sand bags is sufficient though light plaster shells or gutter splints for the hand or foot are sometimes ordered (Fig 198) It must be remembered however that stiffness of joints must be prevented at all costs and splintage must never be so rigidly applied as to produce this

Physiotherapy As soon as the acute phase is over, passive movements are ordered. All joints are put through their full range of movement several times daily, in order to prevent joint stiffness and muscle contractures, and to preserve the joint and muscle sense. It is of vital importance that full mobility of the joints is preserved so that recovering muscles have movable joints on which to work, and contractures resulting in deformity will not occur. Though this aspect of the treatment is the responsibility of the physiotherapist, the nurse may be called upon to assist her and she must fully understand the importance of early passive movements. As soon as the patient is able to co-operate, active assisted movements are commenced, which gradually progress to intensive re-education as the acute condition subsides and recovery begins.

Hot wet packs may be given by the physiotherapist to relieve pain and spasm and to prevent contracture.

This method of treatment which was introduced by Sister Kenny is valuable as a prelude to passive movements, especially when the muscles are very painful and the joints are rapidly becoming stiff. Pieces of soft material such as old blankets are boiled and dried in a washing machine placed on and around the limb and covered first with blanket material and then with waterproof material. The great disadvantage of the hot pack method of treatment is that it is time consuming, the patient may become chilled or he may find the frequent disturbance very exhausting. In many cases it is preferable to lower the patient into a warm bath for movements to be given and this should be introduced as soon as the general condition allows. Where a special hydrotherapy pool is not available full use should be made of an ordinary bath. In hospitals where many of these cases are treated a special hoist is erected over the bath (which must be accessible from both sides) and the patient is

lowered into it by means of slings placed round the body. Otherwise a team of nurses or orderlies lift the patient and lower him carefully into the water.

Baths are valuable at all stages of treatment. The warmth assists recovering muscles and as the buoyancy of the water overcomes gravity, weakened muscles can perform movements which would otherwise be impossible. (See Figs 209 and 210.)

Respiratory paralysis

It has already been stated that it is unusual for a case of poliomyelitis to be admitted to an orthopaedic hospital whilst still in the infective stage, so that those with involvement of the respiratory muscles are often convalescent and may have been weaned from a respirator before transfer. They are however often transferred in the stage of recovery so that a *brief* outline of treatment and nursing care will be given. Paralysis of the muscles of respiration may occur as a single entity, but it is usually combined with paralysis of the trunk and/or limbs. It may also be combined with bulbar paralysis. This is a most dangerous condition.

Symptoms and signs The muscles involved in respiratory paralysis are the diaphragm, the intercostals and the abdominal muscles. Any or all of these may be affected to a greater or lesser degree. In addition to the signs and symptoms already described at the beginning of this chapter the first signs of respiratory failure are shallow, rapid, irregular breathing, a rising pulse rate, and a flat rigid chest. The patient will be restless, anxious and irritable, flaring of the nostrils may be noted as the patient attempts to take a deep breath, or, the accessory muscles of respiration (chiefly the sternomastoids) may be called into play. The patient is pale and sweating and finally becomes cyanosed, delirious and comatose. In cases where respiratory involvement is suspected the doctor must be within call. It is usually considered advisable to place the patient in a respirator as soon as the aforementioned signs develop on the premise that if the affected muscles are rested they will not become so severely paralysed. On the other hand it is a frightening experience for the patient and the process of eventual weaning from the respirator may be long and difficult.

orders and should be as light and simple as possible, and unless there is incipient deformity, either from the action of gravity or from muscle imbalance the use of pillows and sand bags is sufficient though light plaster shells or gutter splints for the hand or foot are sometimes ordered (Fig 198) It must be remembered, however that stiffness of joints must be prevented at all costs, and splintage must never be so rigidly applied as to produce this

Physiotherapy As soon as the acute phase is over passive movements are ordered All joints are put through their full range of movement several times daily, in order to prevent joint stiffness and muscle contractures, and to preserve the joint and muscle sense It is of vital importance that full mobility of the joints is preserved so that recovering muscles have movable joints on which to work and contractures resulting in deformity will not occur Though this aspect of the treatment is the responsibility of the physiotherapist the nurse may be called upon to assist her and she must fully understand the importance of early passive movements As soon as the patient is able to co operate, active assisted movements are commenced, which gradually progress to intensive re education as the acute condition subsides and recovery begins

Hot wet packs may be given by the physiotherapist to relieve pain and spasm and to prevent contracture

This method of treatment which was introduced by Sister Kenny is valuable as a prelude to passive movements especially when the muscles are very painful and the joints are rapidly becoming stiff Pieces of soft material such as old blankets are boiled and dried in a washing machine placed on and around the limb and covered first with blanket material and then with waterproof material The great disadvantage of the hot pack method of treatment is that it is time consuming the patient may become chilled or he may find the frequent disturbance very exhausting In many cases it is preferable to lower the patient into a warm bath for movements to be given and this should be introduced as soon as the general condition allows Where a special hydrotherapy pool is not available full use should be made of an ordinary bath In hospitals where many of these cases are treated a special hoist is erected over the bath (which must be accessible from both sides) and the patient is

place to place and it is also very useful in the process of weaning the patient from the more powerful tank respirator



Fig 200

The "Kifa" Curra's respirator

Fig 201

The "Coventry Alligator" respirator in the closed position

3 *Positive pressure respirator* This apparatus pumps air or oxygen directly into the patient's lungs, either through a mask over the face or through a tracheotomy tube. It is used

Types of respirator

1 *The tank or cabinet type* (Fig 199), is an air tight metal box in which the patient is totally encased except for the head, which protrudes from a hole at the end. Air is prevented from entering at this point by a rubber collar worn round the neck. The tank is attached to an electric pump, which consists of a bellows driven up and down by an electric motor. With each descent of the bellows, air is driven out of the tank reducing the air pressure inside it, and this causes air to be drawn into the lungs, similarly when the bellows rise air

Fig 199

Fully modified 'Both' tank respirator in the open position

is driven into the tank the pressure is again altered and air is expelled from the lungs. These pressures are measured on a gauge in centimetres of water.

2 *The Cuirass or chest respirator* consists of a plastic or metal shell which fits over the patient's chest (Fig 200). It is attached to a pump unit similar to that described above. A chest respirator is not so effective as a tank, but it is very useful in emergencies or when a patient must be moved from

either for emergency use when for some reason a tank respirator is not available or its use impracticable, or, when bulbar poliomyelitis has necessitated a tracheotomy.

The "Both" tank respirator is in common use (Fig 199) in which the stretcher is pulled out at the head end. An improved type of respirator is the "Coventry Alligator" which

Fig 204

When the respirator is opened a positive pressure pump supplies air through a face mask.

makes for easier nursing because it can be opened along its entire length (Figs 201, 202, 203). A positive pressure pump can be attached to either of these respirators (Fig 204) and all three mentioned are readily pumped by hand in an emergency.

Nursing a patient in a tank respirator

Requirements First of all, prepare the room and the respirator. The room should be warmed and free from draughts. Unless there are several patients in respirators it is usual to nurse them in single rooms because the sight and sound of an "iron lung" is distressing to other patients. The engineer will check the motor and ensure that it is in proper working order.

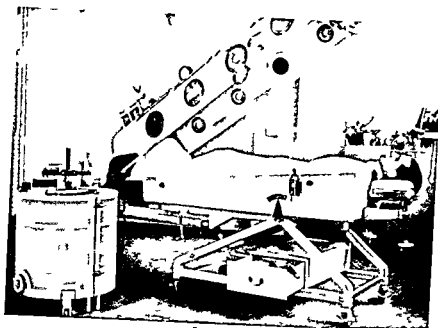

Fig 202
The same respirator in the open position

Fig 203
The Coventry Alligator Respirator seen from the head end Note the split collar, and the foot board in position

supply air through a face mask (Fig 204), while such procedures as changing the position of the limbs or passive movements are carried out. But if he can breathe unassisted even if only for a few moments, this should be encouraged and the stretcher pulled out during nursing procedures for gradually

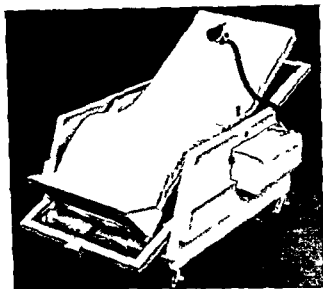

Fig 205

A "Rocking bed" This model is also fitted with positive pressure pump

increasing periods. During this time the motor should be kept running so that the patient is reassured that he can return to the tank at once should the need arise and he should never be allowed to "fight for breath" or become distressed from lack of oxygen. In cases where it is not desirable to turn the patient to the side lying position, the respirator can be tipped head downwards. Later, as the condition improves, the patient may be turned into the prone position for a short period each day.

Fluids and light diet are given until a full nourishing diet can be tolerated. The patient soon learns to swallow and to speak in time to the pulsation of his respirator. As soon as possible a mirror to enlarge the field of vision and a glass shelf to hold a book or newspaper is fixed to the head end of the tank.

With the motor running, the stretcher is pulled out and made up in the same way as already described for an ordinary bed with foot board in position. Several collars in various sizes should be at hand, and a soft pillow is laid on the head rest. Clothing which fastens down the back should be prepared, and a light blanket to cover the limbs.

Preparation of the patient A calm confident manner on the part of all nursing personnel is essential, and throughout the whole procedure one nurse should stand at the patient's head to reassure him. He is told what is about to happen and a sedative is usually administered before transfer to the respirator. The patient is gently lifted from the bed or trolley on to the stretcher, and the collar is then fitted tightly yet comfortably round the neck. Protection of the neck by means of a roll of lint may be necessary. Place pillows, foot rest, hand rolls and knee pads in position. A posturally correct position is as necessary in a respirator as in an ordinary bed. Cover the patient, and gently slide the stretcher inside the cabinet. Fasten the clamps and check the pressures. These will be ordered by the surgeon and will vary in individual cases, but negative pressure -15 cm. of water and positive pressure $+5$ cm. of water is often ordered. Once inside the tank the patient is asked to synchronise his breathing with the rate of the machine. It will soon become apparent if the rate of respiration and the pressures ordered is comfortable for the individual patient. The collar should be inspected frequently until a perfect fit is ensured, and a scarf or some other piece of soft material tucked around it may assist in preventing leakage of air at this point.

Daily nursing care As already stated, the patient is never left alone even though the tank is fitted with an alarm bell which rings if the electricity supply fails and the pressure inside the respirator falls.

General care proceeds on the same line as described earlier in the Chapter. Careful positioning of the limbs and turning from the supine to the side lying position is carried out at intervals to prevent pressure sores, deformities and chest complications. Minor adjustments can be carried out through the port holes which should be opened when the pressure dial registers 0. If the patient cannot breathe at all without the aid of a respirator then the positive pressure machine is used to

activity even when the vital capacity is very low, but they remain a prey to respiratory infection. In this connection it should be mentioned that visitors and members of the staff suffering from colds should not approach these patients except when wearing masks.

Postural drainage (Fig. 206) and intensive physiotherapy is often necessary over a long period to avoid congestion of the lungs.

When the secretions are very thick, "Alevaire" may be administered through a nebulising device attached to an air compressor or oxygen supply, and is a valuable aid to coughing.

"I rog" breathing is often taught, to boost the oxygen intake to tide the patient over a period of exertion, as for example, when coughing.

Bulbar paralysis

In this condition the brain stem is affected and the muscles of swallowing are paralysed. All too often this type of paralysis does not exist alone but is accompanied by respiratory paralysis and/or paralysis of the trunk and limbs. The mortality in bulbar paralysis is very high but on the other hand if recovery takes place it is more rapid and complete than in any other form of poliomyelitis.

Symptoms and signs of bulbar paralysis General symptoms and signs are the same as described earlier in this chapter, but in addition the patient is disinclined or actually unable to swallow so that secretions collect in the mouth and pharynx and breathing becomes bubbly and irregular. There is marked anxiety: the patient will not sleep and is reluctant even to speak.

Treatment and nursing care is directed towards maintaining a clear air passage. The patient is nursed on a postural drainage bed (Fig. 207). If one is not available immediately, the foot end of an ordinary bed is tipped steeply and the head is turned to one side so that accumulations of mucus and saliva drain out of the mouth. The mouth and pharynx should be kept clear of secretions, if necessary by means of an electric sucker; sometimes the administration of nasal oxygen is indicated and as a last resort a tracheotomy is performed.

Daily nursing care These patients are desperately ill and

Weaning from the respirator This is a very gradual process and should be carried out with the patient's full knowledge. It should not be attempted by leaving a port hole open or by surreptitiously lowering the pressure, this will only destroy the patient's confidence. The first attempts at weaning



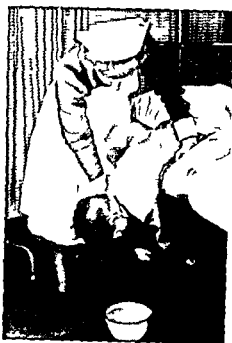

Fig. 206

Postural drainage is often necessary to prevent consolidation of the lungs

are usually carried out in the morning while the patient is fresh from sleep, the *vital capacity* of the lungs is measured by a spirometer and charted daily and is often a useful guide to progress. Patients vary tremendously in the speed with which they can be weaned from the respirator; different muscles in different patients tire more quickly than others and this is true of the respiratory muscles as of all others. It is usual to progress first of all to a chest respirator or a *rocking bed* may be advised (Fig. 205). This produces artificial respiration by pressing the contents of the abdomen against the diaphragm with each "see saw" excursion of the rocking bed. It is therefore very useful in cases where the diaphragm is paralysed and many patients find its motion soothing and agreeable.

Rehabilitation As weaning from the respirator progresses so does rehabilitation of the limbs and of the patient as a whole. Physiotherapeutic sessions are increased in length of time and in range. The nurse, the physiotherapist, the occupational therapist will work together to prepare the patient for the resumption of normal life so far as is possible. Sometimes permanent respiratory paralysis means that the patient must be discharged home in some form of breathing machine, in these cases the co-operation of devoted relatives is essential. Many patients however can be weaned from a respirator to surprising

activity even when the vital capacity is very low, but they remain a prey to respiratory infection. In this connection it should be mentioned that visitors and members of the staff suffering from colds should not approach these patients except when wearing masks.

Postural drainage (Fig. 206) and intensive physiotherapy is often necessary over a long period to avoid congestion of the lungs.

When the secretions are very thick, "Alevure" may be administered through a nebulising device attached to an air compressor or oxygen supply, and is a valuable aid to coughing.

"Fro" breathing is often taught, to boost the oxygen intake to tide the patient over a period of exertion, as for example when coughing.

Bulbar paralysis

In this condition the brain stem is affected and the muscles of swallowing are paralysed. All too often this type of paralysis does not exist alone but is accompanied by respiratory paralysis and/or paralysis of the trunk and limbs. The mortality in bulbar paralysis is very high but on the other hand if recovery takes place it is more rapid and complete than in any other form of poliomyelitis.

Symptoms and signs of bulbar paralysis General symptoms and signs are the same as described earlier in this chapter but in addition the patient is disinclined or actually unable to swallow, so that secretions collect in the mouth and pharynx and breathing becomes bubbly and irregular. There is marked anxiety, the patient will not sleep and is reluctant even to speak.

Treatment and nursing care is directed towards maintaining a clear air passage. The patient is nursed on a postural drainage bed (Fig. 207). If one is not available immediately, the foot end of an ordinary bed is tipped steeply and the head is turned to one side so that accumulations of mucus and saliva drain out of the mouth. The mouth and pharynx should be kept clear of secretions if necessary by means of an electric sucker. Sometimes the administration of nasal oxygen is indicated and is a last resort a tracheotomy is performed.

Daily nursing care These patients are desperately ill and

are never left alone. The importance of maintaining a clear air passage has already been stressed, if this is not carried out the patient will drown in his own secretions. While suction is being carried out, the mouth requires special care to prevent sores. Sedatives are usually ordered and complete rest, routine care of pressure points, and regular changes of position from the right to the left side are carried out as already described. As

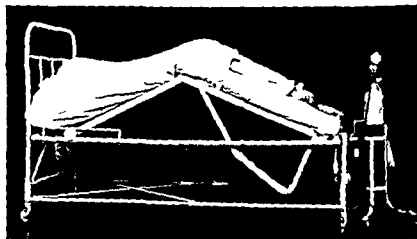

Fig. 207

A postural drainage bed. An oxygen cylinder with nasal Catheter attached is also shown.

the patient cannot swallow, feeding by the rectal drip method is usually ordered. Sometimes nasal feeding becomes necessary. In any case nothing is given by mouth until recovery begins, when the patient is sat up and small quantities of fluids and semi solids are given gradually increasing to a normal diet as the muscles of swallowing recover their strength. As recovery progresses active exercises are commenced and weight bearing is gradually introduced. As already mentioned recovery in these cases is usually complete.

Bulbo spinal paralysis

This is the most dangerous type of paralysis because the patient can neither swallow his secretions nor can he breathe when they are removed artificially. It should be mentioned that the signs of bulbar paralysis must not be confused with those of respiratory paralysis, because it is dangerous to place

a patient who cannot swallow his secretions into a respirator. If this is done, the secretions are inevitably sucked into the lungs by the action of the respirator, with fatal results.

Treatment and nursing care The most successful method of treatment is by performing a tracheotomy, through which the secretions can be aspirated and air pumped into the lungs by means of positive pressure apparatus (Fig 208). Again, these patients are desperately ill and are never left alone.



Fig 208

In bulbo pinal paralysis air is pumped into the lungs through a tracheotomy by means of a positive pressure pump. An electric sucker is seen on the left of the picture.

Positioning, turning, treatment of pressure points and other general nursing measures are as already described. A careful watch is kept for respiratory embarrassment or bubbly respiration which indicates the need for aspiration of secretions by means of a catheter attached to an electric sucker passed into the tracheotomy tube. Bronchoscopy may be indicated and in the acute phase a doctor should be always within call. The physiotherapist is called in to give special chest manipulations which loosen secretions and prevent consolidation of the lungs. Feeding may be carried out by rectal drip or by a nasal tube. When the muscles of swallowing recover, fluids and semi

solids are given very cautiously by mouth, until a full diet can be tolerated. Often, the muscles of swallowing recover long before those of respiration, but as the last named show signs of recovery the tracheotomy tube is gradually closed until it can be dispensed with altogether. Sometimes a chest respirator is used at this stage so as to give the patient a rest period. Otherwise rehabilitation proceeds on the lines about to be discussed.

Management of the stage of recovery

After about three weeks, depending on the severity of the attack and on the individual case, the general symptoms disappear, the patient feels better, pain and muscle tenderness become less marked and the stage of recovery begins. As a rule, the paralysis reaches its maximum after about one week and as the stage of recovery is entered muscle recovery is to be expected. Physiotherapy sessions become longer and more frequent and here again the nurse's cooperation is required because nursing routine must often be synchronised with the visit of the physiotherapist so as to avoid fatigue. *Active exercises* are gradually commenced and practised up to the limits of fatigue. Wide variations will be found in that some muscles in some patients tire more quickly than others, the physiotherapist who is experienced in this special work develops a more judgement of the exercise tolerance of each of her patients. Massage is occasionally employed but electrical stimulation of muscles is rarely ordered. A muscle chart is kept so that progress can be accurately assessed. The present method of assessing muscle power is charted as follows —

0 = no power	3 = moderate power
1 = a flicker of power	4 = good power
2 = slight power	5 = full power

At this stage the patient may be allowed to sit up for short periods. A wind up bed of the Hoskins type is very useful (Fig 213). It is important however to make haste slowly, especially where there is paralysis of the spinal and abdominal muscles sitting up too early or unsupervised may result in spinal deformity such as scoliosis and correct anatomical alignment must be insisted upon no matter what the position adopted.

Occupational therapy is often introduced at this stage the

occupational therapist will visit the patient and will study his particular case along with other members of the team. If the upper limbs are unaffected, and the patient feels well enough, he may enjoy needlework, leather work, weaving or toy making. If they are affected the interest and co-operation of the occupational therapist is even more desirable for she can play a prominent part firstly in introducing crafts which aid *re-education* of muscle, and secondly, in *rehabilitation* of paralysed upper limbs so that residual handicap can be overcome. The



Fig. 209

Patients undergoing treatment in a hydro therapy pool

occupational therapist who can devise slings, hand splints, special equipment for the toilet, for reading, eating and other every day activities makes a valuable contribution to the patient's recovery (see Figs 211 to 215).

Management of the convalescent stage

This is directed towards improving the function of the limbs, and during this time the patient should be viewed not only as an orthopaedic problem but as a social and economic one. Every effort must be made to prepare the patient for the resumption of normal life.

Physiotherapy is continued throughout and is directed at this stage to the improvement of function so as to allow the patient to dispense with splintage as far as possible. As soon

solids are given very cautiously by mouth, until a full diet can be tolerated. Often, the muscles of swallowing recover long before those of respiration, but as the last named show signs of recovery the tracheotomy tube is gradually closed until it can be dispensed with altogether. Sometimes a chest respirator is used at this stage so as to give the patient a rest period. Otherwise rehabilitation proceeds on the lines about to be discussed.

Management of the stage of recovery

After about three weeks, depending on the severity of the attack and on the individual case, the general symptoms disappear, the patient feels better, pain and muscle tenderness become less marked and the stage of recovery begins. As a rule, the paralysis reaches its maximum after about one week and as the stage of recovery is entered muscle recovery is to be expected. Physiotherapy sessions become longer and more frequent and here again the nurse's co-operation is required because nursing routine must often be synchronised with the visit of the physiotherapist so as to avoid fatigue. *Active exercises* are gradually commenced and practised up to the limits of fatigue. Wide variations will be found in that some muscles in some patients tire more quickly than others, the physiotherapist who is experienced in this special work develops a nice judgement of the exercise tolerance of each of her patients. Massage is occasionally employed but electrical stimulation of muscles is rarely ordered. A muscle chart is kept, so that progress can be accurately assessed. The present method of assessing muscle power is charted as follows —

0 = no power	3 = moderate power
1 = a flicker of power	4 = good power
2 = slight power	5 = full power

At this stage the patient may be allowed to sit up for short periods. A wind up bed of the Hoskins type is very useful (Fig. 213). It is important however to make haste slowly, especially where there is paralysis of the spinal and abdominal muscles sitting up too early or unsupervised may result in spinal deformity such as scoliosis and correct anatomical alignment must be insisted upon no matter what the position adopted.

Occupational therapy is often introduced at this stage the

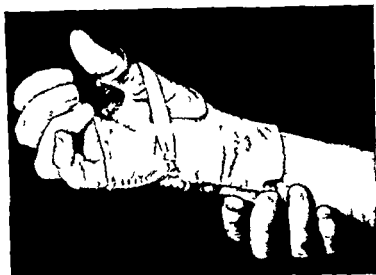

Fig 211

This illustration shows a simple glove splint worn for paralysis of the muscles of the thenar eminence

Fig 212

A large handled fork is easily grasped and a metal rim prevents food slipping off the plate

as possible games and activities amongst others are encouraged "Trick" movements are often developed which compensate for those which are lost, and a hydrotherapy pool is a great asset, (Fig 209) not only for its therapeutic value but because the patient enjoys his daily dip. Fig 210 shows a paralysed patient practising arm movements while seated in the pool. Many paralysed patients make their first steps in the pool and some who never walk again learn to swim.

Muscle recovery may still be expected up to two years from the onset of the disease, but during the convalescent stage it is



Fig 210

A patient practising arm movements while sitting in the water. The arm is supported at right angles to the trunk by a rubber ring.

usually possible to form some idea of the extent of ultimate disability. It should be mentioned here that though most patients show great courage, fortitude and perseverance, there are some who will not accept the situation and who need special consideration. Optimism, unfailing patience and cheerfulness on the part of the nursing and allied teams communicates itself to the patient and is an essential background to treatment.

In cases where the legs and trunk are paralysed but the upper limbs are spared special exercises are given to overdevelop the muscles of the shoulder girdle and arms. Often these become so powerful that the patient is able to lead an almost

normal life even if confined to crutches and/or a wheel chair. The patient is first taught to balance while sitting in bed and arm exercises are practised intensively, games such as throwing a ball, and later darts, archery and javelin throwing are valuable aids to muscular development.

Weight-bearing is gradually introduced, progressing from sitting with the knees flexed over the side of the bed to walking between parallel bars in the gymnasium (Fig 216), until longer walks and such obstacles as stairs can be attempted, walking machines are very useful (Figs 217, 218, 219). If there is

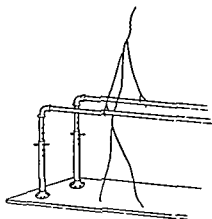

Fig 216

First attempts at walking on dry land are made between parallel bars



Fig 217

A walking machine is often used in the early stages of ambulation

widespread paralysis of the trunk and lower limbs so that weight bearing cannot be achieved, a light wheel chair is ordered and rehabilitation commenced with a view to adopting this as the chief means of locomotion. Even in severely paralysed patients, however, it is well worth while to attempt the standing position even if only occasionally, because the organs of the thorax and abdomen benefit from the change of position, and the patient enjoys it. In America, a "stander upper" is used when the patient is strapped to a wooden stretcher which can be levered into a vertical position. Otherwise severely paralysed patients require splintage as shown in Fig 220.

In patients who are confined to wheel chairs special rehabilitation is required with regard to the toilet and other acts of daily living. For example, a housewife must adjust herself



Fig 213

An arrangement of slings held to an overhead beam by springs enables a patient with paralysed upper limbs to use the hands



Fig 214



Fig 215

Fig 214—This picture illustrates the contribution which the Occupational Therapist can make to the patient's recovery. This Unicorn page turning device was made in the Occupational Therapy Department, Wingfield Morris Orthopaedic Hospital. Extensive paralysis and some months in a respirator did not prevent this patient from reading for the Bar. Fig 215—An arrangement of slings enables the patient to play the piano.

normal life even if confined to crutches and/or a wheel chair. The patient is first taught to balance while sitting in bed and arm exercises are practised intensively. games such as throwing a ball, and later darts, archery and javelin throwing are valuable aids to muscular development.

Weight bearing is gradually introduced, progressing from sitting with the knees flexed over the side of the bed to walking between parallel bars in the gymnasium (Fig. 216), until longer walks and such obstacles as stairs can be attempted. walking machines are very useful (Figs 217, 218, 219). If there is

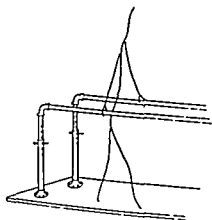

Fig. 216

First attempts at walking on dry land are made between parallel bars.



Fig. 217

A walking machine is often used in the early stages of ambulation.

widespread paralysis of the trunk and lower limbs so that weight bearing cannot be achieved, a light wheel chair is ordered and rehabilitation commenced with a view to adopting this as the chief means of locomotion. Even in severely paralysed patients however it is well worth while to attempt the standing position even if only occasionally because the organs of the thorax and abdomen benefit from the change of position and the patient enjoys it. In America a "stander upper" is used, when the patient is strapped to a wooden stretcher which can be levered into a vertical position. Otherwise severely paralysed patients require splintage as shown in Fig. 220.

In patients who are confined to wheel chairs special rehabilitation is required with regard to the toilet and other acts of daily living. For example, a housewife must adjust herself

to her daily work and many women run a home and care a family despite the handicap of a wheel chair

Importance of securing the co operation of the family
At the earliest possible moment, the patient's family should be included in the rehabilitation programme. The home conditions will be investigated by the almoner and steps taken to obtain any special equipment necessary, for example, a motor chair or

Fig 218



Fig 219

The first illustration shows a very useful walking machine for children. It consists of a canvas sack attached to a wheeled metal frame work. The legs are placed through holes in the sack. Another walking machine is shown in Fig 219. This little boy learned to walk and ride a tricycle in spite of extensive paralysis of the trunk and all four limbs.

hand controlled motor car or the patient may be helped to find ground floor accommodation. Sometimes suspensory apparatus for lifting the patient from bed to chair or into a bath may be required. Needless to say the interest and co operation of the family is of inestimable value if only to lead the patient to feel that he is wanted. As soon as possible the patient is allowed home say for a week end and regular outings such as visits to the theatre are arranged.

Importance of the nurse's part in rehabilitation It would

seem from the foregoing paragraphs that the patient is now out of the nurse's hands—far from it—he needs her as much as ever. The surgeon, the physiotherapist, the occupational therapist, and the almoner (who will be working on the social aspect



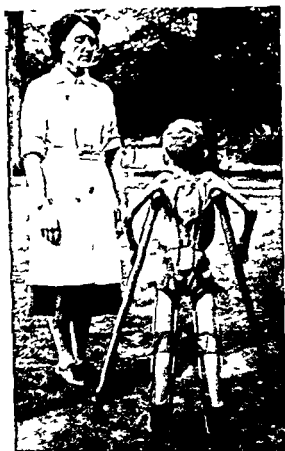

Fig 220

Extensive paralysis of the legs and trunk due to poliomyelitis. The patient is wearing a spinal support strapped to two calipers which combined with crutches enables him to progress with a "tripod" gait.

of the case) all play a major role, but it is the nurse who provides the essential background. Without her active co-operation the efforts of other members of the team cannot succeed. The patient still relies on his nurse to rehabilitate him for the ordinary acts of daily living (Fig 221). It is she who guides his first attempts to feed, wash and dress himself, and who teaches him to use a lavatory and take a bath. If the patient is confined

to her daily work and many women run a home and care for a family despite the handicap of a wheel chair

Importance of securing the co operation of the family
At the earliest possible moment the patient's family should be included in the rehabilitation programme. The home conditions will be investigated by the almoner and steps taken to obtain any special equipment necessary, for example a motor chair or

Fig 218



Fig 219

The first illustration shows a very useful walking machine for children. It consists of a canvas sack attached to a wheeled metal frame work. The legs are placed through holes in the sack. Another walking machine is shown in Fig. 219. This little boy learned to walk and ride a tricycle in spite of extensive paralysis of the trunk and all four limbs.

hand controlled motor car or the patient may be helped to find ground floor accommodation. Sometimes suspensory apparatus for lifting the patient from bed to chair or into a bath may be required. Needless to say the interest and co operation of the family is of inestimable value if only to lead the patient to feel that he is wanted. As soon as possible the patient is allowed home say for a week end and regular outings such as visits to the theatre are arranged.

Importance of the nurse's part in rehabilitation It would

seem from the foregoing paragraphs that the patient is now out of the nurse's hands—far from it—he needs her as much as ever. The surgeon, the physiotherapist, the occupational therapist, and the almoner (who will be working on the social aspect

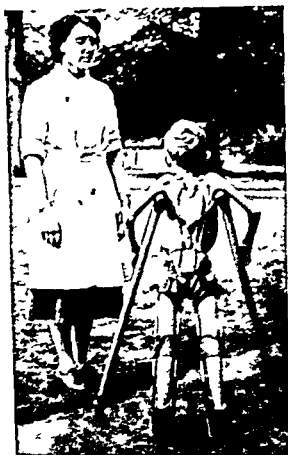

Fig 2-0

Extensive paralysis of the legs and trunk due to poliomyelitis. The patient is wearing a spinal support strapped to two calipers which combined with crutches enables him to progress with a 'tripod' gait.

of the case) all play a major role but it is the nurse who provides the essential background. Without her active co-operation the efforts of other members of the team cannot succeed. The patient still relies on his nurse to rehabilitate him for the ordinary acts of daily living (Fig 221). It is she who guides his first attempts to feed, wash and dress himself, and who teaches him to use a lavatory and take a bath. If the patient is confined

to her daily work and many women run a home and care for a family despite the handicap of a wheel chair

Importance of securing the co operation of the family
At the earliest possible moment, the patient's family should be included in the rehabilitation programme. The home conditions will be investigated by the almoner and steps taken to obtain any special equipment necessary, for example, a motor chair or

Fig 218

Fig 219

The first illustration shows a very useful walking machine for children. It consists of a canvas sack attached to a wheeled metal framework. The legs are placed through holes in the sack. Another walking machine is shown in Fig 219. This little boy learned to walk and ride a tricycle in spite of extensive paralysis of the trunk and all four limbs.

hand controlled motor car or the patient may be helped to find ground floor accommodation sometimes suspensory apparatus for lifting the patient from bed to chair or into a bath may be required. Needless to say the interest and co operation of the family is of inestimable value if only to lead the patient to feel that he is wanted. As soon as possible the patient is allowed home say for a week end and regular outings such as visits to the theatre are arranged.

Importance of the nurse's part in rehabilitation It would

almost always present in both types and the affected limbs become cold and blue.

Splintage is very carefully chosen for the individual patient. In cases of widespread paralysis, various appliances or combinations of appliances may be tried out before a satisfactory result is obtained. Even when no further recovery of muscle power is expected, efforts to improve the *functional use* of a limb are not relaxed.

Retentive splintage for different regions. *The upper limbs.* An abduction splint is occasionally ordered for paralysis of the shoulder muscles and plaster shells, "working splints" or some device such as the glove shown in Fig. 210 are used for the hand. Splintage for the upper limb is discarded as soon as possible, so that *functional use* can be encouraged.

Paralysis of the trunk muscles. Paralysis of the spinal muscles may necessitate a spinal support, which may be combined with an abdominal belt if weakness of the abdominal muscles causes an extreme lordosis, as shown in Fig. 140. In paralysis of the gluteus maximus, the spinal support may be strapped to two calipers in order to allow the patient to achieve the upright position (Fig. 220). The patient may be taught to walk on crutches though these may be replaced by sticks if the muscles of the upper limbs are strong. Unequal recovery of the muscles of the trunk may result in scoliosis. A block leather support such as is shown in Fig. 135 may then be ordered. Unfortunately no splintage has been devised which can overcome the waddling gait associated with paralysis of the gluteus medius and minimus.

Paralysed quadriceps necessitate a caliper to hold the knee in extension. If two calipers are worn, one ring must be at a higher level than the other to allow the limbs to pass each other comfortably in walking. Plaster shells or light aluminium splints may be worn at night.

Drop foot is controlled by an inside outside or double iron with posterior stops or a toe raising spring as shown in Fig. 274 with perhaps a plaster shell for night wear. Anterior stops are ordered if the calf muscles are affected, and in inverted or everted foot would require a T strap on the opposite side to the deformity.

Operative treatment. This may be ordered in the late



Re education in the ordinary acts of daily living is an important part of the treatment. In this instance an arrangement of slings and pulleys enables the patient to shave himself and to hold a book

to a wheel chair the lavatory should be accessible from one or both sides sometimes a pulley placed over the lavatory enables the patient to lift himself on to the seat. When the patient is discharged home special arrangements may be necessary in this connection.

Retentive splintage If there is still residual disability after a long period of convalescence combined with re education, retentive splintage may be ordered. It should be as light and simple as possible and it must be remembered that circulatory changes in the skin may predispose the patient to splint sores. Retentive plasters are not as a rule ordered as they are necessarily heavy and tax the patient's already weakened muscles too heavily. Also re education of muscle is well nigh impossible inside closed plasters. Extensive paralysis may result in shortened wasted limbs with slender rarefied bones and unduly mobile joints. This type of patient often becomes excessively thin but on the other hand there may be large deposits of subcutaneous fat due to the restricted activity and inability to take exercise. The last named type is particularly difficult to manage with regard to splintage. Circulatory changes are

almost always present in both types and the affected limbs become cold and blue.

Splintage is very carefully chosen for the individual patient. In cases of widespread paralysis various appliances or combinations of appliances may be tried out before a satisfactory result is obtained. Even when no further recovery of muscle power is expected, efforts to improve the *functional use* of a limb are not relaxed.

Retentive splintage for different regions. *The upper limbs.* An abduction splint is occasionally ordered for paralysis of the shoulder muscles and plaster shells "working splints" or some device such as the glove shown in Fig. 210 are used for the hand. Splintage for the upper limb is discarded as soon as possible, so that *functional use* can be encouraged.

Paralysis of the trunk muscles. Paralysis of the spinal muscles may necessitate a spinal support, which may be combined with an abdominal belt if weakness of the abdominal muscles causes an extreme lordosis as shown in Fig. 140. In paralysis of the gluteus maximus the spinal support may be strapped to two calipers in order to allow the patient to achieve the upright position (Fig. 220). The patient may be taught to walk on crutches though these may be replaced by sticks if the muscles of the upper limbs are strong. Unequal recovery of the muscles of the trunk may result in scoliosis. A block leather support such as is shown in Fig. 135 may then be ordered. Unfortunately, no splintage has been devised which can overcome the waddling gait associated with paralysis of the gluteus medius and minimus.

Paralysed quadriceps necessitate a caliper to hold the knee in extension. If two calipers are worn one ring must be at a higher level than the other to allow the limbs to pass each other comfortably in walking. Plaster shells or light aluminium splints may be worn at night.

Drop foot is controlled by an inside outside or double iron with posterior stops or a toe raising spring as shown in Fig. 274 with perhaps a plaster shell for night wear. Anterior stops are ordered if the calf muscles are affected and in inverted or everted foot would require a T strap on the opposite side to the deformity.

Operative treatment. This may be ordered in the late

stages Manipulations may be carried out (for example, on the foot) followed by a period of plaster fixation and re education

Operations on soft parts These may be —(1) *Tenotomy* or elongation of tight structures (for example, the tendo Achilles) followed by plaster fixation and re education (2) *Tendon transplants*, which allow a healthy muscle to do the work of a paralysed one, and to correct deformities (for example, the tibialis anticus is transplanted to the outer side of the foot to correct persistent inversion) If a tendon is transplanted it must be in alignment, strong enough for its new task, comparable in function to its predecessor and dispensable to the part from which it is taken (3) *Operations on bone* This is usually stabilisation of a flail joint (for example, the shoulder or foot) It provides a stable joint, function is greatly improved and splintage may be discarded Fusion of the spine may be advised if there is widespread muscle weakness with progressive scoliosis and operations to equalise the length of the legs are sometimes advised Supra condylar osteotomy of the femur is sometimes indicated for genu recurvatum

Lumbar sympathectomy may be performed if the trophic changes in the lower limbs become troublesome Sometimes the circulatory changes result in deep indolent ulcers which render the patient's life well nigh unendurable and which may necessitate amputation of the lower limbs An artificial limb can be fitted if the gluteal muscles are strong enough, otherwise the patient is restricted to a wheel chair existence

After-care When the patient is discharged from hospital the nurse must instruct the patient and his relatives with regard to the splintage and the care of the skin Splints boots and night splints if worn must fit well and be kept in good repair The patient must be well clothed and when the circulation in the lower limbs is very bad rabbit skin gaiters should be worn Chilblains must be guarded against and the patient warned against extremes of heat and cold If deformity of the thorax is present as a result of paralysed muscles the possibility of intercurrent disease such as bronchitis must be borne in mind Suitable education and employment is arranged so that the patient is not relegated to the chimney corner

Summary of treatment

Acute stage

- (1) Isolation
- (2) Rest, general and local, in a good position, support and perhaps splintage to prevent deformity
- (3) Physiotherapy — early passive movements to prevent joint stiffness, active movements as soon as possible
- (4) Treatment of complications

Convalescent stage

- (1) Intensive re-education, exercises in baths, etc
- (2) Retentive splintage, if required
- (3) Re-education for home and professional life
- (4) Operative procedures

stages Manipulations may be carried out (for example, on the foot) followed by a period of plaster fixation and re education

Operations on soft parts These may be —(1) *Tenotomy* or elongation of tight structures (for example, the tendo Achilles) followed by plaster fixation and re education (2) *Tendon transplants*, which allow a healthy muscle to do the work of a paralysed one, and to correct deformities (for example, the tibialis anticus is transplanted to the outer side of the foot to correct persistent inversion) If a tendon is transplanted, it must be in alignment, strong enough for its new task, comparable in function to its predecessor and dispensable to the part from which it is taken (3) *Operations on bone* This is usually stabilisation of a flail joint (for example, the shoulder or foot) It provides a stable joint, function is greatly improved and splintage may be discarded Fusion of the spine may be advised if there is widespread muscle weakness with progressive scoliosis, and operations to equalise the length of the legs are sometimes advised Supra condylar osteotomy of the femur is sometimes indicated for genu recurvatum

Lumbar sympathectomy may be performed if the trophic changes in the lower limbs become troublesome Sometimes the circulatory changes result in deep indolent ulcers which render the patient's life well nigh unendurable and which may necessitate amputation of the lower limbs An artificial limb can be fitted if the gluteal muscles are strong enough, otherwise the patient is restricted to a wheel chair existence

After care When the patient is discharged from hospital the nurse must instruct the patient and his relatives with regard to the splintage and the care of the skin Splints boots and night splints if worn, must fit well and be kept in good repair The patient must be well clothed and when the circulation in the lower limbs is very bad rabbit skin gutters should be worn Chilblains must be guarded against and the patient warned against extremes of heat and cold If deformity of the thorax is present as a result of paralysed muscles the possibility of intercurrent disease such as bronchitis must be borne in mind Suitable education and employment is arranged, so that the patient is not relegated to the chimney corner

Summary of treatment

Acute stage

- (1) Isolation
- (2) Rest, general and local, in a good position support and perhaps splintage to prevent deformity
- (3) Physiotherapy — early passive movements to prevent joint stiffness, active movements as soon as possible
- (4) Treatment of complications

Convalescent stage

- (1) Intensive re-education exercises in baths etc
- (2) Retentive splintage if required
- (3) Re-education for home and professional life
- (4) Operative procedures

CHAPTER XXIII

SPASTIC PARALYSIS

(Cerebral Palsy)

Symptoms and signs Deformities Mental changes Outline of
re education Physiotherapy Education Correction of deformity
Retentive splintage Operative treatment

THIS is a lesion of the upper motor neurone characterised by muscle spasm, loss of control and co ordination of movement, and deformity. It may be *congenital* or *acquired*.

(1) *The congenital type*, or "Little's disease" may be due to an error of development, but in many cases there is a history of difficult or precipitate birth, it is thought that injury to the cortex of the brain during labour is the most likely cause of the disease.

(2) *The acquired type* occasionally follows childish diseases (e.g. the specific fevers) when it may be due to an encephalitis. In later life it may be associated with disease of the brain or nervous system.

Distribution

One limb only—monoplegia

One upper and one lower limb—hemiplegia

Both lower limbs only—paraplegia

All four limbs—quadriplegia

Symptoms and signs The child may appear to be mentally retarded with a vacant face and loud cry, and severe cases bitterly resent examination. In early life it will be observed that the child is late in noticing his surroundings. He is slow in attempting to sit, to stand, to walk and talk, and indeed may never achieve these things if the lesion is very severe. Later intellectual enfeeblement may become more apparent, the child is difficult to manage and the gait, if attempted, will be obviously inco-ordinate. There may be stiffness of the whole limb or of muscle groups and deformity may be present due to contracture of spastic muscles. Any attempt to straighten the limb is resisted by muscle spasm and if one succeeds in straightening it the spasm returns immediately, it is released. The gait is

characteristic and is often of the scissors variety, one leg crossing over the other when the patient attempts to walk. When special movements are attempted all the affected muscles become spastic and the patient cannot use one set of muscles without another being stimulated so that movements are inco-ordinate.

It may be helpful to compare this condition with poliomyelitis in which the patient is unable to perform a movement because a group of muscles is paralysed. The spastic patient is unable to perform a movement not because a group of muscles is paralysed but because there is insufficient relaxation of opposing muscles. For example, the polio may not be able to extend the knee because of paralysis of the quadriceps the spastic cannot extend it because there is insufficient relaxation of the hamstrings. In both conditions, a muscle which is not balanced by an opponent of equal strength will not only pull a limb into a deformed position but will contract until the deformity becomes fixed.



Fig. ---
Spastic hemiplegia

Deformities As the child grows flexion contractures increase, the normal muscles atrophy and deformities become fixed. The limbs assume a characteristic position as described below.

Upper limbs The elbow is flexed, the forearm pronated, the wrist is flexed, and the thumb may be adducted and pressed into the palm by the flexed fingers, so that when asked to perform a movement the patient uncurls his hand finger by finger.

Lower limbs The hips are flexed adducted and internally rotated. The knees are flexed and the feet held in equinovarus.

The reflexes are exaggerated and facial tics are frequent. Sensory disturbances are rare. There may be involuntary movements of athetoid type which greatly interfere with the function of the limb and which are very distressing to the patient and his relatives. The hips may be dislocated by the muscle spasm and the patient is sometimes incontinent. Severe cases may become extremely thin though obesity in later life is not uncommon if there is great difficulty in getting about. Circulatory changes are nearly always present and the extremities become cold and blue. The speech may be affected, and there may be associated deafness, blindness, or difficulty in swallowing.

Mental changes vary between complete imbecility on the one hand to slight emotional instability on the other. The degree of intelligence must not be underrated. Many of these patients are highly intelligent, and in most of them the mentality is normal, but the physical disablement does not allow of its development especially if the speech is affected. Improvement of the physical condition is always matched by corresponding improvement in the intellect. *It is very important for the nurse to remember that in any event the patient is never so feeble minded as he may appear, and to conduct herself accordingly.*

Treatment The aim of treatment is the improvement of function by correction of deformity if required, and by physical and mental re education of the patient.

A quiet life in the company of other children is the ideal background to treatment, and this is often best achieved at a special centre. Often these patients are only admitted to orthopaedic hospitals when some specific deformity requires operative correction. On the other hand they may be admitted pending transfer to a special centre, or they may be mild cases which can be cared for at home and attend a normal school but for whom a period of training is indicated. On admission to a children's ward it is important that the patient is included in the conversation lessons games and other activities of his fellows. Patience perseverance and unfailing good humour on the part of the nurse is essential. She has an important role in re educating the patient in the ordinary acts of living, so that he may become independent of others. On admission the patient is often dirty difficult and refractory. The nurse with other members of the team, will set herself out to win his confi

dence and to teach him obedience and self control. It is important to remember that in most cases progress will be very slow, defective sight or hearing must be treated and speech therapy is often necessary. The patient must never be frightened, spastic limbs must be handled gently firmly and smoothly never in an abrupt or jerky manner. Pressure sores are very liable to occur because of the impaired nourishment and mobility of the limbs. These patients are very sensitive to cold and bear pain badly.

Outline of re education. Interpretation and ingenuity are often required to devise suitable aids to function for each individual patient and endless tact and patience to teach him to use them. Often it is less disturbing to ward routine if the patient is treated as a helpless individual and everything done for him. Unless he is otherwise ill, such as when recovering from an operation, this should be discouraged. For example eating a meal may be a lengthy and messy procedure and the nurse is sorely tempted to feed the child. Except in very severe cases training in the use of special equipment, if indicated, such as a spoon with a large handle, will enable the patient to feed himself. In this connection, it is important to see that food is not 'bolted' and that the patient does in fact receive an adequate diet.

Toilet training is important if the patient is confined to bed for some reason bedpans are given in the usual way, otherwise regular visits to the lavatory are instituted. Control of the bladder and bowel is often learned very slowly. It is best to ignore a wet bed, and praise a dry one—these patients respond well to encouragement and praise. Sometimes special equipment such as a toothbrush with a padded handle or a long handled brush or comb is required, and the patient is encouraged to take an interest in his appearance.

Aids to walking. Sometimes splintage is required such as a caliper or a double iron. The indication for these will be discussed later. The patient may commence re education in walking between parallel bars, or in a walking machine as shown in Figs 217, 218, 219.

Physiotherapy. This plays a very important part in the treatment, and the wholehearted co operation of the physiotherapist is essential. Exercises should be simple and rhythmic.

The reflexes are exaggerated and facial tics are frequent. Sensory disturbances are rare. There may be involuntary movements of athetoid type which greatly interfere with the function of the limb and which are very distressing to the patient and his relatives. The hips may be dislocated by the muscle spasm, and the patient is sometimes incontinent. Severe cases may become extremely thin, though obesity in later life is not uncommon if there is great difficulty in getting about. Circulatory changes are nearly always present, and the extremities become cold and blue. The speech may be affected, and there may be associated deafness, blindness, or difficulty in swallowing.

Mental changes vary between complete imbecility on the one hand to slight emotional instability on the other. The degree of intelligence must not be underrated. Many of these patients are highly intelligent, and in most of them the mentality is normal, but the physical disablement does not allow of its development especially if the speech is affected. Improvement of the physical condition is always matched by corresponding improvement in the intellect. *It is very important for the nurse to remember that in any event the patient is never so feeble minded as he may appear, and to conduct herself accordingly.*

Treatment The aim of treatment is the improvement of function by correction of deformity if required, and by physical and mental re-education of the patient.

A quiet life in the company of other children is the ideal background to treatment, and this is often best achieved at a special centre. Often these patients are only admitted to orthopaedic hospitals when some specific deformity requires operative correction. On the other hand they may be admitted pending transfer to a special centre, or they may be mild cases which can be cared for at home and attend a normal school but for whom a period of training is indicated. On admission to a children's ward, it is important that the patient is included in the conversation, lessons, games and other activities of his fellows. Patience, perseverance and unfailing good humour on the part of the nurse is essential. She has an important role in re-educating the patient in the ordinary acts of living so that he may become independent of others. On admission the patient is often dirty, difficult and refractory. The nurse with other members of the team, will set herself out to win his confi-

and the patient must be taught to relax. Warm baths are very valuable. As improvement begins, simple games and exercises which require purposeful coordinated movements are introduced. Fatigue must be avoided and several short sessions daily are better than one which is prolonged until both the patient and the physiotherapist are tired and irritable.

Passive movements as such are never given as they cause severe pain and increase the spasm, though special manipulations may be employed to coax a joint into a corrected position during treatment by the physiotherapist. A limb may be passively stretched for splintage to be applied and retained in the desired position, but no intermittent stretch is ever put on a spastic muscle.

Education is of vital importance and the school teacher has an important part to play. Again, special equipment is often required for example to enable the patient to sit at a table for lessons and games. Fig. 224 shows how a patient can be seated on an ordinary low chair and the limbs held in a good posture by means of strips of stockinette such as is used to cover the skin beneath plaster casts. Or the thighs are held to the seat of the chair by straps as shown in Fig. 225 or separated by a wooden bar as in Fig. 226. In this illustration the patient is shown wearing below knee irons and a wooden strut is placed on either side of each foot to maintain good alignment. If he is able to stand (and this should be encouraged for at least a short time each day) a "standing table" with a cut out portion as shown in Fig. 227 is useful. Alternatively he may stand in a circle cut in the centre of a wooden table. This is very useful for play time. As in the normal child play is necessary to development and toys are specially chosen for the individual patient. For example, he may handle large building blocks to begin with and progress to smaller ones, he learns to use a large thick pencil and then one of normal size.

Correction of deformity This is approached with caution. As a rule, interference is only indicated if a deformity seriously interferes with function. For example, adduction contracture at the hip or contracture of the tendo Achillis may prevent the patient from walking. Deformity may be corrected by *conservative* or *operative* means. Conservative treatment consists

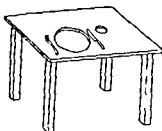

Fig 223

Holes cut for plate and cup prevent them from sliding about the table when eating is attempted

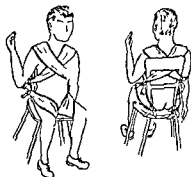

Fig 224

A good sitting posture can be achieved by means of stockinette slings passed round the shoulders and thighs, as shown



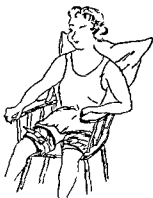

Fig 225

Adductor spasm can be overcome by means of straps fixed to the seat of the chair



Fig 226

In this illustration the thighs are separated and the legs held in good anatomical alignment by means of wooden struts fixed to the chair. The patient also wears double below knee irons

Fig 227:
A standing table. The child is placed in the curved portion facing the table and his back is supported against a wall



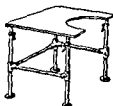

and the patient must be taught to relax. Warm baths are very valuable. As improvement begins simple games and exercises which require purposeful coordinated movements are introduced. Fatigue must be avoided and several short sessions daily are better than one which is prolonged until both the patient and the physiotherapist are tired and irritable.

Passive movements as such are never given as they cause severe pain and increase the spasm though special manipulations may be employed to coax a joint into a corrected position during treatment by the physiotherapist. A limb may be passively stretched for splintage to be applied and retained in the desired position but no intermittent stretch is ever put on a spastic muscle.

Education is of vital importance and the school teacher has an important part to play. Again special equipment is often required for example to enable the patient to sit at a table for lessons and games. Fig. 224 shows how a patient can be seated on an ordinary low chair and the limbs held in a good posture by means of strips of stockinette such as is used to cover the skin beneath plaster casts. Or the thighs are held to the seat of the chair by straps as shown in Fig. 225, or separated by a wooden bar as in Fig. 226. In this illustration the patient is shown wearing below knee irons and a wooden strut is placed on either side of each foot to maintain good alignment. If he is able to stand (and this should be encouraged for at least a short time each day) a "standing table" with a cut out portion as shown in Fig. 227 is useful. Alternatively he may stand in a circle cut in the centre of a wooden table. This is very useful for play time. As in the normal child play is necessary to development and toys are specially chosen for the individual patient. For example he may handle large building blocks to begin with and progress to smaller ones, he learns to use a large thick pencil and then one of normal size.

Correction of deformity This is approached with caution. As a rule interference is only indicated if a deformity seriously interferes with function. For example adduction contracture at the hip or contracture of the tendo Achilles may prevent the patient from walking. Deformity may be corrected by *conservative* or *operative* means. Conservative treatment consists

of splintage which holds the limb in a correct position, for example when walking. Or it may be worn only at night and removed for periods during the day for re education to be carried out. In any case, it should never be so rigidly applied as to produce permanent stiffness of the joints, thereby defeating the whole object of the treatment, i.e. the improvement of function. In case such splintage should be ordered, its application and care is described.

Upper limbs Deformity is first of all corrected by means of repeated plaster fixation. The limb is held by the surgeon in as much supination of forearm and dorsiflexion of wrist as can be obtained and an above elbow plaster applied. Successive plasters are thereafter applied, gaining more correction each time and the position held for six to eight weeks. Thereafter, free use is encouraged, with particular attention to re education of the supinators and extensors. A plaster night shell may be ordered, holding the forearm in supination, the wrist in dorsiflexion and the thumb in opposition.

Lower limbs To correct adduction of the hip and flexion of the knee, Thomas' bed splints with below knee extensions are applied and tied out to the sides of the bed to overcome the adductor spasm. The splint is applied in the usual way, the extensions tied and the knee is gently brought down on to the splint and bandaged firmly. Bandages and extensions must be kept tight so that correction is constantly maintained. Plaster shells may be used in conjunction with the bed splint, to hold the feet at a right angle. All areas subjected to pressure (e.g. the areas under the bed splint ring) must be treated carefully from the moment splintage is applied, particularly if the patient is incontinent. Sedatives may be ordered for the relief of pain and every effort should be made to make the patient comfortable. *An air ring may be used and the patient is most comfortable if his head and shoulders are raised on pillows. The heels must not press into the bed, and the weight of the bedclothes must be supported.*

Retentive splintage usually consists of two calipers combined with outside T straps and posterior stops (Fig 48). One caliper should be a little longer than the other. In severe cases, a spinal support and even a collar may be necessary, and an attempt may be made to teach the patient to balance on crutches.

which later may be exchanged for walking sticks as co-ordination improves. Correct balance must always be taught before walking is attempted. Above knee night shells may be worn and these can be tied out to the sides of the bed to maintain abduction of the hips. In cases where equinovarus of the feet is the main problem double or inside below knee irons may be ordered, with outside T straps and posterior stops, and plaster shells for night wear.

Operative treatment is undertaken with caution. Operations may be performed on the following structures —(1) Peripheral nerves. (2) Muscles or tendons.

(1) **Operations on peripheral nerves** *Stoefel's operation*. In this operation, the nerve supply to an individual muscle or group of muscles is cut off by section of appropriate nerves. After this, the limb is held in the corrected position and re-education is carried out. *Obturator neurectomy* may be performed to overcome adductor spasm. The patient is usually nursed in two bed splints with the lower limbs in wide abduction for four to six weeks. Skin extensions are usually necessary. Re-education is commenced as soon as possible, and calipers may be ordered, with plaster shells for night wear.

(2) **Operations on muscles and tendons** *Division of the pronator radialis teres* is followed by plaster fixation in full supination for six to eight weeks. *Tenotomy of the adductors* requires fixation in wide abduction by means of a frame or two bed splints for six to eight weeks. *Tenotomy of the hamstrings* may be performed to overcome flexion of the knee. A bed splint with skin extensions is usually required post-operatively and a caliper may be ordered. *Open elongation of the tendo achilles* is followed by plaster fixation just below the right angle for eight to sixteen weeks. A double iron with posterior stops may be ordered, and a plaster shell for night wear.

Post-operative nursing care. The nurse must remember that even minor operations on spastic patients are always attended by a considerable amount of shock. The patient must be kept warm at all times and the extremities observed carefully for signs of circulatory interference. Pressure sores must be guarded against and the position desired by the surgeon maintained continuously.

In all cases, re-education is commenced as soon as possible

and continued over a long period. Correction of deformity is only a prelude to the *real* treatment, which is the physical and mental re-education of the patient.

After care On discharge the patient or his relatives must understand the management of splintage, if worn. Suitable education and companionship is arranged, and as physical and mental re-education must be continued over a long period, the intelligent co-operation of a devoted mother is of inestimable value.

CHAPTER XXIV

INJURIES OF BONES AND JOINTS

Fractures. Predisposing cause of fracture. Exciting cause of fracture. Classification of fracture. Clinical signs. Radiographic examination. Union of fracture. Factors which influence rate of union. The treatment of fracture. Principle of treatment. Reduction. Immobilisation. External splintage. Traction and countertraction. Extent of splintage. Internal splintage. Restoration of functional activity. Importance of the nurse's part in restoration of functional activity. Summary of treatment directed towards restoration of functional activity. The complications of fracture. Slow union. Non union. Malunion. Adhesions and joint stiffness. Prevention. Exercise. Active use. Oedema in the later stage of treatment. Supporting bandage. Vascular complication. Volkmann's ischaemic contracture. Clinical features. Prevention. Treatment. Later treatment. Ischaemic contracture in the lower limb. Gangrene. Myositis ossificans. Treatment. Injuries to nerves. Injuries to vital organs. General complications.

A BRIEF description of the commoner injuries of bones and joints is included in this book because the treatment of such lesions is an integral part of an orthopaedic service and cannot be regarded as a separate entity. The principles of treatment which have already been described in connection with other orthopaedic conditions also apply to the conditions discussed in the ensuing chapters. These include fractures, dislocations and injuries to soft tissues such as tendons and ligaments. The last named may be of equal or even greater importance than injuries of bone, because in the absence of proper treatment the period of disability is likely to be prolonged.

With regard to nursing care in traumatic lesions, the reader will frequently find herself referred back to other chapters. This is to avoid wearisome repetition. For example the nursing care of a patient wearing a Thomas' bed splint is described in detail in the chapter dealing with tuberculosis of the knee joint. The reader is referred in particular to Chap. IV, which deals with plaster of paris technique.

FRACTURES

A fracture is a solution in continuity of a bone, usually as a result of external violence.

Predisposing causes of fracture include the following —

Age Children and old people are prone to fractures, the former because of their unsteady gait, the latter because their bones are atrophic and brittle

Sex Up to the age of fifty years, fractures are more frequently sustained by men than by women, because of the hazards of their occupations, after the age of fifty years, they are more commonly sustained by women

Pathological fractures may be due to the following conditions —

(a) Atrophy of bone, as seen in the paralysed limb or in ankylosis of a joint

(b) Diseases of the nervous system such as poliomyelitis

(c) General bone diseases, such as Paget's disease, rickets, or osteogenesis imperfecta

(d) Local bone diseases such as tumours, cysts or osteomyelitis

Exciting causes of fracture *Direct violence* In this, the injuring force is applied directly to the bone, and a fracture occurs at the site of impact. A fracture of this type is usually transverse and is liable to be comminuted or compound

Indirect violence The force is not applied directly to the bone but is transmitted along some other part of the body, for example, the clavicle may be fractured by a fall on the outstretched hand. The fracture is usually oblique or spiral and is less likely to be comminuted or compound

Muscular violence may be sufficient to produce a fracture, as when the patella is fractured by a violent contraction of the quadriceps in attempting to avoid a fall

Classification of fractures *A closed or simple fracture* is one in which the skin is unbroken and there is no communication between the fracture site and the external air

An open or compound fracture is one in which the skin or mucous membrane is lacerated to form a communication between the fracture site and the external air

An incomplete fracture is one in which the continuity of the bone is not entirely interrupted. The commonest example of this is the *greenstick fracture* which occurs in young subjects (Fig 228)

A complete fracture is one in which continuity of the bone

is entirely interrupted. It is further described according to the direction of the line of fracture, as explained below (Fig 228.)

A *transverse fracture* is one directly across the bone. It is often due to direct violence.

An *oblique fracture* is one in which the fracture line runs obliquely. It is due to indirect violence.

A *spiral fracture* is one in which the fracture line runs in a spiral. It is due to indirect violence combined with torsional strain.

A *longitudinal fracture* splits the bone lengthwise.

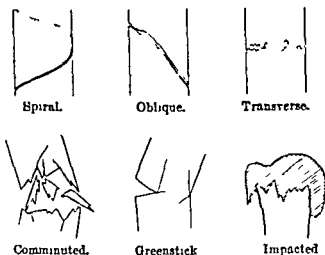

Fig 228

Types of fracture (Naylor)

T shaped and Y shaped fractures split the bone in the directions signified by the letters. They are most commonly seen at the lower end of the humerus or femur.

An *abduction or adduction fracture* is one in which the distal fragment is abducted or adducted in relation to the proximal fragments.

A *comminuted fracture* is one in which one or both fragments is broken into small pieces.

An *impacted fracture* is one in which one fragment is driven into the other and is thus stable as in a Colles' fracture.

A *multiple fracture* is one in which there is more than one separate fracture in the same bone.

A *complicated fracture* is one which involves some other

organ, such as a nerve blood vessel or underlying structures, for example, the bladder may be injured in fracture of the pelvis, or the lung in fracture of the ribs

Fracture separation of epiphysis occur in young subjects, when the bone gives way through the epiphysal cartilage. A metaphyseal fragment is usually detached with the epiphysis

The clinical diagnosis of fracture is based on the following findings —

(1) *The history of injury*

(2) *Signs of local trauma* These may include pain, tenderness, swelling, bruising and blistering of the skin

(3) *Loss of function of the part*

(4) *Deformity* may or may not be present. It is caused by the direction of the violence by the weight of the limb, or by muscular contraction. *Displacement of fragments* is described according to their position. There may be angulation, lateral displacement or longitudinal displacement (over riding). Rotational displacement may also be present

(5) *Localised bone tenderness* This is important because it may be the only sign present—for example, in fractures of the carpal scaphoid

(6) *Soft tissue injuries* A fracture may be accompanied by damage to skin to ligaments, blood vessels nerves, or to underlying soft structures

(7) *Unnatural mobility* is the abnormal movement at the fracture site which may be elicited by rough handling. This may be accompanied by *crepitus* (grating sounds) and should not occur if the limb is held securely

Radiographic examination is carried out in every case of suspected fracture, as none of the above signs may be present. Antero posterior and lateral views of the part are required. An oblique view is necessary for the scaphoid, and may be repeated after an interval. Radiographs with a joint in different positions may be ordered for example, in injuries to the ankle

Union of fractures Union of a fracture in the first instance is by granulation tissue. The haematoma between the bone ends is invaded by calcium salts and transformed into a form of immature bone called *callus*. Eventually the callus matures and becomes fully formed bone by the action of the

bone cells. Irregular masses disappear, and the bone regains its normal shape.

Factors which influence rate of union (1) *Individual variations* are manifest in the rate of healing of bone as in any other body tissue so that no arbitrary time limit can be laid down for the rate of healing of a fracture.

(2) *The age of the patient* The younger the patient the more quickly the fracture unites and vice versa.

(3) *The type of fracture* Oblique and spiral fractures unite more rapidly than transverse fractures. Impacted fractures unite more rapidly than those in which there is a wide gap between the bone ends.

(4) *The presence of infection* In infected fractures union is retarded by the associated hyperemia and decalcification of the bones.

(5) *The blood supply of the fragments* If both fragments have a good blood supply firm rapid union is expected. If one fragment is deprived of its blood supply union will be slow. If both fragments are deprived of blood supply, union will be very slow.

THE TREATMENT OF FRACTURES

Three main principles of the treatment of fractures are described —

(1) *Reduction*

(2) *Immobilisation*

(3) *Restoration of functional activity*

(1) **Reduction** This consists of correction of deformity and restoration of anatomical relationships. It is achieved by the following means —

(a) *Manipulation* The fracture is reduced by deliberate manipulation by the surgeon's hands. Manual traction is often required. This is the method of reduction in the vast majority of fractures and may be performed under general or local anaesthesia. It is usually performed forthwith, unless there is severe shock, haemorrhage or gross swelling of the part, even then, manipulation is attempted as soon as possible because as time goes by reduction becomes increasingly difficult as the bone ends become adherent in a deformed position.

(b) *Operative reduction* is employed if manipulative reduction has failed or is likely to fail, or if re displacement has occurred or is likely to occur

Check X rays Reduction is confirmed by X rays which are repeated from time to time according to the surgeon's orders. In general, some lateral displacement in the shaft of the long bones may be considered unimportant, provided that there is no overriding, angulation, or rotation of the fragments

(2) *Immobilisation* is the means by which reduction is maintained. It must be adequate, uninterrupted, and retained for a sufficient length of time to allow the fracture to unite. Immobilisation is provided by the following means —

(a) External splintage (b) Internal splintage

(a) *External splintage* *Plaster of paris* is used in a large number of cases. The application and care of plaster casts has already been described in Chap IV

Splints (Chap V) are of varying types and in many cases have been superseded by plaster casts. Wooden splints may be used in first aid and metal back splints, club foot shoes and cock ups provide useful pre operative fixation. Splints of the aeroplane type may be ordered for shoulder injuries and Thomas' bed splint is widely used in the treatment of injuries to the lower limb

Traction and counter traction is used in unstable fractures in which there is a tendency to overriding. For example in oblique fractures of the femur the pull of powerful muscles on the upper and lower fragments must be resisted. A description of the various types of traction and counter traction will be found in Chap II

Extent of splintage Only essential joints are immobilised, but as a rule the joints above and below the site of fracture must be immobilised. Notable exceptions to this rule are two of the commonest fractures i.e. a Colles' fracture at the wrist, and a Pott's fracture at the ankle

(b) *Internal splintage* may consist of a bone graft, a screw, a plate and screws, a Smith Petersen pin, or a Kuntscher nail

(3) *Restoration of functional activity* This means the restoration of full use of the limb. The most perfect union of a fracture in the most perfect position will not benefit the patient

if he is afterwards unable to use the limb. Treatment directed towards the restoration of functional activity is commenced as soon as reduction and immobilisation of the fracture has been achieved, and includes not only the injured limb itself, but all other parts of the body whose function may be impaired by the immobilisation necessary for healing of the fracture. For example, a patient whose wrist is immobilised in plaster for a Colles' fracture is given exercises not only for the fingers but for the elbow and shoulder, so that stiffness of these joints will not hinder the function of the limb. A patient confined to bed for fracture of the femur or tibia is given exercises for all joints other than those immobilised. In addition he is encouraged to move about in bed as much as possible so that not only is functional activity encouraged, but the complications which attend prolonged bed rest are prevented.

Importance of the nurse's part in the restoration of functional activity Formal exercises are given by a physiotherapist, but the nurse must encourage her patient in activity of body and mind by her own attitude, and by helping him to do things for himself. The development of a nice judgment between what must be done for the patient to ensure his comfort and well being, and what in his own interests he must do for himself is an essential part of the orthopaedic nurse's equipment. Each case is considered individually, and whilst no pains are spared to make the patient comfortable in bed, one must remember that the effort entailed in washing, teeth cleaning, hair brushing, etc. is actually beneficial to the patient, always provided he is not so young, so old, so feeble or so ill as to be unable to perform these offices for himself.

Summary of treatment directed towards the restoration of functional activity (a) Active exercises and full use of joints not immobilised

(b) Active exercises for the affected part when immobilisation has ceased

(c) The avoidance of massage and passive stretching

(d) The prevention of oedema when splintage is discarded

THE COMPLICATIONS OF FRACTURES

The complications of fracture include the following —

(1) Slow union, non union, mal union

- (2) Adhesions and joint stiffness
- (3) Vascular complications
- (4) Myositis ossificans
- (5) Injuries to nerves
- (6) Injuries to vital organs
- (7) General complications

(1) **Slow union** is said to be present when the fracture does not unite within the expected time. It may be due to the following —

- (a) Incomplete reduction
- (b) Inadequate or interrupted immobilisation
- (c) Excessive traction
- (d) Loss of blood supply to one or both fragments
- (e) Infection
- (f) Interposition of soft parts, for example, muscle flaps

In fractures in which slow union is inevitable, for example in fractures of the scaphoid with impairment of the blood supply the surgeon will warn the patient to expect a long period of immobilisation. The nurse will refrain from making prophecies as to how long immobilisation will continue however heartening they may be to the patient. The patient who has been told by a nurse that his fractured scaphoid will require only *eight weeks'* immobilisation and finds his wrist still immobilised after *eight months* is apt to lose faith in the nurse.

The nurse should take special note of the words '*inadequate or interrupted immobilisation*'. In recent fractures, special care is needed in adjusting splintage and in bivalving plasters. In lower limb fractures, the patient must not walk in a bivalved plaster. If he must be moved, he is lifted on to a trolley, moving the body and the affected limb as one unit avoiding the slightest unguarded movement. If a wheel chair is used the limb is supported on a plank placed on the seat. *In no circumstances will the nurse remove a splint or plaster completely without permission from the surgeon.*

Non union is said to be present when the bone ends are sclerotic rounded off and the gap between them is filled by dense fibrous tissue. A false joint may be present at the fracture site. Non union may be due to any of the aforementioned factors.

Treatment is operative and consists of freshening or drilling

of fractured bone surfaces with or without a bone graft. Immobilisation is then continued until union is sound.

Mal union is said to be present when the fracture has united in a deformed position. Operative treatment may be advised if the deformity interferes with the function of the limb.

(2) **Adhesions and joint stiffness** may be due to the following —

(a) Failure to exercise joints not immobilised

(b) Inactivity and disuse of joints once immobilisation has ceased

(c) Allowing movements of damaged joints too early, before torn tissues have healed

(d) Passive stretching to a stiff joint

Prevention of adhesions and joint stiffness. *Active exercises.* Specific exercises will be enumerated in connection with individual fractures. They are usually supervised by a physiotherapist, but their vital importance must be appreciated by the nurse. She will report to the surgeon any patient who cannot or will not perform his exercises. Exercises not only prevent stiffness of the joints which are not immobilised, they actually help to prevent stiffness of the joint which is immobilised. The contraction and relaxation of the muscles maintain their tone and ensures a free blood supply to the healing bone.

Active use. As soon as possible active use of the limb is encouraged. This is important, as the patient does not then forget how to use the limb. In upper limb fractures the hand is used for all ordinary purposes short of wetting the plaster. In lower limb fractures the surgeon will order a walking plaster as soon as possible. The patient is taught a normal heel and toe gait and encouraged to follow his every day pursuits. When splintage is discarded, exercises to restore full functional use of the joints which have been immobilised are introduced and continued until recovery is complete.

Passive stretching is forbidden. Any necessary manipulation will be carried out by the surgeon. Nurses and others must resist the temptation to apply passive stretching to a joint at any stage during the treatment.

Oedema of the extremities is not a contra-indication to exercises. Rather it is an added indication. In addition to active

exercises, the limb should be elevated, if necessary with the patient in recumbency

Oedema in the later stages of treatment As a rule, oedema of the upper limb does not occur after removal of plaster, provided that exercises and functional use have been conscientiously carried out. In the lower limb, however, removal of the rigid support may cause oedema, especially towards the end of the day. This is very likely to occur in middle aged and elderly patients in whom the tone of the muscles is insufficient to maintain the circulation against the force of gravity. This oedema must be prevented by a supporting bandage which is applied immediately on removal of plaster. If oedema is already present, the limb must be elevated until it subsides.

Supporting bandages are applied from the web of the toes to just below the knee. There must be no gaps in the bandage otherwise the tissues will bulge through the gaps when swelling occurs. It is also important that the foot is held at the right angle when the bandage is applied, so that wrinkling in front of the ankle joint is avoided. An *elastoplast* bandage is frequently ordered. It may be applied inside out if the skin is sensitive. *Viscopaste* bandage is less irritating to the skin. It must be covered with a gauze bandage before the stocking is put on. *Ichthyopaste* bandage is even less irritating but it has a disagreeable smell and requires to be soaked in water before application. *Unna's paste* bandage is applied by melting down the paste painting it on to the limb and covering the limb with a gauze bandage. another layer of paste and another bandage completes the dressing. If an above knee plaster has been worn, a crepe bandage is applied to the knee.

(3) **Vascular complications** These include rupture of arteries, traumatic arterial spasm or traumatic aneurism. Partial occlusion of the blood supply to a limb causes ischaemia, complete occlusion causes gangrene.

Volkman's ischaemic contracture

This is a dreaded complication of injuries to the elbow and forearm. It is most common in supracondylar fracture of the humerus, dislocation of the elbow or fracture of the forearm in its upper one third. It is due to irritation or injury to the brach

ial artery, in response to this irritation or injury, there is reflex spasm, not only of the main artery, but of the collateral vessels, so that the blood supply to the muscles is severely diminished. Volkmann's ischaemic contracture may follow slight injuries as well as severe ones and may even be due to constriction by a bandage, splint plaster or tourniquet, or to compression of the artery by flexion of a swollen elbow. For this reason, cases of injury to the elbow or forearm are frequently detained in hospital for observation until it is certain that the circulation in the limb is unimpaired.

Fig. 229

A severe case of Volkmann's ischaemic contracture (Watson Jones)

Clinical features The first sign of the onset of this condition is absence of the radial pulse. The surgeon will palpate the radial artery before splintage is applied, thereafter, it is palpated at ten minute intervals in cases in which it is not covered. The fingers are also inspected at ten minute intervals, they become cold, swollen and either cyanosed or pale. They are held in slight flexion and cannot be completely extended. Any attempt to straighten the fingers causes pain in front of the forearm. The patient may complain of severe burning pain in the forearm and hand but the onset is often painless. If arterial spasm is not relieved within six or eight hours the muscles die, and become matted, fibrosed and contracted, their power is then lost, never to be completely regained. The nerves

degenerate, even if uninjured at the primary injury, and the fingers become anaesthetic and fixed in a flexed position. Eventually the typical contractures occur, the picture is one of a combined median and ulnar nerve palsy, with hyperextension of the metacarpophalangeal joints, flexion of the interphalangeal joints, wasting of the intrinsic muscles of the hand and of the muscles of the thenar and hypothenar eminences. This results in severe crippling of the limb (Fig 229)

Importance of immediate measures to prevent this complication

The importance of unceasing vigilance and frequent examination of the fingers after treatment for elbow or forearm injuries cannot be too heavily stressed. Do not attempt to heat the limb by applying hot water bottles or by placing the patient near a radiator or fire. Elevate the limb, keep the patient warm, and *if any of the aforementioned signs are noticed, inform the surgeon at once. Delay is dangerous, and may result in permanent crippling of the limb.*

Treatment. (a) The front half of the plaster or the encircling bandage is removed.

(b) If the fracture is still unreduced, further manipulation is performed.

(c) If the elbow has been flexed, the degree of flexion is reduced if necessary to below the right angle.

(d) If these measures fail to relieve the symptoms promptly spasm of the artery may be relieved by blocking the sympathetic nerve supply to the limb by the injection of novocain. Alternatively operative exploration of the artery is performed. A damaged portion of the artery may be excised.

Later treatment. If the arterial spasm is relieved, and the symptoms disappear treatment proceeds as described for individual fractures. In established cases later treatment is aimed at improving the function of the limb by correction of deformity and re-education of such muscles as are spared.

Correction of deformity. Flexion of the wrist is corrected first, either by successive plasters gaining a little more correction each time or by wedging the plaster. When about 20° or 40° dorsiflexion of the wrist has been obtained it is held on an anterior plaster slab and the fingers are immobilised on wooden

spatula splints until extension is obtained. Alternatively, finger stalls attached to traction loops incorporated in a wrist plaster may be ordered.

Physiotherapy is ordered to restore as much muscle power as is possible and to minimise contracture. Considerable improvement of function may take place over a long period.

Operative treatment. In the late stages operations on soft tissues such as a muscle slide of the forearm flexors, or lengthening of tendons in the lower forearm may be performed. Operations on bones include arthrodesis of the wrist or shortening of the forearm bones.

Ischaemic contracture in the lower limb. Damage to the femoral or popliteal artery in injuries of the lower limb may produce arterial spasm and partial occlusion of the blood supply. The changes already described in connection with ischaemia in the upper limb occur with fibrosis of the muscles and rigid clawing of the toes. Anaesthesia of the foot may be very troublesome and give rise to ulceration of the skin.

Treatment proceeds on the same lines as described for ischaemia in the upper limb.

Gangrene due to total obliteration of the blood supply, is as a rule more likely to occur in the lower limb than ischaemia.

Treatment may consist of amputation of the limb. In any case of incipient gangrene, keep the patient as warm and comfortable as possible but do not attempt to heat the limb itself. In fact, the surgeon may give orders for it to be exposed to cold air or even encased in ice.

(4) **Myositis ossificans**. Traumatic ossification occurs in injuries in which there is tearing of the periosteum from the bone by avulsion of soft tissue attachments. There is a subperiosteal haematoma which may be disseminated into surrounding tissues. New bone is laid down in the haematoma so that bony masses are formed which may limit the movement of a joint. Traumatic myositis ossificans is most frequently seen after dislocation of the elbow in childhood, especially if reduction is delayed or if passive stretching to the joint further tears the periosteum and disturbs and disseminates the haematoma. The ossification is first seen on radiographs as a shadow in the soft tissues in front of the joint, which may then be converted into a block of bone.

Treatment This complication is avoided by —

(a) Prompt reduction of the dislocated joint

(b) Retaining immobility for sufficient time for the periosteum to become firmly adherent to bone and for soft tissue injuries to heal

(c) Allowing the joint movement to recover by the patient's own active exercise, not by passive stretching

Operative treatment Evulsion of spurs or blocks of bone may be performed at a late stage of treatment

(5) *Injuries to nerves* may occur at the time of accident or be a late sequel. Peripheral nerve lesions are described in Chap. XXIX

(6) *Injuries to vital organs* may occur as a complication of fracture. For example, the bladder may be damaged in fracture of the pelvis

(7) *General complications* include hypostatic pneumonia, renal calculi, bed sores, fat embolism, thrombosis and embolism. Hypostatic pneumonia occurs most commonly in elderly patients. It should be prevented by nursing the patient in the sitting position (when possible) or by frequent change of position in bed. Breathing exercises may be ordered. Renal calculi are also prevented by movement in bed and by the administration of copious fluids. Bed sores are prevented by change of position and by scrupulous care of the skin from the first moment. Fat embolism is thought to be due to the liberation of fat from the marrow cavity of a broken bone into the circulating blood stream. The fat embolus may settle in the lungs, causing respiratory symptoms or in the brain causing delirium, coma and death. Thrombosis or embolism is prevented by movement in bed and by forbidding the use of pillows under the knees. Pain or swelling in the leg must be reported to the surgeon at once. Treatment consists of the administration of substances which retard the clotting of blood such as Heparin. Such treatment is controlled by blood coagulation tests.

CHAPTER XXV

INJURIES OF THE UPPER LIMB

The aim of treatment Stiffness of the shoulder Shoulder exercises Injuries to the shoulder Supraspinatus tendonitis Rupture of the supraspinatus tendon Rupture of the biceps tendon Fracture of the clavicle Treatment by figure of eight bandage Three handkerchief method Dislocation of acromio clavicular joint Treatment by Jones' strapping Fracture of the scapula Fracture of the great tuberosity of the humerus Treatment Fracture of the neck of the humerus Treatment Dislocation of the shoulder Treatment Dislocation of the shoulder with fracture of the great tuberosity Fracture dislocation of the shoulder Recurrent dislocation of the shoulder Tennis elbow Supracondylar fracture of the humerus Treatment Fracture of the head of the radius Fracture of the olecranon Displacement of the epiphysis of the external condyle of the humerus Displacement of the internal condyle of the humerus Dislocation of the elbow Fracture dislocation of the elbow Fractures of the forearm Complete fracture of shafts of radius and ulna Monteggia fracture Fracture shaft of radius with inferior radio ulnar dislocation Injuries to the wrist and hand Sprain of the wrist Traumatic tenosynovitis Tendonitis stenosis Colles fracture Treatment Finger exercise Shoulder exercise Treatment by metal splinting Rupture of the tendon of the extensor longus pollicis Displacement of lower radial epiphysis Fracture of the capitoid Treatment Dislocation of the lunate Injury to the fingers and hand Sprain of finger or thumb Rupture of ligaments Dislocation of a metacarpophalangeal joint Bennett's fracture dislocation of the thumb Fracture of the shaft of the metacarpal Fracture of the neck of the metacarpal Fracture of proximal phalanges of the fingers Mallet finger Treatment in plaster Sudeek's atrophy Dupuytren's contracture Trigger finger Trigger thumb

FRACTURES of the upper limb may be caused by direct violence or, more frequently, by indirect violence, such as a fall on the outstretched hand

The aim of treatment in injuries to the upper limb is to restore movement of the joints, because this is essential to the function of the limb, conversely, in the lower limb stability rather than mobility of the joints is the chief functional demand The treatment of fractures of the upper limb is therefore greatly influenced by the age of the patient In middle aged and elderly patients, the immobilisation necessary to ensure union in a perfect position would in many cases result in stiffness of the joints, so that the function of the limb as a whole would be seriously impaired

It is for this reason that in older patients an imperfect

anatomical reduction of a fracture may be accepted, provided that the function of the limb as a whole is regained. For example, in fractures of the clavicle in older patients movements of the shoulder are commenced within a few days of injury so as to avoid stiffness of that joint whereas in young patients movement is rapidly recovered despite several weeks' enforced immobility.

Stiffness of the shoulder is a complication of injuries to the upper limb. It may be due to adhesions, which may form when movements of the shoulder are neglected during immobilisation of the elbow, forearm or wrist, or it may be due to peri-arthritis.

Peri arthritis is the name given to degeneration and inflammation of the capsule and soft tissues surrounding the shoulder. It may occur spontaneously or after trivial injury especially in middle aged patients. Movements are limited by pain and muscle spasm, abduction and external rotation being especially limited. Widespread adhesions and gross limitation of movement gives rise to the term "frozen shoulder".

Treatment. Rest in a sling is advised during the acute stage. As this subsides, active exercises are gradually introduced commencing in recumbency and progressing to full swinging movements. Constant encouragement and perseverance is essential. *passive stretching is never employed*.

Shoulder exercises. The movement to be regained first is external rotation. (1) The patient lies on his back with the elbows to the sides and the hands pointing towards the ceiling, gradually turning the hands out until they touch the bed. (2) The hands are clasped behind the head and pressed back until the elbow touches the bed. (3) The shoulders are abducted to the right angle and the patient endeavours to touch the top of the bed with each hand. (4) The patient reaches over his head until he can touch the opposite ear. The same movements are then performed as the patient stands with his back to the wall. He then progresses to 'creeping up the wall' by standing sideways to it and reaching higher and higher with the finger tips. It is encouraging to mark the level reached each time. Later internal rotation is regained by placing the hand behind the back reaching upwards towards the shoulder blades. Later still swinging exercises are introduced.

Manipulation under anaesthesia may be performed when the shoulder is no longer painful but the range of movement is not improving by the patient's own efforts. It is performed very gently and is followed by *active exercises only*. Passive movements are never given.

INJURIES TO THE SHOULDER

Supra spinatus tendonitis is due to degenerative changes in the tendon and in the capsule of the shoulder joint. It gives rise to no limitation of movement of the shoulder but there is an acute pain when the tendon impinges on the acromion process during the middle range of abduction of the shoulder, i.e. between 60-90° abduction. There may be calcification of the tendon.

Treatment consists of novocain infiltration followed by radiant heat and exercises. Excision of calcified material may be advised or excision of the outer margin of the acromion.

Rupture of the supra spinatus tendon may be partial or complete. Partial rupture gives rise to symptoms similar to supra spinatus tendonitis. Complete rupture of the supra spinatus results in loss of abduction of the shoulder as the humeral head is not then held in contact with the glenoid cavity to allow the deltoid to abduct the arm from the side.

Treatment Partial rupture of the tendon may be treated by continuous rest in abduction on a Little's Jones splint or in a plaster spica with removable lid. *The arm is never allowed to drop to the side*. Abduction exercises are commenced in two or three weeks and the splint is discarded when the shoulder can be actively abducted well above the right angle. Operative suture may be advised and it may be accompanied by excision of the acromion.

Rupture of the biceps tendon may occur as a result of degenerative changes in the tendon or in the capsule of the shoulder joint. It may occur spontaneously or as a result of muscular effort. There is a sharp pain in the shoulder which is accompanied by swelling. A hollow appears in the upper arm which is normally filled by the biceps and the belly of the muscle can be seen to be retracted on movement of the elbow and forearm.

Treatment consists of suture of the biceps tendon.

Fracture of the clavicle The clavicle is usually fractured in its middle third by a fall on the outstretched hand. There is pain and swelling and obvious displacement may be present.

Treatment Reduction and immobilisation is achieved by figure of eight bandages.

Application of figure-of eight bandage Two large pads of splint wool and at least two 3 yds by 5 ins calico bandages are required. Wash and powder the axillae. The patient sits on a stool and the operator stands behind him with one foot on the stool and the knee between the patient's shoulder blades (Fig 230). Place the pads of wool in the axillae and start the bandage in front of the sound shoulder, carrying it across the back, up in front of the affected shoulder, and so on, so that the turns of bandage cross over the scapulae. Each turn of bandage should draw the shoulders upwards and backwards, the bandage must be firmly applied, but not so tightly as to interfere with the circulation of the limb.



Fig 230

Application of figure of eight bandage for fracture of clavicle
(Watson Jones)

The end of the bandage is firmly secured preferably by stitching and the arm is supported in a sling. Exercises for the fingers, wrist and elbow are commenced at once. If the arm and hand becomes swollen, or if the radial pulse cannot be felt the bandage must be removed and re-applied whilst an assistant maintains traction on the shoulders.

The bandage is usually re-applied every second or third day. The axillae are washed and powdered at the same time. Middle-aged patients commence shoulder exercises after a few days because of the danger of stiffness of the shoulder. Younger

patients may commence exercises in two weeks. The bandage is generally discarded after about three weeks.

"Three handkerchief" method Two tubular pieces of stockinette are stuffed with splint wool so as to form two thick "sausages." These are placed round each shoulder and tied tightly together between the scapulae (Fig 231.) The shoulders are pulled backwards in the same manner as in the figure-of-eight bandage. The "sausages" are tightened daily by re-fastening the ties between them.

Dislocation of the acromio clavicular joint is an injury in which the ligaments of the acromio clavicular joint are partially or completely torn. There is swelling of the shoulder, and pain is referred to the acromio clavicular joint. In incomplete rupture of the ligaments, the only sign may be undue prominence of the clavicle, but if the rupture is complete the scapulae is pulled away from the clavicle by the weight of the arm, so that the acromion lies below and in front of the clavicle.

Treatment consists of elevating the whole arm and shoulder girdle and fixing it

with adhesive strapping so that the acromion is pushed up towards the clavicle. This method of fixation was first described by Sir Robert Jones.

Method of application The axilla is washed and powdered and protected with a small pad of wool. The arm is supported in a collar and cuff sling with the elbow at a right angle. A pad of white adhesive felt is placed beneath the elbow and another over the outer end of the clavicle. The two pads are then pulled tightly together by several layers of strapping, so that the humerus is pushed upwards and the clavicle downwards.



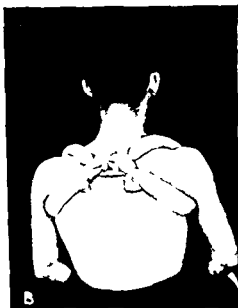

Fig 231

"Three handkerchief" method of treating fracture of clavicle (Parquharson)

Fracture of the clavicle The clavicle is usually fractured in its middle third by a fall on the outstretched hand. There is pain and swelling, and obvious displacement may be present.

Treatment Reduction and immobilisation is achieved by figure of eight bandages.

Application of figure-of-eight bandage Two large pads of splint wool and at least two 3 yds by 5 ins calico bandages are required. Wash and powder the axillae. The patient sits on a stool and the operator stands behind him with one foot on the stool and the knee between the patient's shoulder blades (Fig 230). Place the pads of wool in the axillae and start the bandage in front of the sound shoulder, carrying it across the back, up in front of the affected shoulder, and so on, so that the turns of bandage cross over the scapulae. Each turn of bandage should draw the shoulders upwards and backwards, the bandage must be firmly applied, but not so tightly as to interfere with the circulation of the limb.



Fig 230

Application of figure of eight bandage for fracture of clavicle
(Watson Jones)

The end of the bandage is firmly secured preferably by stitching, and the arm is supported in a sling. Exercises for the fingers, wrist, and elbow are commenced at once. If the arm and hand becomes swollen or if the radial pulse cannot be felt the bandage must be removed and re-applied whilst an assistant maintains traction on the shoulders.

The bandage is usually re-applied every second or third day. The axillae are washed and powdered at the same time. Middle aged patients commence shoulder exercises after a few days because of the danger of stiffness of the shoulder. Younger

tures with displacement require fixation in an abduction splint or plaster spica with removable lid. The arm is abducted, externally rotated and forwardly flexed, so that the avulsed fragment is approximated to the bed from which it is torn. *The arm is never lowered until union is sound.* Finger, wrist and elbow exercises are begun at once, and shoulder exercises are begun in six or eight weeks. The plaster or splint is not discarded until the patient can actively abduct the arm above the right angle. Full movements are eventually restored by active exercises.

Fracture of the neck of the humerus may be due to a direct blow on the shoulder, or, due to a fall on the outstretched hand. This causes either an adduction or abduction fracture of the neck of the humerus.

Treatment. A simple crack fracture without displacement is treated by early active exercises to avoid stiffness, immobilisation is unnecessary. Impacted fractures in elderly patients are treated by early active movements. In young patients, adduction fractures are treated by traction and fixation in abduction for about four weeks, followed by active exercises. Abduction fractures on the other hand are treated by a sling, and shoulder movements are commenced in about fourteen days. Impacted fracture dislocations of severe type may cause complete disorganisation of the shoulder joint. Elderly patients are treated by the application of an axillary pad or wedge supporting the arm in 30° abduction. Shoulder exercises are commenced in about four weeks. In young patients operative reduction may be advised. Sometimes avascular necrosis of the humeral head supervenes and an arthrodesis of the shoulder is the ultimate fate.

Dislocation of the shoulder-joint may occur as a result of a fall which forces the shoulder into extreme abduction. The dislocated humeral head is usually displaced anteriorly and lies beneath the coracoid process (subcoracoid dislocation) and in extreme cases may lie below the clavicle. There is pain in the shoulder and all movements are limited. There is loss of the normal rounded contour of the shoulder and the elbow cannot be brought to the side. *Dislocation of the shoulder is not infrequently complicated by injury to the branches of the brachial plexus.* Every patient is specially examined with this compli-

(Fig 232) The strapping must be kept tight for about five weeks. Finger and wrist exercises are practised throughout. As the patient is generally young and athletic, movement of the shoulder joint is quickly recovered.

Operative treatment consists of fixation of the acromio-clavicular joint by wires or screws, or, excision of the outer end of the clavicle.

Fracture of the scapula Fracture of the body of the scapula is due to a direct injury which may also cause fracture of the ribs, or to a fall on the shoulder or on the outstretched hand.



Fig 232

Jones strapping for dislocation of acromio-clavicular joint
(Watson Jones)

Treatment In middle-aged patients firm strapping is applied over the affected shoulder from the clavicle to the opposite side of the chest holding the scapulae to the chest wall. The arm is supported in a sling. Finger, wrist and elbow exercises are started at once. Displacement of the fragments is unimportant compared to the danger of stiffness of the shoulder and shoulder exercises are commenced in about ten days. In young subjects,

the displacement is corrected by means of continuous skin traction with the shoulder abducted to the right angle.

Fracture of the great tuberosity of the humerus may occur as the result of a direct blow or as part of a dislocation of the shoulder. The tuberosity may be comminuted but not displaced or there may be avulsion of the tuberosity with or without displacement. There is pain, swelling and bruising, and tenderness referred to the great tuberosity. If the tuberosity has been avulsed, there is loss of abduction as described for rupture of the supraspinatus tendon.

Treatment In fractures without displacement the arm is supported in a sling and exercises are commenced in a day or so and practised regularly. The sling is discarded in about a fortnight and full active use of the arm is encouraged. The

tures with displacement require fixation in an abduction splint or plaster spica with removable lid. The arm is abducted, externally rotated and forwardly flexed so that the avulsed fragment is approximated to the bed from which it is torn. *The arm is never lowered until union is sound.* Finger, wrist and elbow exercises are begun at once and shoulder exercises are begun in six or eight weeks. The plaster or splint is not discarded until the patient can actively abduct the arm above the right angle. Full movements are eventually restored by active exercises.

Fracture of the neck of the humerus may be due to a direct blow on the shoulder, or due to a fall on the outstretched hand. This causes either an adduction or abduction fracture of the neck of the humerus.

Treatment. A simple crack fracture without displacement is treated by early active exercises to avoid stiffness, immobilisation is unnecessary. Impacted fractures in elderly patients are treated by early active movements. In young patients, adduction fractures are treated by traction and fixation in abduction for about four weeks followed by active exercises. Abduction fractures on the other hand are treated by a sling, and shoulder movements are commenced in about fourteen days. Impacted fracture dislocations of severe type may cause complete disorganisation of the shoulder joint. Elderly patients are treated by the application of an axillary pad or wedge supporting the arm in 30° abduction. Shoulder exercises are commenced in about four weeks. In young patients operative reduction may be advised. Sometimes avascular necrosis of the humeral head supervenes and an arthrodesis of the shoulder is the ultimate fate.

Dislocation of the shoulder joint may occur as a result of a fall which forces the shoulder into extreme abduction. The dislocated humeral head is usually displaced anteriorly and lies beneath the coracoid process (subcoracoid dislocation) and in extreme cases may lie below the clavicle. There is pain in the shoulder and all movements are limited. There is loss of the normal rounded contour of the shoulder and the elbow cannot be brought to the side. *Dislocation of the shoulder is not infrequently complicated by injury to the branches of the brachial plexus.* Every patient is specially examined with this compli-

circumflex nerve The circumflex nerve is most commonly involved, so that the deltoid is paralysed and the power of active abduction is lost. Sometimes the displaced head of the humerus presses on the axillary vessels.

Treatment The dislocation is reduced by manipulation with or without anaesthesia.

Kocher's manipulation The patient lies on a couch and the surgeon stands at his side. Traction is applied and the arm is very gently and smoothly manipulated first into external rotation, then brought forward across the chest, and finally into internal rotation.

Hippocratic manipulation The patient lies on a couch and the surgeon grasps the wrist with both hands. He places his unbooted foot close to the axilla between the arm and the chest wall. He then leans back and exerts firm steady traction, and the head of the humerus is levered outwards over his foot and slides back to the glenoid cavity. The patient is then asked to abduct the arm in order to ascertain that there is no rupture of the supra spinatus tendon. If this is so, the shoulder is immobilised in abduction and external rotation as already described. Otherwise a fairly large pad of wool is placed in the axilla, the arm is supported in a collar and cuff and then bandaged to the trunk. The fingers and wrist are left free and exercises for these joints are commenced at once. The bandage and sling is discarded in about three weeks and active exercises are commenced.

Dislocation of the shoulder with fracture of the great tuberosity requires the same treatment, unless there is retraction of the fragment by the supraspinatus muscle, when it will be necessary to immobilise the shoulder in abduction, external rotation and forward flexion as already described.

Fracture dislocation of the shoulder This is a severe injury combining a subcoracoid dislocation with fracture of the neck of the humerus. In severe cases the humeral head may be upside down.

Treatment is by manipulative reduction, traction being applied either with the arm to the side as in the Hippocratic manipulation, or, by the Robert Jones method when the arm is held in right angled or hyper abduction.

Operative reduction may be advised. Avascular necrosis of the humeral head may necessitate arthrodesis of the shoulder.

Recurrent dislocation of the shoulder is a condition in which there is repeated dislocation of the shoulder from trivial violence. It usually occurs in young subjects, particularly in athletes and epileptics.

Treatment Many different operations have been employed for this condition. Bankart's operation consists of a repair of the glenoid fibro cartilage, in Nicola's operation, the long head of the biceps is passed through a drill hole in the head of the humerus and then sutured to itself.



Fig. 233

U shaped slab applied for fracture of the humerus. The encircling bandage and supporting sling has been omitted.
(J. Arguehanson)

Fracture of the shaft of humerus Fracture of the shaft of the humerus does not produce overriding such as occurs in the femur because the muscles of the arm are not so powerful as in the leg, and their retraction is prevented by the weight of the limb. Displacement is easily corrected by manipulation and continuous traction is seldom used.

Treatment Spiral fractures are generally immobilised by a gutter splint and collar and cuff sling, or by applying a U shaped slab extending from the axilla, down the inner side of the arm round the elbow and up the outer side to the shoulder (Fig. 233). This is bandaged in position and the arm supported in a sling. Fingers and wrist exercises are begun at once and gentle shoulder exercises in a few days.

Horizontal fractures usually unite more slowly and greater immobility is necessary. A plaster spica may be ordered, and

cation in lieu The circumflex nerve is most commonly involved, so that the deltoid is paralysed and the power of active abduction is lost. Sometimes the displaced head of the humerus presses on the axillary vessels.

Treatment The dislocation is reduced by manipulation with or without anaesthesia.

Kocher's manipulation The patient lies on a couch and the surgeon stands at his side. Traction is applied and the arm is very gently and smoothly manipulated first into external rotation, then brought forward across the chest, and finally into internal rotation.

Hippocratic manipulation The patient lies on a couch and the surgeon grasps the wrist with both hands. He places his unbooted foot close to the axilla between the arm and the chest wall. He then leans back and exerts firm steady traction, and the head of the humerus is levered outwards over his foot and slides back to the glenoid cavity. The patient is then asked to abduct the arm in order to ascertain that there is no rupture of the supra spinatus tendon. If this is so, the shoulder is immobilised in abduction and external rotation as already described. Otherwise a fairly large pad of wool is placed in the axilla, the arm is supported in a collar and cuff and then bandaged to the trunk. The fingers and wrist are left free and exercises for these joints are commenced at once. The bandage and sling is discarded in about three weeks and active exercises are commenced.

Dislocation of the shoulder with fracture of the great tuberosity requires the same treatment unless there is retraction of the fragment by the supraspinatus muscle, when it will be necessary to immobilise the shoulder in abduction, external rotation and forward flexion as already described.

Fracture dislocation of the shoulder This is a severe injury combining a subcoracoid dislocation with fracture of the neck of the humerus. In severe cases the humeral head may be upside down.

Treatment is by manipulative reduction, traction being applied either with the arm to the side as in the Hippocratic manipulation or, by the Robert Jones method when the arm is held in right angled or hyper abduction.

Operative reduction may be advised. Avascular necrosis of the humeral head may necessitate arthrodesis of the shoulder.

Recurrent dislocation of the shoulder is a condition in which there is repeated dislocation of the shoulder from trivial violence. It usually occurs in young subjects, particularly in athletes and epileptics.

Treatment Many different operations have been employed for this condition. Bankart's operation consists of a repair of the glenoid fibro cartilage, in Nicola's operation, the long head of the biceps is passed through a drill hole in the head of the humerus and then sutured to itself.



Fig 233

U shaped slab applied for fracture of the humerus. The encircling bandage and supporting sling has been omitted.
(I arquharson)

Fracture of the shaft of humerus Fracture of the shaft of the humerus does not produce overriding such as occurs in the femur because the muscles of the arm are not so powerful as in the leg and their retraction is prevented by the weight of the limb. Displacement is easily corrected by manipulation and continuous traction is seldom used.

Treatment Spiral fractures are generally immobilised by a gutter splint and collar and cuff sling, or by applying a U shaped slab extending from the axilla, down the inner side of the arm round the elbow and up the outer side to the shoulder (Fig 233). This is bandaged in position and the arm supported in a sling. Fingers and wrist exercises are begun at once and gentle shoulder exercises in a few days.

Horizontal fractures usually unite more slowly and greater immobility is necessary. A plaster spica may be ordered, and

the arm is usually held in abduction and forward flexion so that the patient's hand is almost in front of his mouth

Fractures of the mid shaft of the humerus may be complicated by musculo spiral palsy (Chap XXIX)

INJURIES TO THE ELBOW AND FOREARM

Traumatic synovitis of the elbow may follow a strain, especially in children. There is swelling, tenderness over the

joint and movements are limited by pain and muscle spasm

Treatment A collar and cuff sling is worn for two weeks (Fig 234). Movement of the joint is allowed to recover at its own rate, efforts to hasten it by massage, passive stretching or even forced exercises will be met by increasing stiffness. If these measures are avoided, recovery is generally complete within two months.



Fig 234

Collar and cuff. The slings round the neck and wrist are joined by a third piece of bandage (Watson Jones)

Tennis elbow Tennis elbow is characterised by pain over the outer side of the joint just below the external condyle. It

occurs in persons whose work or recreations involve frequent pronation-supination movement of the almost fully extended elbow. It is generally attributed to incomplete rupture of the fibres of the common extensor tendon. There is pain referred down the back of the forearm which is sometimes so severe as to prevent the patient turning objects such as taps or door handles.

Treatment Conservative treatment consists of local strapping, local injections of cortisone or novocain, physiotherapy, or rest in a cock up splint. Manipulation under anaesthesia may be advised followed by active exercises. Manipulations without anaesthesia may be repeated at intervals.

Operative treatment consists of dissection or division of the common extensor tendon

Supracondylar fracture of the humerus is a common elbow injury in childhood and adolescence. In the great majority, the lower humeral fragment is displaced backwards. In a more rare type, it is displaced forwards.

Treatment Reduction is obtained by traction and manipulation, in the common type of fracture with backward displacement of the fragment, the elbow is fixed in flexion by a wide posterior slab which is lightly encircled with a gauze bandage. The limb is then supported in a collar and cuff. The more rare type of forward displacement requires fixation in full extension. Before the plaster slab is applied the circulation is noted by feeling the radial pulse and by testing the circulation by compression of the finger tips. If there is gross swelling, the elbow must not be so flexed as to compress the vessels in front of the elbow because of the danger of Volkmann's ischaemic contracture (Chap XXIV). Flexion may be increased later when the swelling subsides and the plaster slab converted into a full plaster. This is generally retained for about three weeks, thereafter a sling is worn for about a week and active exercises are commenced.

Passive stretching is forbidden. The elbow is particularly susceptible to trauma from repeated passive stretching.

Movement is recovered by the patient's own active exercises and by no other means. The patient himself, and his relatives must be warned that it is not only useless but actually harmful to try to hasten matters by carrying heavy weights with the object of straightening the elbow. Nurses, physiotherapists and others must in no circumstances attempt to straighten it.

Complications are Volkmann's ischaemic contracture, myositis ossificans, and lesions of the ulnar, median, or musculo-spiral nerves.

Fracture of the head of the radius is generally due to a fall on the outstretched hand. Pain in the elbow is aggravated by pronation-supination movements, there is limitation of extension, effusion into the joint, and local tenderness over the head of the radius.

Treatment Crack fractures without displacement are

treated by supporting the arm in a comfortable degree of flexion in a collar and cuff. Finger, wrist and shoulder exercises are begun at once, and cautious elbow movements in a day or two. Marginal fractures with displacement and comminuted fractures of the whole head are treated by excision of the head of the radius performed within seven to ten days of injury.

Fracture of the olecranon may be due to direct violence or to muscular violence, when the olecranon is avulsed by the triceps.

Treatment If there is no displacement, fixation in plaster from the shoulder to the wrist with the elbow in right angled flexion is generally advised.

In fractures with displacement, operative reduction and suture of the fragment may be performed, followed by fixation in full extension until union is firm. A collar and cuff is then worn and active exercises commenced.

An alternative method of treatment which is used in older patients consists of excision of the fragment of the olecranon and suture of the triceps. Immobilisation in a plaster slab is maintained for about three weeks, followed by active exercises.

Displacement of the epiphysis of the external condyle of the humerus is sustained in childhood. It is treated by manipulative reduction and immobilisation in a posterior plaster slab and collar and cuff. Operative reduction may be performed. Failure of reduction may cause cubitus valgus (Fig. 235). This may be corrected by osteotomy. Ulnar nerve palsy may supervene years later and may necessitate anterior transposition of the nerve. (Chap. XXIX.)

Displacement of the internal epicondyle of the humerus The epicondyle may be torn from its bed by the contraction of the common flexor muscle in valgus strains of the joint. There may be rupture of the internal lateral ligament with outward dislocation of the elbow, damage to the ulnar nerve, and inclusion of the loose fragment in the joint space.

Treatment If there is no displacement, rest in a flexed position in a collar and cuff is sufficient. Otherwise operative reduction is necessary.

Dislocation of the elbow-joint In dislocation of the elbow-joint, the forearm bones are displaced backwards. There is avulsion of the brachialis anticus from the coronoid process, with

stripping of the periosteum, the subperiosteal haematoma which is produced may become the seat of ossification if reduction is delayed. There may be associated median or musculo-spiral paralysis and sometimes damage to the brachial artery.

Treatment is by manipulative reduction. A plaster slab is applied with the elbow comfortably flexed, and the limb is supported in a collar and cuff. Shoulder and finger exercises are begun at once. Elbow exercises are commenced in three weeks.

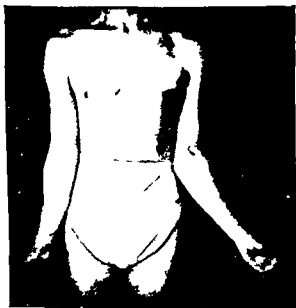

FIG. 230

Cubitus valgus deformity following non union of external condyle fracture in childhood
(Watson Jones)

Fracture dislocation of the elbow is a serious injury in which dislocation is combined with fracture of one or other of its constituent parts the olecranon the head of the radius, or the internal epicondyle.

Treatment consists of reduction of the dislocation. Treatment for individual fractures then proceeds on the lines already described.

Fractures of the forearm

Fractures of the forearm include the following —fracture of one or both bones, fracture of the shaft of the ulna with dislocation of the head of radius (Monteggia fracture), and

treated by supporting the arm in a comfortable degree of flexion in a collar and cuff. Finger, wrist and shoulder exercises are begun at once, and cautious elbow movements in a day or two. Marginal fractures with displacement and comminuted fractures of the whole head are treated by excision of the head of the radius performed within seven to ten days of injury.

Fracture of the olecranon may be due to direct violence or to muscular violence, when the olecranon is avulsed by the triceps.

Treatment If there is no displacement fixation in plaster from the shoulder to the wrist with the elbow in right angled flexion is generally advised.

In fractures with displacement, operative reduction and suture of the fragment may be performed followed by fixation in full extension until union is firm, a collar and cuff is then worn, and active exercises commenced.

An alternative method of treatment which is used in older patients consists of excision of the fragment of the olecranon and suture of the triceps. Immobilisation in a plaster slab is maintained for about three weeks, followed by active exercises.

Displacement of the epiphysis of the external condyle of the humerus is sustained in childhood. It is treated by manipulative reduction and immobilisation in a posterior plaster slab and collar and cuff. Operative reduction may be performed. Failure of reduction may cause cubitus valgus (Fig. 235). This may be corrected by osteotomy. Ulnar nerve palsy may supervene years later and may necessitate anterior transposition of the nerve. (Chap. XXIX.)

Displacement of the internal epicondyle of the humerus The epicondyle may be torn from its bed by the contraction of the common flexor muscle in valgus strains of the joint. There may be rupture of the internal lateral ligament with outward dislocation of the elbow, damage to the ulnar nerve, and inclusion of the loose fragment in the joint space.

Treatment If there is no displacement rest in a flexed position in a collar and cuff is sufficient. Otherwise operative reduction is necessary.

Dislocation of the elbow-joint In dislocation of the elbow-joint, the forearm bones are displaced backwards. There is avulsion of the brachialis anticus from the coronoid process, with

Operative reduction may be performed. A bone graft or transfixion screw is used if reduction is unstable.

Monteggia fracture A Monteggia fracture is a fracture of the upper shaft of the ulna with dislocation of the head of the radius.

Treatment Manipulative reduction may succeed, but open reduction and internal fixation of the ulna is generally necessary. Bone grafts may later be performed in cases of non union.

Fracture shaft of radius with inferior radio-ulnar dislocation Fracture of the radial shaft in its middle and lower



Fig. 230

Above elbow plaster applied for fracture of both bones of forearm. The patient is practising shoulder exercises (Watson Jones)

thirds is usually accompanied by dislocation of the lower end of the ulna. The triangular fibro cartilage and the tip of the ulnar styloid process is avulsed, and the ligaments of the inferior radio ulnar joint are torn.

Treatment Manipulative reduction, with counter traction by a calico sling and strong traction in the line of the thumb, is followed by plaster fixation from the upper arm to the metacarpal heads. The elbow is flexed to the right angle, the forearm is held in mid position and the hand is held in full ulnar deviation. The plaster is closely moulded round the radial

fracture of the radius with dislocation of the lower end of the ulna. If there is a fracture of one bone only, angulation and overriding is prevented by the other, if there is a fracture of one bone only, and its fellow is intact, then overriding and angulation indicates that there is a dislocation of one of the radio ulnar joints. The displacement of the fragments depends upon the relationship of site of fracture to the attachments of the pronator and supinator muscles. In fracture of the upper third of the shaft of the radius, the proximal fragment is supinated and the distal pronated. The forearm, wrist and hand is therefore immobilised in full supination so that the lower fragment is in the same axis as the upper one. Fracture of the middle and lower thirds are immobilised with the hand, wrist, and forearm midway between full supination and full pronation. Unless this rule is followed, there will be permanent limitation of supination and pronation movements.

Treatment Greenstick and crack fractures are often seen in children. Fractures without displacement are immobilised in an unpadded plaster which extends from the upper arm to the metacarpal heads (Fig 236).

Complete fracture of shaft of radius and ulna is treated by manipulative reduction. The patient lies on a table, the elbow is flexed to the right angle, and counter traction is applied by passing a calico bandage or piece of ticking over a pad of wool in front of the arm just above the elbow. This is held by an assistant or fastened to a stationary object, such as an upright post (Fig 180). Traction is then applied to the hand, continued until reduction is secured, and maintained whilst a posterior slab is applied. When this has set, the calico sling is cut and the slab is covered by turns of plaster bandage. If angulation is imperfectly corrected an attempt may be made to obtain further correction by wedging the plaster. A plaster loop may be incorporated in the cast at the level of the fracture. The cast is then suspended by this loop in a collar and cuff. Otherwise it is supported in a sling or collar and cuff in the ordinary manner.

The plaster must not become loose fractures of this type are prone to re-displacement, a new plaster is applied as soon as the swelling has subsided and changed as often as is necessary. It must always include the elbow joint.

around the wrist, especially in those of the long extensors of the thumb. It is often the result of repetitive movements, and is common amongst industrial workers. There is aching pain, swelling, and creaking sounds on movements of the thumb.

Treatment consists of immobilisation of the thumb and wrist on an anterior plaster slab, this is followed by simple strapping and use of the hand is gradually resumed. Physiotherapy may be advised in chronic cases.

Tenovaginitis stenosans is due to fibrous constriction of the sheaths of the short extensor and the abductor of the thumb. There is pain centred over the radial styloid, which is exagger-

Fig. 238

“Dinner fork” deformity in Colles’ fracture of the radius
(Watson Jones)

ated by adduction of the thumb. Palpation of the wrist may reveal a small nodule over the radial styloid process.

Treatment consists of excision of the fibrous material.

Colles’ fracture of the radius. Colles’ fracture is a fracture of the lower end of the radius within 1 in. of the wrist joint. The lower fragment is displaced backwards and tilted to the radial side, there is impaction and, sometimes, comminution of fragments and involvement of the articular surface. Colles’ fracture is common in elderly women due to a fall on the outstretched hand. The backward displacement and tilting of the lower fragment gives rise to the typical “dinner fork” deformity. There is a definite “step” between the dorsum of the wrist and hand, which is curved to the radial side (Fig. 238).

Treatment is by manipulative reduction. The fragments are

side of the wrist. Re displacement readily occurs and sometimes necessitates continuous thumb traction. A wire hook is incorporated in the plaster, ribbon gauze is then soaked in collodion, rolled round the thumb and extension tapes are fastened to the hook, as shown in Fig 242.

Operative treatment consists of skeletal transfixion or fixation with a transfixion screw or a plate and screws.



Fig 237

Reduction and immobilisation of fracture of both forearm bones by traction against a calico sling. The sling is cut when the plaster is hard.
(Watson Jones)

Unreduced cases may be treated by excision of the lower end of the ulna.

INJURIES TO THE WRIST AND HAND

Sprain of the wrist gives rise to pain, swelling and loss of function of the hand. If this is not quickly relieved by the application of strapping or a cock up splint, further investigation is required in order to eliminate more serious conditions, for example, a fracture of the scaphoid.

Traumatic tenosynovitis occurs in the tendon sheaths

non performance. The thumb must also be exercised and must be kept out of the way during finger exercises.

(1) The fingers are fully extended and spread into abduction. (2) The fingers are flexed by touching the palm with the finger tips. (3) The metacarpophalangeal joints are flexed by attempting to touch the front of the wrist. (4) The patient attempts to approximate the tip of the thumb to each finger in turn.

Shoulder exercises. These are especially important in elderly patients, the shoulder is often jarred at the moment of injury and unless movements are begun at once and practised assiduously a "frozen shoulder" may result.

(1) The arm is abducted so that the plaster touches the side of the head. (2) It is externally rotated so that the hand is behind the neck. (3) It is internally rotated and placed behind the back so that the fingers point to the mid scapular region. As soon as the sling is discarded, the hand is used for all ordinary duties, short of wetting the plaster.

The plaster is retained for about five weeks or until union is sound. An elastoplast or viscopaste bandage is occasionally ordered for a week or two to control swelling, and wrist exercises and full functional use is commenced.

Immobilisation by means of moulded duralumin gutter-splints. This method of fixation may be used in preference to plaster of paris if there is excessive swelling of the part, if the skin is sensitive to plaster or if it is not available. The splints are very carefully moulded to fit the part and applied over pads of wool as shown in Fig. 240 A and B, and secured at the upper and lower ends with a piece of strapping applied firmly but not tightly. The whole is then covered with a firmly applied gauze bandage. Full use of the limb is encouraged, the splints are retained for from four to six weeks, or until union is sound.

Fracture of the radial styloid process may be due to a back fire or to a fall on the outstretched hand.

Treatment is similar to that of a Colles' fracture.

Rupture of the tendon of the extensor longus pollicis may occur in injuries to the wrist joint. It is subjected to friction as it passes over the radial styloid process and becomes so frayed that it ruptures, sometimes weeks after the original injury.

disimpacted by strong traction applied to the fingers and thumb, and the displacement is corrected by direct pressure over the fragments. An unpadded plaster is then applied, extending from the metacarpal heads to just below the elbow, and closely moulded over the radial side of the first metacarpal to the base of the thenar eminence. As the plaster sets, it is moulded by the surgeon so that the carpus and the lower fragment of the radius are pushed inwards and forwards. A thin strip of bandage is taken across the palm of the hand. It must extend over



Fig 239

Plaster cast for Colles' fracture (Watson Jones)

the horizontal creases and must not prevent full flexion of the metacarpo phalangeal joints (Fig 239)

Finger, elbow and shoulder exercises are commenced at once. Delay may result in permanent joint stiffness. A sling is allowed for the first day or two until swelling has subsided, but it is removed at frequent intervals for shoulder exercises. The hand must not be tucked inside the coat. If swelling is very severe, the patient may remain recumbent with the limb elevated on pillows so that the fingers point towards the ceiling. It may even be necessary to split the plaster down to the skin from the palm to the elbow.

Finger exercises The more swollen the fingers the greater the need for finger exercises. No excuse is accepted for their

box X rays are taken in three planes antero posterior, lateral and oblique. The last named is often the only one to reveal the fracture. Many cases are diagnosed and treated on clinical grounds alone, as the fracture may not be obvious in X ray films until two or three weeks after the original injury.



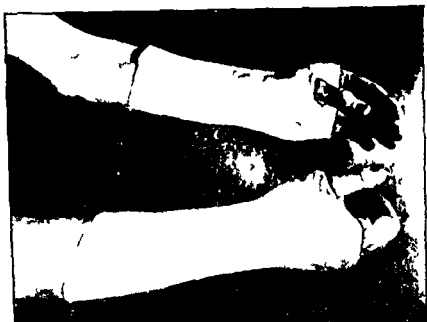

Fig 241

Plaster casts for bilateral fracture of the scaphoids
(Watson Jones)

Treatment consists of immobilisation in an unpadded plaster cast until union is sound. This period will vary from ten weeks to ten months. The length of time depends upon the degree of immobility and the blood supply to the bone. The plaster must extend from just below the elbow to the metacarpal heads, it must include the first metacarpal and the thenar eminence and is closely moulded into the palm as far as the transverse creases. The wrist is held in 30° dorsiflexion (Fig 241). Finger and shoulder exercises are commenced at once, the plaster is renewed at once should it become loose, cracked or damaged in any way. As the period of immobilisation is long, the patient is generally advised to return to light work.

Operative treatment In fractures of the wrist and proximal pole of the scaphoid, the blood supply to one fragment is

Treatment consists of a transplantation of the distal end of the tendon into another tendon of the thumb

Displacement of the lower radial epiphysis is an injury of childhood, as a result of a fall on the outstretched hand. The lower radial epiphysis is displaced backwards, or, backwards



A



B

Fig 240

- A Diagram to illustrate the size of pads and splints in relation to the fracture
 B Diagram to illustrate the pads, splints and bandage applied to the fracture

(By courtesy of *Physiotherapy*)

and outwards. Crushing of the epiphysis may cause premature fusion.

Treatment consists of manipulative reduction and plaster fixation as for Colles' fracture.

Fracture of the scaphoid. Fracture of the scaphoid may be due to a fall on the outstretched hand or to a back fire injury. Movements of the wrist are limited and painful, there is swelling of the hand, and tenderness on pressure in the anatomical snuff

just below the elbow to the knuckles including the thumb metacarpal and the thenar eminence and extending to the transverse crease in the palm. Before it has set, a wire extension hook is incorporated in the plaster. The middle and terminal phalanges of the thumb are then painted with collodion, two strips of tape are placed on either side and covered with ribbon gauze which has been dipped in collodion. When the extension has

Fig. 242

Plaster cast with continuous skin traction for Bennett's fracture dislocation of the thumb (Watson Jones)

set the tapes are tied to the extension hooks (Fig. 242). Pulp traction is sometimes advised. Traction is maintained for about four weeks. The fingers, elbow and shoulder are exercised throughout. Plaster fixation without traction is usually continued for a further week or two, or until union is sound.

Fracture dislocations of the finger are treated on the same lines as described for fracture dislocations of the thumb.

Fracture of the shaft of the metacarpal. Spiral fractures of the metacarpals may be due to a fall on the hand. Displacement is not gross and treatment is by plaster fixation for about four weeks in a posterior plaster slab or complete plaster.

Transverse fractures of the shaft are usually due to a direct injury and generally occur in the first or fifth metacarpal. Overriding of the fragments is corrected by manipulation. If this fails open reduction and internal fixation by a bone peg may be performed.

cut off, and aseptic necrosis supervenes. These cases may be treated by excision of the dead fragment.

Established non union of the scaphoid is treated by drilling or by bone grafting. In cases in which arthritis of the wrist has developed, arthrodesis may be advised.

Dislocation of the lunate may be due to a fall on the dorsiflexed hand. The flexor tendons are compressed by the dislocated bone, the fingers are stiff in semi flexion and the wrist is stiff, swollen and painful, there is commonly a median palsy.

Treatment consists of manipulative reduction and plaster fixation with the wrist in dorsiflexion, the degree of dorsiflexion is later reduced. If this fails, reduction by skeletal traction, or operative excision of the bone may be advised.

INJURIES OF THE FINGERS AND THUMB

The function of the fingers and thumb is of such vital importance that no injury to the hand should be regarded as trivial. Injured fingers are immobilised in the position of flexion. uninjured fingers are left free and actively exercised from the moment of injury. passive stretching of the fingers either by the patient or his friends is strictly forbidden.

Sprains of the finger or thumb are treated by the application of strapping for 1 week or two. Active use is encouraged, but passive stretching is not allowed.

Rupture of the ligaments of the finger or thumb is treated by plaster fixation for about three weeks. Operative treatment may be necessary. The rate of recovery in ligamentous injuries is often very slow.

Dislocation of the metacarpo-phalangeal joints of the finger or thumb is treated by manipulative reduction and plaster fixation in a moderate degree of flexion for about three weeks. Open reduction is sometimes necessary.

Bennett's fracture-dislocation of the thumb. This injury is usually due to a fall or to a blow on the radial side of the hand which forces the thumb across the palm. The fracture involves the carpo metacarpal joint, the metacarpal slides down the saddle shaped trapezium and reduction is difficult to maintain.

Treatment. The fracture dislocation is reduced by manual traction on the thumb. an unpadded plaster is applied from

of flexion parallel with the long axis of the limb. The index, fourth and fifth fingers converge together in flexion to point towards the scaphoid, so that they are immobilised in this position. Exercises to the unaffected fingers are practised throughout the period of fixation, which is generally three weeks.

Mallet finger is due to an avulsion of the extensor tendon



Fig. 244

Application of plaster cast for mallet finger. The pressure on the finger is not released until the plaster has set firmly. (*Hat on Jones*)

from its attachment into the base of the terminal phalanx. It is usually due to forcible flexion of the finger while the tendon is actively contracting as when the finger is stubbed against an object. The power of active extension of the terminal joint of the finger is lost though passive extension is normal. Unopposed pull of the long flexor tendon produces the typical "mallet" deformity—flexion of the terminal interphalangeal joint with hyperextension of the distal—the terminal interphalangeal joint cannot be fully extended and the distal interphalangeal joint cannot be fully flexed.

Treatment consists of the application of a plaster cast holding the terminal interphalangeal joint in hyperextension and the proximal interphalangeal point in flexion.

Method of application. A Gypsona bandage is cut to make a little slab six or seven layers thick. Before soaking, it is tried on the finger so as to ensure an accurate fit. It must be long

Fracture of the neck of the metacarpal is generally due to direct violence. There is tilting of the metacarpal head towards the palm, and backward angulation at the fracture site.

Treatment is by manipulative reduction. A small strip of thin felt is placed over the finger and a plaster slab is applied with the metacarpo phalangeal and interphalangeal joints flexed to a right angle. The slab is reinforced over the dorsum



Fig 243

Plaster cast for fracture of neck of fifth metacarpal (*Wat on Jones*)

of the hand and strapped in position (Fig 243). Exercises for all other fingers are commenced at once, and immobilisation is continued for about three weeks.

Fractures of the proximal phalanges of the fingers are generally due to direct injury or to a fall with the finger flexed beneath the body. The majority of fractures are found in the proximal part of the first phalanx, and angulation is produced by the pull of the lumbricals and interossei, which flex the proximal phalanx and extend the distal. The distal fragment is brought into alignment with the proximal by flexion of the finger.

Treatment is by manipulative reduction and plaster fixation with the metacarpo phalangeal joint flexed 45° and the proximal inter phalangeal joint flexed 90°. A plaster slab is applied to the dorsal surface of the finger and must extend to the elbow. As the finger is flexed it must lie in its normal relationship to the palm of the hand. Only in the middle finger is the angle

of flexion parallel with the long axis of the limb. The index, fourth and fifth fingers converge together in flexion to point towards the scaphoid so that they are immobilised in this position. Exercises to the unaffected fingers are practised throughout the period of fixation, which is generally three weeks.

Mallet finger is due to an avulsion of the extensor tendon



Fig. 214

Application of plaster cast for mallet finger. The pressure on the finger is not released until the plaster has set firmly. (Harrison Jones)

from its attachment into the base of the terminal phalanx. It is usually due to forcible flexion of the finger while the tendon is actively contracting, as when the finger is stubbed against an object. The power of active extension of the terminal joint of the finger is lost, though passive extension is normal. Unopposed pull of the long flexor tendon produces the typical 'mallet' deformity—flexion of the terminal interphalangeal joint with hyperextension of the distal—the terminal interphalangeal joint cannot be fully extended and the distal interphalangeal joint cannot be fully flexed.

Treatment consists of the application of a plaster cast holding the terminal interphalangeal joint in hyperextension and the proximal interphalangeal point in flexion.

Method of application. A Gypsona bandage is cut to make a little slab six or seven inches thick. Before soaking it is tried on the finger so as to ensure an accurate fit. It must be long

enough to extend from the base of the first phalanx to the tip of the third and wide enough to extend up the sides of the finger. It is then soaked and applied the finger being held in the corrected position until it has firmly set. The terminal interphalangeal joint is held in hyperextension between the thumb and finger of one hand while the distal interphalangeal is flexed almost to the right angle by the pressure of the fingers of the other hand (Fig 244). The pressure is not released until the plaster has set firmly. Alternatively, the patient is instructed to press the tip of the injured finger against the tip of the thumb



Fig 245

A typical example of Dupuytren's contracture of the palmar aponeurosis (Adams)

or against the table and hold it in the desired position while the plaster is applied. The plaster is worn for six or eight weeks or until recovery takes place.

Dupuytren's contracture is a progressive condition characterised by flexion deformity of the ring and little fingers and due to cord like thickening and contracture of the palmar fascia (Fig 245). It is most commonly seen in elderly men, and oft repeated minor trauma such as occurs when handling certain tools is thought to be a contributory cause. *Treatment* is operative and consists of excision of the contracted bands, followed by fixation in a plaster cast for about four weeks.

Trigger finger occurs when a flexor tendon sheath becomes thickened and constricted and causes "locking" of the finger in the fully flexed position. Often the finger cannot be extended except by main force, when a distinct snap is heard as the extended position is reached.

Trigger thumb is a similar condition occurring in children, when the thumb becomes locked in flexion.

Treatment of both these conditions is by excision of the constriction in the tendon sheath.

Sudeck's atrophy Sudeck's post traumatic acute bone atrophy may follow injuries to the wrist, fingers or hand, it is rarely seen in the foot. It is thought to be of nervous origin, but the changes which occur in the limb are typical of those which are due to neglect of exercise during immobilisation. There is persistent pain and loss of function of the limb, and the fingers are stiff, swollen and shiny. X rays show extreme decalcification of the bones.

Treatment Pain and swelling of the fingers which persists within a few days of injury must be reported to the surgeon at once, particularly if the overlying skin is shiny. The patient is kept recumbent with the limb elevated and active exercise at hourly intervals are insisted upon. It may be necessary to change the plaster.

CHAPTER XXVI

INJURIES OF THE LOWER LIMB

Traumatic dislocation of the hip Clinical features Treatment
Fractures of the femur Fracture of the neck of the femur Types of fracture Treatment of intracapsular fracture Internal fixation by Smith Peterson nail Post operative treatment Nursing care Treatment of extra capsular fractures Hamilton Rusell traction Nursing care Well leg traction Nursing care Fracture of the shaft of the femur Subtrochanteric fracture of the femur Treatment Fracture of mid shaft of femur Treatment The Thomas Splint (McFarland) Fixed traction in Thomas bed plint Reduction of fracture and application of splint Balanced skin traction Nursing care Skeletal pin and balanced traction Application Nursing care Later treatment Open reduction and internal fixation Supra condylar fracture of the femur Treatment Injuries to the knee Quadriceps drill Traumatic synovitis Recurrent synovitis Traumatic haemarthrosis Injuries of the collateral ligaments Rupture of the internal lateral ligament Rupture of internal lateral ligament Rupture of the cruciate ligaments Dislocation of the knee Injuries to the semilunar cartilages Tear of internal semilunar cartilage Clinical features Treatment Preparation for operation Post operative treatment Application of Jones pressure bandage Exercises Tear of external semilunar cartilage Cyst of the external semilunar cartilage Loose bodies in the knee joint Rupture of the quadriceps Fracture of the patella Dislocation of the patella Recurrent dislocation of patella Fracture of the external condyle of the tibia Fractures of the tibia and fibula Fracture of shaft of tibia and fibula Treatment by manipulation and plaster fixation Skeletal traction Correction of deformity by wedging the plaster Later treatment Operative reduction and internal fixation Fracture of shaft of fibula Injuries of the ankle and foot Sprain of the ankle Treatment Dislocation of the ankle Treatment Recurrent dislocation of the ankle Pott's fracture Treatment Later treatment Displacement of lower tibial epiphysis Fractures of the bones of the foot Fracture of the calcaneum Treatment Fractures and dislocation of the talus Treatment Fracture of haft of metatarsal March fracture Fracture of the neck of the metatarsal Fracture of the toes Comminuted fracture of the phalanges of the great toe

Traumatic dislocation of the hip joint This injury is usually the result of a powerful thrust applied in the long axis of the thigh so that the head of the femur is forced out of the acetabulum It is often referred to as the dashboard dislocation, because it occurs in head on motor collisions when the knee is forcibly struck by the dashboard It may be accompanied by a fracture of the margin of the acetabulum The

femoral head may be displaced either behind or in front of the acetabulum. In a more rare type of dislocation, the head of the femur is forced through the floor of the acetabulum.

Clinical features Traumatic dislocation of the hip joint is a severe injury accompanied by a great deal of shock. There is severe pain and limitation of all hip movements. Posterior dislocation of the femoral head produces internal rotation and adduction deformity with shortening of the limb. Anterior dislocations produce external rotation and abduction deformity, usually with some lengthening of the limb.

It is sometimes accompanied by sciatic nerve palsy (Chap XXIX)

Treatment Manipulative reduction is performed while the patient lies on blankets placed on the floor, and the pelvis is steadied by an assistant. The patient is then lifted on to a hip prop or orthopaedic table and a plaster spica is applied with the hip in neutral rotation and the knee slightly flexed. Foot exercises and quadriceps drill are commenced as soon as the plaster is dry, immobilisation is continued for about three months. An abduction frame with skin traction is sometimes ordered.

Complications include myositis ossificans and avascular necrosis of the femoral head.

FRACTURES OF THE FEMUR

Fracture of the neck of the femur This is a common injury in elderly women and is generally due to a trivial accident such as tripping over a doormat. The patient complains of pain in the hip, and there is a varying degree of external rotation deformity and shortening of the limb. In very old and feeble individuals, the shock produced by the fracture may be sufficient to cause death within a few days. In addition, aged patients are very prone to the complications which attend prolonged bed rest notably hypostatic pneumonia, bed sores, uraemia, stiffness of the joints, and mental derangement.

Fracture of the neck of the femur is divided into two main types —

(1) *Intracapsular* when the fracture occurs at the transcervical or subcapital level

CHAPTER XXVI

INJURIES OF THE LOWER LIMB

Traumatic dislocation of the hip Clinical features Treatment
Fractures of the femur Fracture of the neck of the femur Types of fracture Treatment of intracapsular fracture Internal fixation by Smith Peterson nail Post operative treatment Nursing care Treatment of extra capsular fractures Hamilton Russell traction Nursing care Well leg traction Nursing care Fracture of the shaft of the femur Subtrochanteric fracture of the femur Treatment Fracture of mid shaft of femur Treatment The Thomas Splint (McFarland) Fixed traction in Thomas bed plint Reduction of fracture and application of splint Balanced skin traction Nursing care Skeletal pin and balanced traction Application Nursing care Later treatment Open reduction and internal fixation Supra condylar fracture of the femur Treatment Injuries to the knee Quadriceps drill Traumatic synovitis Recurrent synovitis Traumatic haemarthrosis Injuries of the collateral ligaments Rupture of the internal lateral ligament Rupture of internal lateral ligament Rupture of the cruciate ligaments Dislocation of the knee Injuries to the semilunar cartilages Tear of internal semilunar cartilage Clinical features Treatment Preparation for operation Post operative treatment Application of Jones pressure bandage Exercises Tear of external semilunar cartilage Cyst of the external semilunar cartilage Loose bodies in the knee joint Rupture of the quadriceps Fracture of the patella Dislocation of the patella Recurrent dislocation of patella Fracture of the external condyle of the tibia Fractures of the tibia and fibula Fracture of shaft of tibia and fibula Treatment by manipulation and plaster fixation Skeletal traction Correction of deformity by wedging the plaster Later treatment Operative reduction and internal fixation Fracture of shaft of fibula Injuries of the ankle and foot Sprain of the ankle Treatment Dislocation of the ankle Treatment Recurrent dislocation of the ankle Pott's fracture Treatment Later treatment Displacement of lower tibial epiphysis Fractures of the bones of the foot Fracture of the calcaneum Treatment Fractures and dislocation of the talus Treatment Fracture of shaft of metatarsal March fracture Fracture of the neck of the metatarsal Fracture of the toes Comminuted fracture of the phalanges of the great toe

Traumatic dislocation of the hip-joint This injury is usually the result of a powerful thrust applied in the long axis of the thigh, so that the head of the femur is forced out of the acetabulum. It is often referred to as 'the dashboard dislocation,' because it occurs in head on motor collisions when the knee is forcibly struck by the dashboard. It may be accompanied by a fracture of the margin of the acetabulum. The

Exercises Knee exercises are begun the day after operation, performed lying on the sound side. After a day or two the patient is encouraged to sit up in bed and gentle hip exercises are commenced. Weight bearing is allowed when union is firm which in general is in about three or four months. The nail may or may not be removed at some later date.

Nursing care These patients often present special problems because of their age and fragility. The complications most to be feared are hypostatic pneumonia, bed sores, and stiffness of the joints. A Dunlopillo mattress, water pillow or air ring should be used. The patient must be propped up on pillows in the semi-recumbent position at the first possible moment and should sit up a day or two after operation. She can be turned on to the sound side for treatment of the skin of the back, other pressure areas such as the heels and elbows may require treatment. During the first few days bed bathing and care of the hair and mouth is carried out at the discretion of the ward sister. Thereafter, the materials for the toilet are placed near at hand, and the patient is encouraged to do things for herself and to move about in bed as much as possible, in order to prevent the complications aforementioned. A full nourishing diet and an adequate fluid intake must be ensured.

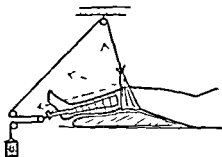

Fig 247
Hamilton Russell traction
(Watson Jones)

Treatment of extracapsular fractures One of the following methods of treatment may be ordered —

(1) *Hamilton Russell traction* This is a means of immobilising the limb by balanced traction. Traction is applied to the limb both longitudinally and in an upwards direction. Horizontal traction is obtained by skin extensions applied in the usual way (Chap XI). Taylor's perforated zinc oxide strapping is often used. Upward traction is exerted by means of a sling placed under the knee. From the sling, a cord is carried round four pulleys arranged on a Balkan beam as shown in Fig 247. The cord runs over a pulley attached to a spreader

(2) *Extracapsular*, when the fracture occurs at the intertrochanteric or pertrochanteric level

The last named readily unite and operative treatment is seldom required. In intracapsular fractures however, slow union and avascular necrosis of the femoral head following deprivation of blood supply renders internal fixation necessary. This method of treatment is always chosen unless absolutely contra-indicated by the state of the general health, and in fact is often a life saving measure because alternative methods of treatment expose the patient to the complications already mentioned.

Treatment of intracapsular fractures One of the following methods of treatment may be advised —

(1) *Rest in bed* with the limb immobilised between sandbags

(2) *Simple traction* by means of skin extensions attached to a weight and running over a pulley fixed to the elevated foot end of the bed

(3) *Early weight bearing in a caliper*. A bucket top caliper is comfortable for elderly patients. Details regarding measurements and application will be found in Chaps V and XII

(4) *Internal fixation by Smith Petersen nail*. The patient is placed on an orthopaedic table and the fracture is reduced by

traction and manipulation. The hip is held in the position of abduction and slight internal rotation. X rays are taken at each stage of the operation. A guide wire is introduced into the femoral neck and head and when it is seen to be in correct position a three flanged nail of exactly the right length is hammered along the guide wire until it lies in a central position along the femoral head and neck.

Post operative treatment As a rule, no splintage is ordered, though the patient may wear a slipper nailed to a transverse piece of wood, this is to prevent external rotation of the limb (Fig 246)

Fig 246

Slipper with wooden cross bar to prevent external rotation of limb after nailing operation (Watson Jones)

(3) *Fixation on an abduction frame with skin extensions*

This method of treatment shares the same hazards as the plaster spica. Application and nursing care is described in Chap. XI.

(4) *Well leg traction* A plaster incorporating the well leg traction apparatus is applied to the sound limb from the toes to the groin, there will be strong upward pressure on this limb, so thick pads of felt are placed on the sole of the foot, round the malleoli, and round the knee.

A pin is then driven through the lower end of the tibia on the affected side, and incorporated in a plaster cast extending from the toes to the upper part of the calf. The traction apparatus is then attached to the pin with the normal limb pushed up and the injured limb pulled down, so that although they lie almost side by side, the normal hip is adducted and the injured hip is abducted (Fig. 248).

Nursing care The patient is at once made to sit up and is made comfortable on pillows and a bed rest. The sitting posture is maintained continuously, and the patient can be lifted on to a bedpan and turned from one side to the other. Toe exercises are commenced at once. Traction is usually required for about twelve weeks, when non-weight bearing exercises to regain knee movements are commenced.

Fracture of the shaft of the femur

Fracture of the shaft of the femur may be due to direct or indirect violence. Deformity and shortening of the limb readily occurs because the action of the powerful muscles of the leg produces overriding, angulation and rotation of the fragments.

Subtrochanteric fracture of the femur In this injury, the proximal fragment is abducted by the gluteal muscles, while the distal fragment is adducted by the adductors. The two fragments are therefore brought into alignment by abducting the limb. Continuous traction may also be necessary, to overcome the pull of the adductors. If the fracture is at a lower level the proximal fragment is not only abducted by the gluteal muscles, but flexed by the ilio-psoas tendon. This type of fracture is treated with the hip joint in flexion.

at the end of the extensions and carries a weight of about 10 lbs. The foot of the bed is then elevated to provide counter traction. A supporting pillow beneath the limb may be ordered.

Nursing care General care is outlined in a previous paragraph. It is essential that the patient does not slip down the bed,

Fig. 248
Well leg traction (Watson Jones)

or the angle of traction is altered. External rotation of the limb must be prevented. The sling under the knee must not become crumpled or pressure sores will result. Foot exercises are practised regularly.

(2) *Fixation in a plaster spica* This is an alternative method of treatment though for obvious reasons it is not the ideal method in elderly patients. The reader is referred to Chap. IV for details regarding application and nursing care.

of the splint, and this in turn leads to the employment of various direct methods of treatment of fractures of the femur.

Clearly to be safe and efficient the Thomas splint, and particularly its ring must be a good fit. The correct splint for a patient is based on the following measurements taken with the patient lying on his back and with both legs together.

Ring The horizontal circumference of the thigh at the level of the perineum (the ring does, of course, not lie horizontally, but the oblique girth is practically the same as the horizontal, and any slight difference is offset by "bedding down" of fat and padding on the ring).

Length The length from the perineum to the plantar surface of the heel, with the foot at right angles to the leg, plus eight inches.

The shape of the ring is important and so is the padding. This must be firm but not too solid and the covering must be of special leather, which must be in good condition, soft and intact. The posterior part must rest against the tuber ischi the outer part and the front must touch the thigh but not press on it and the upper outer end must not press on the anterior iliac spine. The adhesive material to which the extension cords are tied may vary. It used always to be "Holland strapping." This had certain advantages—it was practically non-irritant to the skin, and very adhesive but it needed to be heated to become so and also it needed little diagonal snips made in its edges to make it conform exactly to the shape of the leg. Now a days it is usual to employ some commercial adhesive material slightly elastic transversely, and non elastic longitudinally. It is very easy to apply but sometimes the adhesive substance irritates the skin. Whatever material is used it must lie close on the skin and there must be no creases in it. Creases cause breaks in the skin almost like incisions. Traction can be carried out either by a pulley action over the lower end of the Thomas splint or better still by tying the extension cord to the lower end of the splint. I say "extension cord" but it will be noticed that earlier on I mentioned lamp wick. Lamp wick is in fact the best material to use. It is very easily handled it tends to stay knotted firmly when it is tied, and is soft on the hands which from time to time have to restore the traction. The thigh is suspended between the two parallel bars of the splint by

Treatment (1) *Plaster spica* The limb is immobilised in a plaster spica with the limb abducted (2) *Jones' abduction frame* with skin extensions (3) *Balanced traction* by means of skin extensions and a Thomas' bed splint, or, tied to the elevated foot end of the bed and either flexed at the knee or fitted with a Pearson attachment (4) *Well leg traction* (5) *Open reduction and internal fixation* Internal fixation may be achieved by means of a Kuntscher nail

The Thomas Splint

By Professor BRYAN McFARLAND Director of Orthopaedic Studies
Liverpool University

To those orthopaedic surgeons fortunate enough to have good splint makers, and a nursing staff well trained and experienced in the use of the "Thomas splint"—a colloquial way of referring to the splint designed in 1864 by Hugh Owen Thomas, of 11, Nelson Street, Liverpool—it is surprising that so many methods of internal fixation are employed for fractures of the lower limb. This applies of course principally to fractures of the femur. The Thomas splint properly used can control very nearly every fracture between the acetabulum and the upper end of the tibia. Fractures below this level though quite responsive to treatment in a Thomas splint, are usually perfectly well treated in plaster of paris.

The principle underlying the Thomas splint is, of course, basically the simple theory that the shortest distance between two points is a straight line so that if one wished say a clothes-line to be straight one would tighten it until a shorter length filled the distance between the two posts. The ring of the Thomas pressing against the tuber ischi and the upper part of the thigh is the equivalent of the one post, the notched end of the splint is the other. The leg is the equivalent of the rope. It is pulled on through adhesive material with lamp wick prolongations, the traction force exerted on the end of the rope being transmitted to the bone through deep fascia and inter muscular septa. The principle is very simple. But there is no doubt that the Thomas splint must be well made and well handled. My feeling is that it is the lack of these two desiderata that accounts for the failure in many places to appreciate the value

turbed. It must be remembered that cords which are initially tight will not remain so indefinitely. There is a little give between the skin and the adhesive material, and there is a little give in the extension cords. During the first few days the tightness of the cords should be inspected every four hours and adjustments made if necessary. If weights are used, with the cord running free over a pulley, somebody may move the weights, knock against the weights, or disturb them when the bed is being changed, and each time this happens the muscles, which have relaxed and settled down under traction, are jerked into activity again and may interrupt the immobilisation. If this method is employed then the pulley should have a simple ratchet arrangement (as described by me in the *British Journal of Surgery*, Vol XXVI No 104, 1939, p 703). During the first day or two when haemorrhage and swelling are present, and the skin may be rather soft, it is an advantage to lift the foot of the bed about ten inches or so, to reduce the pillows, and so allow body weight to draw the upper end of the thigh and its pressure points slightly away from the ring of the splint. Somebody will no doubt point out that this is using body weight as the traction weight, and since it is not fixed the disadvantages of the weights and the pulley still exist. Theoretically this is true but in practice it is not.

The question of whether to splint the foot or not is a little controversial. One must, of course, prevent "postural" foot drop, as it might be called, just as carefully as one prevents foot drop due to pressure on the external popliteal nerve. The disadvantage of splinting the foot at right angles is that to do so may counteract the traction, because the patient may push with the foot against the splint. On the other hand one may not be able to rely on the patient intelligently practising dorsiflexion at intervals and by gently lifting the fore foot a certain amount of pressure on the back of the lower leg and particularly the tendo Achilles is avoided. Therefore, in addition to a cage over the foot to prevent the bed clothes pressing, it is a good idea to have a hoop (like a croquet hoop) attached to the bars of the Thomas with a little strapping along the sole of the foot drawing the toes lightly up towards the hoop. In addition to maintaining dorsiflexion of the foot it is advisable to maintain a little mobility in the patella, both active and passive.

slings on which must be placed a well padded light duralumin shallow gutter splint. This splint should extend from about 1½" below the ring of the Thomas to about 3" below the knee. It is important that the slings should stay where they are put, as they slip down the bars, especially if the upper one slip down, the sling becomes slack (because the bars are nearer together at the lower than at the upper end), and the thigh may sag backwards. I prefer the slings to be made of calico bandage and to tie the upper one round the outer bar and to carry the ends up and tie them to the ring so that the sling cannot slip. I dislike safety pins because they can slip or become "undone," or stick into fingers, and I dislike paper clips because they allow the bandage to slip. The duralumin back splint should, as stated, come only a little way below the knee. It should have its lower end tilted back with a sort of broad lip. The padding on it should be a little thicker at the upper part of the popliteal space but great care should be taken that no pad rests behind the head of the fibula or pressure will fall on the external popliteal nerve and drop foot will result. The skin between the ring and the tuber ischi must not be powdered at least not to any extent or the powder will cake and excoriate the skin. The part of the ring in contact with the skin anywhere should be treated with castor oil or with castor oil and a little zinc ointment. The skin should be moved every four hours a little this way and a little that way especially early in treatment while it is uncertain whether swelling is decreasing or increasing. This also applies to the skin on the inner side of the thigh and groin and below the spine and crest of the ilium. The danger of pressure points must always be borne in mind—the adductor region below the crest of the ilium the tuber ischi the crest of the tibia the Tendo Achilles the malleoli and the heel. These must be protected and in the first week or so they must be inspected every four hours and thereafter daily. Apart from the protection they should be treated as indicated if necessary. Great care must be taken to cover with reasonable wool padding the Tendo Achilles the crest of the tibia and the malleoli. The splint must also be arranged so that the heel does not rest on the bed. It should be clear of the mattress by at least two inches. Fixed traction that is tying the cords to the lower end of the splint has the advantage that the traction cannot be dis-

(e) Other requirements include three strong calico or leather slings for the splint, and paper clips to secure them, gauze and calico bandages, splint wool, safety pins needle and cotton, lampwick extension ties, and tincture of benzoin for painting the skin before Holland strapping is applied.

Reduction of fracture and application of splint The fracture is reduced by manipulation under general or local anesthesia. The surgeon supports the limb and maintains trac-

Fig. 249

Thomas' bed splint with skin extensions applied for fracture of shaft of femur. The splint is then tied to the raised foot end of the bed. The gutter splints and encircling bandage have been omitted. (Watson Jones)

tion while the nurse applies extensions in the manner already described. The splint is then gently guided over the limb and pushed firmly against the ischial tuberosity. The slings are placed beneath the limb and the long gutter splint on top of them. A pad of wool is placed behind the lower end of the femur to help preserve the normal forward curve and to prevent hyperextension of the knee.

The knee joint is held in 5 or 10 flexion at all times. The slings are then adjusted and fastened with the clips. They must be tight enough to allow two thirds of the thigh to be seen above the lateral bars of the splint and one third below. One

This is not the place to go into the modifications and all the general uses of the Thomas splint. It will be recognised that the points to be remembered are not complicated. They are simple, but they must be meticulously observed. Once a Sister and her nurses have accepted them as routine, and once they have been handed on from generation to generation, nobody would use some of the methods now practised in preference to a Thomas splint.

Fracture of mid shaft of femur In fracture of the femur at this level continuous traction is necessary in order to maintain full length and normal alignment of the limb. End to end opposition of at least one half of the fractured surfaces is generally considered satisfactory, but overriding, angulation or rotation of the fragments must be corrected. There may be interposition of muscle flaps between the bone ends, so that reduction is impossible except by operative means.

Treatment (1) *Manipulative reduction* (2) *Immobilisation* by one or two methods —(a) Fixed skin traction in a Thomas' bed splint (3) Balanced skin or skeletal traction

(1) **Fixed skin traction in a Thomas' bed splint** *Requirements* —(a) The mattress is supported by a fracture board, and arrangements are made to elevate the foot end of the bed. (b) A right or left Thomas' bed splint of the correct size, measurements are already described in Chap V. The ring should fit closely against the ischial tuberosity but it must not fit so tightly as to cause pressure sores. If the injury is very recent, remember that swelling of the thigh is inevitable. (c) Skin extensions are made of Holland strapping or perforated zinc oxide strapping as described in Chap XI. Alternatively strips of three inch wide 'one way stretch' orthopaedic strapping may be used. Elastoplast adheres more quickly and closely to the skin but it is more likely to cause extension sores.

(d) Three metal gutter splints, one must be long enough to support the limb from the upper thigh to the lower calf. Two shorter ones are required to enclose the thigh. Any grooves in the splints from previous use are 'ironed out' by moulding them over a rounded surface such as a bed rail or hot water pipe. Splints which have become very misshapen are best treated by placing them on the floor and treading out the dents. Alternatively, plaster slabs may be used as local splints.

Method of application The skin is prepared as for any other operation. A general or local anaesthetic is given, the pin is driven through the upper end of the tibia, and the stirrup is attached. The splint is then guided over the limb until it is in contact with the ischial tuberosity, and the knee flexion

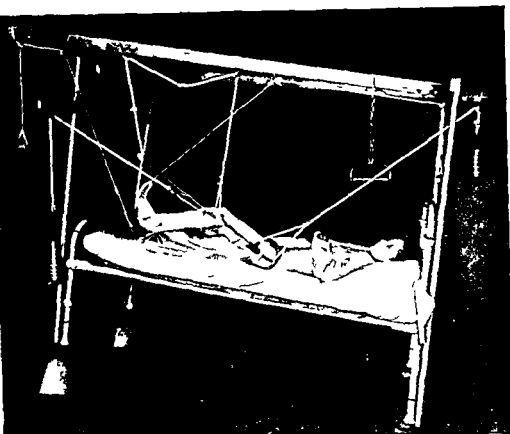

Fig. 20

Fracture of shaft of femur treated by balanced weight traction on a Thomas bed splint with Pearson knee flexion attachment. The gutter plate and encircling bandage have been omitted. (Watson Jones)

attachment is adjusted so that the knee is flexed about 30°. The thigh is supported by a gutter splint and the slings are adjusted as already described. The splint is then slung from the overhead beam at the level of the knee attachment, and from just below the ring by cords which pass over the head of the bed. A weight of from 10 to 20 lbs. is suspended from the stirrup of the pin over a pulley at the foot of the bed. (Fig. 250) The foot may be supported by a gallows or by a piece

sling supports the femur, one the knee, and the other the calf. The extension tapes are pulled taut and fastened to the end of the splint. The small gutter splints are then moulded so that they conform to the shape of the thigh. This is done by grasping a splint at each end and twisting it into a spiral shape so that the upper end lies over the trochanter and the lower end in front of the knee. A smaller one is applied to the inner side of the thigh. Alternatively, plaster slabs can be used. The whole splint is then covered by a firm encircling bandage. A gallow may be used to support the foot, but it must not interfere with the traction. The position is checked by radiographers and by measurement of the limb.

(2) (a) **Balanced skin traction** The splint is tied to the raised foot end of the bed. Not only is traction greatly increased, but the pressure of the ring in the groin is relieved (Fig 249).

Suspension of the splint may be ordered. The splint is slung on an overhead beam by weights which are so balanced as to allow the patient to move about the bed for nursing purposes.

Nursing care The bed splint ring requires the same care as described in Chap. XII. *Pressure sores must not occur*. The extension tapes are kept taut at all times. Forward or backward angulation may be corrected by adjustment of the slings. Lateral angulation may be corrected by adjustment of the gutter splints or by local bandaging over pads of wool. Any such adjustment made by the surgeon must be maintained.

Exercises for the sound limb and for the foot and toes are practised throughout the period of fixation, and quadriceps drill is generally introduced in about four weeks. In uncomplicated fractures in which immobilisation has been perfect, union of the fracture is expected in about twelve weeks.

(2) (b) **Skeletal pin and balanced traction** *Requirements* — (1) A bed elevated at the foot by blocks about 12 in. high with either a single or double Balkan beam or a Pearson bed. The mattress is supported by a fracture board. (2) A Thomas' splint with Pearson knee flexion attachment slings clips three gutter splints splint wool and bandages. (3) A Steinmann pin or Kirschner wire and stirrup. (4) Cords, weights and pulleys.

assiduously, and re-education in walking completes the treatment

(3) **Open reduction and internal fixation** If reduction cannot be obtained by skeletal traction because of interposition of soft parts, internal fixation is supplied either by a tibial graft by a stainless steel plate and screws, or, by a Kuntzeher nail. A plaster splint is applied post-operatively, quadriceps drill

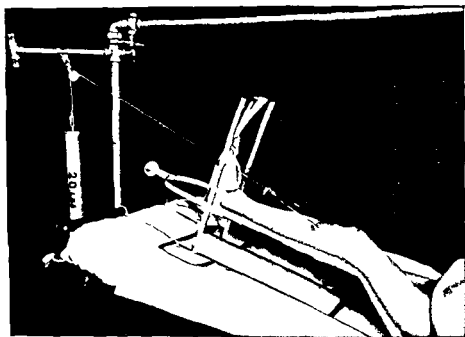

Fig 251

Supracondylar fracture of femur treated by skeletal traction on a Braun's splint (Farquharson)

is begun within a few days, and the plaster is generally removed in about twelve weeks when non-weight bearing exercises are commenced

Supra condylar fracture of the femur Supra condylar fracture of the femur is less common than fracture of the mid shaft. It may be complicated by pressure on the popliteal artery.

Treatment consists of manipulation and skeletal traction on a Thomas bed splint with Pearson flexion piece, or on a Braun's splint. The knee is held in about 20° of flexion (Fig 251)

of strapping applied to the sole and attached to a cord and small weight at the head of the bed. When over riding of the fracture is corrected angulation and rotation is also corrected by manipulation, and controlled by gutter splints plaster slabs wool pads, or adjustment of the slings as already described. If the fragments are in satisfactory end to end opposition, the weight is reduced so that they become impacted. Distraction of the fragments by too heavy weight will cause delayed union or non union of the fracture. *The fracture is reduced by the traction at its initial application not gradually by increasing the weight over a long period.* This also causes delayed union or non union.

Traction is relied upon to maintain end to end opposition of the fragments and maintain the correct length of the limb, not to control angulation or rotation. This is corrected by deliberate manipulation and controlled by local splintage.

When reduction is secure and check X rays show satisfactory position the whole of the splint is covered by a bandage.

Nursing care. The weights are so adjusted that while continuous traction is exerted on the fractured limb, the patient and the splinted limb move about the bed as one unit. The patient can raise himself for bedpanning and for treatment of the back. If the patient is uncomfortable and slides up or down the bed then the weights are not correctly adjusted. The nurse must not rearrange the weights herself, she must not allow passers by to bump against them and there must be no friction between them and the bed or the wall or any other object. They must always hang free. The bed must not be moved. Movement of the pin in its track must be guarded against so as to minimise infection.

Later treatment. A caliper is occasionally ordered. An elastoplast or viscopaste bandage is applied from the toes to the upper calf to prevent oedema with a crepe bandage to the knee. The caliper is applied as for tuberculosis of the knee joint (Chap XII). *It must be weight relieving*, that is, it must be of such a length that the ring is pressed against the tuber ischium and the heel is clear of the boot when the patient stands upright (Fig 47). The caliper is discarded when the fracture is soundly united.

Exercises to recover knee movement are then practised.

iceps is lost and wasting allowed to occur. *Treatment* is as outlined above. Weight bearing is restricted until control of the quadriceps is regained.

Traumatic haemarthrosis This occurs if a severe strain or twist of the knee ruptures the blood vessels of the synovial membrane. The knee swells rapidly, with severe pain, local heat and rise of temperature.

Treatment (a) Rest (b) Aspiration of the joint (c) A pressure bandage (d) A back splint may be ordered (e) Quadriceps drill after ten or fourteen days, or when haemorrhage has ceased.

Injuries of the collateral ligaments Sprain of the internal lateral ligament is caused by an abduction strain of the extended knee. There is swelling, bruising, local tenderness and pain when the knee is manipulated into valgus.

Treatment (a) A pressure bandage (b) Inside raising to the heel of the shoe (c) Quadriceps drill.

The external lateral ligament is less often injured. Treatment proceeds on the lines already described.

Rupture of the internal lateral ligament This is evidenced by pain swelling bruising local tenderness and lateral instability of the joint.

Treatment (a) A plaster cylinder in almost full extension for about two months. Any lateral deviation is corrected when the plaster is applied (b) Quadriceps drill.

Operative treatment may consist of a suture or reconstruction of the ligament.

Rupture of the external lateral ligament occurs less frequently. It is often accompanied by external popliteal nerve palsy. Treatment proceeds on the same lines.

Rupture of the cruciate ligaments The cruciate ligaments may be ruptured by an abduction or hyperextension strain of the knee or by violent blow on the front of the tibia. There is unnatural antero-posterior movement of the tibia on the femur.

Treatment proceeds on the lines laid down for rupture of the internal lateral ligament.

Operative reconstruction of new ligaments may be undertaken.

Dislocation of the knee This may be momentary, accompanying rupture of the ligaments, occasionally it persists

INJURIES TO THE KNEE

The knee joint depends for its stability on its extensor mechanism the quadriceps muscle. Any injury to the joint produces rapid and severe wasting of this muscle, which in itself constitutes a severe disability, the knee is deprived of its natural support and is unprotected from the strains of weight bearing. It is therefore of vital importance that contraction of the quadriceps is commenced immediately after knee injuries and continued for five minutes of every waking hour. The only exceptions to this rule are cases in which there is an open wound communicating with the joint, or traumatic haemarthrosis. Even then, quadriceps drill is commenced as soon as possible.

Quadriceps drill This is taught by a physiotherapist, but it is such an essential part of the treatment of knee injuries that the nurse should be prepared to supervise the exercise. Vague directions are not enough. The patient should sit or lie in a comfortable position and the exercise is demonstrated on the sound side first, clothing such as tight pyjama trousers must not be allowed to interfere with the exercise. Place a hand behind the knee and instruct the patient to press the knee down against it to the command, "tighten—and relax." A strong contraction of the quadriceps should then be seen; it must be followed by complete relaxation. *Alternate contraction and relaxation of the muscle is performed for five minutes hourly.* Some patients cheat by contracting the gluteus maximus instead, the control of the quadriceps being completely inhibited. This must be overcome at all costs. It may be necessary to demonstrate the exercise on oneself or on some other healthy individual. Massage and electrotherapy is rarely ordered; it cannot take the place of the patient's own efforts and only encourages inertia. When the patient has mastered the technique of quadriceps contractions he then progresses to straight leg raising first against gravity only, then against the resistance of a weight tied to the foot.

Traumatic synovitis This may follow an injury to the knee producing pain, swelling and effusion.

Treatment (a) A few days rest. (b) A pressure bandage (see page 349). (c) Quadriceps drill. (d) A back splint may be ordered applied in almost full extension.

Recurrent synovitis may occur if full control of the quad

Post operative treatment A pressure bandage is applied as soon as the operation is completed, the surgeon usually prefers to do this himself. The limb is then bandaged to a metal back splint in full extension. The back splint should be covered with only a thin layer of wool, because thick padding combined with the bulk of the pressure bandage would not allow full extension of the knee. Alternatively, the upper and lower ends of the back splint may be padded, leaving a gap in the middle in which the pressure bandage will rest. The limb is then supported on a pillow.

Quadriceps drill is resumed as soon as the patient recovers consciousness and is continued for five minutes of every hour. On the second day, the pressure bandage may be cut, especially if there is swelling of the leg, and a fresh one applied.

Application of a Jones' pressure bandage Wind a thick layer of splint wool around the knee. Start to bandage directly over the joint. Take three tight firm turns straight round the knee, add another layer of wool, then three more turns of bandage and so on until all the bandage is used up. Some surgeons prefer to extend the bandage to the top of the supra patellar pouch, others take it only to the upper border of the patella.

Exercises are continued hourly throughout the day. About the eighth or tenth day, the sutures are removed and the back splint discarded. If the quadriceps are powerful and knee movement perfectly controlled, the patient is allowed up. A longer period of non weight bearing is advised if there is any effusion in the knee. An inside raising to the heel of the shoe may be ordered.

Re education in heel and toe walking is essential, the patient is taught to walk without a limp, and the knee must be fully extended at every step.

The external semi lunar cartilage is less often injured than the internal. Treatment proceeds on the same lines.

Cyst of the external semi-lunar cartilage A cyst of the external semi lunar cartilage appears as a localised swelling on the outer side of the knee. *Treatment* consists of removal of the cartilage and cyst. After care proceeds as laid down for removal of a semi lunar cartilage.

Loose bodies in the knee joint These are due to the following causes —(1) *Osteochondritis dissecans*, a condition in

Treatment (a) Reduction by traction and pressure (b) Plaster fixation, weight bearing is allowed in about six weeks (c) Quadriceps drill

Operative treatment consists of open reduction Dislocation of the knee may be complicated by vascular catastrophe or by nerve involvement such as damage to the external popliteal nerve

Injuries to the semi lunar cartilages *The internal semi lunar cartilage* (medial meniscus) is more often torn than the external, because of its attachment to the internal lateral ligament

The mechanism of injury is a weight bearing rotation strain, either when the tibia is forcibly externally rotated on the femur or, the femur is internally rotated on the fixed tibia Tears of the internal semi lunar cartilage occur mainly in miners and footballers whose occupations subject the knee to the forces described

Clinical features An accurate and detailed history will reveal the occurrence of a rotation strain The patient describes a sharp pain on the inner side of the knee, accompanied by a tearing sensation He may fall to the ground and be unable to rise The joint may 'lock' in semi flexion It can be flexed, but not extended, extension may be restored spontaneously or by manipulation by the patient or his friends The recurrent case learns to 'unlock' the knee for himself but complains that the knee feels unstable and 'lets him down'

The patient is examined lying on a couch, the trousers are removed, and both knees are exposed There may be swelling and effusion and local tenderness over the affected cartilage Wasting of the quadriceps may be marked manipulation of the knee by the surgeon may elicit a 'click' or movement of the displaced cartilage may actually be felt

X rays are generally ordered to exclude loose body formation

Treatment This consists of an operation to remove the affected cartilage (meniscectomy) in order to prevent recurrent trauma to the joint and subsequent osteo arthritis

Preparation for operation Intensive quadriceps drill is introduced at once In addition to the routine preparation, the skin is prepared from the groin to the toes

Dislocation of the patella Lateral mobility of the patella varies greatly in different individuals. It may be dislocated by a strain of the knee or by direct violence and is accompanied by a traumatic synovitis of the knee. *Treatment* (a) A back splint or guarding plaster for about two months. (b) Quadriceps drill. (c) Active exercises and re-education in walking when the plaster is discarded.

Recurrent dislocation of the patella This may be due to a congenital abnormality of the knee joint or may follow a previous injury. *Treatment* may consist of transplantation of the tibial tubercle to the inner side of the tibia and reconstruction of the capsule followed by a guarding plaster and quadriceps drill. Weight bearing is allowed in about two months.

Fracture of the external condyle of the tibia This injury is due to an abduction strain of the knee and is usually accompanied by tearing of the medial collateral ligament.

Treatment usually consists of continuous skin traction in a Thomas bed splint, with the knee bandaged into varus. This is retained for about six weeks when non-weight bearing exercises are commenced. Operative reduction is sometimes required and gross disturbance of joint surfaces with subsequent osteoarthritis may necessitate arthrodesis of the knee at a later date.

FRACTURES OF THE TIBIA AND FIBULA

Fracture of the shaft of the tibia and fibula This may be due to direct or indirect violence. It is often compound because the tibia lies subcutaneously. In oblique and spiral fractures, there is a strong tendency to overriding of the fragments.

Treatment consists of manipulative reduction and plaster fixation. The knee is flexed sometimes over the end of a table and after manipulation a posterior slab is applied from the toes to just below the knee. This is quickly enclosed in a plaster bandage and as the plaster sets, the fragments are moulded by the surgeon's hands. When the plaster has set firmly, the knee is straightened until it is held in a position of 10 or 15 flexion and the plaster is extended up to the groin. During application, a ridge at the junction of the two halves of the plaster must be avoided.

which a small flake of bone becomes detached from the articular surface of the femoral condyle or more rarely, from other parts of the articular surface (2) *Osteoarthritis of the knee* with detachment or fracture of osteophytes (3) *Chondromata* of the knee joint

Loose bodies may produce symptoms similar to those of cartilage lesions, such as recurrent pain, locking and effusion.

Treatment consists of removal of the loose body. Post-operative treatment proceeds on the lines already described for meniscectomy. Synovectomy may be indicated for multiple chondromata.

Rupture of the quadriceps occurs when a violent contraction of the quadriceps is made in attempting to avoid a fall. The patient experiences a painful tearing sensation, the knee joint fills with blood and active extension of the knee is lost. A gap can usually be felt between the torn muscle fibres.

Treatment consists of operative repair. The limb is immobilised in full extension on a back splint or in a plaster cylinder for three weeks. Quadriceps drill and exercises are commenced in about ten days. Thereafter, mobilisation without weight bearing is commenced and continued until the knee flexes 90°.

Fracture of the patella occurs in accidents as described above. *Treatment* is by one of the following methods —

(a) Suture of the lateral quadriceps expansion and excision of patella. The after care is as already described for suture of ruptured quadriceps.

(b) Suture of lateral quadriceps expansion and patella, followed by the application of a plaster cast in almost full extension. Quadriceps drill is started at once, and weight bearing in plaster in a few days. The plaster is worn for about two months followed by active exercises and re-education in walking.

Stellate fracture of the patella may occur as a result of direct violence and is often compound. Those with only minor displacement require a guarding plaster for about three weeks. Quadriceps drill and weight bearing starts immediately. Manipulative reduction is sometimes necessary but if the displacement is such as to preclude the restoration of smooth joint surfaces operative excision of the patella is the usual method of treatment.

may be incorporated in the plaster, but in general, a large old boot worn over the plaster is comfortable and convenient. The patient is taught to walk with a normal gait and encouraged to follow his usual pursuits.

Control of oedema When the plaster is finally removed, oedema is controlled by an elastoplast or viscopaste bandage applied as described in Chap XXIV.

Physiotherapy Exercises for the quadriceps and the toes are practised throughout, on removal of plaster, mobilising



Fig 253

Shows the method of wedging the cast to correct angulation in a fracture of the tibia

exercises for the knee, ankle and foot are introduced, and re-education in walking completes the treatment.

Operative reduction and internal fixation This may be advised in those fractures in which it is thought that manipulation is likely to fail, and may consist of a single screw, a plate and screws, or a bone graft from the opposite tibia. After treatment proceeds as already described.

Fracture of the shaft of the fibula occurring as a result of direct violence is a simple injury which is treated by the application of an elastoplast bandage. It is, however, often part and parcel of a Pott's fracture.

INJURIES OF THE ANKLE AND FOOT

Rupture of the tendo Achilles This injury occurs in the middle aged and elderly, as a result of some unaccustomed strain

Skeletal traction This may be ordered if the reduction is unstable. A Steinmann's pin or Kirschner wire is driven through the lower end of the shaft of the tibia, and incorporated in a plaster cast. The traction pin is fixed to a stirrup and the limb supported on a Braun's splint (Fig 252) or in a flexed Thomas' bed splint which in turn may be suspended to a Balkan beam. From 5 lbs to 10 lbs of weight is suspended over a

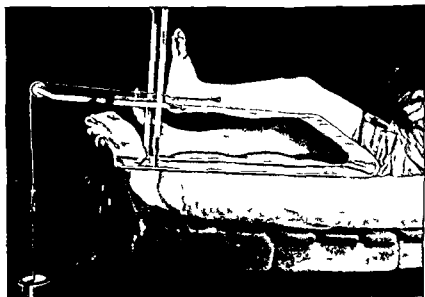

Fig 252

Fracture of shaft of tibia treated by skeletal traction and plaster fixation. The limb is supported on a Braun's splint (Watson Jones)

pulley and the foot of the bed is elevated. A new unpadded plaster is applied in a week or two when swelling has subsided and the traction pin is removed when the plaster has set.

Correction of deformity by wedging the plaster If alignment is not perfect it may be corrected by wedging the plaster at a site indicated by the surgeon. Pieces of cork are inserted into a split in the plaster and the position of the fragments is checked by radiographs (Fig 253).

Later treatment Toe exercises are commenced at once. Clawing of the toes must be prevented. Weight bearing in a closely moulded unpadded above knee plaster is usually ordered in about six weeks at the surgeon's discretion. A walking iron

the plaster is dry. The plaster is renewed when the swelling subsides and is worn for about ten weeks. Thereafter elastoplast strapping is applied from the toes to the knee for a week or two and foot exercises and re-education in walking are commenced.

Recurrent dislocation of the ankle joint may follow an untreated severe sprain, the ankle "lets the patient down" when walking on uneven ground.

Treatment may consist of an outside raising to the heel or a shoe with a flat wide heel or an inside iron and outside T strap. Exercises are given to strengthen the peroneal muscles. Operative repair of the external collateral ligament may be advised.

Fracture dislocation of the ankle joint—(Pott's fracture)
Various fracture dislocations of the ankle joint are referred to as 'Pott's fracture'. The essential feature is a fracture of the lower end of the fibula, with rupture of the internal collateral ligament with or without avulsion of the internal malleolus and lateral or posterior dislocation of the ankle joint. The fracture may be further complicated by a posterior marginal fracture of the lower end of the tibia. Pott's fracture of the common type is sustained by abduction adduction or rotation strains of the ankle joint often as a result of some simple accident such as slipping off the pavement. It is common amongst elderly women.

Treatment Treatment of Pott's fracture consists of manipulation and plaster fixation with the foot in right angled dorsiflexion. Inversion or eversion of the foot may be required according to the type of fracture. In cases in which swelling ecchymosis or blistering is severe the patient may be kept recumbent with the limb elevated on pillows and immobilised in a posterior plaster shell until the swelling subsides. Otherwise reduction is undertaken as soon as possible. In uncomplicated cases an unpadded plaster cast is applied immediately after reduction but if gross reaction or swelling is expected a padded cast is applied and the patient is confined to bed. The plaster is changed to an unpadded one as soon as the swelling subsides. In cases without gross bone damage and in which reduction is secure weight bearing in plaster is allowed in a few days. In more severe cases it is allowed as soon as an unpadded plaster

when the calf muscles are actively contracting. There is pain, swelling and bruising at the site of rupture, and the patient is unable to walk or rise on the toes. A gap in the tendon may be palpable.

Treatment Operative repair is usually required, followed by plaster fixation with the knee flexed and the foot in full equinus. After about a month, a below knee plaster is applied and the degree of equinus of the foot is gradually reduced in successive plasters. Fixation is usually required for about three months. Foot exercises and re-education in walking complete the treatment.

Partial rupture of the tendo Achilles is treated by fixation in plaster with the foot in equinus for about two months.

Sprain of the ankle joint is most commonly due to a sudden inversion or plantar flexion strain such as is sustained in slipping off the pavement. There is swelling, pain, local tenderness and bruising just below and in front of the external malleolus. Lateral instability of the joint must be excluded by examination.

Treatment If there is severe swelling the limb is elevated on pillows and firmly bandaged over wool. In the usual case however elastoplast strapping is applied from the toes to the knee using firm even pressure and carrying the strapping from within outwards so that the foot tends to be everted. The foot is held at the right angle to avoid creases in front of the ankle joint, and no gaps must be left in the strapping. Non-weight bearing exercises are commenced at once and walking is allowed in a few days. Full recovery is expected in about three to six months.

Dislocation of the ankle joint In very severe sprains the external collateral ligament is avulsed from the external malleolus. In addition to the swelling, bruising and local tenderness there is unnatural mobility of the talus when the foot is manipulated into inversion. X-ray examination with the foot held in full inversion will reveal the lateral tilt of this bone. Sometimes a slice of bone is avulsed from the lateral malleolus by the ruptured ligament.

Treatment consists of an unpadded plaster cast with the foot at a right angle and in neutral rotation. Toe exercises are commenced at once and weight bearing is allowed as soon as

the plaster is dry. The plaster is renewed when the swelling subsides and is worn for about ten weeks. thereafter elastoplast strapping is applied from the toes to the knee for a week or two and foot exercises and re-education in walking are commenced.

Recurrent dislocation of the ankle joint may follow an untreated severe sprain, the ankle "lets the patient down" when walking on uneven ground.

Treatment may consist of an outside raising to the heel of a shoe with a flat wide heel or, an inside iron and outside T strap. Exercises are given to strengthen the peroneal muscles. *Operative repair of the external collateral ligament* may be advised.

Fracture dislocation of the ankle joint—(Pott's fracture)
Various fracture dislocations of the ankle joint are referred to as 'Pott's fracture'. The essential feature is a fracture of the lower end of the fibula with rupture of the internal collateral ligament with or without avulsion of the internal malleolus and lateral or posterior dislocation of the ankle joint. The fracture may be further complicated by a posterior marginal fracture of the lower end of the tibia. Pott's fracture of the common type is sustained by abduction adduction or rotation strains of the ankle joint, often as a result of some simple accident such as slipping off the pavement. It is common amongst elderly women.

Treatment Treatment of Pott's fracture consists of manipulation and plaster fixation with the foot in right angled dorsiflexion. inversion or eversion of the foot may be required according to the type of fracture. In cases in which swelling ecchymosis or blistering is severe the patient may be kept recumbent with the limb elevated on pillows and immobilised in a posterior plaster shell until the swelling subsides. Otherwise reduction is undertaken as soon as possible. In uncomplicated cases an unpadded plaster cast is applied immediately after reduction but if gross reactionary swelling is expected a padded cast is applied and the patient is confined to bed. The plaster is changed to an unpadded one as soon as the swelling subsides. In cases without gross bone damage and in which reduction is secure weight bearing in plaster is allowed in a few days. In more severe cases it is allowed as soon as an unpadded plaster

when the calf muscles are actively contracting. There is pain, swelling and bruising at the site of rupture, and the patient is unable to walk or rise on the toes. A gap in the tendon may be palpable.

Treatment Operative repair is usually required followed by plaster fixation with the knee flexed and the foot in full equinus. After about a month a below knee plaster is applied and the degree of equinus of the foot is gradually reduced in successive plasters. Fixation is usually required for about three months. Foot exercises and re-education in walking complete the treatment.

Partial rupture of the tendo Achilles is treated by fixation in plaster with the foot in equinus for about two months.

Sprain of the ankle joint is most commonly due to a sudden inversion or plantar flexion strain such as is sustained in slipping off the pavement. There is swelling, pain, local tenderness and bruising just below and in front of the external malleolus. Lateral instability of the joint must be excluded by examination.

Treatment If there is severe swelling, the limb is elevated on pillows and firmly bandaged over wool. In the usual case however elastoplast stripping is applied from the toes to the knee using firm even pressure and carrying the strapping from within outwards so that the foot tends to be everted. The foot is held at the right angle to avoid creases in front of the ankle joint and no gaps must be left in the strapping. Non-weight bearing exercises are commenced at once and walking is allowed in a few days. Full recovery is expected in about three to six months.

Dislocation of the ankle joint In very severe sprains the external collateral ligament is avulsed from the external malleolus. In addition to the swelling, bruising and local tenderness there is unnatural mobility of the talus when the foot is manipulated into inversion. A ray examination with the foot held in full inversion will reveal the lateral tilt of this bone. Sometimes a flake of bone is avulsed from the lateral malleolus by the ruptured ligament.

Treatment consists of an unpadded plaster cast with the foot at a right angle and in neutral rotation. Toe exercises are commenced at once and weight bearing is allowed as soon as

ing on crutches is permitted provided the injured foot is not put to the ground but if both os calcis are fractured as is often the case the patient is confined to bed for the full period of twelve weeks

Fracture of the os calcis with gross displacement and subsequent vascular necrosis may necessitate arthrodesis of the subastragloid or even the mid tarsal joints

Fractures and dislocations of the talus (astragalus)

Fracture of the talus is sustained in dorsiflexion injuries of the foot and may be accompanied by partial or complete dislocation of the bone. Dislocation without fracture is due to a severe inversion strain or to an injury which forces the forefoot into abduction or adduction. In the latter injury there may also be fracture of the scaphoid (navicular) or of the metatarsals

Treatment Uncomplicated cases are treated by manipulation and the application of a below knee plaster holding the foot in right angled flexion. Fracture of the neck of the talus with subtaloid dislocation requires fixation in a position of full equinus and eversion. In some cases skeletal transfixation or open reduction is necessary to replace the displaced talus. Weight bearing is not permitted if the blood supply to the bone is in doubt. Vascular necrosis may cause degenerative arthritis and subtaloid arthrodesis is then indicated

Fracture of the shaft of the metatarsal is generally due to a direct injury. Treatment consists of immobilisation in a walking plaster until union is sound

March fracture This is a crack fracture of the shaft or neck of the second third or fourth metatarsal. It is so named because it is a fatigue fracture sustained by soldiers during route marches, though it may occur during ordinary walking. There is a predisposition to march fracture of the second metatarsal in "metatarsus atavicus," a congenital abnormality in which the first metatarsal is shorter than normal, so that excessive weight is borne on the second

The patient complains of pain beneath the affected metatarsal, which is tender to pressure. X rays may show no fracture until two or three weeks after it has in fact occurred, when continued weight bearing has caused excessive callus formation

Treatment consists of a walking plaster which is worn until union is sound

can be applied. The patient either wears a plaster boot or a walking iron is incorporated in the plaster. Toe exercises are practised throughout the period of immobilisation, which in general is not less than eight to ten weeks. Walking in plaster is encouraged as circulation and muscle tone is thereby maintained.

Later treatment As in all lower leg fractures, elastoplast strapping or viscopaste bandage is applied from the toe to the knee on removal of plaster to prevent swelling. Movement of the joint is recovered by active exercises. Re-education in walking is essential. An inside raising to the heel of the shoe may be ordered. In very heavy patients further protection of the ankle joint by an outside iron and inside T strap is occasionally advised.

Open reduction and internal fixation by one or more screws may be undertaken in very unstable fractures.

Displacement of the lower tibial epiphysis Treatment of this injury proceeds on the same lines as for a Pott's fracture. Compression of the epiphysis may very occasionally lead to premature fusion and arrest of growth of the tibia, with late deformity.

Fractures of the bones of the foot

Fracture of the calcaneum (os calcis) is usually the result of a fall from a height when the patient lands heavily on his heels. It is not uncommonly accompanied by a fracture of the spine. The diagnosis is made from the typical history of a fall on the feet, the painful and tender heel, the broadening of the os calcis and the limitation of inversion/eversion movement when movement of the ankle is relatively free. Radiographs in special positions may be ordered.

Treatment There are various schools of thought in the treatment of this injury, but the most widely held view at the present moment is that no fixation should be applied. Older methods utilised plaster fixation and mechanical devices to attain and maintain reduction. These methods are credited with causing permanent stiffness and pain in the foot.

The patient is prevented from weight bearing on the injured limb for twelve weeks and is taught exercises to develop all muscle groups controlling the foot and ankle. Weight bear-

CHAPTER XXVII

INJURIES OF THE SPINE, RIBS AND PELVIS

Fracture of the spine Fracture of a vertebral body Treatment
Isotural reduction and application of plaster by the Watson
Jones method Later treatment Treatment by recumbency and
exercise Fracture dislocation of the spine Fracture or dis-
location of the cervical spine Crush fracture of cervical vert-
ebral body Application of plaster jacket Dislocation or fracture
dislocation of cervical spine Treatment Skull traction Fracture
or dislocation of the spine with paraplegia Treatment Nursing
care Prevention of pressure sores Management of bowel and
bladder Later treatment Fracture of a transverse process Treat-
ment Fracture of the rib Treatment by trapping Fracture
of the pelvis Treatment Watson Jones isotural reduction and
double plaster spica Suspensory sling Continuous traction

FRACTURE OF THE SPINE

FRACTURE of the spine may involve the vertebral body, or one of the processes such as the transverse or spinous process. The close proximity of the spinal cord should be remembered, damage to this structure may result in paraplegia.

Fracture of a vertebral body occurs most commonly in the dorso-lumbar region, and is due to a flexion injury such as is sustained in falling from a height and landing on the heels, but tocks, head or shoulders. There is generally a small localised kyphosis due to prominence of one spinous process. The patient may or may not complain of pain and there may be evidence of damage to the spinal cord.

In transporting a patient suspected of having sustained a fracture of the spine it is important to avoid forward flexion of the spine. The patient should therefore be kept in the prone position with pillows under the head and chest.

Treatment depends upon the type of fracture. Uncomplicated fractures may be treated by one of the following methods.

1 *Recumbency with early active exercises* is sufficient in some stable types of fracture. The patient is kept in bed until severe pain has subsided (usually 2-4 weeks). Extension exercises are commenced on the lines described on page 401 and gradually increased in strength until full activity is resumed in about 3-4 months.

Fracture of the neck of the metatarsal is usually due to direct injury. The metatarsal head is displaced into the sole of the foot, so that malunion causes severe pain and disability.

Treatment consists of pulp traction to the toe fixed to a wire extension which is incorporated in a plaster cast, the cast is well moulded beneath the metatarsal heads to restore the transverse arch. Traction is continued for about four weeks and a walking plaster is worn for a further period of about three weeks. Operative reduction is sometimes necessary. Malunited fracture of the metatarsal neck is treated by excision of the metatarsal head.

Fractures of the toes Fracture of the proximal phalanx of the toe is usually due to direct violence. The displacement corresponds to similar fractures of the proximal phalanges of the fingers—flexion of the distal interphalangeal joint and hyperextension of the proximal interphalangeal joint.

Treatment proceeds on the same lines i.e. the toe is immobilised in flexion until union is sound.

Comminuted fracture of the phalanges of the great toe is due to a direct crushing injury such as a weight dropped on the toe and may be compound.

Treatment consists of a collodion and ribbon gauze splint. Weight bearing is allowed in a boot with the toe cap cut out and fitted with a metatarsal bar to the sole. Drilling of the toenail may be required to relieve the pain of a sub ungual haematoma.

CHAPTER XXVII

INJURIES OF THE SPINE, RIBS AND PELVIS

Fracture of the pine Fracture of a vertebral body Treatment
Isotural reduction and application of plaster by the Wat on
Jones method Later treatment Treatment by recumbency and
exercise Fracture of location of the pine Fracture or dis-
location of the cervical pine Crush fracture of cervical vert-
ebral body Application of plaster jacket Dislocation or fracture
of location of cervical pine Treatment Skull traction Fracture
or dislocation of the pine with paraplegia Treatment Nursing
care Prevention of pressure on Management of bowel and
bladder Later treatment Fracture of a transverse process Treat-
ment Fracture of the rib Treatment by trapping Fracture
of the pelvis Treatment Wat on Jones isotural reduction and
double plaster spica Suprapubic line Continuous traction

FRACTURE OF THE SPINE

FRACTURE of the spine may involve the vertebral body, or one of the processes such as the transverse or spinous process. The close proximity of the spinal cord should be remembered. Damage to this structure may result in paraplegia.

Fracture of a vertebral body occurs most commonly in the dorso-lumbar region, and is due to a flexion injury such as is sustained in falling from a height and landing on the heels, but tocks, head or shoulders. There is generally a small localised kyphosis due to prominence of one spinous process. The patient may or may not complain of pain and there may be evidence of damage to the spinal cord.

In transporting a patient suspected of having sustained a fracture of the spine, it is important to avoid forward flexion of the spine. The patient should therefore be kept in the prone position with pillows under the head and chest.

Treatment depends upon the type of fracture. Uncomplicated fractures may be treated by one of the following methods.

1 *Recumbency with early active exercises* is sufficient in some stable types of fracture. The patient is kept in bed until severe pain has subsided (usually 2-4 weeks). Extension exercises are commenced on the lines described on page 401 and gradually increased in strength until full activity is resumed in about 3-4 months.

2 A plaster jacket, recumbency, and early active exercises

This may be ordered for more severe injuries. The plaster jacket is applied in head traction (Fig 14) and is worn until union is sound. Exercises are carried out as described on page 401.

3 Postural reduction and application of plaster jacket by the Watson Jones method

As a rule, anaesthesia is unnecessary, though spinal anaesthesia is sometimes employed. Two tables, one about a foot higher than the other, are arranged end

Fig 254

Postural reduction of fracture of spine. Note that the higher table is clear of the chest and the legs are supported only to the upper thighs. A plaster jacket is applied in this position. (Watson Jones)

to end so that the space between them is a little more than the length of the patient's trunk. All materials for applying the plaster jacket are placed at hand. (See Chap IV.) A double layer of vesting is applied and stitched between the legs. The patient is then lifted into position: the arms are supported on the higher table which is clear of the chest, the lower table supports the legs only so far as the upper thighs, so that the trunk sags down between them until the limit of hyperextension of the spine is reached (Fig 254). A loop of bandage tied to the upper table and grasped by the patient sometimes gives a sense of security and aids relaxation. Strips of adhesive felt may be placed around the lumbosacral region so as to avoid pressure sores. The plaster jacket is then quickly and smoothly applied. It

must extend from the symphysis pubis to the suprasternal notch in front and from the tip of the coccyx to the scapular behind so as to prevent the smallest degree of forward flexion of the spine (Fig 255)

When the plaster is hard, the patient is lifted on to pillows, preferably in the prone position, otherwise with several pillows arranged so as to fill in the hollow of the back. The plaster is trimmed at the axillae to allow movement of the arms. Similarly, it can be trimmed over the thighs to allow the patient to sit in a semi-recumbent position, but not sufficient to allow him to sit bolt upright. *In no circumstances must it be cut away over the sternum and clavicles or over the symphysis pubis.* The patient can be made comfortable by arranging numerous pillows so that the spine is supported in its arched position and the shoulders and thighs fall away from the jacket in front. Other nursing details are described in Chap IV.



Fig 255

Hyperextension jacket for fracture of spine. Note that it extends from the symphysis pubis to above the clavicles (Watson Jones)

Exercises for the spinal muscles are commenced as soon as the plaster is dry and are practised regularly throughout the period of immobilisation. The patient lies prone, and whilst an assistant steadies the legs the head and shoulders are raised from the bed. The patient then raises first one leg and then the other in the air with the knees extended, as his strength increases he raises both legs simultaneously and finally, the head and shoulders and both legs are hyperextended at the same time. After about four weeks the position of the fracture may be checked by radiographs and a new plaster applied by the same method. The jacket is worn for about four to six months, depending on the rate of union. When this is assured, mobilising and strengthening exercises are practised until recovery is complete.

4 *Spinal fusion* is sometimes indicated

Fracture-dislocation of the spine is a dangerous injury because there is a likelihood of damage to the spinal cord with resulting paraplegia

Treatment consists of open operation which is followed by the application of a plaster jacket, or more frequently, by recumbency on a plaster bed



Fig 256

Reduction of fracture of cervical spine The cervical spine is fully extended while the shoulders are supported on a thin strip of wood. A plaster jacket is applied in this position (*By courtesy of Journal of Bone and Joint surgery and Sir Peginald Watson Jones*)

Fracture or dislocation of the cervical spine Crush fractures of the cervical vertebral bodies are less common than in other regions of the spine. Injuries to this region are commonly dislocations or fracture dislocations. X rays of the spine in the position of flexion may be ordered in doubtful cases

Simple crush fracture of a cervical vertebral body
Treatment consists of reduction by hyperextension and immobilisation in a plaster jacket

Method of application A long piece of smooth polished wood 3 ins wide is placed on a table so that it projects about a foot from the end (Fig 256). Alternatively, the posterior bar of a shoulder prop may be utilised. The patient is placed on his

back on the table, supported on the strip of wood as far as the shoulders. The surgeon grasps the head and slowly extends the cervical spine. The neck is hyper extended to its limit, but the head is not tilted back on the atlas so far as to prevent the patient seeing the ground in front of him when weight bearing in plaster is commenced. The arms are abducted out of the way, wool roll padding is applied in figures of eight over the neck, chin, occiput and trunk. The plaster jacket is then quickly and smoothly applied. It must be closely moulded under the occiput and the mandible and extend over the shoulders and down to the iliac crests. The Minerva jacket (Fig 133) encloses the forehead to the eyebrows, in this type of jacket the plaster can be cut away beneath the chin so that the movement of the jaw is permitted. If the forehead is not encircled the angles of the jaws must be included in the plaster. A window is cut over each ear, and sufficient plaster is cut away at the axillae to allow movement of the arms. The patient is returned to bed and the plaster is supported on pillows as already described. In spite of its formidable appearance, this type of jacket is surprisingly well tolerated and uncomplicated cases are usually allowed up in a few days.

Dislocation or fracture-dislocation of the cervical spine

This is a more serious injury, in which the interarticular facets may be locked together. Paraplegia from contusion or compression of the spinal cord is frequently present, and a number of these cases are rapidly fatal.

Treatment Manipulative reduction as already described may be successful, but if there is interlocking of the interarticular facets strong traction is necessary.

Skull traction (Fig 257) Calipers are inserted into the temporal bones under local anaesthesia, the head of the bed is then elevated, and a 15 lb or 20 lb weight is suspended over a pulley, arranged so that traction is exerted in flexion. X rays are taken at intervals until reduction is secured. The weight is then reduced to about 10 lbs and the pulley is lowered so that the neck is extended. Traction is continued for from four to eight weeks depending on the stability of the reduction and the general condition of the patient. A plaster jacket of the Minerva type may then be applied and retained until union is sound. Operative excision of interlocked facets is sometimes indicated.

Fracture dislocation of the spine is a dangerous injury because there is a likelihood of damage to the spinal cord with resulting paraplegia

Treatment consists of open operation, which is followed by the application of a plaster jacket, or more frequently, by recumbency on a plaster bed



Fig 256

Reduction of fracture of cervical spine The cervical spine is fully extended while the shoulders are supported on a thin strip of wood. A plaster jacket is applied in this position. (By courtesy of *Journal of Bone and Joint surgery* and Sir Reginald Watson Jones)

Fracture or dislocation of the cervical spine Crush fractures of the cervical vertebral bodies are less common than in other regions of the spine. Injuries to this region are commonly dislocations or fracture dislocations. X rays of the spine in the position of flexion may be ordered in doubtful cases.

Simple crush fracture of a cervical vertebral body
Treatment consists of reduction by hyperextension and immobilisation in a plaster jacket.

Method of application A long piece of smooth polished wood 3 ins wide is placed on a table so that it projects about a foot from the end (Fig 256). Alternatively, the posterior bar of a shoulder prop may be utilised. The patient is placed on his

back on the table, supported on the strip of wood as far as the shoulders. The surgeon grasps the head and slowly extends the cervical spine. The neck is hyper extended to its limit, but the head is not tilted back on the atlas so far as to prevent the patient seeing the ground in front of him when weight bearing in plaster is commenced. The arms are abducted out of the way, wool roll padding is applied in figures of eight over the neck, chin, occiput and trunk. The plaster jacket is then quickly and smoothly applied. It must be closely moulded under the occiput and the mandible and extend over the shoulders and down to the iliac crests. The Minerva jacket (Fig 133) encloses the forehead to the eyebrows, in this type of jacket the plaster can be cut away beneath the chin so that the movement of the jaw is permitted. If the forehead is not encircled, the angles of the jaws must be included in the plaster. A window is cut over each ear, and sufficient plaster is cut away at the axillae to allow movement of the arms. The patient is returned to bed and the plaster is supported on pillows as already described. In spite of its formidable appearance, this type of jacket is surprisingly well tolerated and uncomplicated cases are usually allowed up in a few days.

Dislocation or fracture-dislocation of the cervical spine

This is a more serious injury, in which the interarticular facets may be locked together. Paraplegia from contusion or compression of the spinal cord is frequently present, and a number of these cases are rapidly fatal.

Treatment Manipulative reduction as already described may be successful, but if there is interlocking of the interarticular facets strong traction is necessary.

Skull traction (Fig 257) Calipers are inserted into the temporal bones under local anaesthesia. The head of the bed is then elevated and a 15 lb or 20 lb weight is suspended over a pulley, arranged so that traction is exerted in flexion. X rays are taken at intervals until reduction is secured. The weight is then reduced to about 10 lbs and the pulley is lowered so that the neck is extended. Traction is continued for from four to eight weeks, depending on the stability of the reduction and the general condition of the patient. A plaster jacket of the Minerva type may then be applied and retained until union is sound. Operative excision of interlocked facets is sometimes indicated.

Fracture-dislocation of the spine is a dangerous injury because there is a likelihood of damage to the spinal cord with resulting paraplegia

Treatment consists of open operation, which is followed by the application of a plaster jacket, or more frequently, by recumbency on a plaster bed



Fig 256

Reduction of fracture of cervical spine. The cervical spine is fully extended while the shoulders are supported on a thin strip of wood. A plaster jacket is applied in this position. (By courtesy of *Journal of Bone and Joint surgery* and Sir Reginald Watson Jones)

Fracture or dislocation of the cervical spine Crush fractures of the cervical vertebral bodies are less common than in other regions of the spine. Injuries to this region are commonly dislocations or fracture dislocations. X rays of the spine in the position of flexion may be ordered in doubtful cases.

Simple crush fracture of a cervical vertebral body
Treatment consists of reduction by hyperextension and immobilisation in a plaster jacket.

Method of application A long piece of smooth polished wood 3 ins wide is placed on a table so that it projects about a foot from the end (Fig 256). Alternatively, the posterior bar of a shoulder prop may be utilised. The patient is placed on his

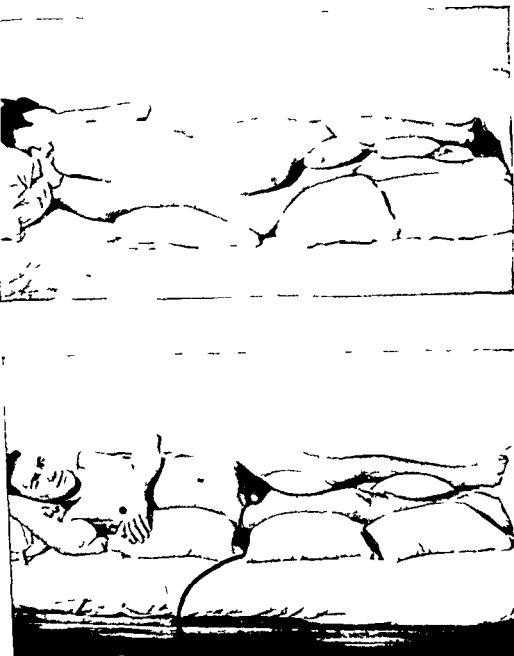

Fig 258

The trunk and limbs are supported on many soft pillows so that no bony prominence is subjected to pressure (Watson Jones)

(Photographs by courtesy of F W Hodswoth)

Fracture or dislocation of the spine with paraplegia

Paraplegia in fracture or dislocation of the spine may be due to contusion, compression, or traction injury. If the cord itself is not seriously damaged, complete recovery is possible once the fracture or dislocation is reduced. Paraplegia may be partial or complete. In complete lesions, there is flaccid motor paralysis, loss of sensation, trophic changes in the skin, incontinence of faeces and retention of urine. If the paralysis is

Fig 257

Skull traction for fracture of cervical spine (Farquharson)

incomplete then it is probably due to bruising of the cord, and at least some degree of recovery may be expected. But if total paralysis shows no sign of recovery in a few weeks complete transection of the cord is almost certainly present. The surgeon will often seek the advice of a neurologist.

Treatment *Early treatment* These patients require unremitting care from the first moment. Nursing care is of paramount importance even in those cases which are selected for internal fixation of the spine. The bed is prepared with a thick soft mattress and the patient is received on to a large number of soft pillows of various sizes arranged as shown in Fig 258. Alternatively large sorbo rubber pads are used, as shown in Fig 259. The object of the pillows or pads is to

support the trunk and limbs in a neutral position and in such a way that no bony point is subjected to pressure. The patient is turned carefully, moving the body and limbs as one unit, at first hourly, throughout the day and night, he lies first on one side then on the back and then on the other side. Again this manoeuvre is essential to prevent the formation of bed sores, and is very important in the early stages

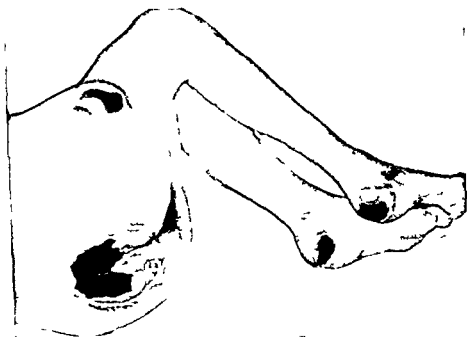

Fig 260

Bed sores over bony prominences were once a contributory cause of death in the paraplegic and must be prevented from the first moment
(Watson Jones)

when trophic changes in the skin are rapidly taking place. In the past those patients with irrecoverable paralysis died miserable lingering deaths which were often due in part to terrible bed sores (Fig 260). Since in the early stages it is often impossible to forecast whether or not recovery is likely to occur, the measures just described must be instituted at once. At one time it was said that bed sores in the paraplegic could not be prevented; this is no longer true. A bed sore in the paraplegic patient is now as disgraceful as it is in one whose spinal cord is intact. The skin is kept scrupulously clean and dry, and pressure points are washed, rubbed with soap and water, dried

Fig 259

Large sorbo rubber pads used instead of pillows to support the trunk and limbs (Watson Jones)

(From the Stoke Mandeville Hospital by authority of Dr L. Guttmann and Miss Hobson)

ation may be effective and it is important that bowel action occurs regularly at the same time each day.

Once some control of the bladder and bowel is established the patient is socially acceptable and his activities are increased. Re-development of the musculature of the upper limbs continues with special emphasis on development of the latissimus dorsi muscle. Sitting up may now be introduced and balance is first learned in this position. At this stage, the patient may be seated out of bed in a wheel chair which is thickly padded with sorbo rubber. He learns to shift his position constantly when seated in the chair. A daily bath is given and the patient learns to manage his own toilet. During his rehabilitation, it may be obvious that he cannot return to his former work—a new trade is chosen and learned. Even if he does not expect to earn his living by it, it is important that he has some interesting occupation and social activities are encouraged. Ball games, archery, darts and javelin throwing are all possible in a wheel chair. Later attempts are made to stand between parallel bars and then with the aid of crutches, when a tripod or four point gait is adopted as described in Chapter III. Calipers are usually ordered.

As time goes on, flaccid paralysis may be replaced by spastic paralysis. If this is troublesome, operative treatment is occasionally required, such as obdurator neurectomy or tenotomy of tight structures—for example of the adductors or the tendo Achilles.

Fracture of a transverse process

Fracture of a transverse process nearly always occurs in the lumbar region, and is usually due to a sudden and powerful contraction of the quadratus lumborum. Tearing of this muscle results in avulsion of the transverse process, the accompanying soft tissue may be extensive and is characterised by pain in the flank which is aggravated by movement of the trunk.

Treatment. A mild degree of injury without separation of the fragments is treated by firm strapping to the lumbar region. Weight bearing is generally allowed in a few days, and exercises are commenced in three or four weeks.

and powdered once each day, the slightest sign of redness of the skin is a danger signal and must be reported at once. As the general condition improves a short period in the prone position may be allowed and timing of the turning ritual is altered to every two hours.

During the first 48 hours, the patient is often profoundly shocked, and until this has passed off it is usual not to attempt treatment of the paralysed bladder and bowel. Treatment will be outlined in ensuing paragraphs. As soon as the patient is well enough, gentle passive movements to all joints are commenced in order to prevent contractures, gradually progressing to full active exercises as recovery begins.

Treatment of irrecoverable paralysis These patients are sometimes transferred to special centres for the treatment of spinal injuries. So long as the upper limbs are sound the patient can be rehabilitated to a happy and useful life even if confined to a wheel chair. He continues to be carefully nursed on many pillows or pads and is turned two or four hourly, depending on the individual case. Pressure points are washed and rubbed daily as mentioned previously and the bed must be kept clean and dry.

Passive movements are continued and as rehabilitation continues treatment in a hydrotherapy pool is instituted. Intensive exercises for the upper limbs are commenced.

Management of the bladder and bowel At first, there is retention of urine but later there is distention with overflow and an indwelling urethral catheter is usually ordered which drains into a bottle placed at the side of the bed. The catheter is changed weekly and a daily bladder wash is usually given. Alternatively a cystostomy may be performed and the bladder irrigated by tidal drainage when the bladder is emptied regularly by a syphon apparatus. A fluid intake and output chart is kept and urinary infection is treated by the administration of antibiotics. Later the patient may regain some control of the bladder and periodic emptying by manual compression or by efforts on the part of the patient may be effective. The bowel is more easily managed, by giving an enema every third day this is preferable to the uncontrolled dribbling which may result from the administration of aperients, later, digital evacu-

tion may be effective and it is important that bowel action occurs regularly at the same time each day.

Once some control of the bladder and bowel is established the patient is socially acceptable and his activities are increased. Re-development of the musculature of the upper limbs continues with special emphasis on development of the latissimus dorsi muscle. Sitting up may now be introduced and balance is first learned in this position. At this stage, the patient may be seated out of bed in a wheel chair which is thickly padded with sorbo rubber. He learns to shift his position constantly when seated in the chair, a daily bath is given and the patient learns to manage his own toilet. During his rehabilitation, it may be obvious that he cannot return to his former work—a new trade is chosen and learned. Even if he does not expect to earn his living by it, it is important that he has some interesting occupation and social activities are encouraged. Ball games, archery, darts and javelin throwing are all possible in a wheel chair. Later attempts are made to stand between parallel bars and then with the aid of crutches when a tripod or four point gait is adopted as described in Chapter III. Calipers are usually ordered.

As time goes on flaccid paralysis may be replaced by spastic paralysis. If this is troublesome, operative treatment is occasionally required, such as obdurator neurectomy or tenotomy of tight structures—for example of the adductors or the tendo Achilles.

Fracture of a transverse process

Fracture of a transverse process nearly always occurs in the lumbar region, and is usually due to a sudden and powerful contraction of the quadratus lumborum. Tearing of this muscle results in avulsion of the transverse process, the accompanying soft tissue may be extensive, and is characterised by pain in the flank which is aggravated by movement of the trunk.

Treatment. A mild degree of injury without separation of the fragments is treated by firm strapping to the lumbar region. Weight bearing is generally allowed in a few days, and exercises are commenced in three or four weeks.

and powdered once each day, the slightest sign of redness of the skin is a danger signal and must be reported at once. As the general condition improves a short period in the prone position may be allowed and timing of the turning ritual is altered to every two hours.

During the first 48 hours, the patient is often profoundly shocked and until this has passed off it is usual not to attempt treatment of the paralysed bladder and bowel. Treatment will be outlined in ensuing paragraphs. As soon as the patient is well enough, gentle passive movements to all joints are commenced in order to prevent contractures gradually progressing to full active exercises as recovery begins.

Treatment of irrecoverable paralysis These patients are sometimes transferred to special centres for the treatment of spinal injuries. So long as the upper limbs are sound the patient can be rehabilitated to a happy and useful life even if confined to a wheel chair. He continues to be carefully nursed on many pillows or pads and is turned two or four hourly, depending on the individual case. Pressure points are washed and rubbed daily as mentioned previously and the bed must be kept clean and dry.

Passive movements are continued and as rehabilitation continues treatment in a hydrotherapy pool is instituted. Intensive exercises for the upper limbs are commenced.

Management of the bladder and bowel At first, there is retention of urine but later there is distention with overflow. An indwelling urethral catheter is usually ordered, which drains into a bottle placed at the side of the bed. The catheter is changed weekly, and a daily bladder wash is usually given. Alternatively a cystostomy may be performed and the bladder irrigated by tidal drainage when the bladder is emptied regularly by a syphon apparatus. A fluid intake and output chart is kept and urinary infection is treated by the administration of antibiotics. Later the patient may regain some control of the bladder and periodic emptying by manual compression or by efforts on the part of the patient may be effective. The bowel is more easily managed by giving an enema every third day; this is preferable to the uncontrolled dribbling which may result from the administration of aperients, later, digital evacu-

is treated by recumbency for a few weeks. The patient is nursed on his back. Fracture of the pelvis with displacement

Fig. 262

Application of double hip spica in lateral recumbency for fracture of the pelvis (Watson Jones)



Fig. 263

Fracture of the pelvis treated by suspensory sling. In some cases the cords holding the sling may be crossed for greater compression of the pelvis (Farquharson)

of fragments or dislocation of the symphysis pubis or sacro iliac joints may be treated by the following methods —

(1) *Watson Jones postural reduction and double plaster spica fixation*. An anaesthetic may or may not be given. The upright perineal post is removed from a hip prop, and the patient is laid on it on the sound side. If greater lateral pressure

Severe cases with fracture of several transverse processes and tearing of the lumbar muscles, require fixation in a plaster jacket extending from the nipple line to the lower pelvis. It is generally applied in the standing position, and is retained for about two months. Weight bearing is allowed in a few days and exercises for the spinal muscles are commenced in about one month, full spinal exercises are gradually introduced when the plaster is removed.

FRACTURE OF THE RIBS

Fracture of the ribs is rarely sustained by children because of the elasticity of the chest wall. In adults, it is usually due to a crushing injury, when the rib gives way at the site of greatest curvature i.e. the angle. There is pain at the site of injury, and respirations are painful and shallow.



Fig 261

Fracture of the ribs treated by application of strapping (Naylor)

Treatment Long strips of adhesive strapping are applied to the chest wall extending either three quarters of the way round, or, in more severe cases encircling the chest completely (Fig 261). The strapping is applied from below upwards and as each strip is applied the patient is instructed 'breathe in—breathe out' the strapping is pulled tightly on the second command so that it is applied whilst the chest is in the position of expiration. Strapping is generally retained for about three weeks. Fracture of the ribs may be accompanied by damage to the lung, and haemothorax or pneumothorax may result.

FRACTURE OF THE PELVIS

Fracture of the pelvis is produced by crushing injuries and may be accompanied by rupture of the bladder or urethra. This complication receives primary consideration and is treated by operative repair. Fracture of the pelvis without displacement

CHAPTER XXVIII

BIRTH FRACTURES AND COMPOUND FRACTURES

Birth fractures. Fracture of the humerus. Fracture of the femur. Fracture of tibia, congenital pseudoarthrosis of tibia. Compound fractures. Immediate nursing care. Operative treatment. After treatment. Treatment of infected compound fracture. Secondary haemorrhage. Later treatment. Amputations.

Birth fractures

THE shafts of the humerus, the femur and the tibia are the commonest sites of fracture in the newly born baby. They are usually sustained during delivery of the infant. Multiple fractures may be present if there is congenital fragility of bone.

Fracture of the humerus

A pad of wool of sufficient size to maintain a moderate degree of abduction is placed in the axilla, and the arm is bandaged to the side.

Fracture of the femur is treated by the application of skin extensions to both legs which are then flexed to the right angle and tied to a bar fixed over the cot. The extension ties must be fastened at sufficient tension to lift the buttocks just clear of the bed (Fig. 264).



Fig. 264

Birth fracture of femur treated by skin extensions fastened to an overhead beam (Naylor)

Fracture of the tibia—congenital pseudoarthrosis of tibia

A fracture of the shaft of the tibia in a newly born baby frequently fails to unite. This condition is known as congenital pseudoarthrosis of tibia. Prolonged immobilisation in plaster may be advised, but internal fixation is frequently necessary.

is required he is laid on the injured side. The body is then covered with a thin layer of wool roll, the iliac crests and sacrum are protected with felt, and a double spica is applied (Fig. 262). It must be closely moulded round the pelvis and lumbar spine. When it has set, the hip prop is cut out, and the hole in the plaster is filled in with padding and covered with a plaster bandage.

When the plaster is dry, the patient is encouraged to lie on his side. Leg exercises are commenced at once. The plaster is usually changed after about six weeks and is retained for about three months.

(2) *Suspensory sling*. A canvas sling is passed beneath the pelvis and attached to cords and weights, in the manner shown in Fig. 263. Side to side compression of the pelvic girdle is provided and the patient is able to lift himself for nursing purposes.

(3) *Continuous traction* is sometimes used in combination with one or other of the aforementioned methods.

CHAPTER XXVIII

BIRTH FRACTURES AND COMPOUND FRACTURES

Birth fractures. Fracture of the humerus. Fracture of the femur. Fracture of tibia. Congenital pseudoarthrosis of tibia. Compound fractures. Immediate nursing care. Operative treatment. After treatment. Treatment of infected compound fracture. Bone marrow haemorrhage. Later treatment. Amputations.

Birth fractures

THE shafts of the humerus, the femur and the tibia are the commonest sites of fracture in the newly born baby. They are usually sustained during delivery of the infant. Multiple fractures may be present if there is congenital fragility of bone.

Fracture of the humerus

A pad of wool of sufficient size to maintain a moderate degree of abduction is placed in the axilla and the arm is bandaged to the side.



Fig. 264

Birth fracture of femur treated by skin extensions fastened to an overhead beam (Naylor)

Fracture of the femur is treated by the application of skin extensions to both legs, which are then flexed to the right angle and tied to a bar fixed over the cot. The extension ties must be fastened at sufficient tension to lift the buttocks just clear of the bed (Fig. 264).

Fracture of the tibia—congenital pseudoarthrosis of tibia
A fracture of the shaft of the tibia in a newly born baby frequently fails to unite. This condition is known as congenital pseudoarthrosis of tibia. Prolonged immobilisation in plaster may be advised, but internal fixation is frequently necessary.

This may consist of a graft taken from the fibula or from the tibia of the other side, or from the tibia of the child's parent

Compound fractures

The shock which follows any severe injury may in the case of a compound fracture be accompanied by haemorrhage. These factors must receive primary consideration, but excision of the wound and reduction of the fracture is undertaken at the earliest possible moment.

Immediate nursing care The patient is received into a warm bed in a quiet corner of the ward, and the foot of the bed is elevated. Clothing is cut away around the wound, and a simple dressing is applied. Emergency splintage such as a gutter splint or plaster shell may be ordered. Haemorrhage is controlled by a firm pad and bandage; a tourniquet is not used unless absolutely necessary. Anti-tetanic or anti-gas gangrene serum is usually given. Warmth is essential, and unless the patient is unconscious or has internal injuries, warm sweetened drinks may be given freely. Rectal salines may be ordered. The pulse rate is recorded every fifteen minutes. A rising pulse rate and increasing pallor combined with cold sweating is reported to the surgeon at once. The administration of oxygen and stimulants may be ordered. Morphine or omnopon may be ordered for the relief of pain. Transfusion of whole blood or of plasma may be commenced at once, and continued throughout the operation.

Operative treatment consists of excision of the wound and reduction of the fracture.

After treatment A closed padded plaster is applied in the theatre after application of a dressing. The limb is elevated on return to the ward. Chemotherapy may be ordered and the temperature chart is closely watched.

Treatment of infected compound fractures If infection is already present, or develops after excision of the wound, further excision of tissues to establish free drainage may be necessary. The nursing care is similar to that described for acute osteomyelitis (Chap. XIV) and the same principles with regard to changes of plaster apply, i.e. so long as the patient is apyrexial and well, staining of the plaster is not regarded as an indication

for changing it. The wound will heal more quickly undisturbed under a closed plaster than if it were constantly being traumatized by meddlesome dressing. Sometimes the pus tracks along the limb under the plaster and causes excoriation of the skin. The plaster should then be changed and the skin is protected by petroleum gauze.

Secondary haemorrhage may be due to erosion of the walls of blood vessels, and is indicated by a sudden onset of pain, rise of pulse rate, pallor and faintness. Such signs must be reported to the surgeon at once. Morphine is generally ordered and blood transfusion is commenced. Exploration of the wound and ligation of the bleeding vessel may be performed.

Later treatment If infection has not occurred after excision of the wound, an unpadded plaster is applied in a few weeks and treatment proceeds as already described for similar simple fractures. If infection has occurred, union of the fracture will be delayed, and prolonged immobilisation is often necessary. Sequestrectomy may be required.

Amputations

Amputation of a limb is performed only after very careful consideration and in general, only as a life-saving measure—for example, in severe injuries, in acute infections with systemic manifestations and in cases of gangrene. Otherwise an amputation may be advised if it is thought that a patient will be better off without a grossly deformed limb which seriously interferes with function or one in which the circulation is impaired, as in arterio sclerosis.

Except in an emergency amputation is performed at the site of election—that is at the point which will provide a stump of such a length that it can readily be fitted with an artificial limb, and where there is sufficient healthy skin from which flaps can be cut to cover the end of the stump without tension. In cases of foot affections, a Symes amputation may be advised, when the limb is divided at the level of the ankle joint. This type of amputation is usually successful because the skin of the heel which is already accustomed to weight bearing is used to cover the end of the stump. Other common sites of election are—in the lower leg, about $5\frac{1}{2}$ inches below the knee joint and

in the thigh, the optimum length for a stump is considered to be about $10\frac{1}{2}$ inches

In the case of emergency amputations where the length of stump and formation of skin flaps is not all that can be desired, reamputation may be indicated at a later date when the patient's life is no longer in danger. When primary suture is performed, a drain is always placed in the wound in such a way that it protrudes through a gap in the pressure bandage which is applied on completion of the operation, this drain is removed after 24 hours without disturbing the pressure bandage. In infected wounds, secondary suture is sometimes indicated.

The perfect amputation stump is conical, smooth, uncrinkled, mobile and free from contractures due to muscle imbalance. Treatment is directed towards this end.

Nursing care Preparation is carried out as for any other major operation. Special attention is paid to scrupulous cleanliness of the limb to be amputated and the skin is prepared according to the surgeon's wishes and covered with sterile towels. A blood transfusion is sometimes commenced in the theatre and continued throughout the operation.

On return to the ward the patient is nursed in an amputation bed with the stump exposed to view and rested on a soft rubber covered pillow. The usual post operative care is given and the dressing is carefully observed for staining and repacked if necessary.

Amputation of a limb is a major operation and for the first few days everything must be done for the patient. As soon as possible the head and shoulders are raised on pillows to prevent chest complications and breathing exercises are given. Complete bed rest is essential and during bed making and treatment of pressure areas the stump should be handled with the utmost gentleness. If the presence of infection is suspected penicillin or some other antibiotic may be ordered and the temperature chart is closely watched. Sedatives are often required for the relief of pain.

Position of the stump At first the surgeon may order the stump to be elevated on pillows but as soon as possible it is lowered into a neutral position to prevent flexion contractures. In mid thigh amputations there is also a tendency to abduction.

contracture at the hip and this can be very troublesome when attempts to use a prosthesis are made. In cases where there is likely to be retraction of skin and soft tissue, *skin traction* may be ordered, when extensions are applied on either side and on the front and back of the thigh and fastened to a weighted cord travelling over a pulley fixed to the foot of the bed. It is important that the limb is held in a neutral position to avoid flexion and abduction contractures. As soon as the patient returns from the operating theatre, a *tourniquet* is fastened to the end of the bed and always kept in sight as a constant reminder of the danger of secondary haemorrhage. This may be a dramatic incident when the patient is seized by a sudden severe pain in the stump and haemorrhage is accompanied by collapse. The tourniquet is applied, the foot of the bed elevated and the surgeon summoned immediately. Sometimes ligation of a bleeding vessel is indicated.

After a few days depending on the individual case, the patient is turned gently into the prone position for a short period. This not only prevents flexion contracture of the stump but also helps to prevent chest and urinary complications. The sutures are usually removed on about the tenth day, and a crepe bandage is applied firmly, evenly and without gaps or wrinkles to encourage even "shrinkage" of the stump. At this stage gentle exercises are commenced, gradually progressing to re-education of all muscle groups around the stump to prevent wasting and contractures. The nurse will co-operate with the physiotherapist by observing the position of the stump each time she passes the patient's bed and by encouraging him to change his position from time to time during the day.

When full healing takes place the skin of the stump is washed and rubbed daily with soap and water, to prepare it for fitting of a prosthesis. Exercises become more vigorous and the patient is seated out of bed in a wheel chair. A knitted sock is worn over the stump, and in some cases a temporary "peg leg" is ordered or the patient is allowed up on crutches until a permanent prosthesis can be supplied. Before leaving hospital the patient is taught daily care of the skin of the stump and the importance of maintaining it in good condition. The artificial limb maker will fit a prosthesis and the patient is taught to use it correctly.

CHAPTER XXX

PERIPHERAL NERVE LESIONS

Causes Classification Clinical features Treatment Conserv-
 ative treatment Splintage Physiotherapy Operative treatment
 Nursing care in peripheral nerve lesions Lesions of peripheral
 nerves in the upper limb The circumflex nerve Treatment The
 musculospiral nerve Treatment Operative treatment The med-
 ian nerve Treatment The ulnar nerve Treatment Delayed
 ulnar paralysis Treatment Lesions of the brachial plexus Treat-
 ment Birth palsies Erb's palsy Treatment Klumpke's palsy
 Treatment Lesions of peripheral nerves in the lower limb The
 great sciatic nerve Treatment The external popliteal nerve
 Treatment

PERIPHERAL nerve lesions arise in many ways. A nerve may be severed by direct violence such as a laceration; it may be compressed by pressure within the body, as in hæmorrhage, or by some outside agency such as a splint or plaster. It may be injured by traction as when the circumflex nerve is stretched in dislocation of the shoulder joint or loss of blood supply may cause death of the axon cylinder as in Volkmann's ischæmia (Chap. XXIV). A peripheral nerve is sometimes affected by poisons such as arsenic or lead.

Peripheral nerve lesions are classified as follows —

(1) Complete division of a nerve and its supporting sheath—*neurotmesis*

(2) A lesion in continuity, with crushing or compression of axons without rupture of supporting sheath—*axonotmesis*

(3) Transient nerve block—*neuropraxia*

Clinical features The lesion may be partial or complete, depending on the degree of injury to the nerve. Peripheral nerves contain both motor, sensory and sympathetic nerve fibres. A lesion of such a nerve will therefore present the following features —

(1) *Paralysis* of all muscles supplied by the nerve below the level of injury

(2) *Anaesthesia* of the area of skin supplied by the nerve

(3) *Trophic changes in the skin*

(4) *Loss of certain tendon reflexes*

Treatment Treatment is largely determined by the degree

of certainty as to whether the lesion is a complete division of the nerve a lesion in continuity or a transient nerve block. In the early days this may be difficult to decide but in cases in which there is an obvious cause of complete severance of a nerve, such as a deep wound early operative suture is undertaken. This is done when there is no risk of infection, usually when healing of the wound has taken place. Paralysis due to a lesion in continuity often recovers spontaneously with conservative treatment if not, exploration is undertaken at a later date. Paralysis due to transient nerve block always recovers with conservative treatment.

Conservative treatment (1) *Splintage* is applied to prevent overstretching of paralysed muscles and deformity from contracture of healthy ones or from the action of gravity. In the case of the hand in which mobility of joints is of paramount importance, splints which allow controlled movement are usually ordered.

(2) *Physiotherapy* This is aimed at the reeducation of paralysed muscles and the prevention of contractures and joint stiffness. The last named is of vital importance, because even if treatment is successful and the paralysed muscles recover, the function of the limb will be greatly impaired if the joints have been allowed to become permanently stiff. Joint stiffness and contractures must therefore be prevented by giving passive movements at least once each day. Active exercises are given to reeducate paralysed muscles, and electrical stimulation is frequently ordered because it retards muscle bulk and minimises wasting.

Operative treatment (1) *Nerve suture* This is followed by immobilisation in a plaster cast in a position which relieves tension on the nerve. For example, suture of the median nerve would require fixation with the elbow and wrist flexed. The joints are gradually straightened as the nerve unites. The rate of regeneration of a nerve is estimated at about one inch a month. Physiotherapy is commenced as soon as plaster fixation is abandoned.

(2) *Tendon transplants* are performed in cases of irrecoverable paralysis. For example, some of the flexor tendons of the wrist are transplanted to the extensors in cases of irrecoverable musculo spiral palsy.

CHAPTER XXIX

PERIPHERAL NERVE LESIONS

Causes	Classification	Clinical features	Treatment	Conservative treatment	Splintage	Physiotherapy	Operative treatment
Nursing care in peripheral nerve lesions							
Lesions of peripheral nerves in the upper limb							
The circumflex nerve							
Treatment							
The musculospiral nerve							
Treatment							
Operative treatment							
The median nerve							
Treatment							
The ulnar nerve							
Treatment							
Delayed ulnar paralysis							
Treatment							
Lesions of the brachial plexus							
Treatment							
Birth palsies							
Erb's palsy							
Treatment							
Klumpke's palsy							
Treatment							
Lesions of peripheral nerves in the lower limb							
The great sciatic nerve							
Treatment							
The external popliteal nerve							
Treatment							

PERIPHERAL nerve lesions arise in many ways. A nerve may be severed by direct violence such as a laceration, it may be compressed by pressure within the body, as in haemorrhage or by some outside agency such as a splint or plaster. It may be injured by traction, as when the circumflex nerve is stretched in dislocation of the shoulder joint or, loss of blood supply may cause death of the axon cylinder, as in Volkmann's ischaemia (Chap. XXIV). A peripheral nerve is sometimes affected by poisons such as arsenic or lead.

Peripheral nerve lesions are classified as follows —

- (1) Complete division of a nerve and its supporting sheath—*neurotmesis*
- (2) A lesion in continuity, with crushing or compression of axons without rupture of supporting sheath—*axonotmesis*
- (3) Transient nerve block—*neuropraxia*

Clinical features The lesion may be partial or complete depending on the degree of injury to the nerve. Peripheral nerves contain both motor sensory and sympathetic nerve fibres. A lesion of such a nerve will therefore present the following features —

- (1) *Paralysis* of all muscles supplied by the nerve below the level of injury
- (2) *Anaesthesia* of the area of skin supplied by the nerve
- (3) *Trophic changes in the skin*
- (4) *Loss of certain tendon reflexes*

Treatment Treatment is largely determined by the degree

of certainty as to whether the lesion is a complete division of the nerve a lesion in continuity or a transient nerve block. In the early days this may be difficult to decide, but in cases in which there is an obvious cause of complete severance of a nerve, such as a deep wound early operative suture is undertaken. This is done when there is no risk of infection usually when healing of the wound has taken place. Paralysis due to a lesion in continuity often recovers spontaneously with conservative treatment if not exploration is undertaken at a later date. Paralysis due to transient nerve block always recovers with conservative treatment.

Conservative treatment (1) *Splintage* is applied to prevent overstretching of paralysed muscles and deformity from contracture of healthy ones or from the action of gravity. In the case of the hand in which mobility of joints is of paramount importance splints which allow controlled movement are usually ordered.

(2) *Physiotherapy* This is aimed at the re-education of paralysed muscles and the prevention of contractures and joint stiffness. The last named is of vital importance, because even if treatment is successful and the paralysed muscles recover, the function of the limb will be greatly impaired if the joints have been allowed to become permanently stiff. Joint stiffness and contractures must therefore be prevented by giving passive movements at least once each day. Active exercises are given to re-educate paralysed muscles, and electrical stimulation is frequently ordered, because it retains muscle bulk and minimises wasting.

Operative treatment (1) *Nerve suture* This is followed by immobilisation in a plaster cast in a position which relieves tension on the nerve. For example suture of the median nerve would require fixation with the elbow and wrist flexed. The joints are gradually straightened as the nerve unites. The rate of regeneration of a nerve is estimated at about one inch a month. Physiotherapy is commenced as soon as plaster fixation is abandoned.

(2) *Tendon transplants* are performed in cases of irrecoverable paralysis. For example, some of the flexor tendons of the wrist are transplanted to the extensors in cases of irrecoverable musculo-spiral palsy.

CHAPTER XXIX

PERIPHERAL NERVE LESIONS

Causes Classification **Clinical features** **Treatment** Conserv-
ative treatment **Splintage** **Physiotherapy** **Operative treatment**
Nursing care in peripheral nerve lesions **Lesions of peripheral**
nerves in the upper limb **The circumflex nerve** **Treatment** **The**
musculo spiral nerve **Treatment** **Operative treatment** **The med-**
ian nerve **Treatment** **The ulnar nerve** **Treatment** **Delayed**
ulnar paralysis **Treatment** **Lesions of the brachial plexus** **Treat-**
ment **Birth palsies** **Erb's palsy** **Treatment** **Klumpke's palsy**
Treatment **Lesions of peripheral nerves in the lower limb** **The**
great sciatic nerve **Treatment** **The external popliteal nerve**
Treatment

PERIPHERAL nerve lesions arise in many ways. A nerve may be severed by direct violence such as a laceration; it may be compressed by pressure within the body, as in hæmorrhage, or by some outside agency such as a splint or plaster. It may be injured by traction as when the circumflex nerve is stretched in dislocation of the shoulder joint, or, loss of blood supply may cause death of the axon cylinder, as in Volkmann's ischæmia (Chap. XXIV). A peripheral nerve is sometimes affected by poisons such as arsenic or lead.

Peripheral nerve lesions are classified as follows —

(1) Complete division of a nerve and its supporting sheath —neurotmesis

(2) A lesion in continuity, with crushing or compression of axons without rupture of supporting sheath—axonotmesis

(3) Transient nerve block—neuroparæsis

Clinical features The lesion may be partial or complete, depending on the degree of injury to the nerve. Peripheral nerves contain both motor, sensory and sympathetic nerve fibres. A lesion of such a nerve will therefore present the following features —

(1) *Paralysis* of all muscles supplied by the nerve below the level of injury

(2) *Anæsthesia* of the area of skin supplied by the nerve

(3) *Trophic changes* in the skin

(4) *Loss of certain tendon reflexes*

Treatment Treatment is largely determined by the degree

exercises are being given and the arm is not allowed to drop helplessly by the side.

An abduction splint is very uncomfortable to wear in bed and the surgeon may allow the patient to sleep with numerous pillows banked up so as to support the limb in right angled abduction. The arm can be firmly bandaged to the uppermost pillow.

Physiotherapy The shoulder joint is carried passively through its full range of movement at least once each day, this is particularly important in elderly patients, and it is essential that full external rotation of the shoulder is preserved. Active exercises and electrotherapy are also given.

The musculo spiral nerve may be severed in lacerations of the arm, or compressed in fracture of the humerus. It is also liable to compression from splints and plasters, from crutches in the axilla, or from a chair back in "Saturday night paralysis". It is sometimes compressed by a tourniquet, or by the edge of an operating table if the arm is allowed to hang over the side.

There is complete wrist drop due to paralysis of all the extensors of the wrist. There is also loss of extension of the thumb and of the metacarpophalangeal joints of the fingers, though the interphalangeal joints can still be extended by the lumbricals and interossei. The grasp is weakened, because the extensors cannot carry out their normal function as "fixation agents" of the wrist. In the normal hand, the wrist is stabilised by its extensors to allow the flexors to function in grasping an object. The nerve to the triceps usually escapes as it is given off in the axilla. Anaesthesia is usually confined to a small area over the dorsum of the web of the thumb. The prognosis is good.

Treatment *Splintage* consists of a cock up splint which must not extend beyond the proximal interphalangeal joints of the fingers. A short metal cock up splint as shown in Fig 63 may be used as a temporary measure, but a long cock up is never used as stiffness of the fingers is more disabling than the paralysis. Other splints include those depicted in Figs 265, 266, 267. They allow flexion and extension of the fingers without stretching the wrist extensors. If these splints are not available, an anterior plaster shell may be used to sup

(3) *Operations on bone* include bone block operations and stabilisation of joints. These operations are performed to correct deformity, to provide stable joints, and to improve the function of the limb as a whole.

Nursing care in peripheral nerve lesions

(1) The limb must be kept at an even temperature. Do not apply direct heat, for fear of burning the insensitive skin, the patient should be warned against touching hot plates, radiators, etc. on the other hand a paralysed limb should never be allowed to become cold and stiff.

(2) Splintage must fit comfortably and perform the function for which it is designed, i.e. the prevention of overstretching of paralysed muscles and deformity due to contracture of healthy muscles or the action of gravity.

(3) The skin must be kept clean and dry. *Pressure sores from splints or plasters must not occur*, if there are trophic changes in the skin they will heal only very slowly.

(4) Avoid swelling by support and by preserving full movement of the joints. chronic oedema will result in fibrosis.

(5) Never allow a paralysed limb to dangle helplessly. Joints which are deprived of their muscular supports are easily dislocated.

(6) Remember the importance of physiotherapy in preventing joint stiffness and in the re-education of paralysed muscles.

LESIONS OF PERIPHERAL NERVES IN THE UPPER LIMB

The circumflex nerve The circumflex nerve lies just below the shoulder joint and for that reason is liable to be stretched in a fracture of the humerus or dislocation of the shoulder. There is partial or complete paralysis of the deltoid so that the arm cannot be abducted and there is anaesthesia of the skin over the lower part of the deltoid.

Treatment *Splintage* consists of an abduction splint. This may be a Littler Jones splint as shown in Fig. 59 or one of the platform type (Fig. 60). A plaster spica with removable lid may be ordered if neither of these splints is available. Unless otherwise ordered, the splint is worn continuously, except when

plane as the fingers. The hand is powerless to grasp an object or even to fasten buttons and the disability is severe. An important feature is the anaesthesia over the palm of the hand and

Fig. 266

Hendry's working splint for musculo-spiral paralysis



Fig. 267

Brian Thomas' working splint for musculo-spiral paralysis.

over the tips of the fingers and thumb, except for the tip of the little finger and the ulnar half of the ring finger (Fig 268) This is a serious matter, because the patient is unable to feel objects (for example, in his pockets) and also because it renders him liable to burns from cigarettes, hot plates, etc. Trophic changes in the skin and nails are marked, median palsy is commonly associated with pain, sweating and coldness of the skin of the hand. This is known as "cruralgia"

Fig. 268

Area of anaesthesia in complete median paralysis (Watson Jones)

port the limb. A posterior plaster shell may be fitted with traction loops attached to finger stalls. Active flexion of the fingers and thumb is then possible against the resistance of the traction loops, which take the place of the paralysed extensors.

Physiotherapy is instituted at once, and proceeds on the lines already described.



Fig. 265

Leather cock up splint for musculospiral paralysis. Note elastic extension straps for the fingers. (Naylor)



Operative treatment. Nerve suture may be performed, followed by fixation in plaster with the wrist dorsiflexed and the elbow in a moderate degree of flexion depending upon the site of suture. In irrecoverable cases tendon transplantation is often employed. The pronator radialis teres is stitched to the extensor tendons of the wrist, the flexor carpi ulnaris to the extensor tendon of the fingers and the flexor carpi radialis to that of the thumb.

The median nerve may be injured in fractures around the elbow or by lacerations of the forearm, wrist or hand. It may be involved in Volkmann's ischaemic contracture. There is paralysis of the flexors of the wrist and fingers except for the terminal phalanges of the ring and little finger. The muscles of the thenar eminence are paralysed so that the thumb is powerless and cannot be abducted or opposed to the little finger. The thenar eminence becomes flattened and the thumb assumes a characteristic position as it falls back into the same

of cardboard with the two thumbs laid flat, the terminal interphalangeal joint on the affected side cannot be extended because of the paralysis of the thumb adductor and the unopposed action of the flexor longus pollicis.

In comparing lesions of the median and ulnar nerves it is interesting to note that in the former there is loss of gross movements of the hand such as are required to grasp a tumbler but in ulnar palsy the disability is due to loss of fine movements such as are required to play a piano.

Treatment Splintage may consist of a dorsal plaster shell holding the fingers in flexion at the metacarpophalangeal joints.



Fig. 271

Knuckle duster ' splint for ulnar paralysis (Naylor)

and extension at the interphalangeal joints. Splints of the "knuckle duster" or "mouse trap" type such as are shown in Figs. 271 and 272 are frequently ordered, to prevent contractures and clawing of the hand.

Physiotherapy is always ordered.

Operative treatment Nerve suture is followed by fixation in plaster with the wrist and elbow in the flexed position.

Delayed ulnar paralysis may follow a fracture of the external condyle of the humerus with subsequent cubitus valgus deformity (Fig. 235). The nerve becomes stretched in its lengthened course and ulnar palsy develops many years after the original injury.

Treatment is by transposition of the ulnar nerve from its normal bed behind the internal condyle of the humerus to a new position in the muscles in front of the elbow joint. This relieves tension and friction on the nerve by shortening its path.

Treatment *Splintage* is applied to hold the thumb in opposition to the fingers. This may take the form of a leather splint such as shown in Fig 269 or an interior plaster shell holding the fingers and thumb in the optimum position i.e. as in holding a glass.

Physiotherapy is always ordered.

Operative treatment Nerve suture is followed by fixation in a plaster cast holding the wrist and elbow in flexion.



Fig 269

Splint for median nerve paralysis. Note that the thumb is held in opposition to the little finger (Naylor).

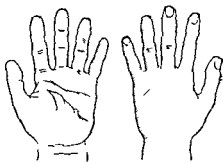

Fig 270

Area of anaesthesia in complete ulnar paralysis (Watson Jones)

The ulnar nerve may be injured in fractures around the elbow joint or in lacerations of the arm. In common with the median nerve it may be involved in Volkmann's ischaemic contracture. There is paralysis of the interossei, the inner two lumbricals, the muscles of the hypothenar eminence, part of the flexor brevis pollicis and the adductor of the thumb. Wasting of the interossei is shown by the characteristic hollows between the metacarpal bones. Paralysis of these muscles, which normally flex the metacarpophalangeal joints and extend the interphalangeal joints, causes a claw hand due to the action of the opposing muscles. The little finger is immobilised and cannot be opposed to the thumb so that fine movements of the hand are lost. Anaesthesia of the skin is confined to the ulnar side of the hand, the tip of the little finger and the ulnar half of the ring finger (Fig 270). When the patient grasps a piece

education of muscles is commenced. The mother is taught to encourage abduction and external rotation of the shoulder and supination of the forearm when playing with the child. Later, active use is encouraged by bandaging the sound arm to the side or by keeping it beneath the clothes. The prognosis is good.

Klumpke's palsy is a lesion of the eighth cervical and first dorsal nerve roots. There is paralysis of the intrinsic muscles of the hand, the flexors of the thumb and wrist and of the



Fig. 273
Cramer wire splint for
Erb's Palsy (Naylor)

muscles of the thenar and hypothenar eminences. The fingers cannot be spread out or approximated and become clawed.

Treatment. *Splintage* as for an ulnar palsy may be applied in an effort to prevent claw hand deformity. *Physiotherapy* is always ordered. Later active use of the hand is encouraged, but the prospect of recovery is not good.

LESIONS OF PERIPHERAL NERVES IN THE LOWER LIMB

The great sciatic nerve may be injured in deep lacerations such as gunshot wounds. It may be stretched by posterior dislocation of the hip joint, more rarely it is injured in fracture of the pelvis. In a complete lesion, there is paralysis of the hamstrings and of all the muscles below the knee. There is

Lesions of the brachial plexus are commonly caused by traction on the arm, or by injuries which force the arm or shoulder into abnormal positions. In lesions of the whole plexus,

Fig. 272

Hendry's "working" splint for ulnar paralysis

the arm is completely paralysed and anaesthetic and hangs uselessly by the side.

Treatment. Splintage may be ordered, holding all joints in the optimum position. *Physiotherapy* is always ordered. *Operative treatment* may consist of tendon transplants (in cases of partial recovery) or stabilisation of joints.

BIRTH PALSIES

Erb's palsy is due to a traction injury to the fifth and sixth cervical nerve roots during birth. There is paralysis of deltoid, biceps, supraspinatus, infraspinatus, and the supinators of the forearm. The arm hangs by the side in a position of internal rotation at the shoulder and extension and pronation of the forearm—the characteristic "porter's hand". If the condition is untreated, contractures occur and the deformity becomes fixed.

Treatment. In very young babies the arm may be tied to the top of the cot as a temporary measure. *Splintage* is applied to hold the limb in full external rotation and abduction at the shoulder, right angled flexion of the elbow and full supination of the forearm. A splint for this purpose is shown in Fig. 60. Alternatively a comfortable and convenient splint is easily made of padded Cramer wire (Fig. 273). *Physiotherapy* is commenced at once and is directed towards preventing contractures at the elbow and shoulder. As the child grows re

education of muscles is commenced. The mother is taught to encourage abduction and external rotation of the shoulder and supination of the forearm when playing with the child. Later, active use is encouraged by bandaging the sound arm to the side or by keeping it beneath the clothes. The prognosis is good.

Klumpke's palsy is a lesion of the eighth cervical and first dorsal nerve roots. There is paralysis of the intrinsic muscles of the hand, the flexors of the thumb and wrist and of the



Fig. 273

Cramer wire splint for
Erbs Palsy (Naylor)

muscles of the thenar and hypothenar eminences. The fingers cannot be spread out or approximated and become clawed.

Treatment *Splintage* as for an ulnar palsy may be applied in an effort to prevent claw hand deformity. *Physiotherapy* is always ordered. Later active use of the hand is encouraged, but the prospect of recovery is not good.

LESIONS OF PERIPHERAL NERVES IN THE LOWER LIMB

The great sciatic nerve may be injured in deep lacerations such as gunshot wounds. It may be stretched by posterior dislocation of the hip joint; more rarely it is injured in fracture of the pelvis. In a complete lesion, there is paralysis of the hamstrings and of all the muscles below the knee; there is

complete anaesthesia of the lower leg and foot, except for an area on the inner side of the leg. Anaesthesia of the sole of the foot is a very troublesome feature and trophic ulcers quickly occur.

Treatment *Nerve suture* is followed by fixation in a plaster spica holding the hip in extension, the knee in flexion,

FIG. 174

This shows a double iron with toe raising spring which might be ordered for permanent foot drop. Sometimes the iron is dispensed with and the spring is then fastened to a leather band encircling the leg below the knee.

and the foot in plantar flexion. Irrecoverable cases may require a caliper or double iron for weight bearing.

The external popliteal nerve is very liable to injury as it is superficial where it winds round the neck of the fibula so that it may be compressed by splints, plasters, or tight bandages. It may be damaged in dislocation of the knee or by strain or rupture of the external collateral ligament. There is paralysis of the anterior tibial group of muscles and of the peronei, so that the foot cannot be dorsiflexed or everted, and there is anaes-

thesia of the outer aspect of the leg and dorsum of the foot. If untreated, an equino varus deformity of the foot will develop.

Treatment *Splintage* consists of a plaster shell or club foot shoe holding the foot in right angled dorsiflexion and slight eversion.

Physiotherapy is commenced at once. Irrecoverable cases may require a toe raising spring (Fig. 274) or a double iron with posterior stops. An outside T strap may be necessary.

Operative treatment may be required to correct deformity and may take the form of a stabilisation of the foot, with or without tendon transplants, or, some other procedure such as Lambrinudi's drop foot operation.

complete anaesthesia of the lower leg and foot, except for an area on the inner side of the leg. Anaesthesia of the sole of the foot is a very troublesome feature and trophic ulcers quickly occur.

Treatment *Nerve suture* is followed by fixation in a plaster spica holding the hip in extension, the knee in flexion,

Fig. - 4

This shows a double iron with toe raising spring which might be ordered for permanent foot drop. Sometimes the iron is dispensed with and the spring is then fastened to a leather band encircling the leg below the knee.

and the foot in plantar flexion. Irrecoverable cases may require a caliper or double iron for weight bearing.

The external popliteal nerve is very liable to injury as it is superficial where it winds round the neck of the fibula, so that it may be compressed by splints, plasters or tight bandages. It may be damaged in dislocation of the knee or by strain or rupture of the external collateral ligament. There is paralysis of the anterior tibial group of muscles and of the peronei, so that the foot cannot be dorsiflexed or everted and there is anaes-

- 7 Some special equipment
- 8 Cleaning
- 9 Care of the patient in the theatre

The notes on each of these subjects are necessarily brief in a short chapter such as this. They are intended to give merely a broad outline of procedure which will of course be supplemented by detailed instructions on taking up theatre duty. Conditions will vary from hospital to hospital and whilst the general principles will remain the same, the detailed method adopted may be governed by circumstances and by the wishes of the individual surgeon.

Fig. 275

General view of an orthopaedic theatre

(1) The theatre team is led by the surgeon, and it goes without saying that deference to his wishes is the first essential for successful team work. When the operating list is prepared the theatre superintendent will discuss the cases with him and indicate with the anaesthetist too so that any special requirements may be anticipated.

Other members of the team include the surgeon's assist

CHAPTER XXX

ORTHOPAEDIC THEATRE TECHNIQUE

BY MARGARET MUNT, SRN *Orthopaedic Nursing Certificate*
Theatre Superintendent Nuffield Orthopaedic Centre Oxford

The theatre team Maintenance of the theatre Maintenance
and sterilisation of instruments Sterilisation of linen dressings,
etc Preparation for an operation Scrubbing up Some special
equipment Cleaning Care of the patient in the theatre

THE Oxford Dictionary defines "theatre" as a "field of operations". In whatever connotation the word is used, whether the 'field' be the scene of dramatic presentations, battles or surgical operations, it brings to mind a picture of people acting with a common purpose and as a team. In no activity is the need for team work greater than in the operating theatre, where the surgeon, often working under pressure to complete his task in the shortest possible time depends upon the maximum effort which the theatre staff can give.

When a student nurse is assigned to theatre for the first time she will become a member of the team. Of course it will take time to learn the various techniques employed, but the point is that from the first day there, she should clearly understand that the work assigned to her is of the utmost importance in relation to the whole no matter how menial and unimportant it may appear.

This chapter is devoted to a brief exposition of orthopaedic theatre technique which should enable the student nurse to understand her duties when she accompanies her patient to theatre and to acquire some knowledge of the nature of the work which the theatre staff perform. This will be discussed under the following headings —

- 1 The theatre team
- 2 Maintenance of the theatre
- 3 Maintenance and sterilisation of instruments
- 4 Sterilising of linen dressings etc
- 5 Preparation for an operation including 'living up'
- 6 Scrubbing up

them and rubbing between cases, also for laying up the trolleys.

The theatre technician is responsible for lifting patients, placing them in position on the operating table and for adjustment of lights etc. also for mopping the floor between cases.

All the members of the team, while carrying out their own duties to the letter must help to maintain a calm atmosphere, in which panic has no place.

Training of theatre nurses is the responsibility of the theatre Superintendent. If a nurse has acquired a good basic training in theatre technique knowledge of instruments, and a certain knowledge of ligatures and case taking, she will be able to make a valuable contribution to the theatre team in any hospital and as it has been said already, although conditions and methods may vary, the underlying principles remain the same.

(2) Maintenance of theatre

(a) *Daily cleaning* Cleanliness of the theatre is of the utmost importance and a certain amount of routine cleaning has to be carried out daily before commencement of the operating list and again at the end of it. Before the list commences all flat surfaces are damp dusted, including the lower parts of the walls radiators, shelves, lights, and all furniture. The floor is then mopped and the theatre is ready for 'laying up'.

(b) *Weekly cleaning* In most orthopaedic hospitals it is usually possible to set aside part of one day to actually 'spring clean' the theatres. The ceiling and walls are high dusted, the floor receives its only sweeping of the week, walls are washed from ceiling to floor and all furniture is cleaned thoroughly. Special attention is paid to the working order of all theatre equipment e.g. trolley wheels are removed (if possible) and oiled to ensure their smooth running.

(3) Maintenance and sterilisation of instruments

Instruments are usually kept in dust proof cupboards until required for use. When required for an operation list, they are assembled placed in steriliser baskets and put into sterilisers, care being taken to see that the handles of these baskets are completely immersed in water.

ants the anaesthetist, the theatre Superintendent, the "ligature nurse" and her "runner" the sterilising room nurse, and a theatre technician

The theatre Superintendent is responsible for the smooth running of the theatre, and will assign various duties to her nurses before the commencement of the list. She will issue any orders and ascertain that the premedications have been given, arrange for patients to be brought to the anaesthetic room, and taken back to the ward after operation. She will be at hand to help the ligature nurse or sterilising room nurse, and to supervise the laying up of trolleys.

The ligature nurse is the person who "takes the case", which means that she is scrubbed up, and hands the surgeon his instruments. She is usually a trained nurse, although towards the end of their theatre training student nurses are quite capable of taking cases. The ligature nurse should be familiar with all her instruments and mindful of the surgeon's particular requirements. She is responsible for her own swab counts and must state in a clear manner to the surgeon that the count is correct before he commences stitching up the wound. She is also responsible for seeing that dressings and bandages have been correctly applied and it is her duty to inform the ward nurse exactly what operation has been performed.

The "runner", usually a junior nurse, is responsible for tying the surgeons into their gowns, placing buckets for used swabs and for supplying stools if necessary, and above all, for attending to the needs of the ligature nurse, which entails keeping her supplied with swabs, dressings, etc., and for collecting swabs where a swab count is required and placing them carefully on the counting rack ready for checking by two persons.

It is important for the runner to realise that the ligature nurse can fetch nothing for herself and that she relies upon her for all her requirements. The runner should stand near the ligature nurse so that she does not have to raise her voice to attract attention. She is also responsible for tidying the theatre between cases, for putting up the appropriate X-rays on the viewing box and for labelling specimens.

The sterilising room nurse is usually a more senior nurse. She is responsible for sterilising all instruments for cleaning

Routine autoclave tests are carried out at monthly intervals to ensure that the autoclaves are working perfectly and that the method of sterilisation is efficient. These can be tested in two ways, either by spores or controller tubes. The jars containing spores are placed in the centre of a selected number of drums before they are autoclaved, and are then removed

Fig. 276

A typical trolley set with the business ends of instruments pointing inwards. *Front row left to right*—Large muscle retractors, small muscle retractors, large, medium and small blunt dissectors, Macdonald's blunt dissector, Watson Cheyne blunt dissector, blunt hooks inside toothed dissecting forceps, Bard Parker handle and blade, skin knife and forceps (laid on separate small towel to indicate that they have been used). *Back row left to right*—Artery forceps, Lane's tissue forceps, Kocher's clamps, needle holder, ligature carrying forceps, straight and curved scissors, dressing forceps and swabs in bowl.

under sterile conditions when autoclaving is completed. The spores are then sent to the Pathological Department for culture. This is a very reliable method. The controller tubes are handled in the same manner, except that the red fluid they contain turns green at a certain temperature to indicate that sterilisation is satisfactory. These tubes however cannot revert back to their original colour should the drums become contaminated, so that this is a less reliable method.

Initial boiling of instruments is for ten minutes, for subsequent boilings between cases, five minutes is sufficient

Sharp instruments, such as knife blades, scalpels, and chisels are wrapped either in old linen, or placed in specially made bags and boiled for three minutes only. After use, instruments are cleaned under running cold water with an instrument brush, and then replaced in steriliser baskets to be boiled again

At the end of the operating list, instruments are thoroughly dried following the final boiling and then wiped with a solution of 50 per cent instrument oil and 50 per cent spirit, this helps to preserve them and to prevent furring from hard water. They are then ready to be replaced in the cupboards. Once a week, these are given their "spring clean", a successful method is to use a mixture of "Vim" and Ether soap followed by rinsing in Cetavalon and polishing with a soft cloth

(4) *Sterilisation of linen and dressings, etc.* Drums of various shapes and sizes are the sterile containers for the many requirements of the operating theatre. Their contents range from linen, including gowns, towels of varying sizes, dressings, such as wool bandages, gauze swabs and packs to mackintoshes and rubber gloves, electric saws and syringes. At the end of each operating list, all drums which have been opened are collected and repacked ready for autoclaving

Autoclaving is a means of sterilising the drum contents by steam under pressure. The autoclaves are large hermetically-sealed cabinets through which jets of steam are sent at various pressures which are recorded on a graph attached to the autoclave. The time required for sterilisation varies with the individual machine

All linen and dressings are sterilised at high pressure (20 lbs per square inch)

Syringes, mackintoshes and electric saws are sterilised at low pressure (10 lbs per square inch)

Gloves are sterilised at 7 lbs per square inch

When the drums are placed in the autoclave they are open, and are closed before removal from the autoclave. They are then damp dusted and replaced in their stands ready for use

Routine autoclave tests are carried out at monthly intervals to ensure that the autoclaves are working perfectly and that the method of sterilisation is efficient. These can be tested in two ways, either by spores or controller tubes. The jars containing spores are placed in the centre of a selected number of drums before they are autoclaved, and are then removed

Fig. 276

A typical trolley set with the business ends of instruments pointing inwards. *Front row left to right*—Large muscle retractors, small muscle retractors, large, medium and small blunt dissectors, Macdonald's blunt dissector, Watson Cheyne blunt dissector, blunt hooks, inside toothed dissecting forceps, Bard Parker handle and blade skin knife and forceps (laid on separate small towel to indicate that they have been used). *Back row left to right*—Artery forceps, Lane's tissue forceps, Kocher's clamps, needle holder, ligature carrying forceps, straight and curved scissors, dressing forceps and swabs in bowl.

under sterile conditions when autoclaving is completed. The spores are then sent to the Pathological Department for culture. This is a very reliable method. The controller tubes are handled in the same manner, except that the red fluid they contain turns green at a certain temperature to indicate that sterilisation is satisfactory. These tubes however cannot revert back to their original colour should the drums become contaminated, so that this is a less reliable method.

Initial boiling of instruments is for ten minutes, for subsequent boilings between cases, five minutes is sufficient

Sharp instruments, such as knife blades, scalpels, and chisels are wrapped either in old linen, or placed in specially made bags and boiled for three minutes only. After use, instruments are cleaned under running cold water with an instrument brush, and then replaced in steriliser baskets to be boiled again

At the end of the operating list, instruments are thoroughly dried following the final boiling and then wiped with a solution of 50 per cent instrument oil and 50 per cent spirit. This helps to preserve them and to prevent furring from hard water. They are then ready to be replaced in the cup boards. Once a week these are given their "spring clean", a successful method is to use a mixture of "Vim" and Ether soap followed by rinsing in Cetavlon and polishing with a soft cloth

(4) **Sterilisation of linen and dressings, etc** Drums of various shapes and sizes are the sterile containers for the many requirements of the operating theatre. Their contents range from linen, including gowns, towels of varying sizes, dressings, such as wool bandages, gauze swabs and packs, to mackintoshes and rubber gloves, electric saws and syringes. At the end of each operating list, all drums which have been opened are collected and repacked ready for autoclaving

Autoclaving is a means of sterilising the drum contents by steam under pressure. The autoclaves are large hermetically-sealed cabinets through which jets of steam are sent at various pressures which are recorded on a graph attached to the autoclave. The time required for sterilisation varies with the individual machine

All linen and dressings are sterilised at high pressure (20 lbs per square inch)

Syringes mackintoshes and electric saws are sterilised at low pressure (10 lbs per square inch)

Gloves are sterilised at 7 lbs per square inch

When the drums are placed in the autoclave they are open and are closed before removal from the autoclave. They are then damp dusted and replaced in their stands ready for use

back as well as the front (see Fig 277). Needless to say scrupulous personal cleanliness of all members of the theatre staff is most essential.



A

B

Fig 277

A Special gown as worn at the Nuffield Orthopaedic Centre showing covering back panel B The gown front view

(7) Some special equipment

(a) Orthopaedic surgery requires special equipment, and among the most important is the operating table itself. The

Plustow combined table can be used equally well as a general and orthopaedic table as it is built in sections which can be removed when required. It is also provided with various additions to give the desired support in the different positions required in various operations (Fig 278).

(5) **Preparation and laying up for an operation** All trolleys are carbolicised and covered first with a sterile machin tosh and then with a sterile towel. Bowls for lotions and swabs are then placed on the trolley and finally the instruments, which are placed in a special way with all "business ends" pointing inwards, so that a kind of no man's land exists in the centre, to prevent the "business ends" from being touched (See Fig 276)

The order of cases for operation usually follows a definite pattern, hip and spinal operations are usually placed first, followed by operations on other joints, and on the hands and feet. Any suspect or definitely infected case (usually referred to as "dirty") is always operated on last, and if possible in a different theatre. This however is not always possible, and as certain routine cleaning procedures are always carried out, this is not an essential feature (see paragraph 8). Nurses must not assume that every surgeon will use the same instruments for a particular operation. Each has his own methods, and experience of these will enable his requirements to be met fully and speedily.

(6) **Scrubbing up** This is rather a misleading term. The actual process lasts for ten minutes at the beginning of a list, and consists of carefully washing the hands and arms to above the elbow and rinsing under a running tap. The only part which are actually scrubbed are the palms of the hands and in between each finger.

Provided that gloves are not punctured during an operation the hands may be soaked in spirit and a fresh gown and gloves put on. If it is necessary to rescrub, then five minutes only is sufficient.

Theatre clothing The theatre team all change their clothes before the commencement of each operating list. The surgeon wears white trousers and shirt, the nurses wear white frocks, every member of the team wears a sterilised cap and mask, great care being taken to cover all the hair, and rubber "anti static" boots or shoes.

As orthopaedic theatre work requires mobility special protection is necessary and attention should be paid to sterile gowns. At the Nuffield Orthopaedic Centre a particularly good pattern is in use which covers the individual completely at the

(c) Skin preparation of orthopaedic cases may vary from hospital to hospital. However, it is generally thought sufficient to give each patient a shave and bath the day before operation, followed by one skin preparation of cetavilon and spirit (or whatever antiseptic the particular surgeon prefers) the limb

Fig. 279

Some orthopaedic instruments. Front row left to right — Bone levers, chisel osteotome gouge, periosteal elevator hand drill screw driver, automatic screw holder and driver. Back row left to right — Bone cutting forceps, bone nibbling forceps, bone awl, burr, bone punche hand saw.

then being covered by sterile towels bandaged on firmly. Then a further skin preparation is performed the morning of operation.

Once in the theatre the sterile towels are removed and a third skin preparation is performed using the particular antiseptic which the surgeon prefers. A sterile mackintosh and towel are placed under the limb and the remainder of the patient's body covered with sterile towels before commencement of the operation.

Non touch technique In the last ten years orthopaedic theatre technique has undergone a major change. It was one time considered necessary to hand all instruments to the sur-

(b) Sandbags and small pillows are widely used in orthopaedics to give the desired position and to add to the patient's comfort. For example in the operation for a torn meniscus, the bottom section of the table is dropped, so that the knees are at a right angle, small sandbags are placed under the knees,

Fig 278

The orthopaedic table showing foot pieces and pelvic rest in position

and a small pillow in the lumbar region of the patient's spine to help take the strain and prevent backache.

(c) Some of the chief orthopaedic instruments are shown in Fig 279. These are a selection of those most widely used in this particular type of surgery.

(d) Electrical equipment such as bone saws are often used, these require special attention and should on no account be boiled but always autoclaved. As these saws have a magnetic effect great care must be taken to keep hands, instruments and swabs at a radius of nine inches away when in use. A nurse must stand by the plug and take her instructions direct from the surgeon as when to switch on and off.

(8) **Cleaning the theatre after operations** At the end of the operating list cleaning begins again. All linen covers are removed and sent to the laundry without delay. The walls are mopped down from ceiling to floor, all furniture is thoroughly cleaned and the floor is then mopped. Fresh linen covers are applied and theatre is ready for use once more. The ligature nurse deals with her own trolley, and with the infected linen, dressings and mackintoshes etc. Instruments are scrubbed and placed in pure Lysol for ten minutes then boiled for twenty minutes. Linen is sluiced and placed in a covered container in a solution of Carbolic 1-40 for two hours, it is then wrung out and sent to the laundry. Mackintoshes and gloves are washed and placed in a solution of Carbolic 1-40 for one hour and then hung up to dry. Dressings are placed in a covered container and taken to the incinerator to be burnt. The walls and floor are hosed down with a solution of 5 per cent Lysol and all furniture is disinfected in the same manner.

At the end of an infected case, the spectators, surgeons, and nurses are all asked to remove their gowns overboots cap and masks before leaving the theatre in order to prevent other parts of the theatre suite from becoming infected.

(9) **Care of the patient when in the theatre** When a patient is brought to the anaesthetic room accompanied by a ward nurse, it is important for everyone to remember that it is she whom the patient knows and trusts. She should bring with her the patient's notes, drug sheet, temperature chart and X Rays and any special equipment required e.g. a Thomas splint. She should be familiar with the patient's case history and have certain facts clear in her mind. These include the patient's morning temperature, the result of that morning's urine test, the time that the premedication drug was given and be able to pass on messages from the ward Sister to the theatre staff, for example the patient may have an allergy to iodine or to strapping or have had a special skin preparation.

On arrival the ward nurse will remove her apron and cap, cover her hair completely with a theatre cap, put on a spectator's gown and mask and cover her own shoes with canvas boots. She will then remain in the anaesthetic room with the patient until the anaesthetic has been given. It is essential that the atmosphere be quiet and peaceful so that the patient

surgeon with Cheatle forceps but to what purpose since he always held the handles of these instruments in his hands? This was a clumsy practice since instruments could be easily dropped and valuable minutes wasted as a result. A modified non touch technique has since been evolved, which is used widely in orthopaedic centres, and in orthopaedic operating theatres in general hospitals throughout the country. Using this method, it is a firm rule to thread all "inside" needles with forceps whereas the skin needles may be threaded with the fingers since skin can never be sterile. All swabs are also always handled with forceps and the "business" or working ends of instruments are not handled at all but held by the handles and passed in this manner to the surgeon. Skin knife and forceps are used for skin only and are then placed on a small red towel to indicate that they are dirty. The surgeon is then handed a second knife and forceps.

Swab counts are carried out after all hip, spine and shoulder operations in case one should be left in the wound.

The bone bank is an important feature of the orthopaedic theatre. It consists of a low temperature refrigerator in which portions of healthy human bone may be stored in an inert condition ready for bone grafting operations. A steady low temperature of -20°C is maintained to secure very quick freezing so that the bone is preserved (without cellular disintegration) in a suitable condition for rapid inclusion into the tissues of the recipient. The bone bank is fitted with glass doors through which a thermometer is inspected at intervals in order to keep a careful check on the temperature to ensure sterility of the contents these doors are kept locked at all times. Bone which is to be banked is swabbed and placed in a sterile airtight container which is carefully labelled with the donor's name, age, condition and a description of the particular portion of bone. It is banded without further delay. The swab is then sent to the Bacteriological Laboratory where it is examined for culture, blood picture and Wassermann's Reaction.

When the bone is required for use as a graft it is taken from the bank thirty minutes beforehand so as to allow time for thawing. The runner unscrews the cap of the jar and the ligature nurse removes the bone with forceps and hands it to the surgeon.

remove a tourniquet may result in ischaemia or gangrene or even in loss of a limb

Specimens All specimens obtained during operations must be carefully labelled with the patient's name, age, the name of his ward and of the surgeon in charge, the date it was collected, and the exact nature of the specimen. The house surgeon is responsible for filling in a request form for examination and the specimens are then sent to the Pathology Department. It is a good idea to keep a record of all specimens sent, and to obtain a signature for receiving them, in case there should be any query at a later date.

X Ray and Photography is often required in the theatre. Personnel wear the same clothing as the spectators and members of the theatre staff must be prepared to give them assistance if necessary.

The health of theatre staff Theatre work can be a strain and nurses must be particularly careful of their health. Colds or other indispositions should be reported immediately. It is necessary when working in a close atmosphere to make the most of off duty, and to take some form of out door exercise every day.

Special attention should be paid to theatre nurses' hands, and regular application of hand cream is encouraged to counteract the effects of constant use of disinfectants and spirituous preparations.

is not frightened, sounds are very much magnified when pre medication has been given

The anaesthetist usually prepares his own anaesthetic, but this task may be delegated to an anaesthetic Staff nurse (if the theatre team includes one) but in any case, a nurse should be hard by the anaesthetist in case he requires any assistance while administering the anaesthetic or during the operation. One simple form of anaesthetic is the administration of half to one gramme Sodium Pentothal intravenously, followed by a mixture of Oxygen, Cyclopropane and Nitrous Oxide. Once the patient has been induced, the tourniquet, if required, is applied (usually by the theatre technician under the supervision of the House Surgeon), and the patient is wheeled into the theatre.

During operations, it is very important to see that no part of the patient touches the bare metal of the table, failure in this respect may result in diathermy burns, and no limb should be allowed to drop over the side of the table or a palsy may result. Arms should be placed at the patient's side, and when ever possible, hands tucked under the buttocks.

Application of plaster of paris is often required after orthopaedic operations, care must be taken to keep the cast free of dents which are likely to cause plaster sores and the limb should be placed on a mackintosh covered pillow. The care of plasters is described in detail in another chapter of this book.

When the operation is completed the patient returns to his ward escorted by his nurse who will be told exactly what operation has been performed. She should pay special attention to the patient's colour and respirations and maintain a good airway by holding up the patient's chin at the angle of the jaw. She should also watch carefully the circulation of the limb which has been operated upon.

Tourniquets are widely used in orthopaedic theatre work, and are used for almost all operations on the limbs. The anaesthetist notes down the time the tourniquet was applied on each patient's chart and also when it was removed. The tourniquet must be removed before the patient leaves the theatre, and the extremities should be carefully watched for the return of blood and restoration of normal circulation. **Failure to**

remove a tourniquet may result in ischaemia or gangrene or even in loss of a limb

Specimens All specimens obtained during operations must be carefully labelled with the patient's name, age, the name of his ward and of the surgeon in charge, the date it was collected, and the exact nature of the specimen. The house surgeon is responsible for filling in a request form for examination and the specimens are then sent to the Pathology Department. It is a good idea to keep a record of all specimens sent, and to obtain a signature for receiving them, in case there should be any query at a later date.

A Ray and Photography is often required in the theatre. Personnel wear the same clothing as the spectators and members of the theatre staff must be prepared to give them assistance if necessary.

The health of theatre staff Theatre work can be a strain and nurses must be particularly careful of their health. Colds or other indispositions should be reported immediately. It is necessary when working in a close atmosphere to make the most of off duty, and to take some form of out door exercise every day.

Special attention should be paid to theatre nurses' hands, and regular application of hand cream is encouraged to counteract the effects of constant use of disinfectants and spirituous preparations.

CHAPTER XXVI

AFTER CARE

By Mona Williams, After-care Superintendent, Robert Jones
and Agnes Hunt Orthopaedic Hospital, Oswestry

Object of After care clinics Clinic premises Clinic staff Type of work done at the clinic New patients Preventive treatment Patients discharged from hospital Advantages of early discharge from hospital Procedure on discharge Maintenance of plaster fixation Gradual correction of deformity by repeated plasters Treatment of congenital deformities Other cases treated at a clinic Splints Boots Appliance supervision Home visiting Visits to other hospitals Social aspect of after care work

IT is unnecessary to stress the paramount importance of an efficient system of After care clinics in orthopaedic work nor should it be necessary to point out that with such an After care service patients can be discharged from the hospital at a very much earlier stage of their treatment.

According to their size depends the frequency of the visits of the orthopaedic surgeons and the After care sisters. Their duties at the clinics include the further supervision of the After care treatment of cases that have been recently discharged from hospital the adjustment of splints and appliances, the supervision and re application if necessary of plasters the supervision of rehabilitating exercises—in fact the continuity of treatment practically on the patient's doorstep.

The After care area is divided amongst the surgical staff and patients admitted to the hospital either as in patients or out patients are placed under the care of the surgeon in charge of the district in which the patient lives. In this way, uniformity of treatment is obtained from beginning to end in each case.

Premises The buildings should be easily accessible orthopaedic patients find it difficult if premises are situated on steep hills. The premises themselves should be on the ground floor and certainly without steps. The chief essentials are—a large waiting room with lavatory accommodation cubicles in which

the patients can be undressed and examined facilities for walking diagnostic X ray equipment together with viewing boxes and a plaster room with an impervious floor in which there should be a long wooden table with a deep ledge to take a hip prop There should be an ample supply of hot and cold water storage accommodation for surplus splints and appliances, and a shelter capable of taking prams, invalid chairs etc Speaking generally, the lay out of these orthopaedic clinic premises approximate to a modified out patients' department in an orthopaedic unit

Staff The team consists of an orthopaedic surgeon, an After care sister qualified in Orthopaedic Nursing and possessing the certificate of the Chartered Society of Physiotherapy, and a clinical stenographer when the surgeon is in attendance The latter takes clinical notes to keep the case histories up to date

Voluntary helpers consist of members of the British Red Cross Society and the Order of St John of Jerusalem, the Women's Voluntary Service, and members of the local Voluntary Orthopaedic Association They undress and dress patients and in time are trained to remove and re apply splints, bi valve and repair plasters, lengthen or shorten calipers serve light refreshments and generally carry out many duties of which they are quite capable and so represent a fairly large potential nursing staff

Transport for patients In cases where patients are not able to travel to the clinics by public transport, the sister gives details of the case and the type of conveyance required to the transport clerk at the hospital, who makes the necessary arrangements

Type of work done at the clinics

New patients No new patient is admitted to a clinic unless referred either by a local doctor or by the County Health Authorities New cases attending on Sister's day are all examined by her She obtains a history of the case and records her observations on a 'New Patient' sheet in readiness for the surgeon's next visit to the clinic If, however, she considers that the patient should not be kept waiting for treatment until

CHAPTER XXXI

AFTER CARE

By Mona Williams, After-care Superintendent, Robert Jones
and Agnes Hunt Orthopaedic Hospital, Oswestry

Object of After care clinic Clinic premises Clinic staff Type of work done at the clinic New patients Preventive treatment. Patients discharged from hospital Advantages of early discharge from hospital Procedure on discharge Maintenance of plaster fixation Gradual correction of deformity by repeated plaster Treatment of congenita deformities Other cases treated at a clinic Splints Boot Appliance supervision Home visiting Visits to other hospital Social aspect of after-care work.

IT is unnecessary to stress the paramount importance of an efficient system of After care clinics in orthopaedic work nor should it be necessary to point out that with such an After care service, patients can be discharged from the hospital at a very much earlier stage of their treatment.

According to their size depends the frequency of the visits of the orthopaedic surgeons and the After care sisters. Their duties at the clinics include the further supervision of the After care treatment of cases that have been recently discharged from hospital the adjustment of splints and appliances the supervision and re application if necessary of plasters the supervision of rehabilitating exercises—in fact the continuity of treatment practically on the patient's doorstep.

The After-care area is divided amongst the surgical staff, and patients admitted to the hospital either as in patients or out patients are placed under the care of the surgeon in charge of the district in which the patient lives. In this way uniformity of treatment is obtained from beginning to end in each case.

Premises The buildings should be easily accessible orthopaedic patients find it difficult if premises are situated on steep hills. The premises themselves should be on the ground floor and certainly without steps. The chief essentials are—a large waiting room with lavatory accommodation cubicles in which

thoroughly. Usually the necessary shoe alterations and special exercises are sufficient if carried out properly in the home.

Large numbers of infants are referred to us from the Child Welfare Clinics. Many of these children are at the toddling stage and the complaint often is that 'baby turns her feet in when walking'. This of course might mean anything so that the child must be completely undressed and examined thoroughly. As often is not, the defect may be negligible, on the other hand a dislocated hip might be discovered so that it does not do to disregard these complaints.

Patients discharged from hospital. All patients living within the area served by the hospital attend their local orthopaedic clinic and are the responsibility of the After-care sister. This means that she is responsible for the continuation of the patient's treatment, which might be maintenance of plaster fixation, splintage, re-education of weak muscles, mobilisation of stiff joints, strengthening and corrective exercises, re-education in walking, etc.

Advantages of early discharge from hospital

Children. Parents should not be deprived of their children longer than is necessary. Furthermore, the parents should be made to take responsibility for the child and to take an active interest in the treatment. All stages of treatment should be explained to them. Children should mix with other children at school who are physically normal, as far as possible. It has occasionally been noted that if a child has been in hospital for a long period, he has lost his place at home with the rest of the family, and is sometimes unwanted and even treated as an intruder. On the other hand there is the type of child who if too long in hospital, receives too much attention on returning home and demands constant service, almost to the point of ruling other members of the family. This should be discouraged.

Adults. They, too, can become too hospitalised. Some are quite content to lie in bed and be waited upon. When it is time for their discharge, they just do not want to go. This type of patient is particularly difficult to deal with at a clinic. They will not make the necessary effort to rehabilitate themselves and are horrified when "returning to work" is mentioned.

the surgeon's visit she refers him to the Out Patient Department at the hospital at an earlier date. If, on the other hand she has school children with minor defects she makes her own notes and has a case sheet made out marked "Preventive". These cases she is allowed to treat herself without referring them to the surgeon. They are —mild flat feet, mild knock knees, postural round shoulders, etc. If, however during the course of treatment any of these conditions do not improve or become more marked, she then shows them to the surgeon for further advice. All new cases under the age of five years are completely undressed for examination. This is very important, as any asymmetry in the lower limbs might be overlooked.

Preventive treatment Large numbers of school children are referred to our clinics suffering from postural defects of the spine feet and knees. In some cases the parents say that they themselves have not noticed anything wrong with the child others state that they have noticed that the child is round shouldered, or that he 'walks over' on his shoes. Although many of these defects are minor it is important not to ignore them for they may be the beginning of some more serious trouble.

Postural defects of the spine These patients must be completely undressed for examination. The most common are the dorsal round back sway back and kypho lordosis. Corrective exercises are taught and where room permits the children are treated in classes. They are much keener and more interested than when treated individually. An attempt should be made to find out the cause of these defects for example eyesight might require attention. There may be a history of a chest complaint. The nervous timid child tends to stand badly or he may be a mouth breather. There may be some psychological reason due to bad home conditions. In addition to the corrective exercises which must be carried out daily at home, it must be emphasised that the child should sleep on a firm mattress.

Postural defects of feet and knees When children are referred with these deformities it is most important to examine the footwear as well as the feet and knees. In many cases the defect is minimal but sometimes the beginning of a more serious deformity is discovered so that every patient must be examined.

course, softens the plaster which then becomes quite useless. These plasters therefore have to be renewed quite often. The next problem is the drying. Often parents find it most difficult to keep the child off his feet for the necessary drying period so that the plaster crumbles and cracks and has to be renewed once again.

Hip spicas have to be renewed occasionally but with reasonable care last some months.

Babies in frog plasters need careful nursing and attention. When these plasters do require renewal the child is admitted to hospital so that a cheek X ray can be taken after the new plaster is applied. They are, however, discharged as soon as the plaster is thoroughly dry.

Gradual correction of deformities by repeated plasters is done by the sister at the clinics, for example, deformities of the feet resulting from poliomyelitis, spastic paralysis, or relapsing club feet. The plasters are changed at fortnightly intervals and increased correction is obtained at each change. This procedure sometimes has to be repeated at intervals during the course of treatment because in spite of good correction being obtained and the necessary shoe alterations and splintage worn afterwards, these deformities often recur. It is important, however, to keep the feet in as good shape as possible until the child is old enough for operative correction such as stabilisation.

Treatment of congenital deformities such as talipes equinovarus and calcaneo valgus. Erb's palsy and congenital torticollis is carried out by the sister at the clinics as soon as possible after the birth of the baby. These babies attend the clinics weekly for manipulations, stretchings, splintage, etc. The mothers are instructed how to look after splints and plasters and to report any complication such as swelling or discoloration of toes.

Other cases treated at a clinic. Apart from continuation of treatment of patients discharged from hospital very many patients are treated in plaster wholly at the clinics. These include stretching of tight tendo Achilles in cases of spastic paralysis, spasmodic valgus, plaster cylinders for Osgood Schlatter's disease, immobilisation of painful joints due to osteoarthritis, rheumatoid arthritis, injuries, sprains, plaster spicas for prolapsed intervertebral disc lesions, plaster corsets for low back

This type of case requires tactful handling. With the type who is over anxious about his condition, much persuasion and patience is required. Another type is the one who will not carry out instructions. The surgeon's advice is ignored and then the patient complains that he is not improving.

Procedure on discharge Cases ready for discharge from hospital are seen by the After care sister before they leave, because she then knows what stage of treatment has been reached, and what splints or plasters are being worn. She finds out from the ward sister whether there are any special difficulties in the nursing of the patient. She explains to the patient that treatment will be continued at his local clinic and that he will still be kept in close touch with the hospital.

In the case of children parents are told to take the child to the local clinic on the first possible occasion after discharge. This is very important because they have to be taught to look after splints and plasters, e.g. children sent home in spica plasters need careful nursing to ensure that the plaster does not become wet and sodden.

All patients are encouraged to be as active as possible within reason and without doing anything detrimental to treatment. For example children in frog plasters are allowed to be placed on the floor where they move about, in a room or on a lawn with amazing rapidity. Many find their feet and walk in a fashion. These activities keep the muscles and joints which are free of plaster in good form.

Maintenance of plaster fixation Patients discharged in plasters particularly walking plasters need constant supervision. For example a child suffering from pes cavus is admitted to hospital for tenotomy of plantar fascia and wrench. He is discharged home as soon as the plaster is hard. This means that the plaster must be kept in good condition for four months. Boots are worn but as may be imagined these plasters have to stand a lot of wear and tear. The child goes to school plays games and in fact leads a practically normal life. If care is not taken grit coins beads and other miscellaneous articles find their way inside the plasters. These articles invariably cause skin irritation and if this is not investigated at an early date produce a sore. These children too seem to have a passion for paddling through every puddle they come across. This of

Visits to other hospitals During the course of her work the sister often has to visit other hospitals situated within the area served by the hospital, because occasionally patients receiving treatment at our hospital develop some complaint which necessitates treatment in a General, Ear, Nose and Throat, or Isolation hospital. They are therefore transferred to the necessary institution and the After care sister is responsible for the supervision of their splints or plasters until their return.

It is not permissible for patients suffering from pulmonary tuberculosis to be treated in our hospital, therefore any patient with joint tuberculosis and active pulmonary tuberculosis is nursed in a Sanatorium. The After care sister visits the patient and is responsible for his orthopaedic treatment. Looking after these patients is no easy matter. Although they are nursed on beds similar to those used in our hospital so that nursing problems are minimised it is difficult to prevent sore groins, slackened extensions etc. We do, however, find that the nursing staff at these hospitals are most co-operative and helpful and we have to remember that they are not familiar with this special branch of nursing.

In some areas when a new case of infantile paralysis is diagnosed and admitted to an Isolation hospital, we are asked by the Medical Officer to visit the patient and fix him up with the necessary splintage (usually plaster shells) until the quarantine period is over and the patient is admitted to our hospital.

Social aspects of After-Care work

Crippled children are always encouraged to lead as normal a life as possible, so that when they are discharged from hospital every effort is made for them to attend the local school (unless of course they are too severely handicapped to get about on their own). There are however, many difficulties to overcome (1) Transport to and from school (2) If the patient is wearing a hip spica or calipers he is unable to sit in the ordinary school desk (3) The school teachers are sometimes reluctant to take the responsibility of a crippled child. The After care sister notifies the County Medical Officer of Health of these problems and in most cases he is able to make the necessary arrangements for the child to be educated. If possible, the severely crippled

ache etc etc A large number of our patients are adults Besides those who have received treatment in hospital there are those who are referred by local doctors and can be treated by conservative methods at the clinics A high percentage of these suffer from metatarsalgia and numerous other foot defects These are usually treated by exercises and special insoles

Splints The sister is responsible for measuring, ordering and fitting all splints at the clinics Measuring a normally shaped limb is a simple matter, but when a limb is deformed much thought and patience is required to ensure that the splint supports the limb in the correct position, that it fits well without causing undue pressure and that it is comfortable If possible each patient (especially in the case of a child) should have a second splint in case of emergency If a splint breaks and another is not available the sister has to use her ingenuity to hold the correct position by some other means Usually, she makes a temporary plaster splint Block leather splints are always made to a plaster cast which is taken at the clinic

Boots belonging to patients are brought back to the hospital by the sister She writes the necessary instructions for surgical alterations on a label, and attaches it to each individual pair These are sent to the workshop, and when the work is completed the boots are taken back to the clinic It should be pointed out here that each patient should have at least two pairs of boots or shoes

Appliance supervision Many of our patients particularly those suffering from poliomyelitis are left with some permanent disability which necessitates some form of splintage to be worn, so that when active treatment has nothing else to offer these patients are put on 'Appliance supervision' This means that they only attend the clinic when they need a new appliance or an old one requires repair If however the patient's condition deteriorates in any way he is seen by the surgeon at once

Home visiting In cases in which a patient is unable to attend the clinic the After care sister is expected to visit him in his home For instance where domestic conditions are good a patient suffering from a tuberculous spine or hip is sometimes nursed entirely at home although this means regular domiciliary visits by the sister to ensure that immobilisation is satisfactory

work. She must have tact, sympathy and considerable social initiative. She has to enter a wide variety of homes, and deal with patients from every walk of life. The variety of work in After care clinics makes it most interesting and there are other satisfactions. It is fascinating for an After care sister to follow the course of a case right through from the time the patient comes first to the clinic, is sent to hospital, and is again dealt with at the clinic until the final result is seen. There can be few more satisfying experiences in the nursing profession. Moreover, the ultimate result of After care is that there is more room at the crowded hospitals for those who cannot possibly be treated elsewhere, and this makes it such a vitally important service that its extension would solve many problems that now appear insoluble for a long time to come.

child is admitted to a residential school for the physically defective

When the surgeon considers a patient physically fit to start work and he has no job to go to, the After care sister refers the case to the hospital almoner who tries to find suitable employment

There is also the problem of a patient suffering from a tuberculous lesion being discharged to an overcrowded home where sanitary arrangements are bad and where very little fresh air is allowed. Often there is no through ventilation and in some of the houses we visit the windows are not made to open. Invariably a child has to share a bed with another member of the family, sometimes two. When we are faced with the latter problem, we refer it to the hospital almoner who takes the necessary steps to provide better accommodation.

Diversional therapy On discharge from hospital, patients who are severely crippled or who are not likely to be fit for work for some time miss the companionship of their fellow patients and find life pretty dull unless they are given something to do. Fortunately, while in hospital these patients are taught leather work, basket making, rug making, weaving and various other crafts and if they wish they can be supplied with the necessary materials to continue this occupation at home. The After care sister finds out what they are best able to do and the materials are supplied from the hospital at a reduced cost. In cases where the standard of work is good a market for these goods is found by the hospital almoner. This is very encouraging to the cripple who is confined to the house or who is perhaps bedridden. In this way, they are able to earn a little money and feel more independent.

Children are often brought to clinics by mothers who make things difficult for the patient and sister alike, so that firmness combined with understanding is needed to smooth over emotional crises. Sometimes difficulties arise with regard to parents refusing to allow their child to come into hospital, or they may refuse to allow the child to wear a splint. Fortunately these particular problems do not arise as often now as they did some years ago and are usually overcome.

All this means that the After care sister must have qualities which at first glance have no direct bearing on her

work. She must have tact, sympathy and considerable social initiative. She has to enter a wide variety of homes, and deal with patients from every walk of life. The variety of work in After care clinics makes it most interesting and there are other satisfactions. It is fascinating for an After care sister to follow the course of a case right through from the time the patient comes first to the clinic, is sent to hospital, and is again dealt with at the clinic until the final result is seen. There can be few more satisfying experiences in the nursing profession. Moreover, the ultimate result of After care is that there is more room at the crowded hospitals for those who cannot possibly be treated elsewhere, and this makes it such a vitally important service that its extension would solve many problems that now appear insoluble for a long time to come.

APPENDIX

THROUGHOUT this book frequent mention has been made of the fact that treatment of a patient is incomplete unless it includes consideration of him as a whole person and as a member of society. Since the whole aim of treatment is to enable him to take his place as far as possible in normal life, the student nurse must strive from the first to see her patient against his normal background. One student nurse, on learning the procedure for discharge home of a child after treatment for congenital dislocation of the hip, remarked "so there's more to it than just her treatment here", and this is true of every patient. The student will learn the channels through which patients are admitted to hospital and the facilities available for their care when they are discharged. Most important of all, she will bear in mind that to most people life in a hospital ward is far from normal. Some patients find simply *being* in hospital a frustrating, bewildering and painful experience — and much more so if as so often happens, they are literally "tied down" by some form of splintage. This is particularly true of children (whom in any case require special consideration) and in energetic vigorous people who resent the subjugation of their personal life to the inexorable routine of a hospital ward. It is important that the patient in hospital feels that he is accepted as he is but he in turn must accept his situation. We have all met the patient who "kicks against the pricks" and rails against Fate whilst at the same time making no effort to rehabilitate himself. It is he who fails to make a good recovery or to adjust himself to a disability. On the other hand, most patients show common sense, cheerfulness, fortitude and perseverance, and co-operate fully to a successful end result of their treatment. Many patients actually enjoy their stay in hospital and make hosts of friends. For some, for example, the harassed middle-aged housewife who may not have had a proper holiday for years, it is a heaven sent rest.

The manner in which *new patients* are received is most important. Often they are filled with fears of the unknown,

and a smile, a warm welcome and sympathetic attitude will do much to reassure them. Patients must receive adequate information before admission regarding travelling directions, articles to be brought with them, visiting hours, etc.

Although orthopaedic hospitals are no longer filled with patients suffering from skeletal tuberculosis requiring months, or even years of treatment, they are still essentially "long stay", particularly when compared with the average length of stay of patients in a general hospital, where even those who have undergone major surgical procedures are allowed to get up and go home within a few days. Patients who have undergone orthopaedic surgery are still kept in bed for three, four or more months, often in splintage which immobilises them in positions which appear awkward to the beholder and to which the patient must become accustomed. This can give rise to much suffering and frustration and the patient is peculiarly dependent on his nurse.

Elderly patients present special problems. They may have no friends or relatives to care for them, and if unfit to live alone on discharge, special arrangements must be made by the Lady Almoner. When attending these patients the student nurse should remember the deference due to the aged, and be prepared to pander to old folks' fads and fancies. Small comforts mean a great deal and in caring for the aged, as in caring for children, one's watch word should be to "treat them as one's own".

Mature people in middle life usually fit in well in a hospital ward except where there are problems such as the man who is worried about business matters, or where there are domestic problems for example children who must be left in the care of a friend or relative. Physical amenities are important to these patients, such as flexible visiting hours, reasonable privacy, the provision of facilities such as radio and television, newspaper deliveries, a library service, adequate storage space for personal belongings, a trolley shop, and a visiting huddresser. A trolley telephone, if available, is much appreciated and lessens the frustration of being "cut off" from the outside world.

Children are our greatest responsibility, because they are

dependent on us not only for physical care, but for that love and sense of security which is the essential soil for the healthy growth of the personality. This is particularly important because orthopaedic treatment often requires either a prolonged stay in hospital or oft repeated visits.

Each age group presents its own problems, very young children should not be separated from their mothers, whenever possible the mother is admitted with the child. In any event, visiting in a children's ward should be "free"—the parents are encouraged to visit daily by arrangement with the ward Sister and may even participate in the care of the child. Toddlers are no longer deprived of their beloved old "teddy" or doll or whatever object they always take to bed with them but are asked to bring it with them. The mode of reception of child and parents is important both may be bewildered and frightened at the unknown. Parents are asked to co-operate by visiting *at the time promised* and to be truthful in their dealings with the child. If they cannot visit daily they should keep in close touch with the hospital and with the child if only by telephone and by letter. The arrival of a picture post card for the child who cannot be visited will make his day.

During a child's stay in hospital the most important things are undoubtedly (apart from his treatment) attention and activity in an atmosphere of what can only be described as loving kindness. The student nurse in a children's ward must be sure at all times that no child is left sitting in his cot without toys with nobody to play with or without occupation of any kind such inactivity and boredom will inevitably result in temper tantrums and naughtiness. Children from unsatisfactory homes or who for some reason have been deprived of love may need special consideration and may present behaviour problems though these often disappear in a warm friendly cheerful atmosphere. Though iron discipline has no place where children are it must be remembered that proper "bringing up" is essential and training in good behaviour and good manners is as important in the hospital ward as in the home.

The student nurse will be prepared to give her patient and his relatives special support at times when this is needed—for example when an operation is to be performed. Very young children to whom procedures cannot be explained need

careful handling and adequate sedation. Older children are usually very courageous provided they are never told untruths, and learning to face orders can be a valuable experience provided proper support is given.

In the case of older children (and even very young children can join in singing games and other suitable pastimes) education is of primary importance, not only from the point of view of formal schooling but as a means of providing interesting occupation. Most teachers in hospital schools are intensely sympathetic towards their pupils, and nursing staff should give them their full co-operation.

Older children often present problems out of school hours, particularly boys in the 5-15 years age group. Normally this is a period of intense activity when the boy is discovering the world around him. Again *plenty to do* is the answer, and the aid of parents, friends, Boy Scouts, etc. should be enlisted to help the time to pass quickly, and amenities such as radio, television and other entertainments are desirable. Reading interesting crafts and hobbies such as stamp collecting should be encouraged.

Adolescents These boys and girls are often the most difficult patients for the student nurse to handle wisely. She must remember that they are passing through a difficult stage in their development while they are struggling to assert themselves and to "find their feet". Much can be done by example, these patients are quick to take their cue from others and soon learn with whom they may take liberties. Military discipline is useless but a lax attitude is equally fatal. A firm yet kindly approach combined with suitable occupation and amenities such as those mentioned in previous paragraphs, will usually establish good relations. Companionship is particularly important to these patients ideally they should be nursed neither with adults nor with younger children, but should be segregated in groups appropriate not only to their physical age but to their stage of development. If their formal education is at an end every effort should be made to find them interesting occupation and if their stay in hospital is likely to be prolonged, a useful craft should be taught. Some may even further their education through correspondence courses or by private tuition.

INDEX

- Abduction arm splint (*see* Thomas platform) (*see also* Littler Jones)
- frame (*see* Frame)
- Amputations 415
- Amyloid disease 138
- Antero-lateral decompression 178
- Anti gravity muscles 5
- Arches of the foot 119
- Arm splint (*see* Thomas arm splint)
- Avascular necrosis definition of, 275
- Axillary wedge description and uses of, 81
- use in injuries of the shoulder, 349
- tuberculosis of the shoulder 236
- Bandage plaster (*see* Plaster bandages)
- supporting application on removal of plaster 338
- wool roll 26
- Bankart's operation 351
- Batchelor plaster 94 95
- Baths in poliomyelitis 297, 309 310
- spastic paralysis 325
- Beds orthopaedic 13
- plaster (*see* Plaster bed)
- Bed splint (*see* Thomas bed splint)
- Bennett's fracture, 364
- Biceps tendon rupture of 345
- Block leather casting for 45
- hip spica 217
- jacket 82 180
- wrist splint 83
- Bone bank 440
- Bow leg (*see* Genu varum)
- Brachial plexus lesions of 421
- Braun's splint 70 384
- Brodie's abscess 245
- Broomstick plaster 213, 258 276 277
- Bulbar paralysis in poliomyelitis 305
- Cage elbow (*see* Elbow cage)
- knee (*see* Knee cage)
- Calipers (*see* Thomas walking caliper)
- ice tong 11
- skull 403, 404
- Callus definition of 332
- Calve's disease, 107
- Calve shell making of, 163
- Cartilage cyst of external 389
- tear of internal semi lunar, 388
- Cast, plaster (*see* Plaster cast)
- Causalgia, in median paralysis, 423
- Charcot's joint 247
- Chemotherapy in compound fracture 414
- fracture of spine with paraplegia 408
- osteomyelitis 243
- pyogenic arthritis 246
- tuberculosis, 135 138
- Circumflex nerve paralysis, 350, 420
- Claw foot (*see* Pes cavus)
- Club foot (*see* Talipes equino varus)
- Club foot shoe application in Pott's paraplegia 175
- description measurements and uses of 75
- Clutton's joint 247
- Cock up splint description measurements and uses of 82
- use in musculo spiral paralysis 421
- Cold abscess 137
- Collar (*see* Thomas collar)
- torticollis 64, 89
- Collar and cuff application in injuries to the elbow 352
- tuberculosis of the elbow 237
- Colles fracture 359
- Congenital calcaneo valgus 105
- dislocation of the hip 91
- pseudo-arthritis of the tibia 413
- scoliosis 108
- talipes equino varus 99
- torticollis 86
- Cortisone 250 260
- Coxa valga 115
- Coxa vara causes of 114
- epiphyseal 217
- Crab wire description measurements and uses of 76
- use in tuberculosis of the ankle 239
- Cramer wire abduction splint 82, 427
- Crutches measurements for 214
- walking on 21
- Cubitus valgus 354 355
- Cup arthroplasty 252

- Dactylitis 241
- Dame Agnes Hunt plaster, 261
- Deformity definition of 7
- Denis Brown's club foot splint
application of 102
description and measurements of 78
- Disc rupture of intervertebral 268
- Dislocation of acromio clavicular joint 347
ankle 394
elbow 354
cervical spine 402
hip congenital (*see* Congenital dislocation of hip) 91
traumatic 370
knee 387
lunate 364
metacarpophalangeal joints of the finger and thumb 364
patella 391
shoulder 349
recurrent 351
- Doll's collar 180
- Double iron (*see* Iron)
- Drop foot deformity (*see* Talipes equinus)
- Dupuytren's contracture 368
- Eburnation 249
- Elbow cage description measure-
ment and uses of 82
us in tuberculosis of the elbow 237
- Epiphysis displacement of exter-
nal condyle of the humerus 354
lower radial 362
upper femoral 271
- Erb's palsy 426
- Exercises description of 17 19
finger 360
flat foot 121
importance during bed rest 335
in knee injuries 386
peripheral nerve lesions 419
treatment of fractures 334 335
in ankylosing spondylitis 265
Erb's palsy 426 427
fracture of the pine 401
osteo arthritis 250 258
poliomyelitis 296 308 310
rheumatoid arthritis 261
Scheuermann's disease 278 280 281
spastic paralysis 323 326
shoulder 344, 359 361
- Extensions skin definition of 11
materials used for 11
method of tying 200
technique of application 195
temporary, 197 207
Unna's paste 207
- External popliteal nerve paralysis 428
- Fat embolism complicating frac-
tures 342
- Figure of eight bandage applica-
tion of 346
- Flaccid paralysis, definition of 5
- Flat foot (*see* Pes planus)
- Fracture Coll's (*see* Colles frac-
ture)
of the calcaneum and talus 396 397
clavicle 346
external condyle of the tibia 391
forearm 355
head of the radius and ole-
cranon 353 354
internal epicondyle of the
humerus 354
metacarpals and phalanges of
the fingers 365 366
in tarsals and phalanges of
the toes 397 398
neck of the femur 369
patella 390
pelvis 410, 411
ribs 410
scaphoid 362 363
scapula 348
shaft of the femur 375
shaft of the tibia and fibula,
391
spine with paraplegia 404
transverse process 409
Monteggia (*see* Monteggia
fracture)
- Fracture dislocation of the ankle
(*see* Pott's fracture)
elbow 355
shoulder 350
spine 402
thumb 363
- Fractures causes (predisposing and
exciting) 330
classification of 330
clinical diagnosis of 332
complications of 335
principles of treatment of 333
splintage in 334
- Frame Jones abduction descrip-
tion measurements and uses
of 58

- Frame Jones abduction—*continued*
 double use in epiphyseal cortex
 vara, 272
 fracture of the femur 375
 osteomyelitis of the femur,
 244
 Perthes disease 276
 rheumatoid arthritis 261
 rickets 287
 tuberculosis of the hip 193
 210
 double with C shaped cross
 bar description measure-
 ments and uses of 60 61
 technique of use in congen-
 ital dislocation of the
 hip 96 99
 single contra indications for
 using 59 193
 Thomas straight description
 measurements and uses of
 54
 use in Scheuermann's disease,
 279
 tuberculosis of the spine
 144 169
 Frame sickness 145 148 202
 Frieberg's disease, 282
 Frog plaster 93
- Gallows traction 413
 Gangrene 338 442
 Genu recurvatum causes and treat-
 ment of 118
 Genu valgum causes and treatment
 of 115
 Genu varum causes and treatment
 of 117
 Girdlestone's mermaid splint (*see*
 Mermaid splint)
 Gonococcal arthritis 248
 Gutter splints 74
 for Colles fracture 361 362
- Haemarthrosis 248 387
 Hallux flexus, 125
 rigidus 125
 valgus 124
 Hamilton Russell traction 10 253
 256 373
 Hammer toe 125
 Harrison's sulcus 285
 Hendry's splint 423
 Hip spica application of 36
 use in tuberculosis of the hip,
 214
 Hippocratic manipulation 350
 Hodgson's splint 253
- Hydrotherapy, 20 309 310, 402
 Ichthyopaste bandage application
 of 338
 Instruments theatre, 433, 435, 438
 Insoles 85
 Iron double below knee, applica-
 tion in tuberculosis of the
 ankle, 239
 description measurements and
 uses of, 72
 use in, poliomyelitis, 317
 spastic paralysis, 325 327
 knock knee (*see* Knock knee iron)
 single below knee (inside or out-
 side) description measure-
 ments and uses of 74
 Ischaemia in the lower limb 341
 Volkmann's 338 353
- Joints optimum position for 12
 Jones Sir Robert abduction frame
 (*see* Frame)
 posterior spinal support (*see*
 Spinal support)
 pressure bandage 389
 strapping for dislocation of the
 acromio-clavicular joint 347
 348
- Keinboch's disease 283
 Kirschner's wire 11 231, 375 382
 392
 Klumpke's palsy, 427
 Knee cage, description measure-
 ments and uses of 70
 guarding plaster application of
 33
 Knock knee (*see* Genu valgum)
 iron application of 116
 description and measurements
 70
 Knuckle duster splint, 425
 Koch's bacillus 132
 Kocher's manipulation 350
 Kohler's disease 282
 Kummel's disease 107
 Kuntscher's nail 334 385
 Kyphos in tuberculosis of the
 spine 162
 protection of, 159
 Kyphosis adolescent 278
 definition and causes of 106
- Lambrinudi's operation 429
 Little's disease 320
 Littler Jones abduction arm splint
 application in tuberculosis
 of the shoulder 235
 description measurements and
 uses of 79

- Little Jones abduction—continued
 use in circumflex nerve para-
 lysis 420
 shoulder injuries 345 349
 Lumbago definition and causes of
 108
 Lucas wrench use in moulding
 frame bars 147
 Lumbar sympathectomy in polio-
 myelitis 318
 Lumbo-sacral strain 268
 Mallet finger 367
 March fracture 397
 Median nerve paralysis 340, 364
 422
 Meniscus tear of medial 388
 Mermaid splint application of 116
 description and measurements
 of 71
 Metatarsal bar or button 84 85
 Metatarsalgia 130
 Metatarsus varus 130
 Milwaukee brace 112
 Minerva jacket 179 403
 Monteggia fracture 357
 Moise trap splint 425
 Movements classification of 18
 Musculo-spiral nerve paralysis 215
 352 421
 Myotitis ossificans 341 353
 Nerves peripheral classification of
 lesions of 418
 treatment of 419
 Nicola's operation 351
 Non touch technique 439
 Normal posture 3
 Novocain injection 267
 Obturator neurectomy 252 327
 409
 Optimum position for joints 11
 Osgood-Schlatter's disease 281
 Osteochondritis definition of 271
 Osteochondritis dissecans 383
 Osteoclasia 287
 Osteophytes 249
 Paraplegia in fracture of the
 spine 404
 Pott's (see Pott's paraplegia)
 Passive movements 18
 importance in peripheral nerve
 lesions 419
 poliomyelitis 296 302
 stretching dangers of 18 337
 Patten 214 240 277
 Patten ended caliper (see Thomas
 patten ended caliper)
 Pearson flexion
 253, 262 263 376
 Penicillin use in osteomyelitis
 Perthes disease 275
 Pes cavus 128
 Pes planus 120
 Pes valgus 126
 Plaster bandage application
 preparation of 23
 bed making of 41
 use in ankylosis
 265
 scoliosis 111
 tuberculosis of the
 143 144 153
 189
 cast application of 27
 drying of 29
 removal of 40
 use in immobilising
 parts of the body 37
 record making of 49
 splint making of 46
 Dame Agn's Hunt, 261
 jacket application of 34
 slabs application and
 paration of 25 28
 shells making of 46
 sores causes indications
 treatment of 31 37
 spica (see Shoulder spica)
 Hip spica)
 turning case making of
 use with straight frame
 wedging of (see
 plaster)
 Positive pressure pump 307
 Posture in relation to the nurse
 Postural deformity definition of
 exercises 19
 Posture definition of normal 3
 Pott's disease 141
 Pott's fracture 395
 Pott's paraplegia 172 178 140
 Pressure bandage (see Jones
 suture bandage)
 Pseudo coxalgia 275
 Psoas abscess 143 172
 Hugh's traction 194 198 212 214
 Lutti's mattress 92
 Quadriceps drill technique of
 rupture of 390
 Raising cork 216
 inside and outside to shoe 84
 Re education in walking 20
 Rickety rosary 285
 Respirator use in poliomyelitis
 297 304

- Littler Jones abduction—*continued*
 use in circumflex nerve para-
 lysis 420
 shoulder injuries 345 349
 Lordosis, definition and causes of,
 108
 Lucas wrench, use in moulding
 frame bars 147
 Lumbar sympathectomy in polio
 myelitis 318
 Lumbo sacral strain 268

 Mallet finger 367
 March fracture 397
 Median nerve paralysis 340 364
 422
 Meniscus tear of medial 388
 Mermaid splint application of 116
 description and measurements
 of 71
 Metatarsal bar or button 84 85
 Metatarsalgia 130
 Metatarsus varus 130
 Milwaukee brace 112
 Minerva jacket 179 403
 Monteggia fracture 357
 Mouse trap splint 425
 Movements classification of, 18
 Musculo spiral nerve paralysis 215
 352 421
 Myositis ossificans, 341 353

 Nerves peripheral classification of
 lesions of 418
 treatment of 419
 Nicola's operation 351
 Non touch technique 439
 Normal posture 3
 Novocain injection 267

 Obturator neurectomy 252 327
 409
 Optimum position for joints 11
 Osgood Schlatter's disease 281
 Osteochondritis definition of 271
 Osteochondritis dissecans 383
 Osteoclasia 287
 Osteophytes 249

 Paraplegia in fracture of the
 spine 404
 Pott's (see Pott's paraplegia)
 Passive movements 18
 importance in peripheral nerve
 lesions 419
 poliomyelitis 296 302
 stretching dangers of 18 337
 Patten 214 240 277
 Patten ended caliper (see Thomas
 patten ended caliper)

 Pearson flexion attachment 79
 253 262 263, 376
 Penicillin use in osteomyelitis, 243
 Perthes disease 275
 Pes cavus 128
 Pes planus 120
 Pes valgus 126
 Plaster bandages application of, 27
 preparation of 23
 bed making of 41
 use in, ankylosing spondylitis
 265
 scoliosis 111
 tuberculosis of the spine
 143 144 153 164, 169
 189
 cast application of 27
 drying of, 29
 removal of 40
 use in immobilising various
 parts of the body 32 37
 record making of 49
 splint making of 46
 Dame Agn's Hunt 261
 jacket application of 34
 slabs application and pre-
 paration of 25 28
 shells making of 46
 sores causes indications and
 treatment of 31 32
 spica (see Shoulder spica) (see
 Hip spica)
 turning case making of, 45
 use with straight frame 154
 wedging of (see Wedged
 plaster)
 Positive pressure pump 307
 Posture in relation to the nurse 3
 Postural deformity definition of 7
 exercises 19
 Posture definition of normal 3
 Pott's disease 141
 Pott's fracture 395
 Pott's paraplegia 172 178 140
 Pressure bandage (see Jones pres-
 sure bandage)
 Pseudo coxalgia 275
 Psoas abscess 143 172
 Pugh's traction 194 198 212 276
 Putti's mattress 92

 Quadriceps drill technique of 386
 rupture of 390

 Raising cork 216
 inside and outside to shoe 84
 Re education in walking 20
 Ricketty rosary 285
 Respirator use in poliomyelitis
 297 304

- River jacket 110
 Rupture of the biceps tendon 34
 collateral ligaments of the 37
 387
 cruciate ligaments 337
 extensor of the thumb 361
 intertarsal disc (see Disc)
 ligaments of the finger and
 thumb 363
 cadiceps 390
 supra spinatus 34
 tendo-achilles 393
 Russell traction (see Hamilton
 Russell traction)
 Sacro-iliac strain 267
 Scheuermann's disease 107 278
 Schlatter's disease 261
 Sciatic nerve paralysis 427
 Sciatic scoliosis 268
 Sclerosis of bone definition of 275
 Scoliosis definition and causes of
 108
 Sequestra definition of 133
 Sever's disease, 282
 Shells (see Plaster shells)
 Shoe alterations 83
 club-foot (see Club foot shoe)
 Shortening compensation for by
 raised foot 216
 real and apparent causes of 192
 Shoulder spica application of 32
 use in tuberculosis of shoulder
 234
 Sinus formation in osteomyelitis
 244
 tuberculosis 138
 Skeletal traction principles of 11
 Skin traction principles of 11
 Slipped upper femoral epiphysis
 271
 Smith Petersen pin 274 372
 Spasmodic flat foot 120
 Spastic paralysis definition of 5
 Spica (see Black leather Hip and
 Shoulder spica)
 Spinal support Jones posterior
 application in poliomyelitis
 317
 Scheuermann's disease 280
 tuberculosis of the spine
 181
 description measurements and
 uses of 62
 Splint sores prevention of 53
 Splints application of 52
 casting for 46
 Spondylolisthesis 108

- Thomas Hugh Owen—*continued*
 patten ended caliper application
 in tuberculosis of the ankle
 joint, 240
 description measurements and
 uses of 69
 platform abduction arm splint,
 description measurements
 and uses of 80
 use in Erb's palsy 426
 straight frame (*see* Fram)
 walking caliper, application in
 tuberculosis of the knee 228
 correct method of walking in
 21 230
 description measurements and
 uses of 67
 Three handkerchief bandage for
 fracture of clavicle 347
 Tidal drainage 408
 Torticollis acquired 89
 collar application of 89
 description and measurements
 63
 congenital 86
 Tourniquet 417 447
 Traction gallows 417
 Hamilton Russell (*see* Hamilton
 Russell)
 Pugh's (*see* Pugh's traction)
 types and principles of 8 11
 Traction—*continued*
 well leg 372
 Trendelenburg's sign 92
 Trigger finger 369
 thumb, 369
 Tripod walking, 21, 178 315
 Turnbuckle plaster for correction of
 flexion contracture of knee,
 262
 Turning case making of 45
 use with straight frame 154
 Ulnar nerve paralysis 340 353
 354 424
 Unna's paste, use as skin extensor,
 207
 supporting bandage 338
 Viscopaste bandage 338
 Volkmann's ischaemic contracture
 (*see* Ischaemia)
 Walking caliper (*see* Thomas
 walking caliper)
 Walking machines 313 314
 Walking plaster application of 34
 Wedge axillary (*see* Axillary
 wedge)
 Wedged plaster 263 393

- Thomas Hugh Owen—*continued*
 patten ended caliper, application
 in tuber-culosis of the ankle
 joint 240
 description measurements and
 uses of 69
 platform abduction arm splint
 description measurements
 and uses of, 80
 use in Erb's palsy 426
 straight frame (*see* Fram)
 walking caliper, application in
 tuberculosis of the knee 228
 correct method of walking in
 21 230
 description measurements and
 uses of 67
- Three handkerchief bandage for
 fracture of clavicle 347
- Tidal drainage 408
- Torticollis acquired 89
 collar application of 89
 description and measurements
 63
 congenital 86
- Tourniquet 417, 447
- Traction gallows 417
 Hamilton Russell (*see* Hamilton
 Russell)
 Pugh's (*see* Pugh traction)
 types and principles of 8 11
- Traction—*continued*
 well leg 372
- Trendelenburg's sign 92
- Trigger finger 369
 thumb, 369
- Tripod walking 21, 178 315
- Turnbuckle plaster for correction of
 flexion contracture of knee
 262
- Turning case making of 45
 use with straight frame 154
- Ulnar nerve paralysis 340 353
 354 424
- Unna's paste use as skin extension
 207
 supporting bandage 338
- Viscopaste bandage 338
- Volkman's ischaemic contracture
 (*see* Ischaemia)
- Walking caliper (*see* Thomas
 walking caliper)
- Walking machines 313 314
- Walking plaster application of 34
- Wedge axillary (*see* Axillary
 wedge)
- Wedged plaster 263 393

